DOI: 10.4274/turkderm.galenos.2020.89248 Turkderm - Turk Arch Dermatol Venereol 2020;54:38-40



Blue-white veil pattern in dermoscopy: Not just in melanoma but what else?

Dermoskopide mavi beyaz tül: Yalnızca melanomda değil, başka nerede?

Meltem Uslu, Ekin Şavk, Gizem Yağcıoğlu*, Canten Tataroğlu**

Aydın Adnan Menderes University Faculty of Medicine, Department of Dermatology, Aydın, Turkey *Acıbadem Kozyatağı Hospital, İstanbul, Turkey **Aydın Adnan Menderes University Faculty of Medicine, Department of Pathology, Aydın, Turkey

Keywords: Dermoscopy, blue-white veil, basal cell carcinoma

Anahtar Kelimeler: Dermoskopi, mavi-beyaz tül, bazal hücreli karsinom

Introduction

An irregular, indistinct, confluent blue pigmentation with an overlying white, ground-glass haze named "blue-white veil" (BWV) is among the criteria in algorithms used to diagnose melanoma. It is seen rarity in basal cell carcinoma (BCC)¹.

Case Report

Fifty-five year old male patient was admitted with a black flat papule on his nose. The lesion had been present for more than 5 years and had grown in the last few months. Dermoscopy of this seven mm, black, regular and distinct bordered flat papule revealed maple-leaf like areas, large blue-gray ovoid nests, multiple blue-gray globules, arborizing vessels and BWV (Figure 1). The BWV was prominent between the nests and globules and was shading almost entire surface of the lesion. Histopathologically the tumor was a nodular type BCC with no hypergranulosis or hyperkeratosis. (Figure 2).

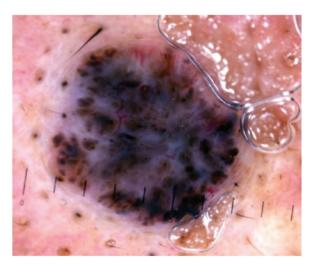

Figure 1. Dermoscopic view of the black papule on the nose. Maple-leaf like areas, large blue-gray ovoid nests, multiple blue-gray globules, arborizing vessels and blue-white veil are seen

Address for Correspondence/Yazışma Adresi: Meltem Uslu MD, Aydın Adnan Menderes University Faculty of Medicine, Department of Dermatology, Aydın, Turkey Phone: +90 505 681 59 64 E-mail: meltemozdogan@msn.com Received/Geliş Tarihi: 24.03.2020 Accepted/Kabul Tarihi: 28.03.2020 ORCID: orcid.org/0000-0002-8322-0812

©Copyright 2020 by Turkish Society of Dermatology and Venereology Turkderm - Turkish Archives of Dermatology and Venereology published by Galenos Yayınevi.



www.turkderm.org.t

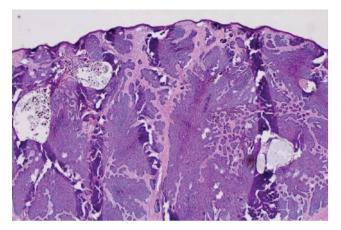

Figure 2. Histopathological view of the basal cell carcinoma (hematoxylin and eosin, x100)

Discussion

A model for dermoscopic diagnosis of pigmented BCC is determined in 2000 by Menzies et al.² This model is based on the absence of pigment network and presence of at least one of the positive feature including "ulceration", "maple leaf like areas", "blue-gray ovoid nests", "multiple blue-gray globules", "spoke-wheel areas" and "arborizing (tree like) vessels", which were accepted as "classical criteria" afterwards. Later, other authors described additional "non-classic" features such as "short fine telengiectasia", "multiple small erosions", "concentric structures", "multiple in focus blue/gray dots" "shiny white to red structureless areas"³⁻⁵. BWV do not rank among the classical dermoscopy criteria of pigmented BCC and data about this pattern was even not mentioned in many articles on dermoscopic features of BCC^{3,4,6-8}. These articles were mostly about the superficial type BCC. BWV pattern was recognized in 9.4-57.5% of BCC's in two studies from Turkey9,10 and 1.8-15% of BCC's in other countries^{2,5,11}. A review of 31 studies is showed that BWV patern was present in 10% of a total of 5950 BCC¹². The tumor in our case was heavily-pigmented, relatively large in diameter and had a long duration, with the unusual BWV pattern on dermoscopy. As in our case, BWV and other features of melanocytic lesions have been reported more frequently in heavily-pigmented BCC, making it difficult to differentiate these lesions from melanomas or other melanocytic lesions^{5,13}. Supporting this, Bakos at al.¹⁴ presented a superficial pigmented BCC with unusual radial streaking and blue-white colour in structureless areas. In another puzzling case, an extremely rare neoplasm; melanoma in situ colonizing BCC showed BWV on dermoscopic examination¹⁵.

Histopathological type and degree of pigmentation affects dermoscopic findings of BCC's and BWV is seen mostly in nodular type tumor, as in our case^{11,12,16}. We do not know yet BWV patern in BCC could be related to clinical features of the lesion such as duration of the tumor or ethnicity of the patient.

Histopathological counterpart of BWV is defined as an acanthotic epidermis with compact orthokeratosis, hypergranulosis and rarely parakeratosis just above the pigment deposition of melanin loaded melanocytes and/or macrophages in the dermis^{10,17-19}. However, Demirtaşoğlu et al.⁹ could not get correlation between the BWV on dermoscopy and its corresponding histopathology in their studies. We also did not see hyperkeratosis and hypergranulosis in our case but

think that fibromyxoid stroma between the tumor islands might lead to BWV appearence on dermoscopy.

Dermoscopic features may also provide clues for prognosis and/or therapeutic response. For superficial BCC, Arostegui Aguilar et al.²⁰ showed that BWV was associated with a worse response to treatment with imiquimod. In case of melanoma, this patern was shown to be more common in invasive melanomas than melanoma in-situ²¹. BWV also highly correlated to histological ulceration, mitotic rate >1 mm²,²² and BRAF mutation in melanoma²³ which could have therapeutic implications.

Take home message: Although initially observed and described for specific diagnoses, dermoscopic structures and features such as "BWV" may also be seen in other lesions and thus may be confusing. One way to overcome such disorientation is to publish all unusual findings and also be abreast with current dermoscopic literature.

Keep dermoscopying!

References

- Braun RP, Rabinovitz HS, Oliviero M, Kopf AW, Saurat JH, Thomas L: Dermoscopic examination. Color atlas of melanocytic lesions of the skin. Ed. Soyer HP, Argenziano G, Hofmann-Wellenhof R, Johr R. New York, Springer, 2007; 7-21. (E-book)
- Menzies SW, Westerhoff K, Rabinovitz H, Kopf AW, McCarthy WH, Katz B: Surface microscopy of pigmented basal cell carcinoma. Arch Derm 2000;136:1012-6.
- Giacomel J, Zalaudek I: Dermoscopy of superficial basal cell carcinoma. Dermatol Surg 2005;31:1710-3.
- Lallas A, Tzellos T, Kyrgidis A, et al: Accuracy of dermoscopic criteria for discriminating superficial from other subtypes of basal cell carcinoma. J Am Acad Dermatol 2014;70:303-11.
- Altamura D, Menzies SW, Argenziano G, et al: Dermatoscopy of basal cell carcinoma: morphological variability of global and local features and accuracy of diagnosis. J Am Acad Dermatol 2010;62:67-75.
- Scalvenzi M, Lembo S, Francia MG, Balato A: Dermoscopic patterns of superficial basal cell carcinoma. Int J Dermatol 2008;47:1015-8.
- Sanchez-Martin J, Vazquez-Lopez F, Perez-Olivia N, Argenziano G: Dermoscopy of small basal cell carcinoma: study of 100 lesions 5 mm or less in diameter. Dermatol Surg 2012;38:947-50.
- Trigoni A, Lazaridou E, Apalla Z, et al: Dermoscopic features in the diagnosis od different types of basal cell carcinoma: A prospective analysis. Hippokratia 2012;16:29-34.
- 9. Demirtaşoğlu M, İlknur T, Lebe B, Kuşku E, Akarsu S, Özkan Ş: Evaluation of dermoscopic and histopathologic features and their correlations in pigmented basal cell carcinomas. J Eur Acad Dermatol Venereol 2006;20:916-20.
- Tabanlioğlu Onan D, Şahin S, Gököz Ö, et al: Correlation between the dermoscopic and histopathological features of pigmented basal cell carcinoma. J Eur Acad Dermatol Venereol 2010;24:1317-25.
- 11. Verduzco-Martinez AP, Quinones-Venegas R, Guevara-Gutierrez E, Tlacuilo-Parra: Correlation of dermoscopic findings with histopathologic variants of basal cell carcinoma. Int J Dermatol 2013;52:718-21.
- Reiter O, Mimouni I, Dusza S, Halpern AC, Leshem YA, Marghoob AA: Dermoscopic features of basal cell carcinoma and its subtypes: A systematic review. J Am Acad Dermatol 2019, doi:10.1016/j.jaad.2019.11.008.
- Felder S, Rabinovitz H, Oliviero M, Kopf A: Dermoscopic pattern of pigmented basal cell carcinoma, blue-white variant. Dermatol Surg 2006;32:569-70.
- Bakos RM, Bakos L, Cartell A, Manzoni APD, Prati C: Radial streaking: unusual dermoscopic pattern in pigmented superficial basal cell carcinoma. J Eur Acad Dermatol Venererol 2007;21:1263-5.
- Mancebo SE, Marchetti MA, Hollmann TJ, Marghoob AA, Busam KJ, Halpern AC: Melanoma in situ colonizing basal cell carcinoma: a case report and review of the literatüre. Dermatol Pract Concept 2015;5:25-30.



- 16. Suppa M. Micantonio T. Di Stefani A. et al: Dermoscopic variability of basal cell carcinoma according to clinical type and anatomic location. J Eur Acad Derm Venereol 2015;29:1732-41.
- 17. Soyer HP, Smolle J, Hodl S, Pachernegg H, Kerl H: Surface microscopy. A new approach to the diagnosis of cutaneous pigmented tumors. Am J Dermatopathol 1989;11:1-10.
- 18. Yadav S, Vossaert KA, Kopf AV, Silverman M, Grin-Jorgensen C: Histopathologic correlates of structures seen in dermoscopy (epiluminescence microscopy). Am J Dermatopathol 1993;15:297-305.
- 19. Özdemir F, Kılınç Karaarslan I, Gerçeker Türk B, et al: Dermoskopik Terminolojinin Dilimize Uyarlanması: Türk Dermatoloji Derneği Dermoskopi Çalışma Grubu Uzlaşısı. Turk J Dermatol 2013;7:206-35.
- 20. Arostegui Aguilar J, Hervella Garces M, Yanguas Bayona JI, Azcona Rodriguez M, Martinez de Espronceda Ezquerro I, Sarriugarte Aldecoa-Otalora J:

Dermoscopic signs as predictors of non-response to imiguimod treatment in superficial basal cell carcinoma. An Sist Sanit Navar 2019;42:303-7.

- 21. Ciudad-Blanco C, Aviles-Izquierdo JA, Lazaro-Oschaita P, Suarez-Fernandez R: Dermoscopic findings for the early detection of melanoma: an analysis of 200 cases. Actas Dermatosifiliogr 2014;105:683-93.
- 22. Deinlein T, Arzberger E, Zalaudek I, et al: Dermoscopic characteristics of melanoma according to the criteria "ulceration" and "mitotic rate" of the AJCC 2009 staging system for melanoma. PLoS One 2017;12:e0174871. doi:10.1371/journal.pone.0174871.
- 23. Armengot-Carbo M, Nagore E, Garcia-Casado Z, Botella-Estrada R: The association between dermoscopic features and BRAF mutational status in cutaneous melanoma: Significance of the blue-white veil. J Am Acad Dermatol 2018;78:920-6.



www.turkderm.org.tr