Case Report



Successful endovascular management of a traumatic aortic rupture in a pediatric patient: case report and literature review

Pediyatrik bir hastada travmatik aort rüptürünün başarılı endovasküler tedavisi: Olgu sunumu ve literatür taraması

Carla Martinez MENINI STAHLSCHMIDT,¹ Luiz Carlos VON BAHTEN,¹ Joao Eduardo LEAL NICOLUZZI,¹ Alexander CORVELLO,² Fabio Lucio STAHLSCHMIDT,³ Fabiano GUIMARAES¹

We report herein an 11-year-old pedestrian struck by a motorcycle, who suffered subdural hematoma and aortic rupture and developed traumatic pseudoaneurysm. He was treated conservatively for the first 24 hours and submitted to stent placement occluding the aneurysm neck. There were no recurrences in the post-procedure period and the child was discharged after 21 days without sequelae. This report also reviews trauma mechanisms and management of such threatening lesions in the pediatric population.

Key Words: Blunt trauma; pediatric trauma; traumatic aortic rupture.

Traumatic aortic rupture due to blunt injuries is commonly associated with anterior-posterior motor vehicle accidents. Traumatic aortic rupture accounts for up to 10-20% of fatalities in high-speed deceleration road accidents and carries an estimated immediate fatality rate of 80-90%. Untreated survivors of acute trauma (10-20%) have poor prognosis, with 30% of them dying within six hours, 40-50% within 24 hours, and 90% within four months. Few cases arrive in the emergency room alive, and when they do, it is either because the rupture has tamponaded into a hematoma or a pseudoaneurysm has developed.

The pediatric population has a minimal rate of traumatic aortic rupture, with a mortality rate ranging from 0 to 2%.^[1] Motor vehicle accidents are the leading cause related to this lesion in this population.

Therapeutic advances were relevant after the introduction of endovascular (EV) stents for the closure of leakages or pseudoaneurysm formed by traumatic dissection in 5% of cases.^[1] Bu yazıda, motorsiklet çarpması sonucu subdural hematom, aort rüptürü ve travmatik psödoanevrizma gelişen 11 yaşındaki olgu sunuldu. Hasta ilk 24 saat süreyle konservatif olarak tedavi edildi ve daha sonra anevrizma boynunun tıkanıklığını gidermeye yönelik stent yerleştirme işlemi için gönderildi. İşlem sonrası dönemde nüks oluşmadı ve hasta 21 gün sonra sekelsiz olarak taburcu edildi. Bu yazı, aynı zamanda pediyatrik hasta grubunun bu ciddi lezyonlarının tedavisi ve travma mekanizmalarını da irdelemektedir.

Anahtar Sözcükler: Künt travma; pediyatrik travma; travmatik aortik rüptür.

Herein, we describe the case of an 11-year-old male victim of a blunt trauma who was successfully treated with an endoprosthesis.

CASE REPORT

An 11-year-old boy, weighting 30 kg, was struck by a motorcycle with a posterior direct trauma and arrived in the emergency room with Glasgow Coma Scale of 9, pulse rate of 120, arterial blood pressure of 110/70 mmHg, and closed left leg fracture. Initial assessment was performed with orotracheal intubation, venous lines and fluid replacement with lactated ringer at 20 ml/kg. Rapid response was achieved. Initial cranial and thorax plain films showed occipital fracture and widened mediastinum. Whole body computed tomography (CT) showed subdural hematoma, occipital fracture and an aortic flap into the descending aorta (Fig. 1a), corresponding to a pseudoaneurysm in sagittal (Fig. 1b) and coronal (Fig. 1c) reconstructions.

The child was maintained on mechanical ventilation and blood pressure control for about 24 hours,

Departments of ¹ General and Trauma Surgery, ² Intervencionist Radiology,	Cajuru Üniversite Hastanesi, ¹ Travma-Genel Cerrahi Kliniği,
³ Diagnostic Medicine, Cajuru University Hospital,	² Girişimsel Radyoloji Bölümü, ³ Tanısal Tıp Bölümü,
Curitiba, Brazil.	Curitiba, Brezilya.

Correspondence (*Îletişim*): Carla Martinez Menini Stahlschmidt, M.D. Rua Peru 173, Casa 5 Bacacheri Curitiba, Brazil. Tel: +(41) 3356 2532 e-mail (*e-posta*): carlamenini@uol.com.br

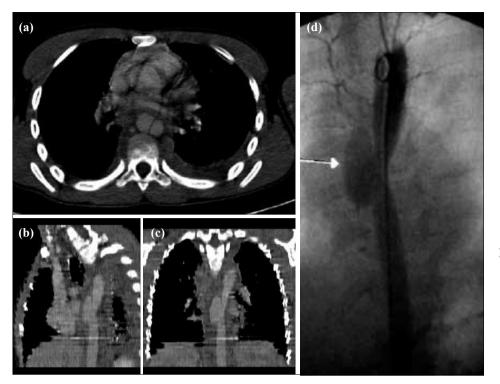

Fig. 1. (a) Aortic flap (double lumen) in thoracic CT scan. (b) Thoracic aortic pseudoaneurysm (sagittal view). (c) Thoracic aortic pseudoaneurysm (coronal view). (d) Aortogram confirming thoracic pseudoaneurysm.

when it was possible to perform an arteriogram that confirmed the pseudoaneurysm (Fig. 1d). A stent was placed occluding the aneurysmatic neck (Fig. 2).

Afterwards, the patient presented pulmonary contusion and remained on mechanical ventilation for four days. He was then discharged on post-operative day 21 with full recovery. He has been followed up twice a month for the last six months, showing no neurological, respiratory or hemodynamic damage.

DISCUSSION

Post-traumatic aortic rupture occurs mainly in motor vehicle frontal crashes with driver ejection.^[2,3] Other kinetic energy directions can cause disruption

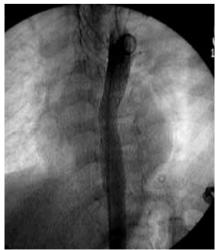

Fig. 2. Pseudoaneurysm occlusion by stent placement.

of aortic layers due to dis-acceleration of fixed areas, such as the arterious (pulmonary) ligament.^[4] It is an uncommon lesion in children.^[5]

Most children presenting this injury are motor vehicle crash victims.^[6-8] The direction of trauma is rarely mentioned, despite its importance in raising suspicion for the diagnosis of this kind of lesion. This concern is more often in motorcycle frontal collision but should also be remembered in cases like ours. There is no previous report in the literature of a posterior direct trauma as mechanism for this injury, as happened with the patient reported herein.

The diagnostic approach starts with classic findings in plain thoracic films, with high sensitivity but low specificity.^[9,10] Spouge et al.^[11] studied two groups concerning radiological findings and subsequent investigation was performed in only one of them. All children with confirmed aortic rupture in angiogram^[12] or angiotomography^[13-16] had widened mediastinum and blurred aortic arch. On the other hand, 50% of children who had negative results during investigation had the same abnormalities on plain films, making clinical findings and high level of suspicion essential for diagnosis. Striffeler^[6] confirmed abnormal plain film findings with aortogram as well as with a helicoidal tomography. Transesophageal echocardiography and intravascular ultrasound are possibilities in the evaluation of blunt chest trauma patients, but their applications are yet to be confirmed.^[17-20]

Associated systemic injuries are quite common in pediatric patients with traumatic aortic rupture.^[10]

Karmy-Jones et al.^[7] observed in a retrospective series a high frequency of blunt head trauma (33%), pulmonary contusion (100%), long bones or pelvic fractures (50%), and myocardial contusion (17%), but no rib fractures. This only confirms that a high suspicion of vascular rupture should be taken into account in multitraumatized children.

Surgical treatment for these lesions in pediatric patients requires a cardiac surgeon and extracorporeal circulation or bypass, as in the adult population.

Emergency operations were performed in nine adult patients in a Kawada et al. study.^[21] Simple aortic crossclamping and left heart bypass without heparin with the BioPump were performed for spinal cord protection in two recent patients without complication of embolization. Use of the BioPump as an adjunct in the repair of traumatic aortic rupture appears to be promising.

Delayed management approach with aggressive blood pressure control and serial radiological monitoring is a safe and recommended option for those with severe concomitant injuries or other medical comorbidities.^[5] EV stenting offers a minimally invasive method of treatment but the long-term durability of the EV stent remains unknown. The greater feasibility of EV repair in the acute phase of the thoracic injury is an advantage over open surgery and should be the treatment of choice in patients with severe concomitant injuries.^[16,22]

Ott et al.^[23] analyzed prospectively the outcomes for open versus EV treatment of traumatic aortic rupture. There were no significant differences in demographics, injury or crash statistics between groups. The open group had an early mortality rate of 17% (n=2), a paraplegia rate of 16% (n=2), and a recurrent laryngeal nerve injury rate of 8.3% (n=1). This is in contrast to a 0% rate of mortality, paraplegia, and recurrent laryngeal nerve injury in the EV group. A definite trend toward decreased morbidity, mortality, intensive care unit length of stay, and number of ventilator-dependent days was seen with EV repair. EV repair is emerging as the preferred method of repairing blunt thoracic aortic injuries in trauma patients with multiple injuries.

REFERENCES

- 1. Villard J. Post-traumatic aneurysms of the thoracic aorta. Arch Mal Coeur Vaiss 1997;90(12 Suppl):1737-9.
- 2. Fishman JE. Imaging of blunt aortic and great vessel trauma. J Thorac Imaging 2000;15:97-103.
- Fisher RG, Chasen MH, Lamki N. Diagnosis of injuries of the aorta and brachiocephalic arteries caused by blunt chest trauma: CT vs aortography. AJR Am J Roentgenol 1994;162:1047-52.
- 4. Answini GA, Sturdevant ML, Sing RF, Jacobs DG. Blunt traumatic rupture of the thoracic aorta: a report of an unusual mechanism of injury. Am J Emerg Med 2001;19:579-82.
- 5. Willemsen HW, Bakker FC, Patka P, Haarman HJ. Traumatic

rupture of the thoracic aorta: time to diagnosis and treatment. Eur J Emerg Med 2001;8:39-42.

- 6. Striffeler H, Leupi F, Kaiser G, Althaus U. Traumatic rupture of the thoracic aorta in childhood with special reference to the therapeutic strategy. Eur J Pediatr Surg 1993;3:50-3.
- 7. Karmy-Jones R, Hoffer E, Meissner M, Bloch RD. Management of traumatic rupture of the thoracic aorta in pediatric patients. Ann Thorac Surg 2003;75:1513-7.
- 8. Trachiotis GD, Sell JE, Pearson GD, Martin GR, Midgley FM. Traumatic thoracic aortic rupture in the pediatric patient. Ann Thorac Surg 1996;62:724-31; discussion 731-2.
- 9. Schumacher KA, Trost W, Bargon G. Value of the normal chest x-ray in the anamnestic and clinical suspicion of traumatic aortic rupture. Rofo 1983;138:28-32.
- 10. Kram HB, Wohlmuth DA, Appel PL, Shoemaker WC. Clinical and radiographic indications for aortography in blunt chest trauma. J Vasc Surg 1987;6:168-76.
- 11. Spouge AR, Burrows PE, Armstrong D, Daneman A. Traumatic aortic rupture in the pediatric population. Role of plain film, CT and angiography in the diagnosis. Pediatr Radiol 1991;21:324-8.
- 12. Chen MY, Miller PR, McLaughlin CA, Kortesis BG, Kavanagh PV, Dyer RB. The trend of using computed tomography in the detection of acute thoracic aortic and branch vessel injury after blunt thoracic trauma: single-center experience over 13 years. J Trauma 2004;56:783-5.
- 13. Wicky S, Capasso P, Meuli R, Fischer A, von Segesser L, Schnyder P. Spiral CT aortography: an efficient technique for the diagnosis of traumatic aortic injury. Eur Radiol 1998;8:828-33.
- 14. Scaglione M, Pinto A, Pinto F, Romano L, Ragozzino A, Grassi R. Role of contrast-enhanced helical CT in the evaluation of acute thoracic aortic injuries after blunt chest trauma. Eur Radiol 2001;11:2444-8.
- 15. Gavant ML, Flick P, Menke P, Gold RE. CT aortography of thoracic aortic rupture. AJR Am J Roentgenol 1996;166:955-61.
- Nzewi O, Slight RD, Zamvar V. Management of blunt thoracic aortic injury. Eur J Vasc Endovasc Surg 2006;31:18-27.
- 17. Willens HJ, Kessler KM. Transesophageal echocardiography in the diagnosis of diseases of the thoracic aorta: part II-atherosclerotic and traumatic diseases of the aorta. Chest 2000;117:233-43.
- 18. Sparks MB, Burchard KW, Marrin CA, Bean CH, Nugent WC Jr, Plehn JF. Transesophageal echocardiography. Preliminary results in patients with traumatic aortic rupture. Arch Surg 1991;126:711-4.
- Patel NH, Hahn D, Comess KA. Blunt chest trauma victims: role of intravascular ultrasound and transesophageal echocardiography in cases of abnormal thoracic aortogram. J Trauma 2003;55:330-7.
- Price CI, Cho KJ. Associated injuries in patients with blunt chest trauma: detection by abdominal roentgenograms after aortography. J Trauma 1995;38:732-5.
- 21. Kawada T, Mieda T, Abe H, Kamata S, Hinata S, Ando N, et al. Surgical experience with traumatic rupture of the thoracic aorta. J Cardiovasc Surg (Torino) 1990;31:359-63.
- 22. Osawa H, Tanaka A, Tanaka T, Watanabe N, Maekawa K, Sugimoto S, et al. [Article in Japanese] Treatment of strategy for traumatic disruption of the thoracic aorta accompanied by multiple trauma. Kyobu Geka 2003;56:433-40. [Abstract]
- 23.Ott MC, Stewart TC, Lawlor DK, Gray DK, Forbes TL. Management of blunt thoracic aortic injuries: endovascular stents versus open repair. J Trauma 2004;56:565-70.