Original Article



Klinik Çalışma doi: 10.5505/tjtes.2012.79059

# Effects of decompressive surgery in patients with severe traumatic brain injury and bilateral non-reactive dilated pupils

Ağır travmatik beyin yaralanması ve bilateral reaktif olmayan pupil dilatasyonu bulunan hastalarda dekompresif cerrahinin etkileri

Ethem GÖKSU,<sup>1</sup> Tanju UÇAR,<sup>1</sup> Mahmut AKYÜZ,<sup>1</sup> Murat YILMAZ,<sup>2</sup> Saim KAZAN<sup>1</sup>

## BACKGROUND

We investigated Glasgow Coma Scale (GCS) scores, intracranial pressure (ICP) and cerebral perfusion pressure (CPP) changes, and long-term clinical outcomes in patients with severe traumatic brain injury (STBI) associated with bilateral non-reactive dilated pupils (BNDP) who underwent decompressive surgery (DS).

#### **METHODS**

The study group consisted of 28 patients (11 females, 17 males) with BNDP from among 147 patients who underwent DS due to STBI in our department.

## RESULTS

The mean GCS score was  $4.96\pm1.20$  at admission and 4 preoperatively. Mean ICP in non-surviving patients after DS was higher (p<0.05). ICP decrease after DS was also higher in surviving patients than in non-surviving patients (p<0.05). The overall mortality rate was 61.02%. A GCS motor score >2 at admission was associated with lower mortality (p<0.05). Four of the surviving patients (14.28%) had a functional outcome (Glasgow Outcome Score: 4 and 5) at one year after hospital discharge.

## CONCLUSION

Outcome in patients with BNDP after STBI may not always be fatal or poor. Rapid DS may increase the chance of functional survival, especially in patients with admission GCS score of 6 or 7.

*Key Words:* Decompressive surgery; traumatic brain injury; non-reactive dilated pupil.

## AMAÇ

Ağır travmatik beyin yaralanmalı (ATBY) ve bilateral reaktif olmayan pupil dilatasyonu (BRPD) olup, dekompresif cerrahi (DC) uygulanmış hastalarda Glasgow koma skalası (GKS), kafa içi basınç (KİB), serebral perfüzyon basıncı (SPP) değişiklikleri ve uzun dönem klinik sonuçları değerlendirildi.

## GEREÇ VE YÖNTEM

Çalışma gurubu, bölümümüzde ATBY nedeniyle DC uygulanan 147 hasta içerisinden BRPD'li 28 hastayı (11 kadın, 17 erkek) içerdi.

## BULGULAR

Ortalama GKS skoru, başvuruda 4,96±1,20, ameliyat öncesi dönemde 4 idi. Ölen hastalarda, DC sonrası ortalama KİB değerleri hayatta kalanlara göre anlamlı ölçüde yüksekti (p<0,05). Ayrıca, DC sonrası KİB azalması, yaşayan hastalarda yine anlamlı olarak yüksekti (p<0,05). Tümden mortalite oranı %61,02 bulundu. Başvuruda ikinin üzeri GKS motor skoru anlamlı olarak düşük mortalite ile ilişkili idi (p<0,05). Yaşayan 4 hasta taburcu sonrası birinci yılda (%14,28) işlevsel sonuç skoru (Glasgow sonuç skoru 4 ve 5) gösterdi.

#### SONUÇ

ATBY sonrası BRPD'li hastalarda sonuçlar her zaman ölümcül ya da olumsuz olmayabilir. Hızlı DC, özellikle başvuru GKS skoru 6, 7 olan hastalarda işlevsel sağkalım şansını artırabilir.

*Anahtar Sözcükler:* Dekompresif cerrahi; travmatik beyin yaralanması; reaktif olmayan dilate pupil.

Departments of <sup>1</sup>Neurosurgery, <sup>2</sup>Anaesthesiology and Reanimation, Akdeniz University Faculty of Medicine, Antalya, Turkey. Akdeniz Üniversitesi Tıp Fakültesi, <sup>1</sup>Nöroşirurji Anabilim Dalı, <sup>2</sup>Anesteziyoloji ve Reanimasyon Anabilim Dalı, Antalya.

Correspondence (*Îletişim*): Ethem Göksu, M.D. Akdeniz Üniversitesi Tıp Fakültesi, Nöroşirürji Anabilim Dalı, 07070 Antalya, Turkey. Tel: +90 - 242 - 249 61 98 e-mail (*e-posta*): ethemgoksu@mynet.com

Ulus Travma Acil Cerrahi Derg

Non-reactive fixed and dilated pupils have been well known as the most unwanted and an ill-omened event in neurosurgery. Despite our advances in understanding, monitoring and treating cerebral traumatic pathologies, the outcome for patients with dilated pupils in severe traumatic brain edema remains significantly poor.<sup>[1-5]</sup> However, there are not many reports in the literature that definitively and quantitatively document about the effect of decompressive craniectomy (DC) on intracranial pressure (ICP), cerebral perfusion pressure (CPP) and prognosis in patients with severe head injury (SHI) associated with bilateral nonreactive dilated pupils (BNDP).

In patients with severe traumatic brain edema, uncontrollable ICP ends uncal or central transtentorial herniation showing uni- or bilateral pupil dilation. When the patient develops neurological pons signs with BNDP, irreversible ischemic damage to the brain exists with no chance of recovery. Medical treatment is frequently ineffective in such severe brain trauma.<sup>[6]</sup> When the patient demonstrates compression signs of the upper brainstem in the early period of uncal or central transtentorial herniation due to uncontrollable ICP, despite the modern management protocols (intubation, artificial ventilation, ventricular drainage of cerebrospinal fluid (CSF), and osmotherapy with mannitol), DC has been recommended as a last treatment option. <sup>[7-11]</sup> However, the criteria for the use of DC in such patients with severe traumatic brain injury (STBI) have not been standardized. There are not many reports in the current literature about the necessity of decompressive surgery (DS) in patients with BNDP due to STBI or cerebrovascular accidents (CVA). For these reasons, there is an uncertainty about what should be done when it is confronted early in a patient with SHI associated with herniation syndrome and BNDP, but with spontaneous respiration and motor responses.

In our study, we reviewed 28 consecutive cases during a five-year period to identify the results after DS in patients with SHI associated with BNDP.

## MATERIALS AND METHODS

#### **Patient Population**

The study group consisted of 28 patients with BNDP taken from among 147 patients who had undergone DS due to SHI in our department between September 1997 and July 2009. Admission details were taken by the emergency room (ER) for patients brought directly from the scene of the accident or another institution. Data included cause and nature of injury, patient's age, Glasgow Coma Scale (GCS) score on arrival at the hospital and after resuscitation and preoperatively, pupillary size and pupillary response to light pre- and postoperatively, results of computed tomography (CT) scans, values of ICP and CPP as the difference between mean arterial blood pressure and mean ICP and their response to medical and surgical treatment, and the hospitalization period. Patients with GCS scores of  $\leq 8$  on admission and after resuscitation were accepted as SHI. Pupillary size was classified as  $<4 \text{ mm or } \ge 4 \text{ mm}$ , and pupils  $\ge 4 \text{ mm were considered}$ dilated, associated with very sluggish or absent light responses. Pupillary improvement was identified as partial or full pupillary constriction of at least 1 mm, toward the normal diameter. Patients with major direct ocular trauma were not initially considered for inclusion in the study, because a major component of early neurological evaluation was based on accurate inspection of both pupils when they were not affected by direct trauma to the eyes and/or the eyelids. Patients with early arterial hypotension (systolic arterial blood pressure of <90 mmHg associated with major extracranial injuries) that was documented in the ER were initially excluded from the study. Any patient fitting the clinical criteria for brain death on admission and patients with open head injury such as gunshot wounds or other penetrating injuries were also excluded.

## **Initial Stabilization and Study Protocol**

After admission to the hospital, primary resuscitation and stabilization were performed according to the European Brain Injury Consortium (EBIC) guidelines for SHI.<sup>[12]</sup> Standard management included completion of CT scanning as rapidly as possible at the time of presentation to the ER. CT scans were classified according to the Marshall CT classification system.<sup>[13]</sup> As standardized treatment, sedation, muscle relaxation, normoventilation or sometimes mild hyperventilation, normothermia, normoglycemia, and 30 degree head elevation were provided for all patients. ICP measurement via ventricular catheter was done in all study patients. ICP values were measured and recorded hourly. According to our surgical decompression protocol, DS was performed in the patients who showed neurological deterioration and/or were not responding to standardized treatment methods for decreasing ICP. Also, as a part of our surgical decompression protocol in patients with SHI, DS was immediately performed on patients with BNDP unless brain death, severe arterial hypotension with major extracranial injuries or GCS scores of  $\leq 8$  with no obvious CT scan findings were present. In all of the cases having high ICP values, mannitol was given in the form of fractionated bolus, and CSF was drained via the ventricular catheter if necessary. Postoperatively, routine CT scans were taken. No course of barbiturate medication was applied to the patients. The outcome of each living patient was assessed at one year after hospital discharge according to the Glasgow Outcome Scale (GOS).

## Surgery

The type of surgery was chosen according to neuro-

logical and/or neuroradiological conditions. Unilateral or bilateral large frontotemporoparietal DC combined with duraplasty with temporalis muscle fascia and galea graft were performed. Bilateral DC was performed in all patients with Marshall CT grade 3. Bilateral DC was also performed in patients with Marshall CT grade 4 and unilateral mass lesion when rapidly pulsatile brain swelling was observed after unilateral DC. In order to avoid complications related with sagittal sinus, a bone rim is left on the sinus in bilateral DS operations. A bone flap was inserted under the abdominal fat tissue or preserved in a cold storage at -80°C temperature and replaced 1-4 months after surgery in surviving patients.

## **Statistical Analysis**

All data are presented as the mean  $\pm$  standard deviation. Comparisons between data groups were computed from the Statistical Package for the Social Sciences (SPSS) 12.0 for Windows. Nonparametric Mann-Whitney U tests were used for independent samples and Wilcoxon signed-rank tests were used for related samples. Statistical significance was defined as a probability value of less than 0.05.

# RESULTS

#### **Patient Population**

All 28 patients (11 females, 17 males) had BNDP with a GCS motor score of 2 due to STBI in the preoperative period. Cause of injury was traffic accident in all cases. The mean age was  $27.60\pm9.08$  years (range: 17-54). The mean GCS score was  $4.96\pm1.20$ on admission (after initial resuscitation) and  $4.0\pm0.0$ preoperatively. Extracranial injury was found in four cases and all these injuries were in the extremities. All patients were taken for potentially life-saving DS. The mean time span between the accident and surgical decompression was  $219\pm340$  minutes. Characteristics at presentation in patients with SHI and the prognosis are shown in Table 1.

## Ventricular ICP and CPP Changes

The initial ventricular ICP after the ventricular puncture varied from 25 to 40 mmHg. In the intensive care unit (ICU) after uni- or bilateral DS, ICP values decreased, ranging from -4 to -16 mmHg in all patients. In surviving patients, ICP decreased to  $26.54\pm8.16\%$  of the initial values (p<0.05), whereas in non-surviving patients, ventricular pressures de-

 Table 1.
 Characteristics at presentation in patients with severe head injury associated with bilateral pupillary dilation and the prognosis

No	Age/Sex	GCS score PR	GCS score PrO	ECI	1	ry light oonse PO R/L	Mannitol/ HV in ER	CT category	Operation type	HP (days)	GOS	Time Span (min)
1	25/F	4	4	-	_/_	-/-	+/+	3	Bilateral DC	-	1	100
2	35/M	7	4	-	-/-	+/+	+/+	3	Bilateral DC	46	4	130
3	42/M	4	4	-	_/_	-/-	+/+	3	Bilateral DC	-	1	180
4	49/M	4	4	-	-/-	-/-	+/+	3	Bilateral DC	-	1	150
5	24/M	4	4	+	-/-	-/-	+/+	4 +L SDH	Unilateral DC	-	1	170
6	32/M	7	4	-	_/_	+/+	+/+	4+L SDH	Bilateral DC	35	5	240
7	24/F	5	4	-	_/_	-/-	+/+	4	Bilateral DC	-	1	135
8	30/F	7	4	-	_/_	+/+	+/+	4 +R SDH	Bilateral DC	47	4	105
9	28/M	7	4	-	_/_	+/-	+/+	4 +L SDH	Unilateral DC	103	2	160
10	25/F	4	4	-	_/_	-/-	+/+	4	Unilateral DC	-	1	245
11	54/F	7	4	-	_/_	+/+	+/+	4 +L SDH	Unilateral DC	42	5	90
12	22/F	5	4	-	_/_	-/-	+/+	4 +L SDH	Unilateral DC	-	1	230
13	29/M	5	4	-	_/_	-/-	+/+	4 +L SDH	Unilateral DC	-	1	105
14	28/M	4	4	-	_/_	+/-	+/+	4 +R SDH	Bilateral DC	58	2	125
15	18/F	5	4	-	_/_	+/+	+/+	4 +L SDH	Unilateral DC	54	3	165
16	19/M	4	4	+	_/_	-/-	+/+	4	Bilateral DC	-	1	80
17	21/M	4	4	-	_/_	_/_	+/+	4 +L SDH	Unilateral DC	-	1	70
18	19/M	4	4	-	_/_	-/-	+/+	3	Bilateral DC	-	1	110
19	21/F	5	4	-	_/_	+/+	+/+	4 +L SDH	Unilateral DC	35	3	260
20	33/M	4	4	-	_/_	-/-	+/+	4 +L SDH	Unilateral DC	-	1	320
21	23/F	4	4	+	_/_	_/_	+/+	4 +R SDH	Unilateral DC	-	1	280
22	30/M	5	4	+	_/_	+/+	+/+	3	Bilateral DC	48	2	240
23	17/F	5	4	-	_/_	_/_	+/+	3	Bilateral DC	-	1	115
24	33/M	7	4	-	_/_	+/+	+/+	3	Bilateral DC	124	2	95
25	19/F	4	4	-	_/_	_/_	+/+	3	Bilateral DC	-	1	135
26	27/M	4	4	-	_/_	_/_	+/+	3	Bilateral DC	-	1	80
27	17/M	6	4	-	-/-	+/+	+/+	4 + ICH	Bilateral DC	50	5	1920
28	29/M	4	4	-	_/_	_/_	+/+	3	Bilateral DC	-	1	105

GCS: Glasgow Coma Scale; PR: Post-resuscitation; PrO: Preoperatively; PO: Postoperatively; HV: Hyperventilation; ER: Emergency room; CT: Computed tomography; HP: Hospitalization period; GOS: Glasgow Outcome Scale; DC: Decompressive craniectomy; SDH: Subdural hematoma; ICH: Intracerebral hematoma.

	Non-surviving patients	Surviving patients	р
Mean initial GCS score	$4.27 \pm 0.46$	6.00± 1.15	< 0.05
Mean initial ICP (mmHg)	$34.05 \pm 4.15$	$27.90 \pm 2.60$	< 0.05
Mean ICP in ICU (mmHg)	$28.66 \pm 4.10$	$20.02 \pm 2.25$	< 0.05
Mean initial CPP (mmHg)	$81.33 \pm 11.46$	$81.6 \pm 4.50$	$NS^*$
Mean CPP in ICU (mmHg)	$74.77 \pm 9.59$	$80.8 \pm 4.77$	NS
Mean time interval between accident and surgery	$153.5 \pm 74$	$320.9\pm533$	NS

Table 2.	Comparisons of mean GCS scores, ICP and CPP measurements initially and in ICU after DS and
	time interval in non-surviving and surviving patients

NS: Not statistically significant; GCS: Glasgow Coma Scale; ICP: Intracranial pressure; CPP: Cerebral perfusion pressure; ICU: Intensive care unit

CPP: Cerebral perfusion pressure; ICU: Intensive care unit.

creased to  $16.05\pm10.07\%$  of the initial ICP (p<0.05). There was no significant difference for CPP changes initially and after DS between surviving and non-surviving patients (Table 2).

#### Prognosis

The overall survival rate was 39.28% (11/28). Seventeen patients (60.71%) died as a result of elevated ICP. These 17 patients had ventricular ICP readings >25 mmHg after DS despite conventional ICP controlling measures such as infusion of hyper-osmotic solution, hyperventilation, and CSF drainage. Seven (25%) surviving patients had a poor outcome (GOS score 2 or 3), whereas four (14.28%) surviving patients had a good outcome (GOS score: 4 and 5) (Table 1). In surviving patients, GCS scores at admission were higher than in non-surviving patients (p<0.05). In all surviving patients, the mean hospitalization period was  $58 \pm 28$  days.

# **Illustrative Cases**

(Case No. 11) This 54-year-old female patient was admitted to the ER after a motor vehicle accident with a GCS score of 7. In the ER, she suddenly deteriorated and showed decerebrate posturing with BNDP. CT scans showed a left frontoparietal subdural hemorrhage, contusions on the right frontal and left parietal lobes with 10 mm midline shift to right side and diffuse cerebral swelling (Fig. 1a). Left unilateral DC with external ventricular drainage (EVD) was performed urgently and the hematoma was evacuated. Postoperatively, pupils were isocoric and reactive. CT scan obtained one month after the initial procedure demonstrated enlarged ventricles with left frontoparietal subdural hygroma (Fig. 1b). After 42 days of hospitalization, she was discharged with GOS of 3 and the first year GOS was 5.

(Case No. 27) This 17-year-old male patient was

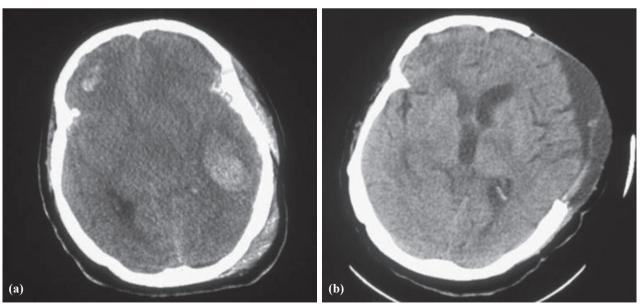

Fig. 1. Brain CT scans of Case no. 11. (a) Initial CT scan demonstrates a left frontoparietal subdural hemorrhage, contusions on the right frontal and left parietal lobes with 10 mm midline shift to the right side and diffuse cerebral swelling. (b) CT scan obtained one month after the initial procedure demonstrates enlarged ventricles with left frontoparietal subdural hygroma.

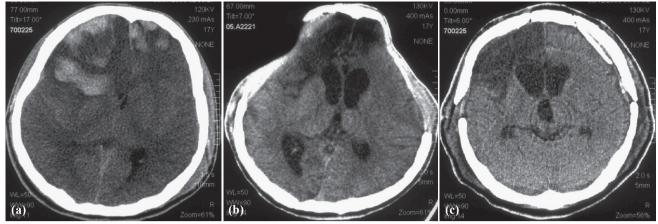

Fig. 2. Brain CT scans of Case no. 27. (a) Initial CT scan demonstrates contusions on both frontal lobes and 13 mm midline shift to the left side. (b) Postoperatively, 45th day CT scan shows hypodense areas on both frontal lobes and enlarged ventricles. (c) CT scan obtained after cranioplasty and left subduroperitoneal shunt operations demonstrates hypodense area on right frontal lobe, enlarged ventricles and left frontal subdural shunt catheter.

admitted to an external hospital after motor vehicle accident with GCS score of 6. He was referred to our institution because of neurological deterioration. On admission, he was found in decerebrate posturing with BNDP. CT scans showed large contusions on both frontal lobes and a 13 mm midline shift to the left side (Fig. 2a). Urgent bilateral DC with EVD was performed and the hematoma was evacuated. Postoperatively, pupils were isocoric and reactive. The 45th day CT scans showed resorbed contusions and enlarged ventricles (Fig. 2b). At the 46th day of hospitalization, he was discharged with a GOS of 3. The first year GOS was 5 and CT scan obtained at this time was demonstrated in Fig. 2c.

#### DISCUSSION

## Causes of Pupillary Dilation in Patients with Severe Head Injury

Acute pupillary dilation without major direct ocular trauma in patients with STBI is known as a neurosurgical emergency. Pupil dilation is thought to be the result of uncal herniation causing mechanical compression of the third cranial nerve at the tentorial edge. Continued compression of the medial temporal lobe into the brainstem results in loss of consciousness, decerebrate posturing, and cardiovascular collapse. Also, compromise of brainstem circulation is a major contributing factor to pupillary dilation.<sup>[4]</sup> This could be the result of either a consequent deformation of the perforating brainstem arteries arising from the basilar artery due to brainstem displacement, or global reduction in whole-brain cerebral blood flow (CBF) that occurred because of raised ICP in the head-injured patient. As a result, the presence of BNDP in patients with SHI may be interpreted as indicative of abnormally high ICP and associated with cerebral hypoperfusion. Additional concern may be raised over ultimately diagnosing clinically significant primary brainstem injury on magnetic resonance imaging (MRI) studies. It would be preferable to diagnose such a potentially grim prognostic feature before undertaking aggressive surgical measures.<sup>[7]</sup> However, it could be fatal in patients in a coma with severe traumatic brain edema in the shortterm because the time window for extensive studies such as clinical, radiologic, laboratory investigations, and interventional factors such as elucidation and collation can require hours and days. Another cause for a patient's low GCS score or non-reactive pupils may be due to alcohol or drugs (or both) rather than symptoms of brain damage.<sup>[14]</sup>

#### Decompressive Surgery in Patients with Severe Head Injury: Which Patient and When?

According to the EBIC and the American Brain Injury Consortium (ABIC) guidelines for SHI,<sup>[12,15]</sup> DS is one therapeutic option for brain edema that does not respond to conventional therapeutic measures such as hyperventilation, osmotherapy with mannitol, ventricular drainage of CSF, and metabolic suppression therapy.<sup>[12,16-20]</sup> However, specific indications and timing for this intervention have not been standardized as yet. It has been reported that the indications for DS in patients with SHI are the appearance of diffuse unilateral or bilateral brain swelling with correlating clinical deterioration; worsening of GCS score and/or dilation of pupils unresponsive to light; therapy-resistant increase in ICP to >30 mmHg and/or a reduction in CPP to <45 mmHg; and initial GCS score of  $\geq$ 4 and a GCS score of at least 4 on the 1st posttraumatic day.<sup>[6,7,9-11]</sup> Guerra et al.<sup>[6]</sup> and Yoo et al.<sup>[11]</sup> reported that patients with primary fatal brainstem lesions, that is, an initial and persisting GCS score of 3 and/or bilaterally fixed and dilated pupils, did not undergo DS. Additionally, other authors reported that exclusion criteria for DS are patients over 40 years of age with hypertonic extensor

posturing (GCS motor score of 2); bilateral unreactive pupil  $\geq$ 4 mm in diameter; bilateral intracranial lesions, and life-threatening concomitant medical disease.<sup>[7,9,10]</sup> In this study, our patients were the worst subgroup of patients with SHI, associated with bilateral pupillary dilation and extensor motor responses (GCS score: 4); in an unavoidable form and without intervention, the next step would be the progression to brain death. There is no reported definite documentation in the current literature regarding the results of DS for such patients, except case reports including the patients with head injury or CVA.<sup>[21-24]</sup> Nevertheless, the question may be raised whether the lack of demonstrable efficacy of DS in our patient study group was due to the small sample size.

Difficulties arise because of timing (early compared with 'last option') of the DS, which may well change the pathophysiological responses. It is reported that the right time for DS is determined by clinical follow-up, repeated CT scans, and continuous ICP and CPP monitoring.<sup>[6]</sup> It is also suggested that if further evidence is found for the assumed relationships, the B wave will be a new parameter to control brainstem function.<sup>[6]</sup> Thus, deterioration in neurological status while the patient is sedated could be detected before pupillary dilation. In our previous study, we compared 40 STBI patients who underwent early bilateral DC as a first-tier treatment with 36 patients in whom surgical treatment was considered as a second step.<sup>[25]</sup> In the early bilateral DC group, especially in patients <40 vears and with an initial GCS score of  $\geq 6$ , the favorable outcome rate was significantly higher. However, treatment is not clear in patients who suddenly develop bilateral pupillary dilation in the early posttraumatic period. It is reported that a slowly developing deterioration seems to carry a better prognosis than a rapid one.<sup>[6,26]</sup> It is widely accepted that DS should not be postponed so long that irreversible brainstem changes, such as Duret hemorrhages, occur.<sup>[17]</sup> However, the optimal time at which DS should be performed remains debatable.

#### GCS Score, ICP and CPP Changes and Prognosis

There is also confusion in the current literature regarding prognostic features of patients that have undergone DS. In general, the use of simple clinical data findings to determine outcomes after head injury has been widely employed. Indeed, a number of authors have found that age, GCS score (or motor score), pupillary abnormalities, elevated ICP and the presence of hypotension, shift in CT scans, and abnormal somatosensory evoked potential tracings are regarded as reliable indicators of outcome.<sup>[2-4,14,27,28]</sup> The adverse effect of increased age after head injury among the adult population has been verified in numerous series.<sup>[1,29]</sup> It has been reported that admission GCS score is closely associated with patient outcome.[1,14,23,28,30,31] According to the Traumatic Coma Data Bank,<sup>[28]</sup> mortality rates progressively decrease with increases in GCS scores; a GCS score of 3 resulted in 78.4% mortality; a score of 4 in 55.9%; 5 in 40.2%; 6 in 21.2%; 7 in 17.6%; and a score of 8 in 11.3% mortality. In another study, Waxman et al.<sup>[5]</sup> noted a poor correlation between admission GCS score and outcome, and 10 of 117 patients scoring a GCS of 3 had a good recovery. The current literature has concluded that initial therapy should be aggressive for patients with SHI regardless of the initial neurologic status, because accurate prediction of outcome within six hours of admission is impossible. However, neither of these studies assessed the results of DS with the presence of bilateral pupillary dilation in patients with SHI. Choi et al.<sup>[1]</sup> evaluated 21 indicators present at admission to the ER to determine whether any could be correlated with outcome. These authors noted that no patients recording a motor score <4 with no pupillary responses bilaterally had a functional survival. Quigley et al.<sup>[3]</sup> reported that the overall functional survival was low (12.5%) in patients with GCS of 3, 4 or 5, and that it was the worst among patients presenting pupillary abnormalities (6.6%). Lieberman et al.<sup>[31]</sup> reviewed data from 137 patients with a GCS of 3; 104 had fixed and dilated pupils and 33 did not. The authors concluded that patients with a GCS of 3 as well as fixed and dilated pupils have no reasonable chance of recovery. Similarly, in a retrospective study of Tien et al.<sup>[32]</sup> they found that patients with an initial GCS of 3 and bilateral fixed and dilated pupils had a 100% in-hospital mortality rate. Despite the hopeless results of these reports, Chamoun et al.<sup>[33]</sup> presented a survival rate of 21.3% and a good outcome rate of 1.5% in this patient group in a recent study. They explained their results as related with young age, initially aggressive treatment and the epidural hematoma (EDH) subgroup, and they emphasized that patients who suffered TBI and presented with a GCS score of 3 should be treated aggressively initially, since a good functional outcome could be obtained in some cases. Cruz et al.<sup>[8]</sup> reported that among patients with SHI and BNDP who were treated with ultra-early high-dose mannitol, 43.5% had a favorable outcome at six months. They also reported that patients with abnormal pupillary widening documented at the scene of the injury did not benefit from ultra-early high-dose mannitol treatment, in contrast to those whose bilateral widened pupils were first seen in the ER.<sup>[34]</sup> We used mannitol in conventional doses as a way to gain a few minutes of valuable time while patients were transferred to an operating theater for DS.

It is also necessary to ask which is worse, a GCS score 3 or 4? Andrews et al.<sup>[14]</sup> reported that a patient with a GCS motor score of 2 and an extension response

of the limbs may be more severely brain damaged than a patient with a score of 1 because of possible external factors such as alcohol or drugs. Because this score is a constituent part of the GCS, it could explain why a patient with a total score of 3 (the lowest possible score on the scale) may have a better outcome than a patient with a score of 4. In our study, the GCS motor score of >2 at admission was associated with lower mortality. All surviving patients with a good outcome were associated with initial GCS scores of 6 and 7. In our previous report, we already proposed that this group of patients were the best candidates for DS.<sup>[35]</sup> They also presented with neurological deterioration (GCS score of 4 and BNDP) due to mass effect from a hematoma (subdural hematoma in 4 and intracerebral hematoma in 2 patients). Those patients might have a higher chance of survival and functional recovery than patients whose neurological status is mainly caused by diffuse cerebral swelling. The overall mortality rate in our patients who underwent DS with a GCS score of 4 associated with BNDP in the preoperative period was 61.02%.

Another important issue in SHI is management of CPP.<sup>[36-39]</sup> CPP is a physiological parameter intimately linked with ICP and mean arterial blood pressure, and it is the greatest determinant of cerebral hemodynamic responses and effects. CPP management directs therapy to the pressure gradient across the brain rather than isolated ICP. However, recent, emphasis has moved again to ICP because episodes of 'neuro-worsening' have been shown to be associated with ICP increases and not changes in CPP.<sup>[10,38,40]</sup> In our patient study group, CPP changes were not found significantly important before and after DS. However, ICP was significantly decreased in surviving patients compared to non-surviving patients.

In conclusion, the accurate prediction of outcome in patients with BNDP after SHI remains elusive, and the outcome may not always be fatal or poor. Rapid DS may increase the chance of functional survival, especially in patients with admission GCS score of 6 or 7 and neurological deterioration due to mass effect from a hematoma. In addition, this study raises high concerns regarding the possibility of saving a patient from death, only for them to survive with severe disability in spite of current methods of reducing ICP.

## REFERENCES

- Choi SC, Narayan RK, Anderson RL, Ward JD. Enhanced specificity of prognosis in severe head injury. J Neurosurg 1988;69:381-5.
- Pasquale MD, Rhodes M, Cipolle MD, Hanley T, Wasser T. Defining "dead on arrival": impact on a level I trauma center. J Trauma 1996;41:726-30.
- Quigley MR, Vidovich D, Cantella D, Wilberger JE, Maroon JC, Diamond D. Defining the limits of survivorship after very severe head injury. J Trauma 1997;42:7-10.

- 4. Ritter AM, Muizelaar JP, Barnes T, Choi S, Fatouros P, Ward J, et al. Brain stem blood flow, pupillary response, and outcome in patients with severe head injuries. Neurosurgery 1999;44:941-8.
- 5. Waxman K, Sundine MJ, Young RF. Is early prediction of outcome in severe head injury possible? Arch Surg 1991;126:1237-42.
- Guerra WK, Gaab MR, Dietz H, Mueller JU, Piek J, Fritsch MJ. Surgical decompression for traumatic brain swelling: indications and results. J Neurosurg 1999;90:187-96.
- 7. Coplin WM, Cullen NK, Policherla PN, Vinas FC, Wilseck JM, Zafonte RD, et al. Safety and feasibility of craniectomy with duraplasty as the initial surgical intervention for severe traumatic brain injury. J Trauma 2001;50:1050-9.
- Cruz J, Minoja G, Okuchi K, Facco E. Successful use of the new high-dose mannitol treatment in patients with Glasgow Coma Scale scores of 3 and bilateral abnormal pupillary widening: a randomized trial. J Neurosurg 2004;100:376-83.
- Münch E, Horn P, Schürer L, Piepgras A, Paul T, Schmiedek P. Management of severe traumatic brain injury by decompressive craniectomy. Neurosurgery 2000;47:315-23.
- Polin RS, Shaffrey ME, Bogaev CA, Tisdale N, Germanson T, Bocchicchio B, et al. Decompressive bifrontal craniectomy in the treatment of severe refractory posttraumatic cerebral edema. Neurosurgery 1997;41:84-94.
- Yoo DS, Kim DS, Cho KS, Huh PW, Park CK, Kang JK. Et al. Ventricular pressure monitoring during bilateral decompression with dural expansion. J Neurosurg 1999;91:953-9.
- 12. Maas AI, Dearden M, Teasdale GM, Braakman R, Cohadon F, Iannotti F, et al. EBIC-guidelines for management of severe head injury in adults. European Brain Injury Consortium. Acta Neurochir (Wien) 1997;139:286-94.
- Marshall LF, Marshall SB, Klauber MR, Van Berkum Clark M, Eisenberg H, Jane JA, et al. The diagnosis of head injury requires a classification based on computed axial tomography. J Neurotrauma 1992;9:287-92.
- 14. Andrews PJ, Sleeman DH, Statham PF, McQuatt A, Corruble V, Jones PA, et al. Predicting recovery in patients suffering from traumatic brain injury by using admission variables and physiological data: a comparison between decision tree analysis and logistic regression. J Neurosurg 2002;97:326-36.
- 15. Marmarou A. Conduct of head injury trials in the United States: the American Brain Injury Consortium (ABIC). Acta Neurochir Suppl 1996;66:118-21.
- 16. Diringer MN, Videen TO, Yundt K, Zazulia AR, Aiyagari V, Dacey RG Jr, et al. Regional cerebrovascular and metabolic effects of hyperventilation after severe traumatic brain injury. J Neurosurg 2002;96:103-8.
- 17. Doerfler A, Forsting M, Reith W, Staff C, Heiland S, Schäbitz WR, et al. Decompressive craniectomy in a rat model of "malignant" cerebral hemispheric stroke: experimental support for an aggressive therapeutic approach. J Neurosurg 1996;85:853-9.
- 18. Marshall LF. Head injury: recent past, present, and future. Neurosurgery 2000;47:546-61.
- 19. Oertel M, Kelly DF, Lee JH, McArthur DL, Glenn TC, Vespa P, et al. Efficacy of hyperventilation, blood pressure elevation, and metabolic suppression therapy in controlling intracranial pressure after head injury. J Neurosurg 2002;97:1045-53.
- 20. Piek J. Decompressive surgery in the treatment of traumatic brain injury. Curr Opin Crit Care 2002;8:134-8.
- 21. Fisher CM, Ojemann RG. Bilateral decompressive craniectomy for worsening coma in acute subarachnoid hemor-

rhage. Observations in support of the procedure. Surg Neurol 1994;41:65-74.

- 22.Jaeger M, Soehle M, Meixensberger J. Effects of decompressive craniectomy on brain tissue oxygen in patients with intracranial hypertension. J Neurol Neurosurg Psychiatry 2003;74:513-5.
- 23. Jourdan C, Convert J, Mottolese C, Bachour E, Gharbi S, Artru F. Hemicraniectomy and intracranial hypertension. Neurochirurgie 1993;39:304-10.
- 24. Koh MS, Goh KY, Tung MY, Chan C. Is decompressive craniectomy for acute cerebral infarction of any benefit? Surg Neurol 2000;53:225-30.
- 25. Akyuz M, Ucar T, Acikbas C, Kazan S, Yilmaz M, Tuncer R. Effect of early bilateral decompressive craniectomy on outcome for severe traumatic brain injury. Turk Neurosurg 2010;20:382-9.
- 26. Gerl A, Tavan S. Bilateral craniectomy in the treatment of severe traumatic brain edema. [Article in German] Zentralbl Neurochir 1980;41:125-38.
- 27. Kazan S, Tuncer R, Karasoy M, Rahat O, Saveren M. Posttraumatic bilateral diffuse cerebral swelling. Acta Neurochir (Wien) 1997;139:295-302.
- 28. Marshall LF, Gautille T, Klauber MR, Eisenberg HM, Jane JA, Luerssen TG, et al. Report on the traumatic coma data bank: The outcome of severe closed head injury. J Neurosurg 1991;75(Suppl):28-36.
- 29. Luerssen TG, Klauber MR, Marshall LF. Outcome from head injury related to patient's age. A longitudinal prospective study of adult and pediatric head injury. J Neurosurg 1988;68:409-16.
- 30. Demetriades D, Kuncir E, Velmahos GC, Rhee P, Alo K, Chan LS. Outcome and prognostic factors in head injuries with an admission Glasgow Coma Scale score of 3. Arch Surg 2004;139:1066-8.

- 31. Lieberman JD, Pasquale MD, Garcia R, Cipolle MD, Mark Li P, Wasser TE. Use of admission Glasgow Coma Score, pupil size, and pupil reactivity to determine outcome for trauma patients. J Trauma 2003;55:437-43.
- 32. Tien HC, Cunha JR, Wu SN, Chughtai T, Tremblay LN, Brenneman FD, et al. Do trauma patients with a Glasgow Coma Scale score of 3 and bilateral fixed and dilated pupils have any chance of survival? J Trauma 2006;60:274-8.
- 33. Chamoun RB, Robertson CS, Gopinath SP. Outcome in patients with blunt head trauma and a Glasgow Coma Scale score of 3 at presentation. J Neurosurg 2009;111:683-7.
- 34. Cruz J, Minoja G, Okuchi K. Major clinical and physiological benefits of early high doses of mannitol for intraparenchymal temporal lobe hemorrhages with abnormal pupillary widening: a randomized trial. Neurosurgery 2002;51:628-38.
- 35. Ucar T, Akyuz M, Kazan S, Tuncer R. Role of decompressive surgery in the management of severe head injuries: prognostic factors and patient selection. J Neurotrauma 2005;22:1311-8.
- 36. Hatashita S, Hoff JT. The effect of craniectomy on the biomechanics of normal brain. J Neurosurg 1987;67:573-8.
- 37. Juul N, Morris GF, Marshall SB, Marshall LF. Intracranial hypertension and cerebral perfusion pressure: influence on neurological deterioration and outcome in severe head injury. The Executive Committee of the International Selfotel Trial. J Neurosurg 2000;92:1-6.
- Rosner MJ, Rosner SD, Johnson AH. Cerebral perfusion pressure: management protocol and clinical results. J Neurosurg 1995;83:949-62.
- Young JS. Cerebral perfusion pressure or intracranial pressure? J Neurosurg 2000;92:191-2.
- 40. McKinley BA, Parmley CL, Tonneson AS. Standardized management of intracranial pressure: a preliminary clinical trial. J Trauma 1999;46:271-9.