Experimental Study





Deneysel Çalışma doi: 10.5505/tjtes.2013.32458

The effects of lornoxicam on brain edema and blood brain barrier following diffuse traumatic brain injury in rats

Lornoksikamın sıçanlarda diffüz travmatik beyin hasarında beyin ödemi ve kan beyin bariyeri üzerine etkileri

İsmet TOPÇU,¹ Gül GÜMÜŞER,² Eda BAYRAM,¹ Feray ARAS,² İsmail ÇETİN,¹ Cüneyt TEMİZ,³ Melek ÇİVİ¹

BACKGROUND

In this experiment, the effects of lornoxicam on brain edema and the blood brain barrier (BBB) following diffuse traumatic brain injury (TBI) were studied.

METHODS

Twenty adult male Wistar albino rats were anesthetized, and experimental closed head trauma was induced by the Marmarou method. After head injury, the rats were randomly divided into two groups: Group I was the control group, to which 2 ml saline was administered intraperitoneally, and Group II was the lornoxicam group, to which 2 ml 1.3 mg kg⁻¹ lornoxicam was administered intraperitoneally. Twenty-four hours after head trauma, 99 mTc pentetate (DTPA) was injected at a dose of 37 MBq, and posterior planar images of each rat were obtained using an Infinia gamma camera. After imaging of BBB permeability, brain tissues were dissected from the cranium. The brain water content (BWC) of each sample was calculated using the wet-dry method.

RESULTS

The lesion/background (L/b) ratio of Group I was 3.76 ± 0.46 and 3.02 ± 0.66 for early (5th min) and late (60th min) imaging, respectively. In Group II, the L/b ratios were 3.52 ± 0.96 and 2.63 ± 0.63 for early and late imaging, respectively (p>0.05). BWC was 79.6±2.5% and 77.5±1.1% for Groups I and II, respectively (p<0.05).

CONCLUSION

In this rat model of TBI, lornoxicam reduced brain edema but did not affect BBB permeability.

Key Words: Blood brain barrier; brain edema; lornoxicam; traumatic brain injury.

AMAÇ

Bu çalışmada diffüz travmatik beyin hasarı (TBH) sonrası, lornoksikamın kan beyin bariyeri (KBB) ve beyin ödemi üzerine etkileri araştırıldı.

GEREÇ VE YÖNTEM

Yirmi erişkin erkek Wistar albino sıçana anestezi uygulaması sonrası Marmarou yöntemi ile deneysel kapalı kafa travması oluşturuldu. Kafa travması sonrası sıçanlar randomize olarak iki gruba ayrıldı: Grup I intraperitoneal yolla 2 mL salin uygulanan kontrol grubu ve Grup II intraperitoneal yolla 2 mL 1.3 mg kg⁻¹ lornoksikam verilen lornoksikam grubu. Kafa travmasından 24 saat sonra 99 mTc pentetate (DTPA) 37 MBq dozda verildi ve her bir sıçanın posterior planar görüntüsü bir Infinia gama kamera kullanılarak elde edildi. KBB permebilitesinin görüntülenmesi sonrası beyin dokuları kranyumdan disseke edildi. Tüm örneklerin beyin su içeriği (BSI) ıslak-kuru metodu ile hesaplandı.

BULGULAR

Grup I lesion/background (L/b) oranları erken dönem (5. dk) $3,76\pm0,46$ ve geç dönem (60. dk) $3,02\pm0,66$ idi. Grup II L/b oranları erken dönem $3,52\pm0,96$, geç dönem $2,63\pm0,63$ olarak saptandı (p>0,05). BSC Grup I'de %79,6±2,5 ve Grup II'de %77,5±1,1 idi (p<0,05).

SONUÇ

Bu TBH sıçan modelinde lornoksikamın beyin ödemini azalttığı ancak KBB geçirgenliğini etkilemediği görülmüştür.

Anahtar Sözcükler: Kan beyin bariyeri; beyin ödemi; lornoksikam; travmatik beyin hasarı.

Departments of ¹ Anesthesiology and Intensive Care,	Celal Bayar Üniversitesi Tıp Fakültesi, ¹ Anesteziyoloji ve Yoğun Bakım
² Nuclear Medicine, ³ Neurosurgery,	Anabilim Dalı, ² Nükleer Tıp Anabilim Dalı,
Celal Bayar University Faculty of Medicine, Manisa, Turkey.	³ Nöroşirürji Anabilim Dalı, Manisa.

Correspondence *(Îletişim)*: İsmet Topçu, M.D. Güzelyurt Mahallesi, Tarzan Bulvarı, No: 88, Öncü Sitesi, 45030 Manisa, Turkey. Tel: +90 - 236 - 236 03 30 / 1006 e-mail *(e-posta)*: topcuismet@yahoo.com Head trauma frequently results in death or in critical conditions that lead to long-term disability and rehabilitative treatment. Brain injuries are found in approximately 85% of victims who die in traffic accidents.^[1] The overall mortality rate due to severe head trauma is 35%, and this is generally due to cerebral edema and increased intracranial pressure.^[2]

The primary tissue damage caused by the mechanical effects of head trauma cannot be treated,^[3] but efforts are made to modify the processes and minimize the consequences of secondary brain injury that occurs within minutes, hours, or days after the trauma. ^[4-6] Posttraumatic brain edema is one of the pathophysiologic events occurring late as a secondary injury mechanism, and is thought to be generated in part by vasogenic edema due to blood brain barrier (BBB) breakdown and in part by cytotoxic edema.^[7]

Increases in brain cyclooxygenase-2 (COX-2) are associated with the central inflammatory response and delayed neuronal death, both of which cause secondary insults after traumatic brain injury (TBI). ^[8,9] Non-steroidal anti-inflammatory drugs (NSAIDs) have been shown to be neuroprotective in models of brain injury.^[10,11] Lornoxicam is a potent analgesic and NSAID that inhibits COX-1/COX-2 in a balanced fashion; it is well tolerated and suitable for parenteral administration.

In this experimental study, the effects of lornoxicam on the BBB and development of brain edema in a rat model of diffuse TBI are elucidated.

MATERIALS AND METHODS

The research protocol was approved by our University's Committee on the Humane Care of Laboratory Animals. Twenty adult male Wistar albino rats, each weighing 220-250 g, were maintained under controlled environmental conditions (temperature 22 °C, humidity 65%, and light-dark cycle 12 hour (h):12 h) for a minimum of 4 days. All rats were fasted for 18 h before the experiments but were allowed free access to water until 20-30 minutes (min) before the start of the experiment. All experiments were started between 10 a.m. - 11 a.m.

After anesthesia with thiopental (30 mg kg⁻¹ intraperitoneal [IP]), a median line scalp incision was made and the periosteum opened. A 10 mm diameter metal disc was glued to the cranium in the midline at the intersection of the coronal and lambdoid sutures. Diffuse closed head injury was induced by the method of Marmarou et al.^[12] using a 450 g - 2 m weight-height impact onto the metal disc on the intact skull of the rats.

Twenty-four hours after head injury, the rats were randomly placed into one of two groups: Group I

(n=10) served as the control group, to which 2 ml saline was administered IP, and Group II (n=10) was the lornoxicam group, to which 2 ml 1.3 mg kg⁻¹ lornoxicam was administered IP. Twenty-four hours after the head trauma, 99mTc pentetate (DTPA) was injected via a 24-gauge cannula in the femoral vein at a dose of 37 MBq, and posterior planar images of each rat in the supine position were obtained with an Infinia gamma camera (GE Healthcare, Tirat, Hacermel, Israel) using a low-energy, high-resolution parallel-hole collimator with a 20% energy window centered at 140 keV. The field of view was a 256x256 matrix and had a scale of 5 zoom. Two images were obtained from each rat: one 5 min after isotope injection (early) and one 60 min after isotope injection (late). The ratios of proportional background were estimated using region-of-interest (ROI) analysis. ROIs were drawn to brain-to-background ratios (lesion/ background [L/b]).

After imaging of BBB permeability, rats were sacrificed by cervical dislocation, and brain tissues were removed from the cranium atraumatically. Tissue samples were weighed separately and then dried to a constant weight at 105 °C for 24 h. The brain water content (BWC) of each sample was calculated using wet-dry method: BWC%= 100x (wet weight - dry weight)/wet weight.

Statistical analyses were performed using Mann-Whitney U-test for significant differences between two groups. Statistical analyses were performed using the Statistical Package for the Social Sciences (SPSS) for Windows[®] version 14.0 (SPSS Inc., Chicago, IL, USA). Results are expressed as mean \pm SD. P values less than 0.05 were considered to be statistically significant.

RESULTS

Regarding BBB analysis, L/b in Group I was 3.76 ± 0.46 (early) and 3.02 ± 0.66 (late) and in Group II was 3.52 ± 0.96 (early) and 2.63 ± 0.63 (late) (p>0.05). Differences between groups at each time point were not significant, but BBB permeability decreased between the early and late periods within groups (p<0.05, Table 1).

Regarding brain edema, BWC was $79.56\pm2.5\%$ in Group I and $77.47\pm1.05\%$ in Group II (p<0.05, Table 1). Early and late brain-to-background ratios are shown in Table 1. Examples of bio-distribution of Tc99m DTPA in dynamic and static (60th min) images are shown in Figure 1.

DISCUSSION

In this experimental model, we found a significant decrease in brain edema and non-significant decrease in BBB permeability when lornoxicam was adminis-

Table 1. Brain-to-background ratios and BWC of groups (mean±SD)			
	Group I (control) n=10	Group II (lornoxicam) n=10	р
Brain-to-background activity ratios (L/bg)			
Early (5 min)	3.76±0.46	3.52±0.96	0.47
Late (60 min)	3.02±0.66	2.63±0.63	0.19
Brain water content (BWC)	79.56±2.5	77.47±1.05	0.026*
* p<0.05, when compared with between groups.			

tered after TBI. The Marmarou mechanism for producing brain injury creates clinical features of diffuse axonal injury, biochemical characteristics of trauma, and brain edema 6-24 h after the trauma.^[12] While the Marmarou model may not create all of the pathophys-

iological changes that are observed in head trauma patients, it is a standard model for testing therapies (some even later tested in Phase III trials in humans) for preventing or treating secondary brain injury after TBI.

The BBB is a highly selective barrier that prevents the passage of many substances from the blood into the extracellular fluid of the brain, or into the brain cells, and vice versa. The increase in BWC after trauma is thought to be related to vasogenic edema due to disruption of the BBB. Although use of the spectrophotometric measurement of Evans blue in brain tissue for BBB analysis is very popular,^[7,13] its methodological problems in previous studies may have contributed to over-estimates of tracer levels in the brain.^[14,15] In our study, 99mTc pentetate, a non-diffusible tracer for the evaluation of BBB permeability, was used for assessing the integrity of the BBB. 99mTc pentetate penetrates the BBB only if the BBB has been disrupted. 99mTc-DTPA was also used in the past for brain scintigraphy to detect brain infarcts as well as brain metastases [16,17]

Following TBI, arachidonic acid leaks from cell membranes and is converted into prostaglandins by cvclooxvgenase. In animal experiments, prostaglandins have been found to increase in brain tissue after trauma.^[9,18] COX-2 is a primary inflammatory mediator that converts arachidonic acid from damaged membranes into vasoactive prostaglandins, producing reactive oxygen species in the process.^[8,18,19] Following TBI, these free radicals damage neural membranes, white matter, and the tight junctions that form the BBB. Peroxidative reactions may also be implicated in the progressive vascular damage that affects autoregulation and leads to arteriolar spasm and thrombosis. Thus, products of COX-2 likely play a role in secondary responses that may result in increased intracranial pressure, vasospasm, and ischemia, resulting in worsened outcomes.

Although COX-2 induction following TBI may result in selective beneficial responses, chronic COX-2 production may contribute to free radical-mediated cellular damage, vascular dysfunction, and alterations in cellular metabolism. These may cause secondary in-

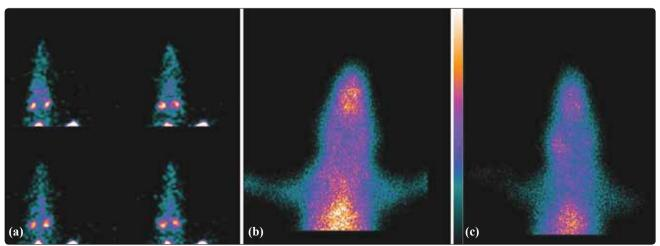

Fig. 1. (a) In vivo single-photon dynamic imaging of biodistribution of Tc99m DTPA. (b, c) The biodistribution and uptake of Tc99m DTPA were confirmed by in vivo static imaging (60th min). (Color figure can be viewed in the online issue, which is available at www.tjtes.org).

juries to the brain that worsen behavioral outcome.^[18] If the initial phase of COX-2 expression is beneficial, then delayed pharmacological treatment with steroids or COX-2-specific inhibitors could result in better outcomes, and may lead to new clinical treatment paradigms.^[18]

Many studies have been performed in recent years using COX inhibitors to prevent cerebral damage after head trauma.^[10,11] Major targets of COX inhibition are cerebral vasculature, COX-2 release from neurons and neuroinflammatory response.^[20] Studies have found that all three targets can be modified with appropriate treatment. Indomethacin significantly reduces the incidence of post-ischemic BBB disruption in the early period but does not have a significant effect on post-ischemic brain edema.^[10] *In vivo*, rofecoxib has been found to prevent excitotoxic neuronal damage.^[11] Meloxicam, a COX-2 inhibitor, has been found to preserve BBB permeability, decrease anti-inflammatory activity, and decrease brain edema in a model of diffuse TBI.^[21]

The central nervous system inflammatory reaction occurring after aneurysmal subarachnoid hemorrhage and intracerebral hemorrhage involves the upregulation of numerous cytokines and prostaglandins.^[22,23] After intracerebral hemorrhage, COX inhibition with celecoxib, a selective COX-2 inhibitor, decreases brain edema, inflammation, and perihematomal cell death by decreasing generation of prostaglandin E2.^[23]

This is the first study in the literature to test the effects of lornoxicam on brain edema and BBB permeability in an animal model of TBI. In this model, lornoxicam reduced brain edema but did not have a significant effect on BBB permeability.

Conflict-of-interest issues regarding the authorship or article: None declared.

REFERENCES

- Adams JH, Doyle D, Ford I, Gennarelli TA, Graham DI, McLellan DR. Diffuse axonal injury in head injury: definition, diagnosis and grading. Histopathology 1989;15:49-59.
- Lu J, Marmarou A, Choi S, Maas A, Murray G, Steyerberg EW; Impact and Abic Study Group. Mortality from traumatic brain injury. Acta Neurochir Suppl 2005;95:281-5.
- McIntosh TK. Novel pharmacologic therapies in the treatment of experimental traumatic brain injury: a review. J Neurotrauma 1993;10:215-61.
- 4. McIntosh TK, Juhler M, Wieloch T. Novel pharmacologic strategies in the treatment of experimental traumatic brain injury: 1998. J Neurotrauma 1998;15:731-69.
- 5. Faden AI, Salzman S. Pharmacological strategies in CNS trauma. Trends Pharmacol Sci 1992;13:29-35.
- 6. Golding EM. Sequelae following traumatic brain injury.

- 7. Esen F, Erdem T, Aktan D, Kalayci R, Cakar N, Kaya M, et al. Effects of magnesium administration on brain edema and blood-brain barrier breakdown after experimental traumatic brain injury in rats. J Neurosurg Anesthesiol 2003;15:119-25.
- Ellis EF, Police RJ, Rice LY, Grabeel M, Holt S. Increased plasma PGE2, 6-keto-PGF1 alpha, and 12-HETE levels following experimental concussive brain injury. J Neurotrauma 1989;6:31-7.
- 9. Dewitt DS, Kong DL, Lyeth BG, Jenkins LW, Hayes RL, Wooten ED, et al. Experimental traumatic brain injury elevates brain prostaglandin E2 and thromboxane B2 levels in rats. J Neurotrauma 1988;5:303-13.
- 10. Ting P. Indomethacin attenuates early postischemic vasogenic edema and cerebral injury. Adv Neurol 1990;52:119-26.
- 11. Hewett SJ, Silakova JM, Hewett JA. Oral treatment with rofecoxib reduces hippocampal excitotoxic neurodegeneration. J Pharmacol Exp Ther 2006;319:1219-24.
- 12. Marmarou A, Foda MA, van den Brink W, Campbell J, Kita H, Demetriadou K. A new model of diffuse brain injury in rats. Part I: Pathophysiology and biomechanics. J Neurosurg 1994;80:291-300.
- Chan PH, Yang GY, Chen SF, Carlson E, Epstein CJ. Coldinduced brain edema and infarction are reduced in transgenic mice overexpressing CuZn-superoxide dismutase. Ann Neurol 1991;29:482-6.
- 14. Louin G, Marchand-Verrecchia C, Palmier B, Plotkine M, Jafarian-Tehrani M. Selective inhibition of inducible nitric oxide synthase reduces neurological deficit but not cerebral edema following traumatic brain injury. Neuropharmacology 2006;50:182-90.
- 15. Habgood MD, Bye N, Dziegielewska KM, Ek CJ, Lane MA, Potter A, et al. Changes in blood-brain barrier permeability to large and small molecules following traumatic brain injury in mice. Eur J Neurosci 2007;25:231-8.
- 16. Barth A, Haldemann AR, Reubi JC, Godoy N, Rösler H, Kinser JA, et al. Noninvasive differentiation of meningiomas from other brain tumours using combined 111Indiumoctreotide/99mtechnetium-DTPA brain scintigraphy. Acta Neurochir (Wien) 1996;138:1179-85.
- 17. Lorberboym M, Lampl Y, Sadeh M. Correlation of 99mTc-DTPA SPECT of the blood-brain barrier with neurologic outcome after acute stroke. J Nucl Med 2003;44:1898-904.
- Strauss KI, Barbe MF, Marshall RM, Raghupathi R, Mehta S, Narayan RK. Prolonged cyclooxygenase-2 induction in neurons and glia following traumatic brain injury in the rat. J Neurotrauma 2000;17:695-711.
- Kontos HA, Dietrich WD, Wei EP, Ellis EF, Povlishock JT. Abnormalities of the cerebral microcirculation after traumatic injury: the relationship of hypertension and prostaglandins. Adv Exp Med Biol 1980;131:243-56.
- 20. Hurley SD, Olschowka JA, O'Banion MK. Cyclooxygenase inhibition as a strategy to ameliorate brain injury. J Neurotrauma 2002;19:1-15.
- 21. Hakan T, Toklu HZ, Biber N, Ozevren H, Solakoglu S, Demirturk P, et al. Effect of COX-2 inhibitor meloxicam against traumatic brain injury-induced biochemical, histopathological changes and blood-brain barrier permeability.

Neurol Res 2010;32:629-35.

- 22. Ayer R, Jadhav V, Sugawara T, Zhang JH. The neuroprotective effects of cyclooxygenase-2 inhibition in a mouse model of aneurysmal subarachnoid hemorrhage. Acta Neurochir Suppl 2011;111:145-9.
- 23. Chu K, Jeong SW, Jung KH, Han SY, Lee ST, Kim M, et al. Celecoxib induces functional recovery after intracerebral hemorrhage with reduction of brain edema and perihematomal cell death. J Cereb Blood Flow Metab 2004;24:926-33.