Case Report Olgu Sunumu

Spontaneous resolution of a large chronic subdural hematoma: a case report and review of the literature

Geniş kronik subdural hematomun spontan rezolüsyonu: Olgu sunumu ve literatürün gözden geçirilmesi

Ethem GÖKSU, Mahmut AKYÜZ, Tanju UÇAR, Saim KAZAN

Spontaneous resolution of a chronic subdural hematoma has been reported rarely in the literature. We present herein the case of a 35-year-old patient with spontaneous resolution of a large chronic subdural hematoma, the volume of which was measured as approximately 76.5 ml on magnetic resonance imaging. No pathology was determined on neurological examination. Neither cerebral angiography nor EEG showed any abnormality. We discuss the possible relation between mechanisms of physio-pathogenesis and spontaneous resolution of chronic subdural hematomas, and also present the patient characteristics together with the other literature data.

Key Words: Chronic subdural hematoma; spontaneous resolution.

Kronik subdural hematomun spontan rezolüsyonu literatürde nadir olarak bildirilmektedir. Bu yazıda, otuz beş yaşındaki bir erkek olgunun manyetik rezonans görüntüleme incelemesinde hacmi yaklaşık olarak 76,5 ml ölçülen geniş bir kronik subdural hematomun spontan rezolüsyonu sunuldu. Hastanın nörolojik incelemesinde patolojik bulguya rastlanmadı, serebral anjiyografi ve EEG incelemeleri normal bulundu. Kronik subdural hematomların fizyopatogenezindeki olası mekanizmalar, spontan rezolüsyonu diğer literatür bilgileri eşliğinde tartışıldı.

Anahtar Sözcükler: Kronik subdural hematom; spontan rezolüsyon.

Chronic subdural hematomas most frequently occur in the elderly and in infants. Head injury is the most common cause of this lesion, but several predisposing factors such as coagulopathy, alcoholism, cerebrospinal fluid shunt procedures, vascular malformations, seizure disorders, and metastatic tumors must also be considered. Their natural history, physio-pathogenesis and possible resolution mechanisms are still controversial. Surgical results of chronic subdural hematomas are also highly satisfactory. In the literature, occasional case reports have been presented about spontaneous resolution of chronic subdural hematomas. [1.6,7]

In this report, we present a case with spontaneously resolved chronic subdural hematoma and we discuss the other relevant data in the literature.

CASE REPORT

A 35-year-old, left-handed man without no chronic illness struck the ball with his head in a football game, after which he complained of transient headache. A month later, he suffered speech disturbance with paraesthesias on his left arm transiently twice a month. He had been asymptomatic for a month when he presented to our facility. We did not find any pathology on neurologic examination. Magnetic resonance imaging (MRI) revealed right frontoparietal chronic subdural hematoma measuring approximately 76.5 ml; there was no midline shift except for mild compression of the right ventricle (Fig. 1). Neither cerebral angiography nor EEG showed any abnormality (Fig. 2). Interestingly, he had been going about his daily activities and had

 $\begin{array}{c} \mbox{Department of Neurosurgery, Akdeniz University Faculty of Medicine,} \\ \mbox{Antalya, Turkey.} \end{array}$

Akdeniz Üniversitesi, Tıp Fakültesi, Nöroşirürji Anabilim Dalı, Antalya.

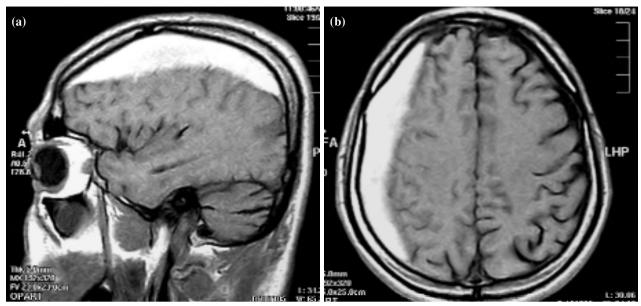

Fig. 1. Right frontoparietal hyperintense images on T1-weighted MRI scans, sagittal (a) and axial (b) views at initial presentation.

also been participating in exhausting sports such as squash and trekking just prior to admission. The patient was observed expectantly since he was asymptomatic, and at the end of a 135-day follow-up period, the hematoma had resolved completely on MRI scans (Fig. 3). A graphical correlation was carried out showing the relationship between time and hematoma volume resolution (Fig. 4).

DISCUSSION

Chronic subdural hematomas are usually enlarging and organizing lesions but they may resolve or calcify rarely. By definition, these lesions are at least three weeks old and can be verified when typically dark, liquefied hematoma fluid and a capsule forma-

tion are demonstrated at operation. [7] Grumme et al. [3] also classified chronic subdural hematomas in three types according to computerized tomography (CT) findings: hematomas with lower attenuation values than brain tissue, nonhomogeneous hematomas with elements of differing densities, and hematomas with the same density as brain tissue. Some chronic subdural hematomas have arisen from traumatic subdural hygromas and also from acute subdural hematomas. [8-10]

Various theories have been suggested to explain the mechanisms of formation and resolution of chronic subdural hematomas. In 1981, Kawano and Suzuki^[4] stated that the modified smooth-muscle

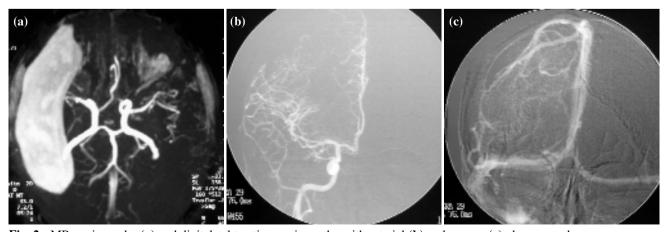

Fig. 2. MR angiography (a) and digital subtraction angiography with arterial (b) and venous (c) phases are shown.

96 Ocak - January 2009

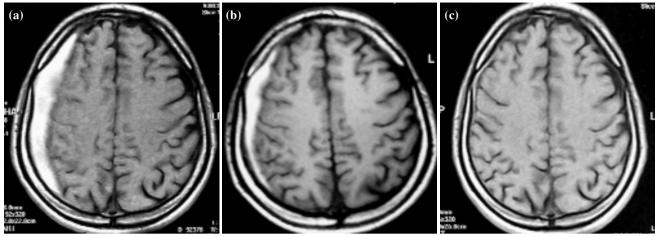

Fig. 3. Axial MRI sections taken 19 (a), 44 (b), and 135 days (c) after presentation showed the decreasing volume of the hematoma.

cells in the outer membrane might play a role in the resolution of chronic subdural hematoma, since the cells produce collagen that reinforces the membrane and reduces its fragility. In 1983, Yamashima et al.[5] investigated, by electron microscopy, the structure of macrocapillaries, also called 'sinusoid', in the outer membrane of subdural hematomas. They suggested that endothelial gap junctions of macrocapillaries in the outer membrane play an important role in the leakage of blood, causing enlargement of chronic subdural hematomas by microhemorrhages and increased fibrinolytic activity. The endothelial gap junctions are sometimes bridged by platelets, reducing microhemorrhages and the size of the subdural hematoma.^[5] Nakamura et al.^[11] stated that the decreased fibrinolytic activity of the hematoma capsule and of the fluid might have caused a spontaneous resolution.

In 1987, Giuffrè^[12] suggested that hormonal factors, in addition to mechanical, hematogenic and vasogenic factors, could play an important role in the pathogenesis of these hematomas. In an experimen-

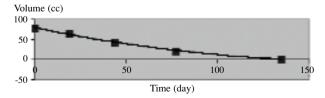

Fig. 4. Graphical correlation between decreasing hematoma volume and time. At initial presentation, and at 19, 44, 77, and 135 days, hematoma volume was calculated on MRI scans as 76.5, 65, 41.5, 21 and 0 ml, respectively.

tal study, Glover and Labadie^[2] proposed that corticosteroids inhibited the formation of protein-permeable membrane, decreasing the size of chronic subdural hematoma. Recently, Lee^[13] postulated that maturation of the neomembrane and stabilization of the neovasculature might eventually result in spontaneous resolution.

Some case examples have also been presented in the literature (Table 1). Naganuma et al. [7] presented four cases and stated that patients who have no or mild clinical signs and lesions with the characteristics of small size, low or isodensity and ventricular dilatation on CT scan, could have shown spontaneous resolution. Horikoshi et al. [6] observed four cases and all spontaneously resolving lesions were asymptomatic or only caused mild transient headache, were located in the frontal region, and did not show severe mass effect on CT scan. Parlato et al.[1] presented five patients and postulated that age over 70 years, worsening mental function, the presence of brain atrophy, and the absence of clinical and radiological findings facilitate choosing conservative therapy.

Table 1. Literature data about spontaneously resolved chronic subdural hematomas

Cases	Resolution time (day)
4	78-231
4	30-360
5	42-50
1	135
	4

Cilt - Vol. 15 Sayı - No. 1

In our case, several clinical features such as mild symptoms, frontal localization and no significant mass effect correlated with the data of other reports; however, our patient was unusual because he was young, athletic, had no chronic illness, and his lesion resulted from only a slight head trauma. Our interest in this case is because of its benign clinical course and the absence of severe mass effect or midline shift despite the large-volume hematoma. Since there was no neovascularization on angiography and the patient could proceed with his daily routine and sports activities, conservative therapy was the logical approach for this pathology, except that it was not cost-effective. The patient also did not have to risk any possible complications of surgery. Finally, unlike classically known lesions that enlarge, chronic subdural hematomas may resolve spontaneously in rare patients having several clinical and radiological parameters.

REFERENCES

- Parlato C, Guarracino A, Moraci A. Spontaneous resolution of chronic subdural hematoma. Surg Neurol 2000;53:312-7.
- Glover D, Labadie EL. Physiopathogenesis of subdural hematomas. Part 2: Inhibition of growth of experimental hematomas with dexamethasone. J Neurosurg 1976;45:393-7.
- 3. Grumme TH, Lanksch W, Aulich A. The diagnosis of chronic subdural hematoma by computerized axial tomography. In: Lanksch W, Kazner E, editors. Cranial computerized tomography. Berlin: Springer-Verlag; 1976. p. 337-41.

- 4. Kawano N, Suzuki K. Presence of smooth-muscle cells in the subdural neomembrane. J Neurosurg 1981;54:646-51.
- 5. Yamashima T, Yamamoto S, Friede RL. The role of endothelial gap junctions in the enlargement of chronic subdural hematomas. J Neurosurg 1983;59:298-303.
- Horikoshi T, Naganuma H, Fukasawa I, Uchida M, Nukui H. Computed tomography characteristics suggestive of spontaneous resolution of chronic subdural hematoma. Neurol Med Chir (Tokyo) 1998;38:527-33.
- 7. Naganuma H, Fukamachi A, Kawakami M, Misumi S, Nakajima H, Wakao T. Spontaneous resolution of chronic subdural hematomas. Neurosurgery 1986;19:794-8.
- Koizumi H, Fukamachi A, Wakao T, Tasaki T, Nagaseki Y, Yanai Y. Traumatic subdural hygromas in adults--on the possibility of development of chronic subdural hematoma (author's transl). Neurol Med Chir (Tokyo) 1981;21:397-406
- Miyazaki S, Ohmori H, Kanazawa Y, Munekata K, Fukushima H, Kamata K. The pathogenesis of chronic subdural hematoma-sequential study with computerized tomography (author's transl). Neurol Med Chir (Tokyo) 1980;20:875-81.
- 10. Yoshimasu N, Tamura A, Wakai S, Yoshimoto S. Evolution from acute subdural hemorrhage to chronic subdural hematoma -observation of subdural hematoma by computerized tomography (author's transl). No Shinkei Geka 1981;9:1025-31.
- Nakamura N, Ogawa T, Hashimoto T, Yuki K, Kobayashi S. Reevaluation on resolving subdural hematoma (author's transl). Neurol Med Chir (Tokyo) 1981;21:491-500.
- 12. Giuffrè R. Physiopathogenesis of chronic subdural hematomas: a new look to an old problem. Riv Neurol 1987;57:298-304.
- 13. Lee KS. Natural history of chronic subdural haematoma. Brain Inj 2004;18:351-8.

98 Ocak - *January* 2009