# Cordycepin prevents postoperative formation of intra-abdominal adhesion in a rat model: An experimental study

Serkan Arslan, M.D.,<sup>1</sup> Hikmet Zeytun, M.D.,<sup>1</sup> Erol Basuguy, M.D.,<sup>1</sup> İbrahim İbiloğlu, M.D.,<sup>2</sup> İbrahim Uygun, M.D.,<sup>1</sup> Ahmet Yılmaz, M.D.,<sup>3</sup> İlhan Tan, M.D.,<sup>4</sup> Gülten Toprak, M.D.<sup>5</sup>

<sup>1</sup>Department of Pediatric Surgery, Dicle University Faculty of Medicine, Diyarbakır-*Turkey* <sup>2</sup>Department of Pathology, Dicle University Faculty of Medicine, Diyarbakır-*Turkey* <sup>3</sup>Department of Family Medicine, Dicle University Faculty of Medicine, Diyarbakır-*Turkey* <sup>4</sup>Department of Pediatrics, Dicle University Faculty of Medicine, Diyarbakır-*Turkey* <sup>5</sup>Department of Biochemistry, Dicle University Faculty of Medicine, Diyarbakır-*Turkey* 

# ABSTRACT

BACKGROUND: The aim of the present study was to investigate whether cordycepin prevented adhesion formation in a rat model.

**METHODS:** Rats were randomly assigned to 3 groups of 10 rats. Control group: The absence of adhesion was confirmed via laparotomy. Adhesion group: The cecum was removed from the abdomen and scraped with a dry gauze bandage until petechial hemorrhagic foci developed. Cordycepin group: The same surgical procedure was performed as in the adhesion group, and 10 mg/kg cordycepin was administered intraperitoneally. After 15 days, the rats were sacrificed humanely via cardiac blood withdrawal under anesthesia. The rats were then analyzed morphologically and histopathologically, and hydroxyproline (OH-p) and malondialdehyde (MDA) levels were measured.

**RESULTS:** Macroscopic analysis revealed significantly less adhesion in the cordycepin group than in the adhesion group (p<0.01). Furthermore, significant histopathological improvement was also evident in the cordycepin group compared to the adhesion group (p<0.05). The levels of OH-p and MDA in blood and tissue were higher in the adhesion group than in the control group, and lower in the cordycepin group than the adhesion group. Interestingly, MDA level was significantly lower (blood: p<0.05; tissue: p<0.01) in the cordycepin group than in the adhesion group, whereas only tissue OH-p was significantly lower in the cordycepin group compared with the adhesion group (p<0.05). One rat in both adhesion group and cordycepin group died postoperatively.

**CONCLUSION:** Results indicated that cordycepin effectively reduced adhesion in a rat abrasion model. Thus, this agent may be valuable to prevent postoperative adhesion.

Keywords: Abdominal; adhesion; cordycepin, experimental; rat; study.

# **INTRODUCTION**

Postoperative adhesion is a major complication observed after abdominopelvic surgery. Adhesion may cause infertility,

Address for correspondence: Serkan Arslan, M.D. Dicle Üniversitesi Tıp Fakültesi, Çocuk Cerrahi Anabilim Dalı, Diyarbakır, Turkey Tel: +90 412 - 248 80 01 E-mail: drserkanarslan@hotmail.com Submitted: 01.05.2016 Ulus Travma Acil Cerrahi Derg Accepted: 08.11.2016 2017;23(4):273–278 doi: 10.5505/tjtes.2016.48979

Copyright 2017 TJTES abdominal or pelvic pain, or obstruction.<sup>[1,2]</sup> Recently, new surgical techniques, mucosal barriers, and many therapeutic agents, including progesterone, curcumin, methylene blue, vitamin E, surfactants, and hyperbaric oxygen, have been developed in efforts to prevent adhesion, but the work continues. <sup>[1,3-6]</sup> Cordycepin, an adenosine analogue initially isolated in China in 1964, has been demonstrated to have a variety of biological functions, and is used to treat various medical conditions. Cordycepin has fibrinolytic, anti-apoptotic, antioxidant, anti-inflammatory, antimicrobial, immunomodulatory, nephroprotective, and hepatoprotective effects. It has been used as an herbal tonic in traditional Chinese medicine.<sup>[7-9]</sup>

Adhesion is an important problem for surgeons and has been the subject of many experimental and clinical studies using various parameters. Malondialdehyde (MDA) is a by-product

Grade		
0 Com	lete absence of adhesion	Insubstantial adhesion
I Single	band of adhesions between the viscera or from 1 viscus to the abdominal wall	Insubstantial adhesion
2 Two	ands, either between the viscera or from the viscera to the abdominal wall	Substantial adhesion
3 More	than 2 bands between the viscera or from the viscera to the abdominal wall, or whole of	
intest	nes forming a mass, without being adherent to the abdominal wall	Substantial adhesion
4 The v	scera directly adherent to the abdominal wall, regardless of number or extent of adhesive bands	Substantial adhesion

formed when oxygen radicals produced by cells break down lipid-containing structures, such as plasma and cell membranes, in the inflammatory response.  $^{[10,11,12]}$ 

Tissue damage is used to assess the severity of inflammation and adhesion. Another parameter used to evaluate adhesion is hydroxyproline (OH-p), a hydroxylated derivative of the amino acid proline, which is abundant in collagen. OH-p is useful for assessing adhesion and wound healing.<sup>[11]</sup>

The aim of the present study was to investigate whether cordycepin would prevent adhesion formation in a rat model.

## MATERIALS AND METHODS

This study was conducted in the experimental animal and research laboratory of the Faculty of Medicine of Dicle University. Thirty female Wistar Albino rats weighing 220 to 260 g each were used. They received standard food and water ad libitum, and were housed with a 12-hour light/dark cycle for I week prior to commencement of the study. Twelve hours prior to administration of anesthesia, food was restricted but water was not. Each rat was anesthetized via intramuscular injection of 5 mg/kg xylazine (Rompun; Bayer AG, Leverkusen, Germany) and 50 mg/kg ketamine hydrochloride (Ketalar; Pfizer, Inc., NY, NY, USA). The anesthetized rats were placed in the supine position. The anterior abdominal wall was shaved and antisepsis was performed using povidone-iodine. The rats were randomly assigned to 3 groups (control, adhesion, and cordycepin groups; 10 rats per group).

**Control group.** A 3-cm midline incision was created in the anterior abdominal wall under sterile conditions and the ab-

sence of adhesion was confirmed by laparotomy. The abdominal wall was closed using a running suture (3/0 vicryl and 3/0 atraumatic silk).

**Adhesion group.** A 3-cm midline incision was created in the anterior abdominal wall under sterile conditions. The cecum was removed from the abdomen and scraped with a dry gauze bandage until petechial hemorrhagic foci developed. Standard abrasion model was used.<sup>[13,14]</sup> The abdominal wall was closed with a continuous suture (3/0 vicryl) and the skin was closed using a 3/0 silk suture.

**Cordycepin group.** The procedures described above for the adhesion group were repeated and 10 mg/kg cordycepin (product number C 3394; Sigma-Aldrich Corp., St. Louis, MO, USA) single dose diluted with 0.9% sodium chloride to 1 mL was administered intraperitoneally.<sup>[15,16]</sup> After 15 days, all animals were humanely sacrificed via cardiac blood withdrawal under anesthesia. Next, a U-shaped incision was created in each abdomen. The abdominal walls were retracted upward to afford maximal field of vision. Adhesion was quantitatively assessed using the classification of Nair et al.<sup>[17]</sup> (Table 1).

The cecum and adherent abdominal wall were then sent for histopathological evaluation and measurement of tissue hydroxyproline level. All tissues were fixed in 10% (v/v) buffered formalin, embedded, processed, and sectioned using conventional laboratory methods. The tissue sections were stained with hematoxylin-eosin and examined under a light microscope.<sup>[11]</sup> The histopathological evaluations were performed by 2 pathologists blinded to the treatment using Zühlke method (Table 2).<sup>[18]</sup>

 Table 2.
 Histological classification of adhesion according to Zühlke et al.<sup>[11]</sup>

Grade	
I.	Loose connective tissue, cell-rich, old and new fibrin, fine reticulin fibers
2	Connective tissue with cells and capillaries, few collagen fibers
3	Connective tissue firmer, fewer cells, more vessels, few elastic and smooth muscle fibers
4	Old firm granulation tissue, cell-poor, serosal layers hardly distinguishable

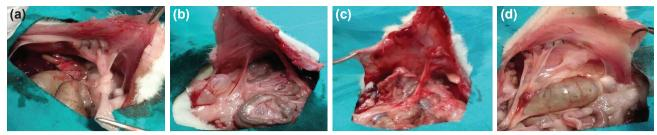

Figure 1. (a) Single band of adhesion between the viscera or from one viscus to the abdominal wall. (b) Two bands, either between the viscera or from the viscera to the abdominal wall. (c) More than 2 bands between the viscera or from the viscera to the abdominal wall, or whole of intestines forming a mass, without being adherent to the abdominal wall. (d) The viscera directly adherent to the abdominal wall, regardless of number or extent of adhesive bands.

#### **Biochemical Evaluation**

MDA level was measured spectrophotometrically as previously described.<sup>[12]</sup> A Shimadzu UV-1201 spectrophotometer (Shimadzu Corp., Kyoto, Japan) was used to measure color change upon reaction of thiobarbituric acid (TBA) with MDA. TBA concentration (µmoles/L) was calculated based on absorbance coefficient of the MDA-TBA complex. A dimethyl acetal-TBA complex served as a standard.<sup>[19]</sup>

Serum level of OH-p (catalog no: 201-11-0512; Shanghai Sunred Biological Technology Co., Shanghai, China) was measured using an enzyme-linked immunosorbent assay kit according to the manufacturer's instructions. Briefly, samples were transferred to pre-coated wells, and then biotin-labeled antibodies were added. Initially, streptavidin-horseradish peroxidase was added to the wells. After incubation, the wells were washed to remove unbound antibodies. Next, chromogen solutions A and B were added and absorbance at 450 nm was measured.

All data were recorded as previously described. In short, tissue particles (0.12-0.25 g) were washed several times with physiological saline, dried on blotting paper, placed into Eppendorf tubes, and stored at -85°C. After all sampling procedures had been concluded, tissue samples were removed from the freezer and homogenized using an automated tissue homogenizer. The MDA and OH-p levels in tissue particles were measured and normalized to the total protein level of homogenized tissue.

#### **Statistical Analysis**

All data were analyzed using SPSS for Windows, Version 15.0 (SPSS Inc., Chicago, IL, USA). Kruskal-Wallis test was used to compare multiple independent samples. When a significant difference was evident, Mann-Whitney U test was employed for paired in-group comparisons. P value  $\leq 0.05$  was considered statistically significant.

## RESULTS

The levels of OH-p and MDA in blood and tissue were higher in the adhesion group than in the control group. Interestingly, the MDA level was significantly lower (blood: p<0.05; tissue: p<0.01) in the cordycepin group than in the adhesion group, whereas only tissue OH-p was significantly lower in the cordycepin group compared with the adhesion group (p<0.05).

Macroscopic analysis revealed significantly less adhesion in the cordycepin group than in the adhesion group in terms of grade assigned using the Nair system (p<0.01) (Fig. 1). Furthermore, significant histopathological improvement was also evident in the cordycepin group compared with the adhesion group in terms of Zühlke histopathological grading (p<0.05) (Figs. 2, 3). One rat in both the cordycepin group and the adhesion group died immediately after surgery, probably due to an anesthetic complication. The detailed findings are provided in Table 3.

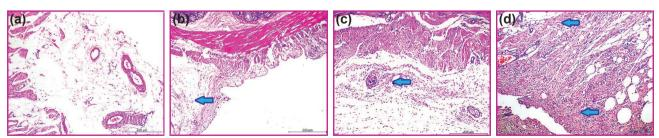

Figure 2. (a) The control group was nonspecific. Hematoxylin-eosin (HE); x100. (b) Loose connective tissue (arrow), rich in cells, rare vascular formations. HE; x100. (c) Loose connective tissue, including cells and capillaries, rare collagen fibers (arrow). HE; x100. (d) Dense connective tissue, decreased inflammatory cells, significantly increased vascular formations (thin arrow), rare smooth muscle fibers. HE; x100.

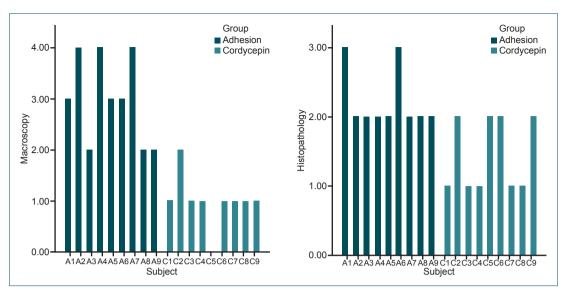

Figure 3. Macroscopic and histopathological evaluation results of rats in adhesion and cordycepin group.

## DISCUSSION

Adhesion is the most common complication to develop after an intra-abdominal procedure.<sup>[5]</sup> Adhesion increases vascular permeability and triggers fibrin release.<sup>[20]</sup> Adhesion formation is stimulated by plasminogen and increased level of inflammatory cytokines in postoperative tissue. Inadequate fibrinolytic capacity of tissue facilitates adhesion formation. <sup>[3]</sup> Inflammation develops early after surgery, and fibroblasts appear later. Then, collagen synthesis increases. Although several promising methods are used to prevent adhesion, no standard treatment is yet available.<sup>[2]</sup> Therefore, several different agents remain under evaluation.<sup>[20]</sup> Cordycepin was first isolated in 1950. It was made in vivo, and later in in vitro studies.<sup>[21]</sup> It is known to suppress inflammation, reduce inflammatory cytokine level, and inhibit fibrin release.<sup>[8,9]</sup> Recently, use of cordycepin has been examined in experimental studies of diabetes mellitus, osteoporosis, and hepatocellular carcinoma, but not adhesion.<sup>[22-26]</sup> Cordycepin metabolites appear in the blood and liver 2 hours after it is administered. To overcome the problem of rapid elimination, a large dose must be administered.<sup>[26,27]</sup> Experimental studies have used intravenous cordycepin doses of 5, 10, 20 and 40 mg/kg/day. <sup>[15,16]</sup> We chose a single dose of 10 mg/kg, but further studies on dosage are required.

Various experimental models of adhesion have been reported, including abrasion, local peritoneal excision, ischemic injury, placement of a foreign body in the peritoneal cavity, thermal injury, deliberate bacterial contamination, and others.<sup>[28-33]</sup> In this study, the standard abrasion model was adopted, since it simulates mechanical trauma caused by laparotomy, which is the most common cause of adhesion. Adhesion was created in the standard manner of abrasion until petechial hemorrhage occurred.

To assess the development of adhesion, MDA and OH-p levels, known biochemical markers of adhesion, were measured. [10-12] The OH-p level reflects the level of collagen, and is recognized to be a good indicator of wound healing. Ozoğul et al.[10] tested aprotinin in an adhesion model and found that

	Group   (Control, n=10)	Group 2 (Adhesion, n=9) ————————————————————————————————————	Group 3 (Cordycepin, n=9)	p(2,3)
	Mean±SD, Range (Min-Max)		Mean±SD Range (Min-Max)	
Blood OH-p (ng/mL)	848±218 (616–1261)	928±164 (630–1092)	853±131 (667–1085)	>0.05
Blood MDA (µM)	5.6±4 (4–18)	18±8 (8–28)	7.2±5 (4–20)	<0.05
Tissue OH-p (Ng/g protein)	629±375 (109–1207)	4 ±485 (35 -1955)	665±233 (250–972)	<0.05
Tissue MDA (µM/g protein)	14±7 (7–27)	23±3 (19–27)	18±4 (9–21)	<0.01
Macroscopy	0	3±0.7 (2-4)	l±0.6 (0-2)	<0.01
Histopathology	0	2.4±0.4 (2-3)	1.4±0.5 (1–2)	<0.05

MDA: Malondialdhyde; OH-p: Hydroxyproline; SD: Standard deviation; Min: Minimum; Max: Maximum.

the OH-p level fell compared with the control group. Baykal et al.[11] tested polyglycolic acid in an adhesion model and found a significant association between adhesional grade and OH-p level. Okur et al.<sup>[12]</sup> tested an extract of Ecballium elaterium in an adhesion model and found that the OH-p level was higher in the adhesion group. In this study, the OH-p level in tissue and blood decreased in the cordycepin group compared with the adhesion group, but the difference was significant only in tissue (p<0.05). We attributed the increase in OH-p level observed in the adhesion group to collagen accumulation. OH-p is an essential amino acid found in all types of collagen in the body. Ninety percent of OH-p is metabolized in the liver and 10% is metabolized in the kidneys. The OH-p level in the blood changes for various reasons.<sup>[34]</sup> In this study, the tissue OH-p level was significantly lower in the cordycepin group compared with the adhesion group, while the decline seen in the blood was not significant, perhaps because OH-p in the blood takes 15 days to be metabolized.

MDA, an end-product of lipid peroxidation, is a marker of oxidative stress. Tissue damage can elevate MDA level.<sup>[35]</sup> Physiological changes associated with the development of adhesion can increase oxidative stress. Ten Raa et al.<sup>[36]</sup> found a positive correlation between severity of adhesion and oxidative grade. Furthermore, Ara et al.<sup>[37]</sup> demonstrated that MDA level was elevated in a peritoneal adhesion group and reduced in a test group. Similarly, Özler et al.<sup>[38]</sup> found that MDA level decreased in a treatment group but increased in an untreated adhesion group. We found that MDA levels in both blood and tissue were significantly lower in the cordycepin group than in the adhesion group (p<0.05, p<0.01, respectively).

Various scoring systems are used to macroscopically evaluate adhesion.<sup>[17]</sup> We found that the cordycepin group had significantly less adhesion formation than the adhesion group (p<0.01). Histopathological evaluation revealed a significant decrease in the number of collagen fibers in the cordycepin group compared to the adhesion group (p<0.05).

This study had several limitations, including the dosage of cordycepin, time interval, administration method, and bioavailability. Therefore, further studies should be conducted in small or large animal models before proceeding to clinical studies in humans.

## Conclusions

We found that cordycepin effectively reduced adhesion in a rat abrasion model. Thus, this agent may be valuable to prevent postoperative adhesion. However, further studies on its clinical indications, safety, and dosage are required.

#### Ethical approval

The article was approved by the animal ethics committee of the Medical Faculty of Dicle University.

#### Sources of support

This study was supported by the Scientific Research and Project Coordinator (DUBAP, 14-TF-44) of Dicle University.

#### Laboratory

Research was performed at the experimental animal laboratory, Dicle University, Diyarbakır, Turkey.

#### Conflict of interest

None declared.

### REFERENCES

- Yigitler C, Karakas DO, Kucukodaci Z, Cosar A, Gülec B, Akin ML. Adhesion-preventing properties of 4% icodextrin and canola oil: a comparative experimental study. Clinics (Sao Paulo) 2012;67:1303–8. [CrossRef]
- Sahin M. Rapamisin'in ratlarda deneysel olarak olusturulan intraabdominal adezyonların gelisimi üzerine etkisi. Expertise Thesis, Taksim Training and Research Hospital, Department of General Surgery, Istanbul 2006.
- Yilmaz Y, Celik IH, Pampal A, Demirel G, Topal F, Oguz SS, et al. Effects of different pulmonary surfactants in the prevention of postoperative intraabdominal adhesion formation. J Pediatr Surg 2012;47:1560–5.
- Türkoğlu A, Gül M, Yuksel HK, Alabalik U, Ülger BV, Uslukaya O, et al. Effect of intraperitoneal curcumin instillation on postoperative peritoneal adhesions. Med Princ Pract 2015;24:153–8. [CrossRef]
- Mahdy T, Mohamed G, Elhawary A. Effect of methylene blue on intraabdominal adhesion formation in rats. Int J Surg 2008;6:452–5. [CrossRef]
- Chen MJ, Chen TY, Cheng YM, Hsu YC. The effect of postoperative hyperbaric oxygen treatment on intra-abdominal adhesions in rats. Int J Mol Sci 2012;13:12224–31. [CrossRef]
- Penman S, Rosbash M, Penman M. Messenger and heterogeneous nuclear RNA in HeLa cells: differential inhibition by cordycepin. Proc Natl Acad Sci U S A 1970;67:1878–85. [CrossRef]
- Liu Z, Li P, Zhao D, Tang H, Guo J. Anti-inflammation effects of Cordyceps sinensis mycelium in focal cerebral ischemic injury rats. Inflammation 2011;34:639–44. [CrossRef]
- Liu P, Zhu J, Huang Y, Liu C. Influence of Cordyceps sinensis (Berk.) Sacc. and rat serum containing same medicine on IL-1, IFN and TNF produced by rat Kupffer cells. Zhongguo Zhong Yao Za Zhi 1996;21:367–84.
- Ozoğul Y, Baykal A, Onat D, Renda N, Sayek I. An experimental study of the effect of aprotinin on intestinal adhesion formation. Am J Surg 1998;175:137–41. [CrossRef]
- Baykal A, Onat D, Rasa K, Renda N, Sayek I. Effects of polyglycolic acid and polypropylene meshes on postoperative adhesion formation in mice. World J Surg 1997;21:579–83. [CrossRef]
- Okur MH, Aydogdu B, Arslan MS, Alabalik U, Arslan S, Kara İ, et al. Intra-peritoneal administration of Ecballium elaterium diminishes postoperative adhesions. Acta Cir Bras 2014;29:639–43. [CrossRef]
- Senthilkumar MP, Dreyer JS. Peritoneal adhesions: pathogenesis, assessment and effects. Trop Gastroenterol 2006;27:11–8.
- Davey AK, Maher PJ. Surgical adhesions: a timely update, a great challenge for the future. J Minim Invasive Gynecol 2007;14:15–22. [CrossRef]
- Yuan J, Wang A, He Y, Si Z, Xu S, Zhang S, et al. Cordycepin attenuates traumatic brain injury-induced impairments of blood-brain barrier integrity in rats. Brain Res Bull 2016;127:171–6. [CrossRef]
- Yang X, Li Y, He Y, Li T, Wang W, Zhang J, et al. Cordycepin alleviates airway hyperreactivity in a murine model of asthma by attenuating the inflammatory process. Int Immunopharmacol 2015;26:401–8. [CrossRef]
- 17. Nair SK, Bhat IK, Aurora AL. Role of proteolytic enzyme in the prevention of postoperative intraperitoneal adhesions. Arch Surg

1974;108:849-53. [CrossRef]

- Zühlke HV, Lorenz EM, Straub EM, Savvas V. Pathophysiology and classification of adhesions. Langenbecks Arch Chir Suppl II Verh Dtsch Ges Chir 1990:1009–16.
- Esterbauer H, Cheeseman KH. Determination of aldehydic lipid peroxidation products: malonaldehyde and 4-hydroxynonenal. Methods Enzymol 1990;186:407–21. [CrossRef]
- 20. Tahmasebi S, Tahamtan M, Tahamtan Y. Prevention by rat amniotic fluid of adhesions after laparatomy in a rat model. Int J Surg 2012;10:16–9.
- Cunningham KG, Manson W, Spring FS, Hutchinson SA. Cordycepin, a metabolic product isolated from cultures of Cordyceps militaris (Linn.) Link. Nature 1950;166:949. [CrossRef]
- Ma L, Zhang S, Du M. Cordycepin from Cordyceps militaris prevents hyperglycemia in alloxan-induced diabetic mice. Nutr Res 2015;35:431–9.
- Zhang DW, Deng H, Qi W, Zhao GY, Cao XR. Osteoprotective effect of cordycepin on estrogen deficiency-induced osteoporosis in vitro and in vivo. Biomed Res Int 2015;2015:423869.
- Zhou Y, Guo Z, Meng Q, Lu J, Wang N, Liu H, et al. Cordycepin Affects Multiple Apoptotic Pathways to Mediate Hepatocellular Carcinoma Cell Death. Anticancer Agents Med Chem 2016. [CrossRef]
- Wang D, Zhang Y, Lu J, Wang Y, Wang J, Meng Q, et al. Cordycepin, a Natural Antineoplastic Agent, Induces Apoptosis of Breast Cancer Cells via Caspase-dependent Pathways. Nat Prod Commun 2016;11:63–8.
- Lu H, Li X, Zhang J, Shi H, Zhu X, He X. Effects of cordycepin on HepG2 and EA.hy926 cells: Potential antiproliferative, antimetastatic and anti-angiogenic effects on hepatocellular carcinoma. Oncol Lett 2014;7:1556–62. [CrossRef]
- Tsai YJ, Lin LC, Tsai TH. Pharmacokinetics of adenosine and cordycepin, a bioactive constituent of Cordyceps sinensis in rat. J Agric Food Chem 2010;58:4638–43. [CrossRef]
- Adibelli MA, Ozcan AH, Kismet K, Erel S, Kilicoglu B, Gollu A, et al. Does povidone-iodine liposome hydrogel influence postoperative intra-

abdominal adhesions? Acta Chir Belg 2006;106:578-80. [CrossRef]

- de Vries Reilingh TS, van Goor H, Koppe MJ, Bodegom ME, Hendriks T, Bleichrodt RP. Interposition of polyglactin mesh does not prevent adhesion formation between viscera and polypropylene mesh. J Surg Res 2007;140:27–30. [CrossRef]
- Zhang ZL, Xu SW, Zhou XL. Preventive effects of chitosan on peritoneal adhesion in rats. World J Gastroenterol 2006;12:4572–7. [CrossRef]
- Batukan C, Ozgun MT, Basbug M, Muderris II. Sildenafil reduces postoperative adhesion formation in a rat uterine horn model. Eur J Obstet Gynecol Reprod Biol 2007;135:183–7. [CrossRef]
- Sortini D, Feo CV, Maravegias K, Carcoforo P, Pozza E, Liboni A, et al. Role of peritoneal lavage in adhesion formation and survival rate in rats: an experimental study. J Invest Surg 2006;19:291,7.
- Şentatar E. Using aloe vera jell in prevention of post operatif peritoneal adhesion. Expertise thesis Taksim Training and Research Hospital, Department of General Surgery, Istanbul 2008.
- Gökpinar I, Gürleyik E, Pehlivan M, Ozcan O, Ozaydin I, Aslaner A, et al. Early enteral and glutamine enriched enteral feeding ameliorates healing of colonic anastomosis: experimental study. Ulus Travma Acil Cerrahi Derg 2006;12:17–21.
- Rifaioglu MM, Motor S, Davarci I, Tuzcu K, Sefil F, Davarci M, et al. Protective effect of ebselen on experimental testicular torsion and detorsion injury. Andrologia 2014;46:1134–40. [CrossRef]
- ten Raa S, van den Tol MP, Sluiter W, Hofland LJ, van Eijck CH, Jeekel H. The role of neutrophils and oxygen free radicals in post-operative adhesions. J Surg Res 2006;136:45–52. [CrossRef]
- Ara C, Kirimlioglu H, Karabulut AB, Coban S, Hascalik S, Celik O, et al. Protective effect of melatonin against oxidative stress on adhesion formation in the rat cecum and uterine horn model. Life Sci 2005;77:1341–50.
- Özler M, Ersöz N, Özerhan İH, Topal T, Öter Ş, Korkmaz A. The effect of alpha-lipoic acid in the prevention of peritoneal adhesions. Turk J Gastroenterol 2011;22:190–4. [CrossRef]

## DENEYSEL ÇALIŞMA - ÖZET

# Cordycepin'in sıçan modelinde karıniçi adezyonun ameliyat sonrası önleyici etkisi: Deneysel çalışma

Dr. Serkan Arslan,<sup>1</sup> Dr. Hikmet Zeytun,<sup>1</sup> Dr. Erol Basuguy,<sup>1</sup> Dr. İbrahim İbiloğlu,<sup>2</sup> Dr. İbrahim Uygun,<sup>1</sup> Dr. Ahmet Yılmaz,<sup>3</sup> Dr. İlhan Tan,<sup>4</sup> Dr. Gülten Toprak<sup>5</sup>

<sup>1</sup>Dicle Üniversitesi Tıp Fakültesi, Çocuk Cerrahi Anabilim Dalı, Diyarbakır
 <sup>2</sup>Dicle Üniversitesi Tıp Fakültesi, Patoloji Anabilim Dalı, Diyarbakır
 <sup>3</sup>Dicle Üniversitesi Tıp Fakültesi, Aile Hekimliği Anabilim Dalı, Diyarbakır
 <sup>4</sup>Dicle Üniversitesi Tıp Fakültesi, Pediatri Anabilim Dalı, Diyarbakır
 <sup>5</sup>Dicle Üniversitesi Tıp Fakültesi, Biyokimya Anabilim Dalı, Diyarbakır

AMAÇ: Cordycepin'in sıçan modelinde adezyonu önleyip önlemediğini araştırmayı amaçladık.

GEREÇ VE YÖNTEM: Her biri 10'ar adet olmak üzere sıçanlar rastgele üç gruba ayrıldı. Kontrol grubu: Laparotomi ile adezyonun olmadığını doğruladık. Adezyon grubu: Çekum abdomenden çıkarıldı ve kuru spanç ile peteşial hemoraji odakları oluşana kadar scraping yapıldı. Cordycepin grubu: Aynı cerrahi prosedür adezyon grubunda tanımlandığı gibi yapıldı, ancak 10 mg/kg cordycepin intraperitoneal olarak uygulandı. On beş gün sonra sıçanlar anestezi altında kardiyak kan çekme yoluyla sakrifiye edildi. Daha sonra sıçanlar morfolojik ve histopatolojik olarak analiz edildi ve hydroxyproline (OH-p) ve malondialdehyde (MDA) düzeyleri ölçüldü.

BULGULAR: Makroskobik olarak adezyonun Cordycepin grubunda adezyon grubuna göre anlamlı derecede azaldığı görüldü (p<0.01). Bununla birlikte histopatolojik düzelmede Cordycepin grubunda adezyon grubuna göre anlamlı derecede düzelme görüldü (p<0.05). Kan ve doku OH-p ve MDA düzeyleri kontrol grubuna göre adezyon grubunda daha yüksekti. Bu değerler Cordycepin grubunda adezyon grubuna göre daha düşüktü. Malondialdehit seviyesi Cordycepin grubunda adezyon grubuna göre istatistiksel olarak anlamlı derecede düşüktü (kan p<0.05, doku p<0.01). Buna karşılık yalnızca doku OH-p düzeyi adezyon grubuna göre Cordycepin grubunda istatistiksel olarak anlamlı derecede düşüktü (p<0.05). Adezyon ve Cordycepin grubunda birer sıçan ameliyat sonrası kaybedildi.

TARTIŞMA: Cordycepin sıçan abrazyon modelinde adezyonu etkili olarak azalttığını tespit ettik. Bu yüzden bu ajan ameliyat sonrası adezyonu önlemek için değerli olabilir.

Anahtar sözcükler: Abdominal; adezyon; Cordycepin; çalışma; deneysel; sıçan.

Ulus Travma Acil Cerrahi Derg 2017;23(4):273–278 doi: 10.5505/tjtes.2016.48979