A case report of coronary artery aneurysm in a patient with Behçet's disease

Behçet hastalığı bulunan hastada saptanan koroner arter anevrizması: Olgu sunumu

Ufuk Gürkan, M.D., Adnan Kaya, M.D., Mustafa Adem Tatlısu, M.D., Şahin Avşar, M.D.

Department of Cardiology, Dr. Siyami Ersek Cardiovascular and Thoracic Surgery Hospital, Istanbul

Summary- Behçet's disease (BD) is a multisystem vasculitis that may involve vessels of all sizes. Acute coronary syndrome (ACS) due to secondary involvement of BD is rare and its management less clear. In this case, a 29-year-old man admitted to the emergency room with ongoing chest pain was interned to the coronary care unit with a diagnosis of ACS. The patient had been diagnosed 1 year before with BD and had been without regular follow-up, despite the suggested use of cholchium. An immediate coronary angiography revealed a fresh thrombus image in the proximal segment of the right coronary artery (RCA), an aneurysm of the left anterior descending artery (LAD) at proximal segment, and a hemodynamically significant lesion following the aneurysm. Intervention was ended because of normal flow (TIMI III) of distal RCA. An intravenous infusion of glycoprotein IIb/ Illa receptor inhibitor (tirofiban) was administered, and a control angiography showed dissolution of a thrombus in RCA, but enlarged aneurysm of LAD and a new aneurysm in RCA.

Özet- Behçet hastalığı, tüm boyutlardaki damarları etkileyebilen çoklu sistemi tutan bir vaskülittir. Behçet hastalığına sekonder gelişen akut koroner sendrom (AKS) ise nadir olup nasıl tedavi edileceği konusu açıklığa kavuşmamıştır. Bu yazıda bir yıl önce Behçet tanısı konan ve kolşisin önerilmesine rağmen düzenli ilaç kullanmayan ve acile göğüs ağrısı ile başvuran 29 yaşındaki erkek hasta sunuldu. AKS tanısı ile koroner yoğun bakım ünitesine alınan hastaya yapılan koroner anjiyografide sağ koroner arterde (RCA) taze trombüs ve sol ön inen arterin (LAD) proksimal segmentinde bulunan anevrizma ve sonrasında ciddi lezyon saptandı. RCA akımının normal olması (TIMI III) üzerine islem sonlandırıldı. İntravenöz glikoprotein Ilb/IIIa inhibitörü (tirofiban) başlanan hastaya yapılan kontrol koroner anjiyografide RCA'da trombüs görülmedi ve LAD'de bulunan anevrizmanın büyüdüğü ve RCA'da da bir anevrizmanın olustuğu saptandı.

First described 1937, Behçet's disease (BD) is characterized by the triad of oral ulcers, genital ulcers and ocular lesions. Involvement of the central nervous system, musculoskeletal system, joints, connective tissue, and vascular tissue are also seen. Only 3-6% of patients with BD have cardiac involvement, which includes conduction system abnormalities, pericarditis, myocarditis, coronary artery disease, myocardial infarction, congestive heart failure, valvular insufficiency, endomyocardial fibrosis, and intracardiac thrombus. Acute coronary syndromes (ACS) in patients with BD can be complicated by thrombus formation or coronary aneurysmal compli-

cations. There are 30 cases previously described in the literature, and here we describe the management of a 29-year-old BD patient with thrombus in the right coro-

Abbreviations:

ACS Acute coronary syndrome BD Behçet's disease LAD Left anterior descending RCA Right coronary artery

nary artery (RCA) and rapid progression of aneurysm of left anterior descending artery (LAD).

CASE REPORT

A 29-year-old male patient presented with chest pain, ongoing for a period of 3 h before admission. The



652 Türk Kardiyol Dern Arş

character of the pain was a retro-sternal squeezing sensation, radiating to the neck, jaw and shoulder. No history of coronary artery disease, hypertension, diabetes mellitus, obesity and hyperlipidemia was detected as coronary artery disease risk factors. He had smoked at least one pack of cigarettes/day for 10 years. After careful questioning for opiates and marijuana addiction, no addiction was indicated. The patient had been diagnosed with BD 1 year previously, due to relapsing orogenital ulcers and papulopustular eruption. Colchicine 1.5 mg/oral twice a day had been started. Due to the healing characteristics of the lesion, the patient discontinued the medical treatment.

Physical examination revealed normal vital findings with blood pressure of 123/76 mmHg, heart rate of 80 bpm and body temperature of 37.1°C. On his chest auscultation, heart sounds and both of the lung areas were normal. A chest X-ray also was normal. Serial electrocardiography recordings showed alternating left bundle branch block with normal sinus rhythm. The transthoracic echocardiography showed inferior wall hypokinesis of the left ventricle with mild mitral regurgitation. As soon as ACS diagnose was made, intravenous unfractionated heparin, nitroglycerin, aspirin, clopidogrel and β-blocker therapies were begun.

The coronary angiography urgently done to clarify the case showed a fresh thrombus in the proximal segment of the RCA (Figure 1a) and a 12 mm aneurysm of LAD at the proximal segment, with a hemodynamically significant lesion following the aneurysm (Figure 1b). Intervention was ended because of good blood flow of distal RCA and an intravenous infusion of glycoprotein IIb/IIIa receptor inhibitor (tirofiban) was administered. 3 weeks later, a control coronary angiography showed a new but mild aneurysmal dilatation of RCA (Figure 1c, d) and the enormous transformation of the aneurysm of LAD (Figure 1e, f).

DISCUSSION

BD is a multisystem vasculitis that can involve vessels of all sizes, and is characterized by recurrent oral and genital ulcers, with variable manifestations affecting the skin, eyes, central nervous system and musculoskeletal system.^[2,3] In general, BD is seen in the Mediterranean region, the Middle East, and is also known as "Silk Road Disease."^[3] Vascular involvement of Behçet (vasculo Behçet) varies from all kinds

and all size of vessels. Venous involvement, arterial involvement and aneurysm formation of the vascular tree of all sizes may be seen. Although the main underlying pathophysiological mechanism of the disease is obscure, inflammation of unknown origin of the vascular endothelium is the cause of vascular complications. Additional thrombus formation associated with vasculitis is an important cause of mortality and morbidity^[4] and is seen at a rate of 20-40%.^[5]

First described by Schiff et al.[6] as a myocardial infarction, coronary involvement in BD is very rarely found, its prevalence being only 0.5%. [7-9] To date, about 30 case reports of ACSs associated with BD have been described in the literature. [2,3] Generally patients are young, usually male, without vascular risk factors, except smoking in some.[10] Like etiopathogenesis, the definite treatment and management of BD-associated myocardial infarction is not clear yet. Some authors reported the use high dose of corticosteroids and immunosuppressives,[11] thrombolytic agents, [12,13] and primary percutaneous coronary intervention.[14] Surgical treatment should be reserved for critical vascular lesions including those of large size, rapid growth, and acute or impending ruptured aneurysm.^[15] As Ergelen et al.^[13] described thrombolytic therapy added the tirofiban therapy in a patient with BD whose left main coronary artery obstructed with thrombus in our instruction, the same regimen administered to our case without thrombolytic because of the presence of thrombolysis in myocardial infarction-III distal blood flow. No bleeding complication was observed during tirofiban infusion. As suggested by rheumatology, Cholchium was started with the patient. During a 3-week follow-up in the hospital, no anginal episode was recorded. The ACS of this patient was attributed to the RCA lesion, not the LAD aneurysm. A control coronary angiography revealed dissolution of a thrombus in RCA, and a new aneurysmal dilation of the RCA at the proximal side. Transformation of the LAD aneurysm from 12 mm to 39 mm in diameter was observed, and needed to be corrected with surgery.

Harrison et al.^[16] described a 40-year-old BD male patient who underwent RCA stenting trans right femoral approach due to acute myocardial infarction. The patient presented with a right femoral artery pseudo aneurysm 4 months later, and left ventricular inferobasal pseudo aneurysm and right coronary aneurysm

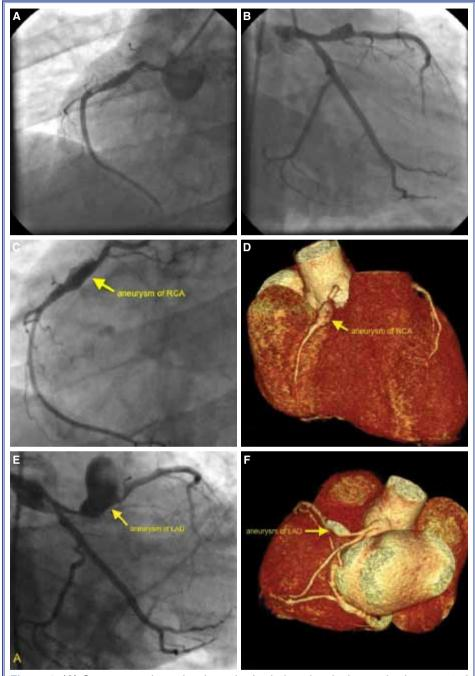

Figure 1. (A) Coronary angiography showed a fresh thrombus in the proximal segment of right coronary artery. (B) Coronary angiography showed an aneurysm of 12 mm diameter of left anterior descending artery at the proximal segment with a hemodynamically significant lesion following the aneurysm. (C) Control coronary angiography showed dissolution of the thrombus buta new aneurysmal dilatation of right coronary artery, (D) Coronary multidetector computed tomography view. (E) Control coronary angiography showed gigantic transformation of the aneurysm of left anterior descending, (F) Coronary multidetector computed tomography view.

with stent occlusion 5 months later. Due to this documentary evidence in the literature, conservative treatment was preferred in this patient until a control coro-

nary angiography. After this, surgical intervention for the LAD aneurysm became as an obligation, with rheumatology advising a 1-month follow-up with ste654 Türk Kardiyol Dern Arş

roid and cyclosporine therapy before the operation.

BD may present with vasculitis that is mortal and bring morbidity. ACS due to secondary involvement of BD is rare, and its management less clear. Percutaneous interventional therapy, medical treatment with high dose steroids combined with added other immunosuppressants, medical treatment with thrombolites, and surgery are the possible options in Behçet's coronary involvement, none of which has proven better than any other, and choice of treatment depends on the patient's situation. Glycoprotein IIb/ IIIa receptor inhibitors were found to be efficacious in relieving anginal symptoms and thrombus dissolution in a 29-year-old male BD presented with ACS. However, a new aneurysmal formation and enlargement of the aneurysm was detected. The management was changed to immunosuppressive therapy, followed by correction surgery in this case.

Conflict-of-interest issues regarding the authorship or article: None declared.

REFERENCES

- Gregoric P, Sijacki A, Stankovic S, Radenkovic D, Ivancevic N, Karamarkovic A, et al. SIRS score on admission and initial concentration of IL-6 as severe acute pancreatitis outcome predictors. Hepatogastroenterology 2010;57:349-53.
- Sezen Y, Buyukhatipoglu H, Kucukdurmaz Z, Geyik R. Cardiovascular involvement in Behçet's disease. Clin Rheumatol 2010:29:7-12. CrossRef
- 3. Marzban M, Mandegar MH, Karimi A, Abbasi K, Movahedi N, Navabi MA, et al. Cardiac and great vessel involvement in "Behcet's disease". J Card Surg 2008;23:765-8. CrossRef
- Akpolat T. Management of the patient with Behçet's disease. Nephrol Dial Transplant 1998;13:3002-4. CrossRef
- 5. Lie JT. Vascular involvement in Behçet's disease: arterial and venous and vessels of all sizes. J Rheumatol 1992;19:341-3.
- 6. Schiff S, Moffatt R, Mandel WJ, Rubin SA. Acute myocardial

- infarction and recurrent ventricular arrhythmias in Behcet's syndrome. Am Heart J 1982;103:438-40. CrossRef
- Lie JT. Cardiac and pulmonary manifestations of Behçet syndrome. Pathol Res Pract 1988;183:347-55. CrossRef
- 8. Lê Thi Huong D, Wechsler B, Papo T, Piette JC, Bletry O, Vitoux JM, et al. Arterial lesions in Behçet's disease. A study in 25 patients. J Rheumatol 1995;22:2103-13.
- Iyisoy A, Kursaklioglu H, Kose S, Yesilova Z, Ozturk C, Saglam K, et al. Acute myocardial infarction and left subclavian artery occlusion in Behçet's disease: a case report. Mt Sinai J Med 2004;71:330-4.
- Beyranvand MR, Namazi MH, Mohsenzadeh Y, Assadpour Piranfar M. Acute myocardial infarction in a patient with Behçet's disease. Arch Iran Med. 2009;12:313-6.
- Hattori S, Kawana S. Behçet's syndrome associated with acute myocardial infarction. J Nippon Med Sch 2003;70:49-52. CrossRef
- 12. Kosar F, Sahin I, Gullu H, Cehreli S. Acute myocardial infarction with normal coronary arteries in a young man with the Behcet's disease. Int J Cardiol 2005;99:355-7. CrossRef
- Ergelen M, Soylu O, Uyarel H, Yildirim A, Osmonov D, Orhan AL. Management of acute coronary syndrome in a case of Behçet's disease. Blood Coagul Fibrinolysis 2009;20:715-8. CrossRef
- Drobinski G, Wechsler B, Pavie A, Artigou JY, Marek P, Godeau P, et al. Emergency percutaneous coronary dilatation for acute myocardial infarction in Behçet's disease. Eur Heart J 1987:8:1133-6.
- Spiliotopoulos K, Yanagawa B, Crean A, Overgaard C, Brister SJ. Surgical management of a left anterior descending pseudoaneurysm related to Behcet's disease. Ann Thorac Surg 2011;91:912-4. CrossRef
- Harrison A, Abolhoda A, Ahsan C. Cardiovascular complications in Behçet syndrome: acute myocardial infarction with late stent thrombosis and coronary, ventricular, and femoral pseudoaneurysms. Tex Heart Inst J 2009;36:498-500.

Key words: Acute myocardial infarction; aneurysm; Behcet syndrome/complications; coronary thrombosis.

Anahtar sözcükler: Akut miyokart enfaktüsü; anevrizma; Behçet sendromu/komplikasyonlar; koroner trombüs.