138 Türk Kardiyol Dern Arş

## Near-syncopal episodes associated with a carotid body tumor

Karotis cisim tümörünün neden olduğu presenkop atakları

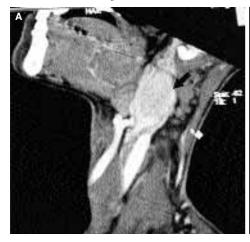

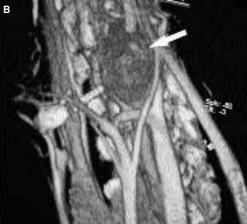

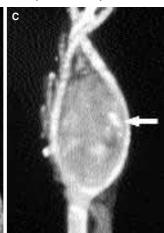

Mehmet Cengiz Çolak,¹ Hasan Kocatürk,² Hikmet Koçak,³

Departments of 
<sup>1</sup>Cardiovascular Surgery, and <sup>2</sup>Cardiology, 
Şifa Hospital, Erzurum; 
<sup>3</sup>Department of 
Cardiovascular Surgery, 
Medicine Faculty of 
Atatürk University, 
Erzurum

A 24-year-old woman was referred to our institution with daily nearsyncope episodes that were related to change in head position. Initial evaluation revealed a smooth, nontender and immobile mass on the left side of her neck. Cardiac auscultation was normal. Ultrasonography of the neck revealed a hypervascular mass within the left carotid bifurcation. 3.2 cm x 2.2 cm in size,

consistent with a carotid body tumor. No other abnormality was detected. Computed tomography (CT) of the neck showed a well-defined tumoral mass (Fig. A).

Multislice CT angiography demonstrated a large, left-sided carotid body tumor. Three-dimensional volume-rendering reconstructions (Fig. B, C) provided a selective visualization of the anatomic relation-



ships among the carotid body tumor, vessels, and surrounding osseous structures, with excellent detail. The tumor involved the carotid arterial wall without disturbing its patency.

The mass was surgically removed without any complications. Histological analysis showed findings typical of a carotid body tumor (paraganglioma) with no sign of malignancy (Fig. D). No recurrence and near-syncopal attacks occurred during a follow-up period of six months.

**Figures.** (A) A computed tomography scan of the neck showing a tumoral mass at the bifurcation of the left carotid artery. (B, C) Multislice spiral CT angiography with 3D volume-rendering reconstruction shows a large, right-sided carotid body tumor (arrows) causing marked widening of the carotid bifurcation. (D) Macroscopic appearance of the excised mass.