CASE REPORT

Coexistence of Brugada and Wolff Parkinson White syndromes: A case report and review of the literature

Brugada ve Wolff Parkinson White sendromu birlikteliği: Olgu sunumu ve literatür derlemesi

Gökhan Aksan, M.D.,¹ Mehmet Tezcan, M.D.,¹ Özgür Çevrim, M.D.,² Ali Elitok, M.D.,³ Ahmet Kaya Bilge, M.D.³

¹Department of Cardiology, Şişli Hamidiye Etfal Training and Research Hospital, İstanbul, Turkey ²Department of Emergency Medicine, Şişli Hamidiye Etfal Training and Research Hospital, İstanbul, Turkey ³Department of Cardiology, İstanbul University İstanbul Faculty of Medicine, İstanbul, Turkey

Summary- A 31-year-old male patient presented with complaints of palpitations, dizziness, and recurrent episodes of syncope. A 12-lead electrocardiogram (ECG) revealed manifest ventricular preexcitation, which suggested Wolff Parkinson White syndrome. In addition, an incomplete right bundle branch block and a 3-mm ST segment elevation ending with inverted T-waves in V2 were consistent with coved-type (type 1) Brugada pattern. An electrophysiological study was performed, and during the mapping, the earliest ventricular activation with the shortest A-V interval was found on the mitral annulus posterolateral site. After successful radiofrequency catheter ablation of the accessory pathway, the Brugada pattern on the ECG changed, which prompted an ajmaline provocation test. A type 1 Brugada ECG pattern occurred following the administration of ajmaline. Considering the probable symptom combinations of these 2 coexisting syndromes and the presence of recurrent episodes of syncope, programmed ventricular stimulation was performed and subsequently, ventricular fibrillation was induced. An implantable cardioverter-defibrillator was implanted soon after.

Brugada syndrome (BrS) is an autosomal dominant genetic disorder with specific electrocardiographic characteristics on precordial leads and the absence of structural heart disease, ischemia, and electrolyte disturbances.^[1] Ventricular arrhythmia (VA) causing sudden nocturnal death can occur in patients with BrS.^[2] It has been reported that the arrhythmogenic substrate in BrS is not limited to the

Özet- Otuz bir yasında erkek hastada carpıntı, bas dönmesi ve tekrarlayan senkop atakları şikayeti mevcut idi. 12 derivasyonlu elektrokardiyogramda (EKG) Wolff Parkinson White (WPW) sendromunu destekleyen açık ventriküler preeksitasyon vardı. Ayrıca, inkomplet sağ dal bloğu ve V2 derivasyonunda 3-mm ST-segment yükselmesi ve ters dönmüş T dalgası coved-tip (Tip-1) Brugada paterni ile uyumlu idi. Hastaya elektrofizyolojik çalışma (EFÇ) yapıldı ve haritalama esnasında, en erken ventriküler aktivasyonun ve en kısa AV intervalin mitral anulus posterolateral lokalizyonda olduğu saptandı. Aksesuar yolun başarılı radyofrekans ablasyonundan (RF) sonra Brugada EKG paterninin değişkenlik göstermesi üzerine ajmalin provakasyon testi yapıldı. Aimalin provakasyon testi sonrası tip-1 Brugada EKG paterni gelişti. Hastamızda tekrarlavan senkop ataklarını ve bu iki sendromun semptom birlikteliğini dikkate alarak, programlı ventriküler stimülasyon uyguladık ve ardından ventrikül fibrilasyonu uyarıldı ve sonucunda implante edilebilir kardiyoverter defibrilatör verlestirildi.

ventricles, and supraventricular arrhythmias may also occur in these patients.^[3]

Wolff Parkinson White (WPW) syndrome is the most common cause of ventricular preexcitation. As it usually presents with supraventricular tachycardia, sudden cardiac death (SCD) may also occur in rare cases.^[4] The coexistence of Brs and WPW is rare, with



a probability of 1 per million people. Given the common symptoms of these 2 syndromes and the variable electrocardiogram (ECG) pattern of BrS, the coexistence of these entities can create difficulties in patient management.

Presently described is the case of a patient who was diagnosed with WPW syndrome and coexisting Brugada syndrome, with electrocardiographic features that changed before and after radiofrequency (RF) ablation of the accessory pathway (AP).

CASE REPORT

A 31-year-old male patient presented at the outpatient cardiology clinic with complaints of palpitations, dizziness, and recurrent episodes of syncope. A baseline 12-lead ECG demonstrated normal sinus rhythm with evidence of manifest ventricular preexcitation (WPW syndrome). The sum of delta wave polarities in the inferior leads was negative (negative in lead II, isoelectric in lead III, and negative in lead aVF), and the QRS transition was between leads V1 and V2. The ECG findings suggested a left posterior AP.^[5] An incomplete right bundle branch block and a 3-mm ST segment elevation ending with inverted T-waves in derivation V2 were also noted and found to be consistent with a coved-type (type 1) Brugada pattern (Fig. 1). The patient had no family history of SCD. His physical examination was normal, as were serum electrolyte levels and other biochemical and hematological parameters. He denied any intake of medications that might cause a Brugada pattern on the ECG. Transthoracic echocardiographic examination did not reveal any structural heart disease.

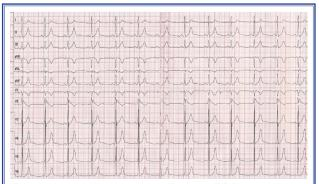

Figure 1. A 12-lead electrocardiogram (ECG) recording of the patient on admission. The ECG showed a normal sinus rhythm with evidence of ventricular preexcitation and a type 1 Brugada pattern.

After obtaining informed consent, an electrophysiological study (EPS) performed. was Multipolar diagnostic catheters were placed in the high right atrium (HRA) and coronary sinus (CS). Programmed electrical stimulations and burst pacings from both the HRA

Abbreviations:

AF	Atrial fibrillation
AP	Accessory pathway
AP-ERP	Antegrade effective refractory period
	of the accessory pathway
BrS	Brugada syndrome
CS	Coronary sinus
ECG	Electrocardiogram
EPS	Electrophysiological study
HRA	High right atrium
ICD	Implantable cardioverter-defibrillator
	device
PVS	Programmed ventricular stimulation
RF	Radiofrequency
RVOT	Right ventricular outflow tract
SCD	Sudden cardiac death
VA	Ventricular arrhythmia
VF	Ventricular fibrillation
WPW	Wolff Parkinson White syndrome

and CS did not induce tachycardia. The antegrade effective refractory period of the accessory pathway (AP-ERP) was determined to be 260 milliseconds. Although tachycardia was not induced during the study, the recurrent episodes of palpitations and syncope of the patient and the finding of a low AP-ERP prompted ablation of the AP. Mapping indicated that the earliest ventricular activation with the shortest AV interval was on the mitral annulus posterolateral site (Fig. 2). A 4-mm tip electrode quadripolar ablation catheter was advanced to the left ventricle in the left anterior oblique projection (30-45°) via a retrograde aortic approach. The AP was ablated with 50-watt, 60°C RF energy delivered to the posterolateral mitral annulus (Fig. 3). Within 10 seconds of the RF ablation, the delta wave disappeared. Delivery of RF energy was continued for an additional 60 seconds. The patient was monitored for about 20 minutes for reoc-

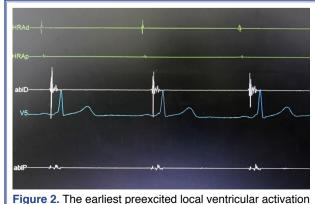

preceded the onset of the delta wave and the shortest atrioventricular interval.

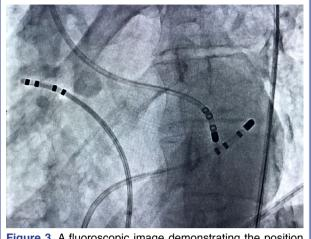

Figure 3. A fluoroscopic image demonstrating the position of the ablation catheter at the target site.

currence of a delta wave. Retrograde conduction of the AP was checked with right ventricular ramp pacing, which revealed VA dissociation consistent with successful ablation.

After ablation of the AP, a 12-lead ECG demonstrated a 0.3 mV concave-shaped ST segment elevation in derivation V2, which was compatible with a saddleback-type (type 2) Brugada pattern (Fig. 4a). In order to diagnose BrS, an ajmaline provocation test was performed. With the administration of a total dose of 50 micrograms of ajmaline, a ≥ 2 mm downsloping ST segment elevation was seen on derivations V1-V2, consistent with a type 1 Brugada pattern (Fig. 4b). Thereafter, programmed ventricular stimulation (PVS) was carried out from the right ventricular apex and the right ventricular outflow tract (RVOT). During the PVS from the RVOT, at a baseline drive train cycle length of 400 milliseconds with stimulus coupling intervals of 240/200/200 milliseconds, ventricular fibrillation (VF) was induced and the patient was immediately shocked with 200 joules, which converted the rhythm to sinus. Based on these findings, the patient subsequently underwent implantable cardioverter-defibrillator (ICD) implantation without complication.

DISCUSSION

BrS is a familial cardiac arrhythmic disorder that may cause SCD due to VA. Coved-type ST segment elevation is characteristic on the right precordial derivations. In this entity, which has a marked male predominance, fewer, alcohol consumption, and large meals can trigger a type 1 Brugada ECG pattern and cause a predisposition for VF. Although VF can occur at any age, 41±15 years appears to be the age of those more likely affected, particularly during rest and sleep.^[6] More than 20 genes associated with BrS have been described so far. SCN5A, which encodes the alpha-subunit of the cardiac sodium channel, is the most common gene in which mutation causes this syndrome.^[7] The most effective therapy to prevent SCD in these patients is ICD implantation. Quinidine, isoproterenol, and catheter ablation are also used to decrease arrhythmic events in patients with BrS.^[6]

WPW syndrome is the most common cause of ventricular preexcitation. SCD is rarely seen in these

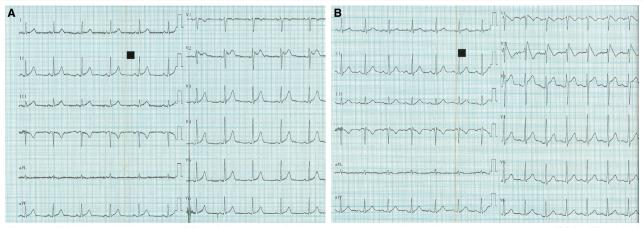

Figure 4. (A) After radiofrequency (RF) ablation, preexcitation disappeared on the surface electrocardiogram (ECG). The Initial type 1 Brugada pattern changed to a type 2 pattern on the ECG after successful RF ablation of the accessory pathway. (B) After the administration of ajmalin (50 micrograms), a coved-type ST segment elevation (type 1 Brugada pattern) was observed on the electrocardiogram in derivation V1 and V2.

patients, with a rate of 0.05%-0.2%. It has been proposed that an antegrade AP-ERP of \leq 240 milliseconds is the primary finding that could lead to high ventricular rates degenerating into VF in cases of atrial fibrillation (AF) occurring in patients with WPW syndrome.^[4]

The existence, type, and prevalence of supraventricular tachycardia have also been investigated in patients with BrS. In a study conducted by Takehara et al.,^[8] the SCN5A gene mutation was found to be associated with atrial standstills and slowed atrial conduction, along with VA. Similarly, in another study, the prevalence of AF as well as parameters suggesting atrial vulnerability were reported to be higher in BrS cases.^[9] In a study performed by Eckardt et al.,^[10] in 29% of 35 patients with BrS, supraventricular tachycardia was induced during EPS: 6 had atrioventricular nodal reentrant tachycardia, 2 had atrial tachycardia, 2 had atrioventricular reentrant tachycardia, and 1 had AF.^[10] The coexistence of BrS and WPW syndromes has been reported in the literature.^[11-18] The clinical characteristics, ECG, and EPS findings of published cases are provided in Table 1. In a case reported by Hasdemir et al.,^[13] a patient with BrS had a manifest mitral annulus anterolateral AP, and after ablation,

Jaiswal et al.[15]

Kaiser et al.[16]

Ohkubo et al.[17]

Bodegas et al.[12]

Fragakis et al.[18]

23

29

29

32

58

Male

Male

Male

Male

Female

VA was not induced during EPS. As the patient had no history of syncope or any family history of SCD, an ICD was not implanted. Eckardt et al.[11] reported a manifest WPW syndrome patient who was a survivor of sudden cardiac arrest. Coexisting BrS was diagnosed in that patient during EPS. In a case report submitted by Bodegas et al.,^[12] a patient with a concealed right posterior AP had a simultaneous diagnosis of BrS, and after successful RF catheter ablation of the AP, an ICD was implanted. Takahashi et al.[19] reported a case of a patient who was a survivor of SCD with intermittent WPW syndrome. It was emphasized that early repolarization in inferior leads might be masked by ventricular preexcitation, a potential cause for documented idiopathic VF.

In our patient with WPW syndrome and BrS, the questions in our minds were which of these syndromes was responsible for the symptoms and what was the risk for SCD. The presence of an AP with a short ERP and a history of recurrent syncope led us to ablate the AP, although supraventricular tachycardia was not induced. A type 2 Brugada pattern appeared on the ECG after RF ablation of the AP, and an ajmaline provocation test was performed to diagnose BrS. After seeing a type 1 Brugada pattern with ajmaline provoca-

Type 1

Type 1

Type 2

Type 1

Type 3

VF

VF

VF

VF

NA

Treatment

AP ablation and ICD

AP ablation and ICD

AP ablation

and RF ICD

AP ablation

and ICD **RF AP ablation**

and RF ICD

Reference	Age	Gender	Symptom	Syncope	AP localization	ECG	EPS	Treatment
Hasdemir et al.[13]	31	Male	Palpitation	_	M L Anterolateral	Type 2	NI	AP ablation
								and F-U for ICD
De Roy et al.[14]	54	Male	Palpitation	+	M Midseptal	Type 1	VF	AP ablation
								and ICD
Eckardt et al.[11]	30	Male	SCD	-	M R Septal	Туре З	VF	F-U for AP
								ablation and ICD

Table 1. Clinical characteristics, ECG and EPS findings of reported cases in literature

Palpitation

Palpitation

Palpitation

Palpitation

Palpitation

SCD: Sudden cardiac death; M: Manifest; C: Concealed; R: Right; L: Left; F-U: Follow-up; RF: Refused; NI: Not induced; NA: Not attempt; AP: Accessory pathway; VF: Ventricular fibrillation; ICD: Implantable cardioverter-defibrillator device.

M R Posteroseptal

M L Posterior

M L Anterolateral

C R Posterior

M L Posterior

tion, BrS was diagnosed and we performed PVS for a SCD risk stratification. Although ICD implantation is recommended in the literature for patients who have spontaneous type 1 Brugada pattern on an ECG and a history of syncope,^[6] given the presence of coexisting manifest ventricular preexcitation, which could disrupt symptom-disease patterns, we decided to perform PVS before the ICD implantation. Risk stratification with PVS might have a positive predictive value for future cardiac arrhythmic events.

Some patients with WPW syndrome present with syncope or SCD due to the short AP-ERP, which causes higher ventricular rate responses in cases of supraventricular tachycardia or AF. Coexisting, undiagnosed channelopathies may be responsible for syncope or SCD in some others. They have also been demonstrated in postmortem studies of asymptomatic patients with WPW syndrome.^[20] Therefore, in patients with WPW syndrome and with a history of syncope, the possibility of accompanying channelopathies like BrS should be kept in mind. The coexistence of these pathologies could change diagnostic and therapeutic options.

Conclusion

AP ablation was performed successfully in this case of a patient with manifest WPW syndrome based on the electrophysiological properties of the AP and the symptoms of the patient. Coexisting BrS demonstrated different electrocardiographic features before and after RF ablation of the AP. A type 1 Brugada pattern was observed on the ECG following an ajmaline provocation. Given the combination of these 2 syndromes, PVS was performed, and induction of VF led us to implant an ICD.

Peer-review: Externally peer-reviewed.

Conflict-of-interest: None.

Informed Consent: Written informed consent was obtained from the patient for the publication of the case report and the accompanying images.

Authorship contributions: Concept: G.A.; Design: G.A.; Supervision: A.K.B.; Materials: Ö.Ç., G.A.; Data collection: M.T.; Literature search: A.E.; Writing: G.A.; Critical revisions: A.K.B.

REFERENCES

1. Brugada P, Brugada J. Right bundle branch block, persistent

ST segment elevation and sudden cardiac death: a distinct clinical and electrocardiographic syndrome. A multicenter report. J Am Coll Cardiol 1992;20:1391–6. [CrossRef]

- Takenaka S, Kusano KF, Hisamatsu K, Nagase S, Nakamura K, Morita H, et al. Relatively benign clinical course in asymptomatic patients with brugada-type electrocardiogram without family history of sudden death. J Cardiovasc Electrophysiol 2001;12:2–6. [CrossRef]
- Schimpf R, Giustetto C, Eckardt L, Veltmann C, Wolpert C, Gaita F, et al. Prevalence of supraventricular tachyarrhythmias in a cohort of 115 patients with Brugada syndrome. Ann Noninvasive Electrocardiol 2008;13:266–9. [CrossRef]
- 4. Pappone C, Vicedomini G, Manguso F, Saviano M, Baldi M, Pappone A, et al. Wolff-Parkinson-White syndrome in the era of catheter ablation: insights from a registry study of 2169 patients. Circulation 2014;130:811–9. [CrossRef]
- Fitzpatrick AP, Gonzales RP, Lesh MD, Modin GW, Lee RJ, Scheinman MM. New algorithm for the localization of accessory atrioventricular connections using a baseline electrocardiogram. J Am Coll Cardiol 1994;23:107–16. [CrossRef]
- 6. Priori SG, Blomström-Lundqvist C, Mazzanti A, Blom N, Borggrefe M, Camm J, et al; ESC Scientific Document Group. 2015 ESC Guidelines for the management of patients with ventricular arrhythmias and the prevention of sudden cardiac death: The Task Force for the Management of Patients with Ventricular Arrhythmias and the Prevention of Sudden Cardiac Death of the European Society of Cardiology (ESC). Endorsed by: Association for European Paediatric and Congenital Cardiology (AEPC). Eur Heart J 2015;36:2793–867.
- Watanabe H, Minamino T. Genetics of Brugada syndrome. J Hum Genet 2016;61:57–60. [CrossRef]
- Takehara N, Makita N, Kawabe J, Sato N, Kawamura Y, Kitabatake A, et al. A cardiac sodium channel mutation identified in Brugada syndrome associated with atrial standstill. J Intern Med 2004;255:137–42. [CrossRef]
- Morita H, Kusano-Fukushima K, Nagase S, Fujimoto Y, Hisamatsu K, Fujio H, et al. Atrial fibrillation and atrial vulnerability in patients with Brugada syndrome. J Am Coll Cardiol 2002;40:1437–44. [CrossRef]
- Eckardt L, Kirchhof P, Loh P, Schulze-Bahr E, Johna R, Wichter T, et al. Brugada syndrome and supraventricular tachyarrhythmias: a novel association? J Cardiovasc Electrophysiol 2001;12:680–5. [CrossRef]
- Eckardt L, Kirchhof P, Johna R, Haverkamp W, Breithardt G, Borggrefe M. Wolff-Parkinson-White syndrome associated with Brugada syndrome. Pacing Clin Electrophysiol 2001;24:1423–4. [CrossRef]
- Bodegas AI, Arana JI, Vitoria Y, Arriandiaga JR, Barrenetxea JI. Brugada syndrome in a patient with accessory pathway. Europace 2002;4:87–9. [CrossRef]
- Hasdemir H, Alper AT, Güvenç TS, Arslan Y, Aksu H, Poyraz E, et al. Coexistent Brugada syndrome and Wolff-Parkinson-White syndrome: what is the first clinical presentation? Pac-

ing Clin Electrophysiol 2011;34:760-3. [CrossRef]

- De Roy L, Popescu E, Floria M, Blommaert D, Deceuninck O, Collet B, et al. Variable morphologies of preexcitation due to a concomitant Brugada pattern. J Interv Card Electrophysiol 2007;20:39–41. [CrossRef]
- Jaiswal A, Heretis K, Goldbarg S. Coexistent Brugada Syndrome and Wolff-Parkinson-White Syndrome: What is the Optimal Management? Indian Pacing Electrophysiol J 2013;13:173–7. [CrossRef]
- Kaiser E, Sacilotto L, Darrieux F, Sosa E. Coexistence of Wolff-Parkinson-white and Brugada syndrome: mere curiosity? Ann Noninvasive Electrocardiol 2014;19:504–7. [CrossRef]
- Ohkubo K, Watanabe I, Okumura Y, Yamada T, Hashimoto K, Masaki R, et al. Wolff-Parkinson-White Syndrome Concomitant with Asymptomatic Brugada Syndrome. PACE 2004;27:109–11. [CrossRef]

- Fragakis N, Iliadis I, Papanastasiou S, Lambrou A, Katsaris G. Brugada Type Electrocardiographic Changes Induced by Concomitant Use of Lithium and Propafenone in Patient with Wolff-Parkinson-White Syndrome. PACE 2007;30:823–25.
- Takahashi N, Shinohara T, Hara M, Saikawa T. Wolff-Parkinson-White Syndrome Concomitant with Idiopathic Ventricular Fibrillation Associated with Inferior Early Repolarization. Intern Med 2012;51:1861–4. [CrossRef]
- 20. Klein GJ, Gula LJ, Krahn AD, Skanes AC, Yee R. WPW pattern in the asymptomatic individual: has anything changed? Circ Arrhythm Electrophysiol 2009;2:97–9. [CrossRef]

Keywords: Brugada syndrome; syncope; Wolff Parkinson White syndrome.

Anahtar sözcükler: Brugada sendromu; senkop; Wolff Parkinson White sendromu.