Anomalous origin of the left coronary artery from the pulmonary artery presenting as dilated cardiomyopathy

Sol koroner arterin pulmoner arterden köken aldığı dilate kardiyomiyopatiyi taklit eden bir olgu

Ali Rahmi Bakiler, M.D, Kayı Eliaçık, M.D, Seda Köse, M.D, Yüksel Atay, M.D#

Department of Pediatrics, Cardiology Subdivision, Tepecik Training and Research Hospital, Izmir; *Department of Cardiovascular Surgery, Aegean University Faculty of Medicine, Izmir

Summary— Anomalous origin of the left coronary artery from the pulmonary artery (ALCAPA) is a rare congenital anomaly and one of the causes of myocardial ischemia. It often presents with atypical signs and symptoms, especially in childhood. In this case report, an 11-year-old girl presented with dilated cardiomyopathy in our clinic and was followed for five years. Echocardiography showed multiple left-to-right shunts on the interventricular septum, the confirmation of which was done by multi-slice computed tomography and coronary angiography. Therefore, we suggest that ALCAPA should be suspected in young patients diagnosed with dilated cardiomyopathy.

Özet- Sol koroner arterin pulmoner arterden köken alması (ALCAPA) nadir görülen bir doğuştan anomali ve miyokart iskemi nedenlerinden biridir. Bu özellikle çocukluk döneminde, atipik belirti ve bulgularla görülür. Bu yazıda, son beş yıldır kliniğimizde dilate kardiyomiyopati tanısıyla izlenen 11 yaşında bir kız sunuldu. Ekokardiyografisinde interventriküler septum üzerinde çok sayıda sol-sağ şant akımı saptandı. Çok kesitli koroner bilgisayarlı tomografi ve koroner anijiyografi ile tanı doğrulandı. Dilate kardiyomiyopati tanısı ile izlenen genç olgularda ALCAPA'nın ayırıcı tanıda akılda tutulması gerektiği vurgulanmak istenmiştir.

A nomalous origin of the left coronary artery from the pulmonary artery (ALCAPA) is a rare congenital cardiovascular defect. [1] Left ventricle dysfunction can be fatal if the defect is not corrected surgically during infancy. [2] Patients with

Abbreviations:

ALCAPA Anomalous origin of the left coronary artery from the pulmonary artery DCMDilated cardiomyopathy ECGElectrocardiography ЕСНО Echocardiography IVS Interventricular septum LCALeft coronary artery MSCTMulti-slice computed tomography

ALCAPA syndrome who survive past childhood often have varying symptoms of myocardial ischemia or heart failure, depending on the development of collateral circulation. A few such pediatric cases have been reported from Turkey. [2-4] In this case report, an 11-year-old girl presented with findings of ALCAPA in echocardiography (ECHO), multi-slice computed

tomography (MSCT) and coronary angiography. The report aims at emphasizing the importance of keeping this syndrome in mind in patients with dilated cardiomyopathy (DCM).

CASE REPORT

An 11-year-old girl was admitted for follow-up examination of DCM, which had been diagnosed five years ago. Findings on physical examination were: weight: 28 kg (3-10 percentile), length: 141 cm (25-50 percentile), heart rate: 88/min, and blood pressure: 100/70 mmHg; a 2/6 systolic murmur was heard at the apex. Electrocardiography (ECG) showed inverted T waves in DI, AVL and left precordial leads. In telecardiography, cardiothoracic index was 62%. The left ventricle was larger than normal, there was systolic dysfunction (ejection fraction [EF] 50%), the right



coronary artery was dilated (3.7 mm), and the right coronary artery/aortic annulus ratio was detected as 3.7/17=0.22 in ECHO. Color Doppler ECHO showed multiple left-to-right shunts on the interventricular septum (IVS). MSCT depicted that the left atrium and ventricle were larger than normal, the right coronary artery was normally located but hugely dilated and tortuous, and the left coronary artery (LCA) was abnormally traced to its origin from the pulmonary artery (Fig. 1a). A coronary angiography was performed before surgery. Contrast injection into the aorta demonstrated a gigantic right coronary artery which filled the LCA through extensive collaterals, and the origin of the LCA was from the pulmonary artery (Fig. 1b, Video 1*). After the diagnosis of ALCAPA syndrome, the case underwent surgical correction using the Takeuchi procedure (creation of an intrapulmonary tunnel). Follow-up ECHO revealed a mild systolic dysfunction one month after the surgery.

DISCUSSION

Anomalous origin of the left coronary artery from the pulmonary artery is a rare congenital heart defect that affects approximately 1 in 300.000 live births and accounts for 0.5% of all congenital diseases. Due to low pressure in the pulmonary artery, the LCA cannot

perfuse the myocardium. Collateral vessels develop between the right and left coronary arteries and may provide adequate perfusion of the left myocardium. As the pulmonary resistance decreases further, there is retrograde flow from the high-pressure coronary arteries to the pulmonary trunk. This is known as myocardial steal and further contributes to myocardial ischemia. Over time, there is anterolateral myocardial infarction, mitral valve dysfunction and congestive cardiac failure. [5] During the first admission, the studied case was diagnosed as DCM with left ventricle dysfunction and dilatation. When the LCA arises from the pulmonary artery, this anomaly can cause myocardial ischemia that may be progressive and lead to left ventricular dysfunction, congestive heart failure and sudden cardiac death. Asymptomatic presentation after infancy and survival into adulthood by the collaterals is extremely rare. [6,7] In the diagnosis of ALCA-PA, clinic findings are insufficient. Chest radiography can reveal cardiomegaly, and ECG can show acute and chronic anterolateral myocardium infarction findings. There can be pathological Q waves, elevated ST segment and inverted T waves in leads DI, AVL and V4-6. In the studied case, there was cardiomegaly on X-ray, and the ECG showed inverted T waves in the DI and V5-6 leads. Transthoracic echocardiography (TTE) can reveal the origin of the coronary arteries.

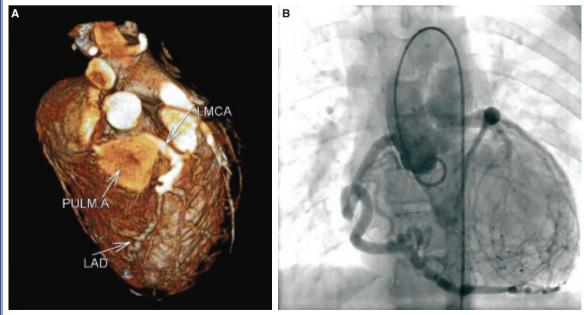

Figure 1. (A) Origin of the LCA from the pulmonary artery. (B) Extensive collaterals and the anomalous origin of the LCA from the pulmonary trunk.

450 Türk Kardiyol Dern Arş

However, in some cases, false-negative echocardiographic diagnosis of this condition is also possible. Robinson et al.^[8] reported three false-negative cases that mimicked the appearance of normal LCA. AL-CAPA needs to be suspected with the existence of significant enlargement of the right coronary artery and dilated left ventricle with global hypokinesia in ECHO. Additionally, in ALCAPA, all older patients have multiple unusual color flow Doppler signals within the ventricular septum, representing septal coronary collaterals. In these patients, retrograde-filling LCA connected to the main pulmonary artery can be diagnostic. Some authors have described systematic evaluation methods to distinguish between ALCAPA and DCM using a systematic approach. For example, Chang et al. [9] detected the echocardiographic feature of right coronary artery diameter to aortic annulus ratio as ≥0.14 whereas Schmidt et al.[10] reported the ratio of the diameters of the right coronary artery and the aortic root as 0.25 to 0.33 (normal: 0.12 ± 0.02). In our case, ECHO showed left ventricle dilatation, dysfunction of the left ventricle, and enlarged right coronary artery (right coronary artery/aortic annulus=0.22). There were multiple color flow Doppler signals on the base of the IVS. Evaluation of ECG and ECHO are important in the diagnosis of ALCA-PA. However, a precise diagnosis is made by MSCT and/or coronary artery angiography. In our case, the diagnosis was confirmed by MSCT, and a coronary angiography was performed before surgery. After the diagnosis via an intrapulmonary tunnel, the LCA was related to the aorta with surgical intervention (Takeuchi procedure).

In conclusion, in ALCAPA syndrome, left ventricle dilatation and dysfunction can be misdiagnosed as DCM. In cases of DCM, ALCAPA syndrome has to be kept in mind as a surgically correctable cause.

Acknowledgement

We thank Dr. Ameer Hamza Sohoil for assistance with the English language of this manuscript.

Conflict-of-interest issues regarding the authorship or article: None declared.

*Supplementary video file associated with this article can be found in the online version of the journal.

REFERENCES

- 1. Lee AC, Foster E, Yeghiazarians Y. Anomalous origin of the left coronary artery from the pulmonary artery: a case series and brief review. Congenit Heart Dis 2006;1:111-5. [CrossRef]
- 2. Okutan V, Yozgat Y, Lenk MK, Kurşaklıoğlu H, Özal E, Varan B ve ark. Dilate kardiyomiyopatili bir olguda tanımlanan Bland-White-Garland sendromu. Gülhane Tıp Dergisi 2007:49:187-90.
- Babaoglu K, Binnetoglu K, Altun G, Cetin G, Saltık L. Yenidoğan döneminde dilate kardiyomiyopatinin nadir bir nedeni: ALCAPA sendromu. Türk Ped Arş 2011;46:256-8.
- Bilici M, Örün UA, Öcal B, Şenocak F. Normal ventrikül fonksiyonları ile giden pulmoner arterden kaynaklanan sol koroner arter anomalili (ALCAPA) bir olgunun tanı koydurucu ekokardiografik bulguları. Yeni Tıp Dergisi 2008;25:83-5.
- 5. Brotherton H, Philip RK. Anomalous left coronary artery from pulmonary artery (ALCAPA) in infants: a 5-year review in a defined birth cohort. Eur J Pediatr 2008;167:43-6. [CrossRef]
- Ramana RK, Varga P, Leya F. Late presentation of an anomalous origin of the left coronary artery from the pulmonary artery: case report and review. J Invasive Cardiol 2008;20:564-6.
- Cowles RA, Berdon WE. Bland-White-Garland syndrome of anomalous left coronary artery arising from the pulmonary artery (ALCAPA): a historical review. Pediatr Radiol 2007;37:890-5. [CrossRef]
- 8. Robinson PJ, Sullivan ID, Kumpeng V, Anderson RH, Macartney FJ. Anomalous origin of the left coronary artery from the pulmonary trunk. Potential for false negative diagnosis with cross sectional echocardiography. Br Heart J 1984;52:272-7.
- Chang RR, Allada V. Electrocardiographic and echocardiographic features that distinguish anomalous origin of the left coronary artery from pulmonary artery from idiopathic dilated cardiomyopathy. Pediatr Cardiol 2001;22:3-10. [CrossRef]
- Schmidt KG, Cooper MJ, Silverman NH, Stanger P. Pulmonary artery origin of the left coronary artery: diagnosis by twodimensional echocardiography, pulsed Doppler ultrasound and color flow mapping. J Am Coll Cardiol 1988;11:396-402.

Key words: Coronary vessel anomalies/diagnosis; echocardiography; pulmonary artery/abnormalities.

Anahtar sözcükler: Koroner damar anomalisi/tanı; ekokardiyografi; pulmoner arter/anormallik.