Mitral valve Libman-Sacks endocarditis evaluated by two and three-dimensional transesophageal echocardiography

İki ve üç boyutlu transözefajiyal ekokardiyografi ile değerlendirilen mitral kapak Libman-Sacks endokarditi

Systemic lupus erythe-

matosus is an autoim-

mune disorder resulting

in multiorgan inflam-

matory damage. Lib-

man-Sacks endocarditis (LSE) is characterized

by sterile fibrous veg-

etations that can be de-

veloped anywhere on

the endocardial surface. The mitral valve was

involved more than half

Murat Ünlü Sait Demirkol[#] Şevket Balta[#] Uğur Küçük[#]

Department of Cardiology, Beytepe Hospital, Ankara; *Department of Cardiology, Gulhane Medical Faculty, Ankara

of patients with vegetations. A 38-year-old man with a six-year history of systemic lupus erythematosus was admitted to our department for a routine evaluation.

Two-dimensional transthoracic echocardiography revealed fibrous nodules at the edge of mitral valve and severe mitral regurtitation. He underwent two-dimensional transesophageal echocardiography (2D-TEE) which revealed a mitral valve verrucous vegetations on the atrial surfaces of valve leaflets (Fig. A, Video 1*) and severe mitral regurgitation (Fig. B, Video 2*). To clarify this pathology, three-dimensional transesophageal echocardiography (3D-TEE) was carried out. The 3D full volume color TEE demonstrated severe mitral regurgitations (Fig. C, Video 3*) and 3D full volume TEE showed the posterior mitral valve as three separated parts due to LSE (Fig. D, Video 4*). The patient was followed medically because left ventricle function and diameters were normal and his functional capacity was class 1.

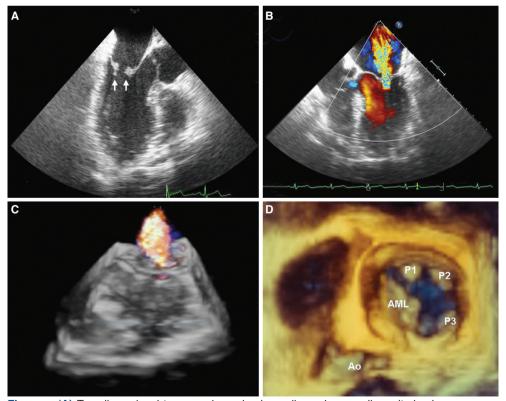

Figures— **(A)** Two-dimensional transesophageal echocardiography revealing mitral valve verrucous vegetations on the atrial surfaces of valve leaflets and **(B)** severe mitral regurgitation. **(C)** Three-dimensional full volume color Doppler TEE confirming severe mitral regurgitation and **(D)** 3D full volume TEE showing the posterior mitral valve as three seperated parts. Ao: Aorta; AML: Anterior mitral valve. *Supplementary video files associated with this presentation can be found in the online version of the journal.

