Images in Haematology

Edited by: Hamdi Akan M.D.



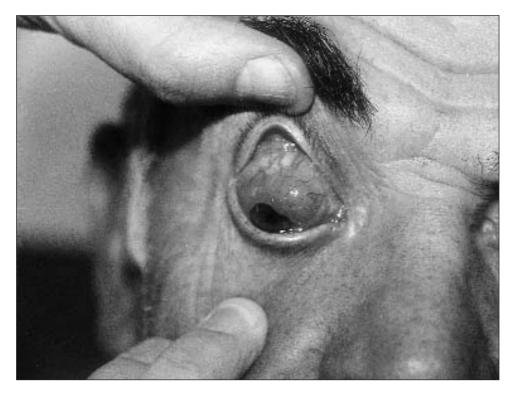

A 67 years old male patient was admitted to the hospital with a mass in the right eye. The biopsy revealed primary ocular adnexial and intraocular lymphoma. He was found to be Stage IE. He received 6 courses of CHOP chemotherapy with radiation therapy resulting in full remission.

Turgay FEN*, Kadri YAMAÇ**, Hayyam KIRATLI***