IMAGES IN HEMATOLOGY

DOI: 10.4274/tjh.galenos.2020.2020.0471 Turk J Hematol 2021;38:153-154

Flower-Like Plasma Cell Nuclei in Multiple Myeloma

Multipl Myelomda Çiçek Benzeri Plazma Hücre Nukleusu

🗅 Abibatou Sall¹, 🕑 Moussa Seck², 🕒 Diama Samb¹, 🕒 Blaise Faye¹, 🕲 Macoura Gadji¹, 🕩 Saliou Diop¹, 🕩 Awa Oumar Touré^{1,3}

¹Dalal Jamm Hospital, Laboratory of Hematology, Dakar, Senegal ²Cheikh Anta Diop University-Hematology, Hematology Clinic Department, Dakar, Senegal ³Aristide Le Dantec Hospital-Laboratory of Hematology Pasteur Avenue, Dakar, Senegal

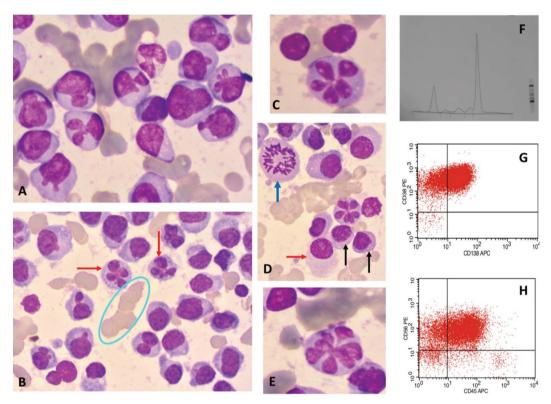

Figure 1. A) Plasma cells with dysmorphic nuclei. **B)** Flower-like nuclei (red arrow) and rouleaux (light blue circle). **C, E)** Flower-like nuclei. **D)** Mitotic event (blue arrow). Lymphoplasmacytic cells (black arrows). Red arrow: plasma cell with a prominent nucleolus. **F)** Monoclonal gamma globulin peak on protein electrophoresis. **G, H)** Flow cytometry showing CD38/138+, CD45^{weak}, and CD56+.

©Copyright 2021 by Turkish Society of Hematology Turkish Journal of Hematology, Published by Galenos Publishing House

Address for Correspondence/Yazışma Adresi: Abibatou Sall, M.D., Dalal Jamm Hospital,

Clinic of Hematology, Dakar, Senegal

E-mail : sallabibatou@gmail.com ORCID: orcid.org/0000-0001-5685-4417

Received/Geliş tarihi: August 12, 2020 Accepted/Kabul tarihi: September 28, 2020 A 43-year-old Senegalese man with no known past medical history was referred to our hospital for asthenia and bone pain. The blood count showed moderate leukocytosis (12x10⁹/L), severe anemia (hemoglobin: 53 g/L), and a normal platelet count (315x10⁹/L), while the blood smear examination showed marked rouleaux formation. Protein electrophoresis showed a monoclonal gamma peak (82 g/L, Figure 1F). Immunofixation revealed a monoclonal immunoglobin G kappa band.

The diagnosis of multiple myeloma was confirmed by bone marrow aspiration. Giemsa-stained marrow smears showed hypercellularity with a large majority of very atypical plasma cells, namely medium-sized to large cells with nuclear abnormalities (budding: Figure 1A), flower-shaped nuclei that are quite uncommon in myeloma (Figures 1B-1E), and prominent nucleoli (Figure 1D, red arrow). Lymphoplasmacytic cells were also present, as well as several mitotic events (Figure 1D, black and blue arrows).

On flow cytometry the plasma cells expressed weak CD45, CD38, CD138, and CD56 (Figures 1G and 1H) and cytoplasmic kappa light chain. CD19, CD20, CD79a, and CD10 were negative. HIV, HBV, HCV, and HTLV-1 serology were negative. FISH was not available; thus, we could not calculate the Revised International Staging System score. However, the International Staging System result was stage III (β 2 microglobulin = 5.9 mg/L).

Multiple myeloma is becoming more and more frequent in African populations. The key difference between African and Caucasian populations is the age of onset: 45-50 years in African populations and more than 60 years in Caucasians [1]. In addition, we note the presence of many poor prognosis factors in African patients resulting in earlier death. Delayed diagnosis and unavailability of new therapeutic agents and autografting could contribute to the poor outcome. However, genetic background and environmental factors could play a critical role and merit further studies [2].

Keywords: Plasma cell, Morphologic abnormalities, Multiple myeloma

Anahtar Sözcükler: Plazma hücresi, Morfolojik anormallikleri, Multipl myelom

Authorship Contributions

Surgical and Medical Practices: M.S., B.F., S.D.; Concept: A.S., A.O.T.; Design: A.S., B.F.; Data Collection or Processing: A.S., M.S.; Analysis or Interpretation: A.S., A.O.T.; Literature Search: A.S., D.S., M.G.; Writing: A.S., M.S., D.S., A.O.T.

Conflict of Interest: No conflict of interest was declared by the authors.

Financial Disclosure: The authors declared that this study received no financial support.

References

- 1. Kazandjian D. Multiple myeloma epidemiology and survival: a unique malignancy. Semin Oncol 2016;43:676-681.
- 2. Smith CJ, Ambs S, Landgren O. Biological determinants of health disparities in multiple myeloma. Blood Cancer J 2018;8:85.