DOI: 10.4274/tjh.2015.0294 Turk J Hematol 2016;33:168-169

Precursor B-Cell Lymphoblastic Lymphoma Presenting as a Spinal Mass at Initial Diagnosis

İlk Tanı Sırasında Spinal Kitle ile Prezente olan Prekürsör B-Hücreli Lenfoblastik Lenfoma

Oğuzhan Erol¹, Çiğdem Tokyol¹, Feyzullah Akyüz², Nuran Ahu Baysal³, Mehmet Sezgin Pepeler⁴

⁴Gazi University Faculty of Medicine, Department of Hematology, Ankara, Turkey

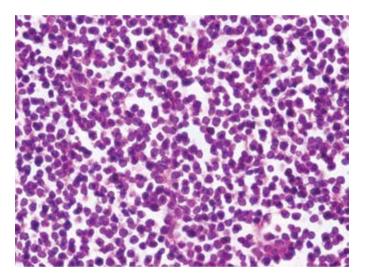

Figure 1. Lymphoid cells with irregular nuclei, dispersed nuclear chromatin, prominent nucleoli, and scant cytoplasm (H&E, 400×).

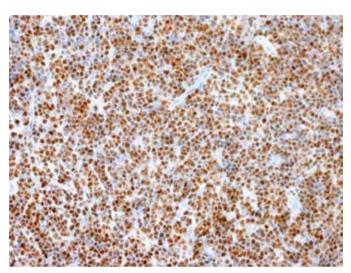

Figure 2. Diffuse expression of TdT in tumor cells (200x).

An 18-year-old male presented to the emergency department of our hospital with complaints of bilateral leg numbness and weakness since about a month. Magnetic resonance imaging of the spine revealed an extramedullary extradural mass at the T9-T11 level causing marked spinal cord compression. Emergent surgery was performed. An epidural mass was seen after laminectomy and partially removed. Microscopic examination showed a diffuse infiltration of small- to medium-sized lymphoid cells with irregular nuclei, dispersed nuclear chromatin, prominent nucleoli, and scant cytoplasm in adipose tissue (Figure 1). Immunohistochemical examination demonstrated that tumor cells stained positively for TdT, CD34,

CD10, CD20, CD79a, Pax-5, CD45, and Bcl-2 (Figure 2). Ki-67 showed immunoreactivity of 80% of tumor cells. Bone marrow and blood involvements were not detected. These findings led us to the diagnosis of precursor B-cell lymphoblastic lymphoma. He was given combination chemotherapy of R-HCVAD (rituximab, cyclophosphamide, vincristine, doxorubicin, dexamethasone, cytarabine, mesna, methotrexate). After the second dose of chemotherapy, complete response was achieved as assessed by positron emission tomography/computed tomography scan.

The spinal cord is an extremely rare initial site of involvement for B-cell lymphoblastic lymphoma. To our knowledge, there are only 3 reported cases in the English literature (Table 1) [1,2,3].



Address for Correspondence/Yazışma Adresi: Çiğdem TOKYOL, M.D.,

Afyon Kocatepe University Faculty of Medicine, Department of Pathology, Afyonkarahisar, Turkey

Phone: +90 272 246 33 04 E-mail: ctokyol@yahoo.com

 $^{^{1}}$ Afyon Kocatepe University Faculty of Medicine, Department of Pathology, Afyonkarahisar, Turkey

²Park Hospital, Clinic of Neurosurgery, Afyonkarahisar, Turkey

³Afyonkarahisar Public Hospital, Clinic of Hematology, Afyonkarahisar, Turkey

Table 1. Cases of isolated primary B-cell lymphoblastic lymphoma of the spine.					
Reference	Age	Location	Sex	First Manifestations	Treatment
Khalid et al. [1]	58	Thoracic spine	Female	Back pain and numbness	S+CT
Esin et al. [2]	29	Thoracic spine	Female	Acute walking difficulty in pregnancy	S+CT
Park et al. [3]	27	Thoracolumbar spine	Male	Back pain	S+CT+RT
Present case	18	Thoracic spine	Male	Bilateral leg numbness and weakness	S+CT
S: Surgery, CT: chemothe	rapy, RT: radioth	erapy.			

Lymphoblastic lymphoma should be included in the differential diagnosis of spinal masses.

Acknowledgment

Presented at the 25th National Congress of Pathology 2015, Bursa, Turkey.

Keywords: B-cell lymphoblastic lymphoma, Thoracic spine, Spinal cord compression

Anahtar Sözcükler: B-hücreli lenfoblastik lenfoma, Torasik vertebra, Spinal kord basısı

Authorship Contributions

Surgical and Medical Practices: Feyzullah Akyüz, Nuran Ahu Baysal, Mehmet Sezgin Pepeler; Concept: Çiğdem Tokyol; Design: Çiğdem Tokyol; Data Collection or Processing: Oğuzhan Erol; Analysis or Interpretation: Çiğdem Tokyol; Literature Search: Oğuzhan Erol; Writing: Oğuzhan Erol.

Conflict of Interest: The authors of this paper have no conflicts of interest, including specific financial interests, relationships, and/or affiliations relevant to the subject matter or materials included.

References

- Khalid I, Rival J, Salama ME, Banghar PK, Janakiraman N. Unusual presentations of hematologic malignancies: Case 2. Precursor B-cell lymphoblastic lymphoma presenting as spinal cord compression. J Clin Oncol 2004;22:1331–1333.
- Esin S, Tarim E, Abali H, Kardes O, Kocer EN, Alkan O. Management of precursor B-lymphoblastic lymphoma/leukaemia of thoracic spine in a pregnancy presenting with acute paraplegia. J Obstet Gynaecol 2012;32:485-486.
- 3. Park DA, Park SG, Kim SW. Solitary lymphoblastic lymphoma of the thoracic spine. J Korean Neurosurg Soc 2012;52:564–566.