## **Images in Haematology**

Edited by: Hamdi Akan M.D.



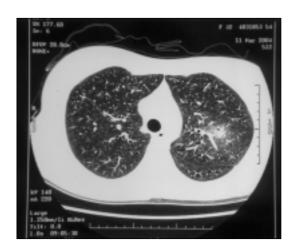

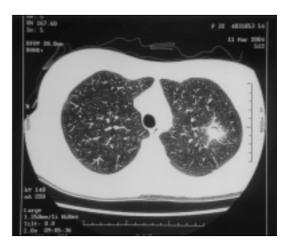

A 32 years-old woman with AML-M2 developed fever (38.5°C) on the third day of treatment. No infectious foci was found on physical examination. As she was neutropenic, cefepime + ami-kacin treatment was started. On the fourth day the patient was still febrile. Chest X-ray revealed nonspesific findings. Cefepime was replaced with meropenem. On the seventh day of fever, chest X-ray and serum galactomannan level detected by ELISA was normal. Empirical antifungal treatment was started with conventional amphotericin-B and computed tomography of thorax was performed. Ground glass appearence surrounding a big nodule (halo-sign) was detected. Also a crescent-like air bubble (air-crescent) was seen in the nodule. Fever resolved on the fourth day of antifungal therapy.

## Alpay AZAP<sup>1</sup>, Dilek YAĞCI<sup>1</sup>, Dılşa MIZRAK<sup>2</sup>, Selami TOPRAK<sup>2</sup>

- <sup>1</sup> Department of Clinical Bacteriology and Infectious Diseases, Ankara University Medical School,
- <sup>2</sup> Department of Hematology, Ankara University Medical School, Ankara, TURKEY