

DOI: 10.14744/SEMB.2017.09815 Med Bull Sisli Etfal Hosp 2019;53(3):318–321

# **Case Report**



# Surgical Treatment of Giant Liver Hemangioma, Case Report and Literature Review

📵 Gül Bora Makal, 🗓 Bilgehan Çağdaş Sonbahar, 🗓 Necdet Özalp

Department of General Surgery, Medical Park Ankara Hospital, Ankara, Turkey

#### Abstract

Hemangiomas are the most common benign primary hepatic neoplasms, often being incidentally discovered. In most of the cases, they are small, asymptomatic and often require follow up. Giant hemangiomas are known as being larger than 5 cm and mostly consists of a cavernous haemangioma, is usually asymptomatic, diagnosed incidentally. In this study, we aimed to show that giant hemangiomas would be treated safely with surgical resection without transarterial embolization before the surgery. We present a 56-year-old male patient with liver hemangioma, who was diagnosed incidentally on thorax computarised tomography and consulted to thorax disease clinic with coughing complaint for a month.

A case, which is rarely mentioned in literature, of a 30 cm sized asymptomatic giant cavernous hemangioma treated by surgical resection without any complication.

We suggest that some patients should go through surgical treatment even if they do not have any complaint. Not only symptoms but also size and risk of rupture by trauma should be considered in these cases. However, all possible circumstances must be taken under consideration. Transarterial embolization is not the necessary.

**Keywords:** Cavernous hemangioma; giant hemangioma; hepatic hemangioma.

Please cite this article as "Bora Makal G, Sonbahar BÇ, Özalp N. Surgical Treatment of Giant Liver Hemangioma, Case Report and Literature Review. Med Bull Sisli Etfal Hosp 2019;53(3):318–321".

emangioma is the most common benign tumour of the liver, which affects 3%-20% of the general population and also is diagnosed on autopsies. <sup>[1-3]</sup> The female to male ratio of the incidence of hemangiomas is 5:1, and they are identified more frequently in middle-aged women. <sup>[3]</sup> Although the pathogenesis of hemangioma is not clear, it is thought that hepatic haemangioma (HH) is a congenital vascular malformation or hamartoma. <sup>[4-6]</sup> Histologically, it is a mesenchymal lesion consisting of blood-filled vascular cavities of different size, surrounded by a simple layer of flat endothelial cells, supported by a fibrous connective tissue. In its typical form, three histological subtypes have been

described: the capillary haemangioma, the cavernous hemangioma and the sclerosed hemangioma (Table 1).<sup>[7]</sup>

Hemangioma is usually diagnosed incidentally on screening; like ultrasonography (US), computarised tomography (CT) or magnetic resonance imaging (MRI). In the sonography, it is a hyperechogenic, homogenous lesion presenting a posterior acoustic enhancement. In unenhanced CT, the density of the lesion is the same as the vessels. In MRI, the lesion presents a homogenous and hyperintense on T2-weighted images, hypointense on T1 weighted images and the absence of restriction of the apparent diffusion coefficient (ADC).<sup>[8, 9]</sup>



	Capillary haemangioma	Cavernous haemangioma	Sclerosed haemangioma
Histological composition	Reduced vascular spaces	Lerge vascular spaces	Extensive begining fibrosis at the centre of the lesion
	Extensive connective tissue	Not very extensive connective tissue	Avarage size (3.7 cm on the average)
Size	Small size (in general <1 cm)	Lesion <3 cm = typical appearance	
		Giant >4 cm	
Morphology	Nodular, homogenous	Well defined, internal septa	Geography map appearance, central scar capsular retraction, punctiform calcifications

Giant hemangiomas are known as being larger than 5 cm and mostly consist of a cavernous haemangioma, is usually asymptomatic, diagnosed incidentally often requires routine follow up. Indications for surgery include the presence of progressive abdominal symptoms, spontaneous or traumatic rupture, rapidly enlarging lesions, Kasabach–Merritt syndrome and unclear diagnosis (suspect of malignancy). [10–12] Four types of surgical procedures, including liver resection, enucleation, hepatic artery ligation, and liver

Resection and enucleation are the most commonly used surgical methods. In this operation, the most feared risk is massive intraoperative hemorrhage, especially in giant hemangiomas larger than 10cm in size, because of the likelihood of major vascular injury when resecting or enucleating the hemangioma.<sup>[17, 18]</sup>

transplantation, can be applied.[13-16]

In this study, we report a case of asymptomatic cavernous hepatic hemangioma about 30 cm in diameter protruding from left lobe to lower abdomen.

## **Case Report**

A 56 year old male incidentally is diagnosed on thorax CT (Fig. 1) who consulted to thorax disease clinic with coughing complaint for a month. When he was scanned with thorax CT, a giant liver hemangioma was seen at the lower images, which were about 30 cm. He was directed for consultation to our clinic. In our examination, we palpated a mass which lies from under the right subcostal to the paraumbilical area. We screened the mass with the US and MRI (Fig. 1).

We diagnosed the 30 cm giant hemangioma originating from the sol hepatic lobe and very close to the gallbladder. He showed no symptoms about this situation. We decided to operate after we tried embolization, which was unsuccessful because of technical difficulty. All of the complications about the surgical procedure, including death were explained, and patients' consent for surgical procedure, was obtained. On admission, patients' all

laboratory parameters were normal except platelet level, which was 132x103. We prepared blood suspensions for transfusion (such as erythrocyte, thrombocyte susp). During the operation, we made chevron incision. When we entered the abdomen, we saw a cavernous mass which covered 2/3 of the abdominal cavity. We elevated a mass to reach to hepatoduodenal ligament. There was no invasion. Then, we performed left hepatectomy within 25 minutes (Fig. 2). After resection, we made hemorrhage control, and the raw surface of the liver was checked for bile leaks and the omentum was placed over the free surface; a silicone drain was placed to allow postoperative bile leakage and hemorrhaging to be monitored. After four days, the patient was discharged, and no complication was observed. The pathological result came as cavernous hemangioma (Fig. 2).

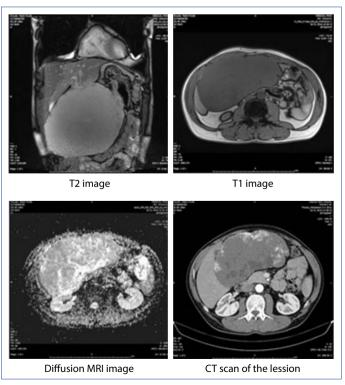

Figure 1. Abdomen MRI and thorax CT images.

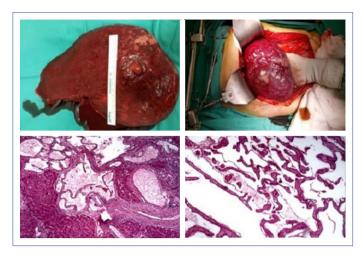

Figure 2. Intraoperative and pathological images.

## Discussion

Many studies report that the size is not the absolute criteria for surgical treatment of hemangioma. Giant hemangiomas are usually silent, show no symptoms and recognized incidentally.<sup>[19]</sup> Etemadi et al.<sup>[20]</sup> reported that pain was attributed to hemangioma in only 12.6% of patients. They had a low but relevant risk of rupture (3.2%).<sup>[21]</sup> The presence of symptoms (abdominal pain or discomfort) mostly is the indication for surgery. Increasing size, intratumoral thrombosis or hemorrhage may cause pain, as a result of liver capsule distension. Abdominal fullness and palpable masses are associated with space occupation or compression caused by the lesion.<sup>[19, 22, 23]</sup> Zang et al.<sup>[24]</sup> found that 66.3% (57 of 86) of the patients had abdominal discomfort, pain or a palpable mass.

In addition to the surgical resection, radiotherapy, hepatic artery ligation or embolization can be applied to these cases. [11, 25] In our case, there was a giant hemangioma, almost 30 cm, with no complaint which could be palpated on the abdominal wall. Actually, it was surprising that he had not realized such a huge mass on the abdominal wall. Even though there was no complaint, we decided to perform surgical resection because of rupture risk (e.g. trauma). Once a hepatic hemangioma ruptures, the mortality rate may be as high as 70%. [26] Also, giant or cavernous hemangiomas larger than 10 cm are rare and ones reaching 20-40+cm[27] are even rare in the literature. Some surgeons, on the contrary to the latter, prefer to conduct surgery rather than to proceed with observation. [28, 29]

The most common surgical procedures are enucleation and resection. Some surgeons prefer enucleation, some of them prefer resection. Between the two techniques, there are some advantages and disadvantages. It is said that, enucleation is performed in a shorter operative time and

causes less intraoperative bleeding.<sup>[24, 30-32]</sup> On the other hand, by surgical resection, occluding left hepatic vein, making pringle maneuver and decreasing central venous pressure (supported anesthesia), the operative time can be shortened, and bleeding can be less. On the contrary, when enucleation is being performed and if you enter the capsule of hemangioma, it can be hard to get bleeding under control. Also, in our case hemangioma was covering nearly all the left lobe. Some researchers say that preoperative embolization of hemangioma is useful and decreases bleeding. Most of the reports published to date have used transarterial embolization (TAE) to convert inoperable hemangiomas into operable ones. Because embolization reduces the size of the mass, surgical maneuvers can be done easier.[33, 34] The common complications of TAE for the treatment of hepatic hemangiomas are nausea, vomiting, abdominal distention, fever, hepatic dysfunction, abnormal embolization and intrahepatic bile duct injury.[35, 36] On the other hand, evidence supporting the role of preoperative angiography and embolization is less clear. Results of this procedure are controversial because of the fear of causing ischemia, intracavitary bleeding or infection.[11] In our case, we tried to conduct embolization preoperatively. However, it was not successful; hence, we preferred left lobectomy.

#### Conclusion

We report a giant hemangioma successfully treated with surgical resection. We suggest that some patients, who have giant hemangioma, should go through surgical treatment even if they do not have any complaint. Not only symptoms but also size and risk of rupture by trauma should be considered in these cases. However, we should note that all possible circumstances must be taken under consideration.

#### **Disclosures**

**Informed consent:** Written informed consent was obtained from the patient for the publication of the case report and the accompanying images.

**Peer-review:** Externally peer-reviewed. **Conflict of Interest:** None declared.

**Authorship Contributions:** Concept – G.B.M., N.Ö.; Design – OBM, NÖ; Supervision – G.B.M.; Materials – G.B.M., B.Ç.S., N.Ö.; Data collection &/or processing – G.B.M., B.Ç.S.; Analysis and/ or interpretation – G.B.M.; Literature search – G.B.M.; Writing – G.B.M.; Critical review – G.B.M.

#### References

- 1. Choi BY, Nguyen MH. The diagnosis and management of benign hepatic tumors. J Clin Gastroenterol 2005;39:401–12. [CrossRef]
- 2. Schwartz SI, Husser WC. Cavernous hemangioma of the liver. A sin-

- gle institution report of 16 resections. Ann Surg 1987;205:456-65.
- 3. Trotter JF, Everson GT. Benign focal lesions of the liver. Clin Liver Dis 2001;5:17–42. [CrossRef]
- 4. Lehmann FS, Beglinger C, Schnabel K, Terracciano L. Progressive development of diffuse liver hemangiomatosis. J Hepatol 1999;30:951–4. [CrossRef]
- Saegusa T, Ito K, Oba N, Matsuda M, Kojima K, Tohyama K, et all. Enlargement of multiple cavernous hemangioma of the liver in association with pregnancy. Intern Med 1995;34:207–11. [CrossRef]
- Graham E, Cohen AW, Soulen M, Faye R. Symptomatic liver hemangioma with intra-tumor hemorrhage treated by angiography and embolization during pregnancy. Obstet Gynecol 1993;81:813–6.
- Ishak KG, Anthony PP, Niederau C, Nakanuma Y. Mesenchymal tumours of the liver. In: Hamilton SR, Aaltonen LA, editors. World Health Organization Classification of Tumours: Pathology and Genetics of Tumours of the Digestive System. Lyon: IARC Press; 2000. p. 191–8.
- 8. MM Machado, AC Ferreira Rosa, MS Lemes, OM da Mota, OO da Silva, PMD Oliveira Campoli, et all. Liver hemangiomas: ultrasound and clinical features. Radiologia Brasileira 2006;39,6:441–6. [CrossRef]
- 9. Yu JS, Kim MJ, Kim KW, Chang JC, Jo BJ, Kim TH, et all. Hepatic cavernous hemangioma: sonographic patterns and speed of contrast enhancement on multiphase dynamic MR imaging. AJR Am J Roentgenol 1998;171:1021–5. [CrossRef]
- 10. Pulvirenti E, Toro A, Di Carlo I. An update on indications for treatment of solid hepatic neoplasms in noncirrhotic liver. Future Oncol 2010;6:1243–50. [CrossRef]
- 11. Duxbury MS, Garden OJ. Giant haemangioma of the liver: observation or resection? Dig Surg 2010;27:7–11. [CrossRef]
- Hoekstra LT, Bieze M, Erdogan D, Roelofs JJ, Beuers UH, van Gulik TM. Management of giant liver hemangiomas: an update. Expert Rev Gastroenterol Hepatol 2013;7:263–8. [CrossRef]
- Starzl TE, Koep LJ, Weil R 3rd, Fennell RH, Iwatsuki S, Kano T, et all. Excisional treatment of cavernous hemangioma of the liver. Ann Surg 1980;192:25–7. [CrossRef]
- 14. Alper A, Ariogul O, Emre A, Uras A, Okten A. Treatment of liver hemangiomas by enucleation. Arch Surg 1988;123:660–1. [CrossRef]
- 15. Nishida O, Satoh N, Alam AS, Uchino J. The effect of hepatic artery ligation for irresectable cavernous hemangioma of the liver. Am Surg 1988;54:483–6.
- Tepetes K, Selby R, Webb M, Madariaga JR, Iwatsuki S, Starzl TE.
  Orthotopic liver transplantation for benign hepatic neoplasms.
  Arch Surg 1995;130:153–6. [CrossRef]
- 17. Jiang H, Chen Z, Prasoon P, Wu H, Zeng Y. Surgical Management for Giant liver Hemangiomas Greater Than 20 cm in Size. Gut Liver 2011;5:228–33. [CrossRef]
- Yedibela S, Alibek S, Müller V, Aydin U, Langheinrich M, Lohmüller C, et all. Management of hemangioma of the liver: surgical therapy or observation? World J Surg 2013;37:1303–12. [CrossRef]
- 19. Caseiro-Alves F, Brito J, Araujo AE, Belo-Soares P, Rodrigues H, Cipriano A, et all. Liver haemangioma: common and uncommon findings and how to improve the differential diagnosis. Eur Radiol 2007;17:1544–54. [CrossRef]

- 20. Etemadi A, Golozar A, Ghassabian A, Zarei M, Hashemi Taheri AP, Dawsey SM, et all. Cavernous hemangioma of the liver: factors affecting disease progression in general hepatology practice. Eur J Gastroenterol Hepatol 2011;23:354–8. [CrossRef]
- 21. Popescu I, Ciurea S, Brasoveanu V, Hrehoret D, Boeti P, Georgescu S, et all. Liver hemangioma revisited: current surgical indications, technical aspects, results. Hepatogastroenterology 2001;48:770–6.
- 22. Yoon SS, Charny CK, Fong Y, Jarnagin WR, Schwartz LH, Blumgart LH, et all. Diagnosis, management, and outcomes of 115 patients with hepatic hemangioma. J Am Coll Surg 2003;197:392–402.
- 23. Zhang W, Huang ZY, Ke CS, Wu C, Zhang ZW, Zhang BX, et all. Surgical Treatment of Giant Liver Hemangioma Larger Than 10cm: A Single Center's Experience With 86 Patients. Medicine (Baltimore) 2015;94:1420. [CrossRef]
- 24. Zagoria RJ, Roth TJ, Levine EA, Kavanagh PV. Radiofrequency ablation of a symptomatic hepatic cavernous hemangioma. AJR Am J Roentgenol 2004;182:210–2. [crossRef]
- 25. Seo HI, Jo HJ, Sim MS, Kim S. Right trisegmentectomy with thoracoabdominal approach after transarterial embolization for giant hepatic hemangioma. World J Gastroenterol 2009;15:3437–9.
- 26. Koszka AJ, Ferreira FG, de Aquino CG, Ribeiro MA, Gallo AS, Aranzana EM, et all. Resection of a rapid-growing 40-cm giant liver hemangioma. World J Hepatol 2010;2:292–4. [CrossRef]
- 27. Bajenaru N, Balaban V, Săvulescu F, Campeanu I, Patrascu T. Hepatic hemangioma -review-. J Med Life 2015;8:4–11.
- 28. Choi J, Lee YJ, Hwang DW, Chon SH, Nagpal A, Park KM. Surgical treatment of giant hepatic hemangiomas: technical point of view. Am Surg 2011;77:48–54.
- 29. Kuo PC, Lewis WD, Jenkins RL. Treatment of giant hemangiomas of the liver by enucleation. J Am Coll Surg 1994;178:49–53.
- 30. Gedaly R, Pomposelli JJ, Pomfret EA, Lewis WD, Jenkins RL. Cavernous hemangioma of the liver: anatomic resection vs. enucleation. Arch Surg 1999;134:407–11. [CrossRef]
- 31. Hamaloglu E, Altun H, Ozdemir A, Ozenc A. Giant liver hemangioma: therapy by enucleation or liver resection. World J Surg 2005;29:890–3. [CrossRef]
- 32. Lupinacci RM, Szejnfeld D, Farah JF. Spontaneous rupture of a giant hepatic hemangioma. Sequential treatment with preoperative transcatheter arterial embolization and conservative hepatectomy. G Chir 2011;32:469–72.
- 33. Zhou JX, Huang JW, Wu H, Zeng Y. Successful liver resection in a giant hemangioma with intestinal obstruction after embolization. World J Gastroenterol 2013;19:2974–8. [CrossRef]
- 34. Yu JS, Kim KW, Park MS, Yoon SW. Bile duct injuries leading to portal vein obliteration after transcatheter arterial chemoembolization in the liver: CT findings and initial observations. Radiology 2001;221:429–36. [CrossRef]
- 35. Zeng Q, Li Y, Chen Y, Ouyang Y, He X, Zhang H. Gigantic cavernous hemangioma of the liver treated by intra-arterial embolization with pingyangmycin-lipiodol emulsion: a multi-center study. Cardiovasc Intervent Radiol 2004;27:481–5. [CrossRef]