MAHMUT N. DORAL EMRE ACAROGLU ERTUGRUL SENER METIN BAYDAR ERTAN OZTURK

THE USE OF COLCHICINE IN ARTHROSCOPIC WASH-OUT FLUID IN EARLY DEGENERATIVE ARTHRITIS OF THE RABBIT KNEE JOINT

SUMMARY: The effects of arthroscopic wash-out method with colchicine was studied in early degenerative arthritis of rabbits knee joint induced by sulphurus. Histopathologic changes and PGE_2 , LTB_4 like activities of articular tissue were the main parameters of evaluation in this study. Elevation of the mediator levels and histologic changes induced by the injection of 2% solution of sulphurus were improved following arthroscopic wash-out with solutions containing colchicine and diclofenac sodium. Those findings are taken as an evidence for the therapeutical value of arthroscopic wash-out in the treatment of early degenerative arthritis. In conclusion, early knee joint degenerative arthritis induced by intraarticular injection of sulphurus, both PGE_2 and LTB_4 activities were increased and closely correlated to the histopathological findings. Intraarticular wash-out with colchicine and diclofenac sodium significantly inhibited the elevated activities of both mediators and improved the regeneration of altered tissue.

Key Words: Osteoarthritis of the knee, colchicine, arthroscopic wash-out.

INTRODUCTION

The early degenerative changes in cartilage and synovial tissues of knee joint are manifested by pain and limitation of motion. Degenerative changes are frequently seen in hyaline cartilage. Cell death ensues because of the calcification of cartilage. This degenerated cartilage has a very limited capacity of regeneration.

Arachidonic acid metabolites PGE_2 and LTB_4 plays important roles in inflammation. PGE_2 synthesis increases in inflamed synovial tissue and makes a tonic inhibition of T lymphocytes (11). It is also reported that the most potent chemotactic lipoxygenase product on polymorphonuclear leucocytes in the infected area is LTB_4 (7).

The aim of this study is to investigate a new treatment in the treatment of early degenerative arthritis, and the role of arachidonic acid metabolites in the pathogenesis of experimentally induced degenerative arthritis. The changes in their activities by the use of diclofenac sodium and colchicine and the histopathological changes were also studied.

MATERIALS AND METHODS

Thirty four knees of seventeen New Zealand while rabbits, 1.6 to 2.3 kg in weight and 10+/-5 months old were used for the experiments carried out of the Surgical Research Center of Hacettepe Medical School. Knee joints of six rabbits were injected 2% sulphurus suspension in carboxymethylcellulose in the dose of 100 mg/kg. Knee joints of the control group (6 rabbits) were injected carboxymethylcellulose in similar volumes. Three weeks later, specimens from cartilage and meniscal tissues were surgically removed under Sodium pentobarbital anesthesia (30 mg/kg IV) in order to determine histopathological changes and PGE₂, LTB₄ like activities.

Wash-out with colchicine

The joints were washed-out with colchicine (5 mg/kg in lactated Ringer's solution) one week after sulphurus injection. The wash-out of the knee joints were performed with two puncture

From Department of Orthopedics and Traumatology, Hacettepe University,

From Department of Orthopedics and Traumatology, Gazi University, From Gülhane Military Academy of Medicine, Ankara, Turkiye.

Table 1: Wash-out with colchicine.

Rabbit (Number)	Knee (number)	Wash-out time	Investigated time
3	6	1st and 2nd week	3rd week
3	6	3rd and 4th week	5th week

needles inserted into the joint, one from medial the other from lateral. Wash-out fluid was given from one side and aspirated from the other. The wash-out was continued for one week and the rabbits were sacrificed in the 3rd week under anesthesia. Histopathologic examination of the joint cartilage and meniscal tissue were carried out and PGE_2 and LTB_4 like activities were measured. Six rabbit knee joints injected with colchicine 3 weeks after the injection and that was repeated at the end of the 4th week. These rabbits were sacrificed in the 5th week for investigation (Table 1).

Wash-out with diclofenac sodium

A similar experimental design was used for the wash-out with diclofenac sodium (3.75 mg/kg in lactated Ringer's solution).

PGE₂ and LTB₄ measuring

 PGE_2 and LTB_4 like activities were determined by using the method of Vane (18) and Anderson *et al.* (1), Samhoun and Piper (1987), (1, 15) respectively. The tissues were divided into two parts, extraction was done by using the methods of Gilmore *et al.* (9) for PGE_2 , Folco and Sala (6) for LTB_4 . The results were statistically analyzed using Student's t-test.

Histopathological study

Bone tissues were stored in 10% formalin for 24 hours. They were held in 10% formic acid after softening and washed in tap water for 24 hours. Since were obtained from the thickest portion of the articular cartilage. Slices from particular soft tissues were

Table 2: PGE_2 and LTB_4 like activities of the knee joint tissues (mean \pm SEM of 6 experiments).

	PGE ₂ like activity equivalent to PGE ₂ (ng/g)	LTB ₄ like activity equivalent to LTB ₄ (ng/g)	Ratio PGE ₂ /LTB ₄
Normal tissue	6.6±0.4	0.3±0.009	22
Carboxy- methylcellulose 20%	6.4±	0.4±	16
Sulphurus 100 mg/kg	23.2±	0.8±	29
Colchicine 5 mg/kg	1.8±0.2	0.4±0.07	4.5

Figure 1: The histopathological view of the carboxymethylcellulose injected knee joint shows the atropy of the articular cartilage.

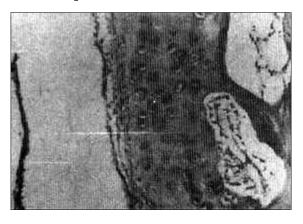

Figure 2: The healthy appearance of the chondrocytes.

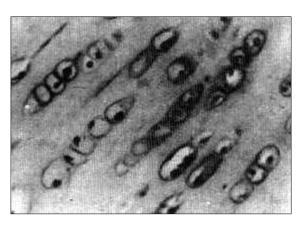

also prepared. Those were dehydrated in alcohol, put in xylose and placed in paraffin. The 5 micron thick slices were stained with Hematoxylin-eosin for light microscopic analyze.

RESULTS

PGE₂ and LTB₄ like activities of the tissues are summarized in Table 2.

Histopathological changes

Figures 1 and 2 represent the histological structure of joint from intact and carboxymethylcellulose injected knees. No changes were seen in the structure of the cartilage. Regional disappearance of cartilage and increase of cell count in the lacunae and columnar arrangement which means active degeneration of chondrocytes were seen in the sulphurus injected knee joints (Figure 3). The articular cartilage became thinner and the vertical splits were observed.

Figure 3: The histopathological view of 2% sulphurus injected rabbit knee joint shows gross articular disruption and the cartilage-subchondral bone interface.



Figure 4: The pathologic changes in 2% sulphurus injected joint pretreated with diclofenac sodium (3.75 mg/kg intraarticularly). See the excessive regenerative activity as depicted by the appearance of double nuclear and column formation of the chondrocytes.

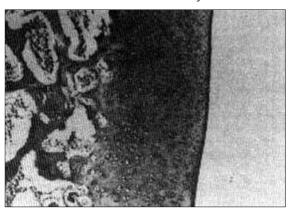

Figure 5: The thinning of the articular cartilage and the initial at tempts of regeneration are seen.

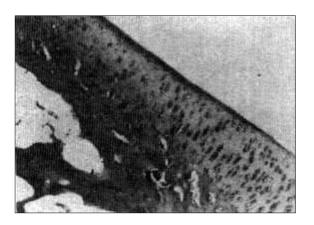

Journal of Islamic Academy of Sciences 4:1, 83-86, 1991

Figure 6: Typical columns and regeneration symptoms in the 3rd week in a joint treated with colchicine (5mg/kg intraarticularly).



Figure 7: Attempts of regeneration of the chondrocytes are seen.

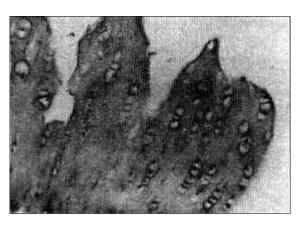

Histological examinations of diclofenac sodium pretreated joints have shown double nuclei in cells, increase in cell count and recovery of the normal articular cartilage thickness (Figure 4).

Histological examination of colchicine pretreated joints in the week have shown the recovery of the columnar appearance and other regenerative signs (Figures 5-7).

DISCUSSION

Various methods of producing degenerative changes in joints have been described. Local trauma, infection, intraarticular injection of papain are well known methods (17). Our studies have confirmed that intraarticular injection of sulphurus is capable of producing degenerative changes. Similar histopathologic changes were observed in our study as well.

The results of the present study indicate that there is a close correlation between PGE₂ and LTB₄ like activities of tissues and evidence of degenerative changes.

Wash-out with colchicine and diclofenac sodium significantly inhibit the increased mediator activities. Both drugs also stimulate the recovery of the degenerative changes.

This effect of colchicine may be due to the inhibition of leukocyte migration, glycoprotein production and secretion in granulocytes (2, 3, 6, 8,12,14,16). It has been shown that parenteral injection of colchicine inhibits LTB_4 a real mediator of vertebral disc diseases (2).

According to histological examination, double nuclei in cells and cell columns were observed in colchicine and diclofenac sodium washed knees at the end of the second week. The count of double nuclei and columns exceeded those in unwashed knees. These results confirm our knowledge (20, 21).

In conclusion, early knee joint degenerative arthritis induced by intra articular injection of sulphurus, both PGE₂ and LTB₄ activities were increased and that closely correlated with the pathologic data. Intra articular washout with colchicine and diclofenac sodium significantly inhibited the elevated activities of both mediators and improved the regeneration of the tissues.

ACKNOWLEDGEMENTS

The authors thank to Naci Bor M. D. Head of the Surgical Research Department of Hacettepe University, Sevim Ercan M. D. from the Department of Pharmacology and Ömer Uluoglu M. D. from the Department of pathology of Gazi University, Ankara and to Kaya Alpar M. D. FRCS from Birmingham University, U.K., for their invaluable assistance in this study and in the preparation of this manuscript.

REFERENCES

- 1. Anderson WH, O'Dannel M, Simco BA, Walton AF: An in vivo model for measuring antigen induced SRSA mediated bronchoconstriction and plasma SRS: H levels in genetics. Br J Pharmacol, 78:67,1983.
- 2. Schnebel BE, Simmons JW: The use of oral colchicine for low back pain. J Clin Invest, 13:354, 1987.
- 3. Brogden RN: Diclofenac sodium: A review of it's pharmacological properties and therapeutic use in rheumatic diseases and pain of varying origin. Drugs, 20:24, 1980.
- 4. Doral MN, Atik SO, Laleli Y, Korkusuz F: Gonartrozda artroskopik wash-out ve immunolojik denge. Acto Ortop Trauma Turcica, 22:74, 1988.

- 5. Doral MN: Arthroscopy in diagnosis and surgical treatment of degenerative arthritis. The Turkish Journal of Orthopedics Traumatology and Rehabilitation, 2:148, 1985.
- 6. Ford-Hutchinson C: Leukotrienes: Their formation and role as inflammatory mediators. Fed Proc, 44:25, 1985.
- 7. Francis AE: Theoretical considerations for the use of colchicine (articularum) in disk diseases. J Neurol Orthop Surg, 7:235, 1986.
- 8. Feuenstein G: Leukotrienes and the cardiovascular system. Prostoglandins, 27:781, 1984.
- 9. Goetal EJ: Oxygenation products of arachidonic acid as mediators of hypersensitivity and inflammation. Med Sci Notrh Amer, 65:809, 1981.
- 10. Ungueria, Carriero, Contropoulos : Basic Histology, p 109, 1975.
- 11. Kershenobich D : Colchicine in the treatment of cirrhosis of the liver. N Eng J Med, 318:1709, 1980.
- 12. Miossec P, Kashdivac T: Inhibitor of interleukin-2 in rheumatism. Arthritis Rheumatism, 30:12, 1987.
- 13. Cotran-Kumar R: Pathologic basis of the disease, p 1350. 1984.
- 14. Spilberg I: Mechanism of colchicine action in acute urate cyristal induced arthritis. J Clin Invest, 64:775, 1979.
- 15. Sweet LS: Experimental chondrolysis. JBJS 50B; 440, 1978.
- 16. Leiger T, Clarris BJ, Ash PE, van Damme J, Saklatvala J, Hamilton JA: Interleukin-1B and interleukin-1 stimulate the plasminogen activator activity and prostaglandin E2 levels of human synovial cells. Arthritis and Rheumatism, 30:562, 1987.
- 17. Urocklehurst WE: Occurrence of unidentified substance during anaphylactic schock in cay lung. Physiol, London, 120:16, 1953.
- 18. Vane JR: A sensitive method for the assay of 5-hydroxy triptamine. Br J Pharmac, 12:344, 1957.
- 19. Wallis WJ, Simkin PA, Help WB: Protein traffic in human synovial effusions. Arthritis Rheumatism, 30:57, 1987.

Correspondence:
M. N. Doral
Department of Orthopedics and
Traumatology,
Hacettepe University,
Ankara, TURKIYE.