Congestive cardiac failure as a presentation of neonatal Graves in twin

Somosri Ray, Rakesh Mondal, Tapas Sabui, Rupa Biswas

Department of Pediatrics, Medical College and Hospital, Kolkata, West Bengal, India

ABSTRACT

Neonatal Graves is a rare entity and neonatal thyroid storm is even rarer. Graves disease is an autoimmune disorder with production of thyroid stimulating immunoglobuline (TSI) resulting in diffuse toxic goiter. Neonatal thyrotoxicosis presents with hyper-excitability, poor weight gain, tachycardia. We report a case of congestive cardiac failure with paroxysmal supraventricular tachycardia as a presentation of neonatal Graves in twin babies.

Key Words: Congestive cardiac failure, Graves's disease, paroxysmal supraventricular tachycardia, thyroid storm

Introduction

Neonatal Graves occurs only 1 in 70 cases of thyrotoxic pregnancies (1). In most cases neonatal disease is due to transplacental passage of receptor stimulating thyrotropin (TRSAb). Neonatal thyrotoxicosis usually present with hyper excitability, poor weight gain, tachycardia (2). Rarely it may manifest with cholestatic jaundice, hyperammonemia, hepatosplenomegaly thrombocytopenia, Congestive cardiac failure following paroxysmal supraventricular tachycardia in neonatal Graves is hitherto unreported.

Case report

Twin babies were born by vaginal delivery to a 25 year-old primipara woman. Mother was diagnosed to have Grave's disease antenatal. It was a preterm labour at 34 week of gestation. Mother was diagnosed to have Graves disease at 5 month of pregnancy and was on carbimazole (5mg twice daily) and propranolol 10 mg tablet daily since then. Mother had a goiter and exopthalmos as the disease was poorly controlled because of poor compliance (Figure 1). Mother had no other complications. On examination, 1st twin, girl weighing 2.1 kg, appropriate for gestation and did not have birth asphyxia. During admission after birth this baby appeared to be extremely restless, irritable, hyperactive and unusually alert with wide opened eye (Figure 2). Baby had heart rate of 160-170/min, respiratory rate of 70/min, mean arterial

pressure of 51mm of Hg. She had no visible thyromegaly. Within 8 hours of life, baby became more tachypneic and had heart rate was 230-250 /min with capillary refilling time of < 3 seconds. Liver was palpable 2.5 cm. During stay at neonatal intensive care unit (NICU) baby developed unconjugated hyperbillirubinemia on 3rd day. Investigation of 1st twin revealed negative sepsis screen with blood sugar of 80 mg/dL, sodium 140 mEq/dL, potassium 3.6 mEq/dL and calcium 9.5 Echocardiography (ECG) paroxysmal supraventricular tachycardia. ECG showed no structural heart defect. On third day of billirubin level was (unconjugated-12mg/dl). Hormonal measurements were as follows; TSH-0.09 micro unit /ml (normal cord blood and neonatal value -<25), T4-24.86 ng/dL (normal upto 3 days of life 8.2-19.9), T3-2.39 ng/dL (normal in neonate-0.75-2.6), TRSAb -160 5U/L (>14U/L-Positive). 2nd twin, girl, weighing 1.7 kg, small for gestation was hyperactive and had alert look with wide opened eyes. At 8hrs of life baby had heart rate 220/min and respiratory rate 80/min, mean arterial pressure of 50 mm of Hg with capillary refilling time of <3 seconds. She also had no goiter. Investigation revealed negative sepsis screen, blood sugar of 98 mg/dL, sodium 140 mEq/dL, potassium 4 mEq/dL and calcium 9.3 mg/dL. **ECG** showed paroxysmal supraventricular tachycardia. There was no structural defect in echocardiography. On 3rd day investigations T4-21.98 revealed TSH-0.04 microunit/mL, ng/dL, T3-2.25 ng/dL, TRSAb-156.5 U/L.

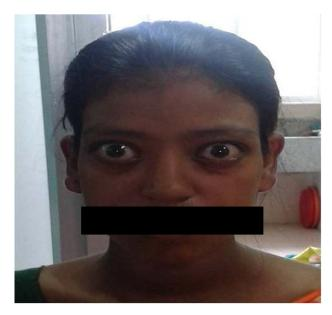

Fig. 1. Mother with Graves showing exopthalmos and goiter.

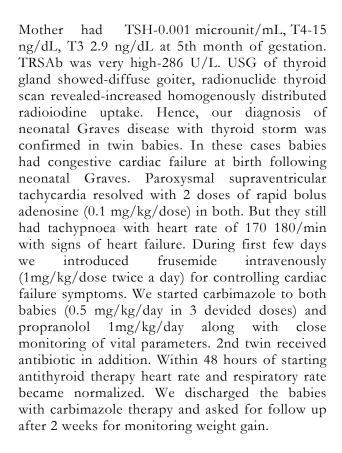

Discussion

Causes of congestive cardiac failure at birth usually occurs due to congenital heart disease like hypoplastic left heart syndrome (HLHS), severe tricuspid and pulmonary insufficiency and critical aortic stenosis etc (5). Perinatal asphyxia with

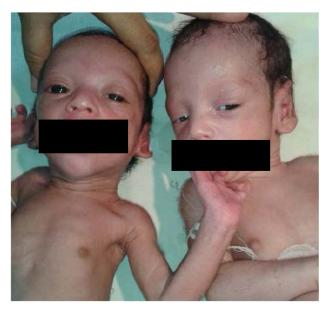

Fig. 2. Twin babies with hyper alert look and wide opened eyes.

myocardial injury, and neonatal arrhythmia may also present with congestive cardiac failure. Estimated incidence of SVT in neonate is approximately 1 in 25000 (6). The common causes hyperthermia, sepsis, hypoglycemia, myocarditis etc, congenital heart disease. PSVT due to neonatal thyrotoxicosis is extremely rare (6). Neonatal hyperthyroidism occurs in only 2% of newborns born to mothers with a history of Graves's disease (7). The finding of very high level of TRSAb in these mothers usually predicts the occurrence of affected newborns. Very high level of TRSAb usually results in classical neonatal hyperthyroidism as in our cases. Most babies are premature as well as small for date as in our cases. Classical neonatal Graves also have exopthalmos, tachypnoea, tachycardia, hypertension alert look etc. as in our case. Only one case series of 32 pregnancies with maternal thyrotoxicosis done in AIIMS showed one affected newborn with thyrotoxicosis and goiter (8). As per report by al, (9) chance of neonatal Zakarija et thyrotoxicosis is 100% when mother have TRSAb titre >500% of normal. In a newborn with congestive cardiac failure and hyper alert look possibility of neonatal thyrotoxicosis should be ruled out.

References

1. Polak M. Hyperthyroidism in early infancy:pathogenesis, clinical features and diagnosis with a focus on neonatal hyperthyroidism. Thyroid 1998; 8: 1171-1177.

- 2. Polak M, Legac I, Vuillard E, et al. Congenital Hyperthyroidism: The Fetus as a Patient. Horm Res 2006; 65: 235-242.
- 3. Dryden C, Simpson JH, Hunter LE, Jackson L. An unusual cause of neonatal coagulopathy and liver disease. J Perinatol 2007; 27: 320-322.
- 4. Beroukhim RS, Moon TD, Felner EI. Neonatal and thyrotoxicosis conjugated hyperbilirubinemia. J Matern Fetal Neonatal Med 2003; 13: 426-428.
- 5. Van der Hulst AE, Delgado V, Blom NA, et al. Cardiac resynchronization therapy in paediatric and congenital heart disease patients. Eur Heart J Sep 2011; 32: 2236-2246.
- Wakai RT, Strasburger JF, Li Z, et al. Magnetocardiographic rhythm patterns

- of initiation and termination fetal supraventricular tachycardia. Circulation 2003; 107: 307.
- Polak M, Le Gac I, Vuillard E, et al. Fetal and neonatal thyroid function in relation to maternal Graves' disease. Best Pract Res Clin Endocrinol Metab 2004; 18: 289-302.
- 8. Kriplani A, Buckshee K, Bhargava VL, Takkar D, Ammini AC. Maternal and perinatal outcome in thyrotoxicosis complicating pregnancy. Eur J Obstet Gynecol Reprod Biol 1994; 54: 159-163.
- Zakarija M, McKenzie JM, Hoffman WH. Prediction and therapy of intrauterine and late onset neonatal hyperthyroidism. J Clin Endocrinol Metab 1986; 62: 368-374.

East J Med Volume:22, Number:1, January-March/2017