# Atypical clinical and neuroradiological presentation in a patient with mitochondrial neurogastrointestinal encephalomyopathy with anterior leukoencephalopathy

Serap Teber<sup>a,\*</sup>, Arzu Yılmaz<sup>a</sup>, Mehmet Akif Teber<sup>b</sup>, Ömer Bektaş<sup>a</sup>, Erhan Aksoy<sup>a</sup>, Gülhis

Deda<sup>a</sup>

<sup>a</sup> Department of Pediatric Neurology, University of Ankara, Faculty of Medicine, Turkey

<sup>b</sup> Department of Radiology, Etlik Specialization Training and Research Hospital, Turkey

**Abstract.** The clinical presentation of mitochondrial neurogastrointestinal encephalomyopathy (MNGIE) is somewhat varied. Here we report a 14 year old patient who had been followed for iron and zinc deficiency anemia since 1 year old and who did not respond to several regimes of iron and zinc therapy. He was diagnosed with MNGIE when he had developed opthalmoplegia at 14 years of age. In contrast with a diffuse leukoencephalymyopathy generally seen in MNGIE patients, cranial MRI showed that the leukoencephalopathy was localized mainly to the frontal lobes of the patient at his first admission.

Key words: MNGIE, anemia, leukoencephalopathy

## **1. Introduction**

Mitochondrial neurogastrointestinal encephalomyopathy (MNGIE) is an autosomal recessive disease caused by mutations in the gene encoding thymidine phosphorylase (ECGF1) (1). In patients with MNGIE, severe reduction of thymidine phosphorylase (TP) activity results in systemic accumulation of its substrates, thymidine (dThd) and deoxyuridine (dUrd).

The disease is characterized by progressive external ophthalmoplegia, gastrointestinal dysmotility, cachexia, peripheral neuropathy, leukoencephalopathy, and mitochondrial dysfunction with alterations in mitochondrial DNA (mtDNA) (2-4).

MNGIE syndrome is a rare disorder in childhood; however, marked delay in diagnosis is common. Here we report a patient who had been followed for iron and zinc deficiency

\*Correspondence: Dr. Serap Teber Aksaray Caddesi 10/11 Keçiören/ Ankara Turkey Ankara Üniversitesi Tıp Fakültesi Çocuk Sağlığı ve Hastalıkları ABD 06510 Cebeci/ Ankara Turkey Tel: +90 312 595 6340 Gsm: 0542 312 26 97 Fax: +90 312 319 14 40 Email: seraptteber@gmail.com anemia and who did not respond to several regimes of iron and zinc therapy. He had been investigated for many years and was diagnosed with MNGIE when he developed of thalmoplegia at 14 years of age. Another interesting point about this patient is that brain magnetic showed resonance imaging (MRI) leucoencephalopathy only at the frontal lobes at his first admission and that the leucoencephalopathy became more prevalent later on.

## 2. Case report

A 14 year old boy was admitted to our clinic with opthalmoplegia which occurred 1 year before admission. We have learned that he had been followed up for recurrent abdominal pain vomiting attacks the and in Pediatric Gastroenterology Department for 6 years without any clear etiology. Also he had been followed up in the Pediatric Hematology Department since 1 year old for iron and zinc deficiency which was refractory to therapy. Although he had taken several regimens of iron and zinc therapy he still has low amounts of iron and zinc. The etiology of the iron and zinc deficiency anemia was investigated; the dietary habbits were not considered to be the reason because he had enough food that was rich in iron and zinc. Fecal occult blood test and parasitologic stool analysis were negative. At the age of 8, he had recurrent abdominal pain and vomiting approximately twice a month, The abdominal ultrasonagraphy was normal, upper gastrointestinal endoscopy showed only mild antral gastritis and esophagitis. Although he was given omeprazole therapy for two months there was no difference of his abdominal symptoms. As he was unresponsive to the specific treatment with iron and zinc, he was investigated for Cheliac disease (CD). Measurement of antigliadin IgA and IgG and antiendomysial IgA were negative. The biopsy of small intestine was normal and Helicobacter pylori was not detected. At the age of 13 he developed opthalmoplegia, especially upward gaze palsy. He was admitted to our clinic at 14 years of age. He was cachectic, he had total ophtalmoplegia and pes cavus deformity with absent deep tendon reflexes and mild muscle atrophy especially in extremities. lower He was born to consanguineous parents (cousins). He has a healthy 18 years old brother. His mother had been followed for toxic hepatitis due to the use of analgesic medication and his father had chronic active hepatitis due to a hepatitis B infection.

Serum lactate and pyruvate levels were within normal limits. Electrophysiologic studies revealed axonal and demyelinating sensorimotor neuropathy. Brainstem auditory evoked response study was normal. The T2-weighted brain MRI showed leukoencephalopathy especially in frontal regions (Figure 1).

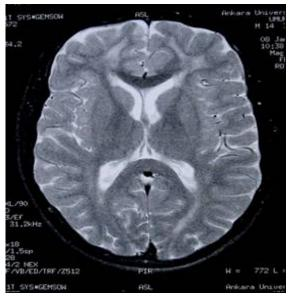

Fig. 1. T2-weighted brain MRI showing leukoencephalopathy especially in frontal regions.

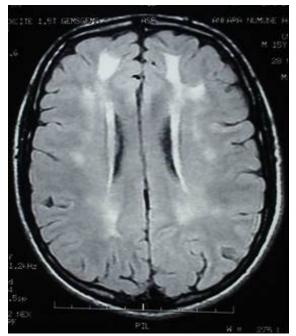

Fig. 2. T1- weighed brain MRI (one year after the first brain MRI) showing that leucoencephalopathy had spread to other periventricular areas other than frontal regions.

One year later the leucoencephalopathy had spread to other periventricular areas (Figure 2). Magnetic resonance spectroscopy (MRS) did not show any lactate-peak and NAA/cholin, cholin/creatinin ratios were within normal limits (Figure 3). TP activities, thymidine levels and molecular genetic studies were assessed according to established methods (5).

Thymidine phosphorylase: 26 nmol/h/mgprotein, (n:634 $\pm$ 212). Plasma thymidine: 6.8 micromol/L (n<0.05). Plasma deoxyuridine: 8 micromol/L (n<0.05).

He has a homozygote for mutation G to A at nucleotide 839 of the ECGF1 cDNA sequence, resulting in a leucine to proline substitution at amino acid 371 of protein. This mutation occurs frequently in the Turkish MNGIE patients.

#### 4. Discussion

The clinical presentation of MNGIE is somewhat varied. Between 45 and 67% of patients have a gastrointestinal complaint as their presenting symptom. These complaints typically include nausea, vomiting, abdominal pain, and/or diarrhea. Neurologic (including hearing loss, weakness, and peripheral neuropathy) or ocular symptoms are the initial manifestation in 42 to 49%. Thin body habitus is a universal finding with the average adult weight for men and women being 37.8 to 40.3 kg and 35.5 to37.5 kg, respectively.

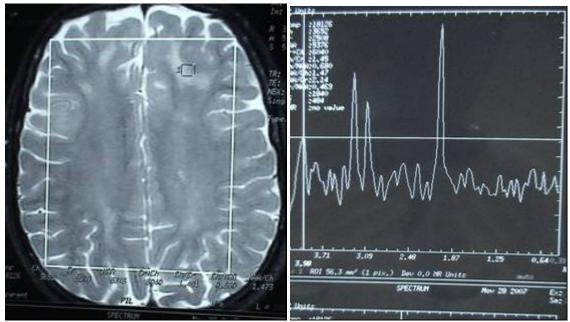

Fig. 3. MRS did not show any lactate-peak and NAA/ cholin, cholin/creatinin ratios were in normal limits.

The etiology of this is thought to be multifactorial including malnutrition from inadequate intake (due to nausea, emesis, and abdominal pain), malabsorption and increased metabolic demand secondary to inefficient production of ATP within the mitochondria. 30 to 67% of patients previously reported have small bowel diverticula, a finding that often heralds systemic pathology (6).

Although our patient had been followed with iron and zinc deficiency anemia since 1 year old and recurrent abdominal pain since 8 years old, he was able to be diagnosed with MNGIE when he had developed opthalmoplegia at 14 years of age. Other reasons for the anemia, like inadequate dietary intake of iron and zinc, parasitic infection of the GIS and occult blood loss from GIS, were excluded. Malabsorption related with CD and *Helicobacter pylori* infection were also excluded.

Gastrointestinal dysmotility is the most prominent and severe clinical feature in MNGIE. This is mainly characterized by dysphagia, borborygmi, gastroparesis, early satiety, abdominal cramps, nausea, vomiting, intestinal pseudo-obstruction, and diarrhea that lead to progressive weight loss and cachexia of the patient. Giordano et al. reported that the GI dysmotility in their patient with MNGIE is mainly caused by myopathy of the small intestine wall. This was limited to the external layer of muscularis propria where marked mitochondrial proliferation and profound mtDNA depletion were found. They also showed that in normal subjects, the small intestine has a constitutive lower amount of mtDNA copy number compared with the other segments of the GI tract. This may significantly predispose MNGIE patients to visceral myopathy and development of small intestine dysmotility (7).

Small intestinal hypomotility is an important cause of small intestinal bacterial overgrowth (8). Intestinal motility represents one of the major control systems of gut microflora, through the sweeping of excessive bacteria from the lumen (9). We think that the etiology of the anemia which is nonresponsive to the therapy is the result of malabsorption due to this bacterial overgrowth.

As seen in our patient the diagnosis of MNGIE is very difficult before the neurological system involvement, so it is very important to think MNGIE in the differential diagnosis of a patient with gastrointestinal symptoms and neurological symptoms like progressive external ophthalmoplegia and peripheral neuropathy because there is some potential new emerging therapies like allogeneic stem cell transplantation. Hirano et al. reported two patients whose biochemical abnormalities in the blood and some clinical symptoms were corrected with allogeneic stem cell transplantation (10). Early diagnosis will offer a better response to the therapy as the disease has a progressive course in following years.

Another interesting point about our patient is the cranial MRI findings as the leukoencephalopathy is localized mainly to the frontal lobes at his first admission (Figure 1). One year later the leucoencephalopathy had spread to other periventricular areas (Figure 2). In patients with MNGIE brain MRI usually shows diffuse leukoencephalopathy affecting predominantly the periventricular white matter of the cerebral hemispheres, corpus callosum, and brainstem (2,6,11,12). Gamez et al. reported a 29-year-old woman diagnosed with MNGIE, who presented with marked ophthalmoparesis and ptosis. Her T2-weighted brain MRI showed multiple small areas of increased signal affecting the periventricular white matter of the frontal lobes and corpus callosum (11). So it can be hypothesized that leucoencephalopathy may begin at the frontal lobes in MNGIE. As our patient's age is early teens we could be able to initial of see the phases the leukoencephalopathy. There are few neuroradiology studies about the MNGIE patients. Miller et al. showed that involvement of the corpus callosum as well as the capsular white matter, basal ganglia, thalami, midbrain, pons, and cerebellar white matter is not rare and does not preclude the diagnosis of mitochondrial neurogastrointestinal encephalomyopathy (13).

The presumed pathogenesis of white matter lesions in MNGIE can be related to the enzyme thymidine phosphorylase which is chemically and immunochemically identical to the "gliostatin". Gliostatin is a polypeptide which can evoke neuronal survival and neuritogenic actions on central neurons and plays an essential role in the neuron-glial interaction during development or regeneration of the central and peripheral nervous system both inhibiting glial growth and promoting endothelial cell proliferation (14). Although white matter changes are diffuse in MNGIE, interestingly, no one had any overt symptoms attributable to leukoencephalopathy, such as gross dementia or spasticity (15). Van Goethem et al. reported a family with features of MNGIE but no leukoencephalopathy in which two patients carry three missense mutations in POLG, of which two are novel mutations. The presence of pseudopatients typical without MNGIE leukoencephalopathy indicates that brain MRI is useful to confirm the diagnosis (16).

The brain MRS of our patient did not show any lactate-peak. Also NAA/cholin, cholin/creatinin ratios were within normal limits (Figure 3). This

situation may be related to the early stages of the disease in our patient. Schüpbach et al. reported that, MRS of patients with MNGIE revealed a reduction of NAA and choline in the severely affected areas. This might indicate loss of neurons, axons, as well as glial cells. The lack of a reduction in the less affected white matter indicates that MRS is not able to detect metabolite changes earlier than conventional MRI detects white matter abnormalities indicative of leukoencephalopathy (12).

As a result, a MNGIE patient can have an unexpected presentation related to GIS involvement like an iron and zinc deficiency anemia unresponsive to the therapy because of malnutrition. Brain MRI findings can change with time, therefore, these changes may be useful in follow up examinations.

#### Acknowledgement

We wish to thank Mr Hirano for his help about the biochemical and molecular genetic studies without any cost.

## References

- 1. Nishino I, Spinazzola A, Papadimitriou A, et al. Mitochondrial neurogastrointestinal encephalomyopathy: an autosomal recessive disorder due to thymidine phosphorylase mutations. Ann Neurol 2000; 47: 792-800.
- Hirano M, Silvestri G, Blake DM, et al. Mitochondrial neurogastrointestinal encephalomyopathy, (MNGIE): clinical, biochemical, and genetic features of an autosomal recessive mitochondrial disorder, Neurology 1994; 44: 721-727.
- 3. Labauge P, Durant R, Castelnovo G, Dubois A. MNGIE: diarrhea and leukoencephalopathy Neurology 2002; 58: 1862.
- Papadimitriou A, Comi GP, Hadjigeorgiou GM, et al. Partial depletion and multiple deletions of mtDNA in familial MNGIE syndrome. Neurology 1998; 51: 1086-1092.
- Nishino I, Spinazzola A, Hirano M. Thymidine phosphorylase gene mutation in MNGIE, a human mithochondrial disorder. Science 1999: 283; 689-692.
- Teitelbaum JM, Berde CB, Nurko S, Buonomo C, Perez-Atayde AR, Fox VL. Diagnosis and Management of MNGIE Syndrome in Children:Case Report and Review of the Literature. JPGN 2002; 35: 377-383.
- Giordano C, Sebastiani M, Plazzi G, et al. Mitochondrial neurogastrointestinal encephalomyopathy: evidence of mitochondrial DNA depletion in the small intestine. Gastroenterology 2006; 130: 893-901.
- Riordan SM, McIver CJ, Walker BM, et al. Bacteriological method for detecting small intestinal hypomotility. Am J Gastroenterol 1996; 91: 2399-2405.

- Barbara G, Stanghellini V, Brandi G, et al. Interactions between commensal bacteria and gut sensorimotor function in health and disease. Am J Gastroenterol 2005; 100: 2560-2568.
- Hirano M, Martí R, Casali C, et al. Allogeneic stem cell transplantation corrects biochemical derangements in MNGIE. Neurology 2006; 67:1458-1460.
- Gamez J, Ferreiro C, Accarino ML, et al. Phenotypic variability in a Spanish family with MNGIE. Neurology 2002; 59: 455-457.
- Schüpbach WM, Vadday KM, Schaller A, et al. Mitochondrial neurogastrointestinal encephalomyopathy in three siblings. Clinical, genetic and neuroradiological features. J Neurol 2007; 254: 146-153.
- 13. Millar WS, Lignelli A, Hirano M. MRI of five patients with mitochondrial neurogastrointestinal encephalomyopathy. Am J Roentgenol 2004; 182: 1537-1541.

- Asai K, Nakanishi K, Isobe I, et al. Neurotrophic action of gliostatin on cortical neurons. Identity of gliostatin and platelet-derived endothelial cell growth factor. J B iol Chem 1992; 267: 20311-20316.
- 15. Nishino I, Spinazzola A, Hirano M. MNGIE: from nuclear DNA to mitochondrial DNA. Neuromuscular Disorders 2001; 11: 7-10.
- Van Goethem G, Schwartz M, Löfgren A, Dermaut B, Van Broeckhoven C, Vissing J. Novel POLG mutations in progressive external ophthalmoplegia mimicking mitochondrial neurogastrointestinal encephalomyopathy. European Journal of Human Genetics 2003; 11: 547-549.