Unusual combination of coronary artery, bilateral common carotid artery and left common iliac artery aneurysms

Koroner arter, bilateral ana karotid arter ve sol ana iliyak arter anevrizmasının olağan dışı birlikteliği

Ercan Varol, Mehmet Özaydın*, Ahmet Altınbaş*, İlker Akkuş**
Department of Cardiology, Isparta State Hospital, Isparta
*Department of Cardiology, Medical School, Suleyman Demirel University, Isparta, Turkey
** Department of Cardiology, Arkansas Methodist Hospital, Arkansas, USA

A 74-year-old man with a history of high blood pressure, smoking, and cerebrovascular accident 6 months ago was admitted to our center for chest pain radiating to back. The blood pressure was 140/95 mmHg and pulse was 88/minute. Physical examination revealed an apical systolic murmur. Laboratory tests including evidence of Behcet disease, connective tissue disease, or autoimmune form of vasculitis were normal. Electrocardiography showed left ventricular hypertrophy findings. Chest X-ray revealed an increased cardiothoracic ratio with no pulmonary congestion. Echocardiography showed increased left ventricular diastolic and systolic dimensions (72mm/ 64mm) with low left ventricular ejection fraction (37%), increased septal and posterior wall thicknes-

ses (14mm/12mm), left atrial dimension (53 mm) and second degree mitral regurgitation. The patient underwent coronary angiography and bilateral carotid angiography due to history of cerebrovascular accident and aortography due to possibility of aortic dissection. The coronary angiography demonstrated multiple coronary aneurysms involving left main coronary, left anterior descending and left circumflex arteries, and occlusive disease of the both left and right coronary arteries (Fig. 1). Carotid angiography demonstrated the right common carotid artery aneurysm (Fig. 2) and left common carotid artery aneurysm (Fig. 3). Aortography demonstrated left common iliac artery aneurysm (Fig. 4). A successful percutaneous coronary intervention with coronary angi-

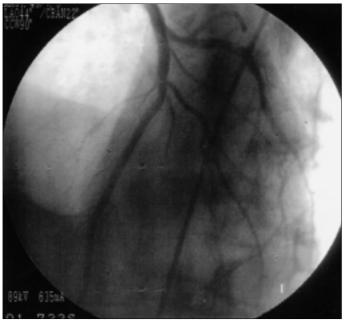

Figure 1. The left main coronary artery, left anterior descending artery and left circumflex artery aneurysm and occlusive disease of both the left and right coronary arteries

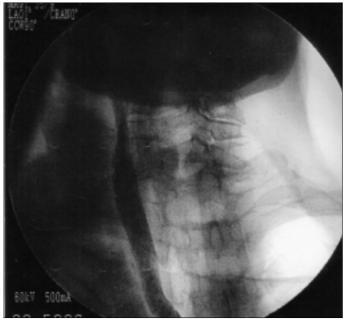

Figure 2. The right common carotid artery aneurysm

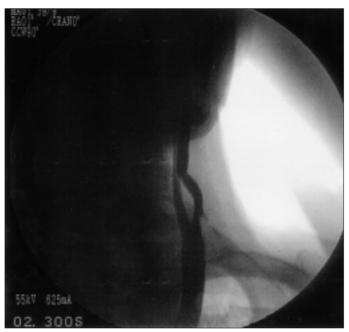

Figure 3. The left common carotid artery aneurysm

oplasty and stenting has been performed for 70% stenotic lesions of circumflex artery. Surgery was not considered for bilateral common carotid artery aneurysms and left common iliac artery aneurysm because patient did not accept surgical intervention and there was also a high surgical risk. The medical treatment has been applied for coronary and other peripheral aneurysmatic lesions.

Coronary aneurysms are uncommon and can exceptionally be associated with other aneurysmal localizations (1-5). Atherosclerosis is a predominant cause in the majority of patients as in our case.

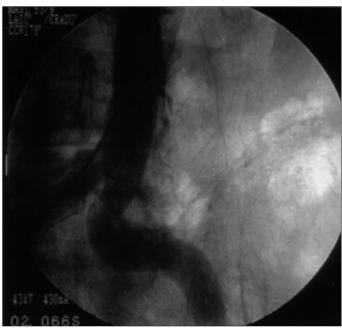

Figure 4. The left common iliac artery aneurysm

References

- LaMendola CL, Culliford AT, Harris LJ, Amendo MT. Multiple aneurysms of the coronary arteries in a patients with systemic aneurismal disease. Ann Thorac Surg 1990; 49: 1009-10.
- Davi R, Marches F, Boghesi MR, Romanelli R. Multiple coronary aneurysms of an atherosclerotic nature in a patient with an abdominal aortic aneurysm. Pathologica 1997; 89: 304-9.
- Peker O, Ozisik K, Islamoğlu F, Posacioglu H, Demircan M. Multiple coronary artery aneurysms combined with abdominal aortic aneurysm. Jpn Heart J 2001; 42: 135-41.
- Nákamizo R, Toda G, Koide Y, Kawahara F, Seto S, Yano K. An unusual case of bilateral coronary artery aneurysm and aortic aneurysm complicated by stenotic lesions. Jpn Heart J 2003; 44: 277-84.
- Rigatelli G, Gemelli M, Franco G, Menini A, Rigatelli G. Unusual combination of coronary artery, abdominal aortic and iliac artery inflammatory aneurysmal disease. Int J Cardiol 2004; 96: 105-7.