Discussion

Staphylococci and streptococci are the main pathogens and Gramnegative bacilli are rare to cause infective endocarditis (2, 3). *E. meningosepticum* is a nonfermenting, nonmotile, Gram-negative aerobic rod and is not considered part of the normal human flora. It is a well-known pathogen causing meningitis in premature and newborn infants. Strains of this bacterium have infrequently been reported to cause infection among adults. In adults it can cause endocarditis, pneumonia, bacteremia, and keratitis (1, 4, 5). In the hospital environment, they exist in water systems and wet surfaces and serve as potential reservoirs of infection. Saline, lipid, and chlorhexidine gluconate solutions as well as contaminated sinks have been implicated as sources of infection (6). Contaminated surgically implanted devices, such as intravascular catheters and prosthetic valves, have also been reported to carry the bacteria (7).

The organism has a peculiar antibiotic profile and is usually resistant to most antibiotics commonly prescribed to treat Gram-negative bacteria (Aminoglycosides, beta-lactam agents, chloramphenicol, and carbapenems) but susceptible to agents used to treat Gram-positive bacteria (rifampicin, ciprofloxacin, vancomycin, and trimethoprim-sulfamethoxazole). Hence, selecting the appropriate antibiotic for the treatment is difficult. Some fluoroquinolones have shown favorable results (1, 8). Rifampicin is usually active in vitro and has been used as a part of combination therapy to clear persistent infections. Although vancomycin was used earlier to treat the patients, there are reports showing that vancomycin would not be effective against this organism (9). Thus, there is no optimal regimen for the treatment of Elizabethkingia spp. infections. More studies are required for the evaluation of these drugs. The doctor treated the patient with vancomycin and the patient responded well to vancomycin. His temperature turned normal and blood culture became negative. However, he died of A. baumannii bacteremia; this can be the limitation of the study for strongly proving vancomycin as good alternative to treat E. meningosepticum endocarditis.

Conclusion

E. meningosepticum could be a rare pathogen in endocarditis patients. Selecting the appropriate antibiotic is crucial for its treatment and vancomycin may be a good choice.

References

- Boroda K, Li L. Elizabethkingia meningosepticum in a patient with six-year bilateral perma-catheters. Case Rep Infect Dis 2014; 2014: 985306.
- Bor DH, Woolhandler S, Nardin R, Brusch J, Himmelstein DU. Infective endocarditis in the U.S., 1998-2009: a nationwide study. PLoS One 2013; 8: e60033. [CrossRef]
- Mahmood S, Taylor KE, Overman TL, McCormick MI. Acute infective endocarditis caused by Delftia acidovorans, a rare pathogen complicating intravenous drug use. J Clin Microbiol 2012; 50: 3799-800. [CrossRef]
- Ghafur A, Vidyalakshmi PR, Priyadarshini K, Easow JM, Raj R, Raja T. Elizabethkingia meningoseptica bacteremia in immunocompromised hosts: The first case series from India. South Asian J Cancer 2013; 2: 211-5. [CrossRef]
- Erdem E, Abdurrahmanoğlu S, Kibar F, Yağmur M, Köksal F, Ersöz R. Posttraumatic keratitis caused by Elizabethkingia meningosepticum. Eye Contact Lens 2013; 39: 361-3. [CrossRef]
- Jean SS, Lee WS, Chen FL, Ou TY, Hsueh PR. Elizabethkingia meningoseptica: an important emerging pathogen causing healthcare-associated infections. J Hosp Infect 2014; 86: 244-9. [CrossRef]

- Nulens E, Bussels B, Bols A, Gordts B, van Landuyt HW. Recurrent bacteremia by Chryseobacterium indologenes in an oncology patient with a totally implanted intravascular device. Clin Microbiol Infect 2001; 7: 391-3. [CrossRef]
- Kirby JT, Sader HS, Walsh TR, Jones RN. Antimicrobial susceptibility and epidemiology of a worldwide collection of Chryseobacterium spp: report from the SENTRY Antimicrobial Surveillance Program (1997-2001). J Clin Microbiol 2004; 42: 445-8. [CrossRef]
- Chou DW, Wu SL, Lee CT, Tai FT, Yu WL. Clinical characteristics, antimicrobial susceptibilities, and outcomes of patients with Chryseobacterium indologenes bacteremia in an intensive care unit. Jpn J Infect Dis 2011; 64: 520-4.

Address for Correspondence: Xiaonan Yu,

Department of Transfusion, General Hospital of Shenyang Military Area Command, Shenyang 110840-*P.R. China* E-mail: 13309884078@189.cn



©Copyright 2015 by Turkish Society of Cardiology - Available online at www.anatoljcardiol.com D0I:10.5152/akd.2015.6014

New technique for challenging cases of percutaneous balloon mitral valvuloplasty: The venoarterial looping

İsmail Ateş, Şeref Ulucan¹, Zeynettin Kaya¹, Mehmet Doğru², Hüseyin Katlandur¹, Ahmet Keser¹ Clinic of Cardiology, Sema Hospital; Almaty-*Kazakhstan* ¹Department of Cardiology, Faculty of Medicine, Mevlana University; Konya-*Turkey*

²Clinic of Cardiology, Medline Hospital; Antalya-*Turkey*

Introduction

Mitral stenosis (MS) is generally the sequel of rheumatic carditis occurring in childhood (1). MS is particularly observed in developing countries (1, 2). Untreated patients can develop irreversible right ventricular failure (1, 2). Since its introduction by Inoue, percutaneous mitral balloon valvuloplasty (PMBV) is considered the leading and effective treatment option for symptomatic moderate to severe MS with favorable valve morphology (3, 4). PMBV provides immediate and sustained hemodynamic improvement, comparable with the results of surgery (3). However, there are challenges in some cases of PMBV, where surgery is also not feasible. Various techniques have been described for directing the mitral balloon catheter to left ventricle during PMBV (5-9). Here we aim to define a new technique for challenging cases of PMBV in patients with a large left atrium and a severe MS called the venoarterial looping.

Case Report

A 67-year-old man was transferred to an intensive care unit from emergency service after intubation due to acute respiratory failure. The patient showed significant rheumatic MS (mitral valve area 0.6 cm²) and systolic heart failure (the left ventricular ejection fraction was 30%) associated with wide QRS complex (left bundle branch block; QRS duration>150 ms), and atrial fibrillation with rapid ventricular response

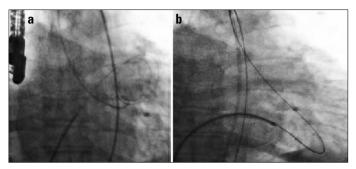

Figure 1. a, b. Fluoroscopic images demonstrating the challenging septostomy procedure (a) and venoarterial looping (b)

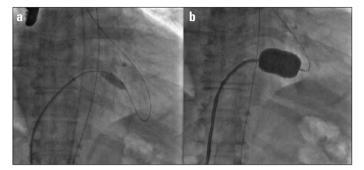

Figure 2. a, b. Fluoroscopic records show the predilatation of the mitral valve with a 10/40-mm peripheric balloon catheter (a) and final dilatation of the mitral valve with a Toray mitral balloon catheter (b)

on electrocardiography. After the recovery period, we decided to perform PMBV and cardiac resynchronization therapy-defibrillator (CRT-D) implantation combined with atrioventricular (AV) node ablation at the same session. Septostomy was performed despite the difficulties (e.g., shifting of interatrial septum) by assistance of transesophageal echocardiography (Fig. 1a). However, we could not direct the mitral balloon catheter to the mitral valve, even after attempting several maneuvers because of left atrium being very large and huge along with severe MS. We decided to attempt a new technique. A 0.35-in Terumo guidewire was directed to the aorta crossing mitral valve and left ventricle using a multipurpose catheter. Next, the guidewire was forwarded into the descendent aorta, snared in left common iliac artery, and pulled out from the sheath. The venoarterial loop was formed for good support (Fig. 1b). A peripheric balloon catheter was advanced via right femoral vein over the guidewire. Predilatation of the mitral valve was performed by 10/40- and 12/40-mm peripheric balloon catheters (Fig. 2a). Finally, the Toray mitral balloon was advanced over the guidewire. The mitral valve was passed very easily and a 28-mm Toray mitral balloon was inflated (Fig. 2b). The mitral valve area was estimated to be 2.2 cm² at the end of the procedure. Mitral gradient decreased from 16 mm Hg to 5.5 mm Hg. Mild mitral but acceptable regurgitation was observed. Finally, CRT-D was implanted and AV node ablation was performed. The patient was discharged without complications.

Discussion

PMBV is recommended as a first-line therapy with high success and low complication rate in clinical and anatomical appropriate cases (3).

Although PMBV previously preferred only in young patients with mild to moderate stenosis, recently, PMBV are widely performed in older patients with severe MS. Therefore, various difficulties have emerged during the procedure of PMBV. Various loop and over-the-wire techniques have been defined to overcome these challenges (5-9).

Here we introduce a new modified over-the-wire technique. Unlike the other methods, a complete venoarterial loop was formed to provide better support. Then, we used the peripheric balloon catheter for predilatation of the stenotic valve. Finally, the Toray mitral balloon was advanced over a 0.35-inch guidewire and mitral valve was passed very easily.

Conclusion

The venoarterial looping is a unique technique and it may be useful in difficult PMBV cases.

References

- 1. Iung B, Vahanian A. Epidemiology of acquired valvular heart disease. Can J Cardiol 2014; 30: 962-70. [CrossRef]
- 2. Kumar RK, Tandon R. Rheumatic fever & rheumatic heart disease: the last 50 years. Indian J Med Res 2013; 137: 643-58.
- Nishimura RA, Otto CM, Bonow RO, Carabello BA, Erwin JP 3rd, Guyton RA, et al. 2014 AHA/ACC guideline for the management of patients with valvular heart disease: a report of the American College of Cardiology/American Heart Association Task Force on Practice Guidelines. J Thorac Cardiovasc Surg 2014; 148: e1-132. [CrossRef]
- Kaya Z, Karapınar H, Kaya H, Batukan Esen O, Akçakoyun M, Acar G, et al. Evaluation of the long-term effect of percutaneous balloon valvuloplasty on right ventricular function using tissue Doppler imaging in patients with mitral stenosis. Türk Kardiyol Derneği Arş 2014; 42: 35-43. [CrossRef]
- Safi AM, Kwan T, Clark LT. Successful percutaneous balloon mitral valvuloplasty using left ventricular pressure as a guide to cross the mitral valve-A case report. Angiology 2000; 51: 83-6. [CrossRef]
- Ramamurthy S, Bahl VK, Manchanda SC. Successful Inoue balloon valvotomy in a difficult case of mitral stenosis using multiple modifications of technique: alternative method for loop formation of the Inoue balloon catheter. J Invasive Cardiol 2001; 13: 755-7.
- Deora S, Vyas C, Shah S. Percutaneous transvenous mitral commissurotomy: a modified over-the-wire technique for difficult left ventricle entry. J Invasive Cardiol 2013; 25: 471-3.
- Trehan V, Mehta V, Mukhopadhyay S, Yusuf J, Kaul UA. Difficult percutaneous transvenous mitral commissurotomy: a new technique for left atrium to left ventricular entry. Indian Heart J 2004; 56: 158-62.
- Mehan VK, Meier B. Impossibility to cross a stenotic mitral valve with the Inoue balloon: success with a modified technique. Indian Heart J 1994; 46: 51-2.

Address for Correspondence: Dr. Zeynettin Kaya,

Mevlana Üniversitesi Tıp Fakültesi, Kardiyoloji Anabilim Dalı, Yeni İstanbul Cad. No: 235 42003 Selçuklu/Konya-*Türkiye* Phone: +90 505 253 70 49



E-mail: zeynettinkaya@yahoo.com

©Copyright 2015 by Turkish Society of Cardiology - Available online at www.anatoljcardiol.com D0I:10.5152/akd.2015.6127