A cardiac cyst presented with subacute anterior myocardial infarction

Subakut anteriyor miyokart enfarktüsü ile gelen kardiyak kist

P. 820

Right Answer: 4. Hydatid cyst

Computed tomography showed an unilocular cyst (50x20 mm) in the left ventricle was located close to interventricular septum (Fig.3 A, B). Intramyocardial dissecting hematoma is a rare form of cadiac ruptur that can be seen after myocardial infarction (1,2). Rupture of intramyocardial vessels into the interstitial space, decreased tensile strength of the infarcted area and acute increase in coronary capillary perfusion pressure are the probable causes of this phenomenon (1). As it may result in rupture of ventricular free wall and interventricular septum, the lesion must be differentiated from other intracardiac masses. Intramvocardial dissecting hematoma can develop in left ventricular free wall, right ventricle and interventricular septum (2). This rare complication of myocardial infarction must be differentiated from other intracardiac mass such as pseudoaneurysm, intracavitary thrombosis, prominent ventricular trabeculations and hydatid cyst. It can be seen as an echodense in acute bleed or cystic like; an echo-lucent cavity adjacent to severely hypokinetic or dyskinetic infarct- related segments (2).

In our case we diagnosed hydatid cyst because of patient history with a calcified, double layered imaging on transthoracic echocardiography (3). Serologic analysis confirmed the diagnosis of E. granulosis. Ig G was positive 1/880 in the IFA test. Coronary artery

bypass surgery and surgical resection of hydatid cyst was planned. The patient received oral albendazole (400 mg) twice daily continuously from two weeks prior to the operation. At operation a median sternotomy was carried out and the cyst was approached through a left ventriculostomy with echocardiographic guidance and injected with hypertonic saline solution. The cysts were than aspirated and removed on beating heart. And than on pumping left internal mammarian artery-LAD, saphen vein-RCA anastomoses were performed. There were no postoperative events. Intraoperative control echocardiography showed no cystic imaging in the left ventricular cavity. The patient was discharged on seventh day from the hospital with albendazole therapy. Echocardiographic examination was made which confirmed preserved function of mitral valve apparatus with only mild mitral regurgitation and patient's control examination was scheduled at 1 month.

Yavuzer Koza, Omaç Tüfekçioğlu, Levent Birincioğlu*, Sarper Ökten**, Veysel Başar* Clinics of Cardiology,*Cardiovascular Surgery, **Radiology, Türkiye Yüksek İhtisas Education and Research Hospital, Ankara-*Turkey*

References

- Mohan JC, Agarwala R, Khanna SK. Dissecting intramyocardial hematoma presenting as a massive pseudotumor of the right ventricle. Am Heart J 1992; 124: 1641-2. [CrossRef]
- Maselli D, Micalizzi E, Pizio R, Audo A, De Gasperis C. Posttraumatic left ventricular pseudoaneurysm due to intramyocardial dissecting hematoma. Ann Thorac Surg 1997; 64: 830-1. [CrossRef]
- Tüfekcioğlu O, Birincioğlu CL, Arda K, Fansa I, Sarıtaş A, Karahan M. Echocardiography findings in 16 cases of cardiac echinococcosis: proposal for a new classification system. J Am Soc Echocardiogr 2007; 20: 895-904. [CrossRef]

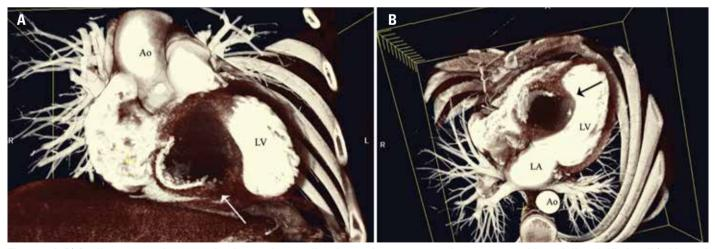

Figure 3. A, B) Cardiac computed tomography shows a large unilocular cystic mass; measuring 50x20 mm with partially calcified wall (white and black arrows), in the diaphragmatic surface (inferior aspect) of the heart

Ao - aorta, LV - left ventricle, LA - left atrium