Anadolu Kardiyol Derg E-sayfa Özgün Görüntüler E-jage Original Images E-j

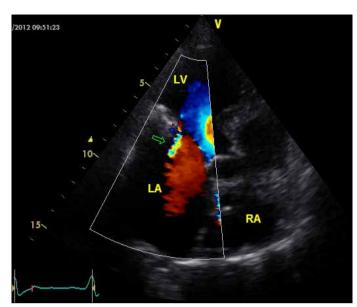

Figure 3. View of mild mitral regurgitation after a dual-chamber pacemaker placement (arrow)

severe mitral regurgitation and a suspicion of cardiac mass, transesophageal echocardiography (TEE) was performed. TEE demonstrated severe mitral regurgitation and a huge caseous calcification of the mitral annulus mimicking a mass in the posterior mitral annulus (Fig. 2, Video 3. See corresponding video/movie images at www.anakarder.com). We decided to place a dual-chamber pacemaker due to atrioventricular block. After dual-chamber pacemaker implantation mitral regurgitation decreased and on transthoracic echocardiographic examination mild mitral regurgitation was seen (Fig. 3, Video 4. See corresponding video/movie images at www.anakarder.com). The symptoms resolved and the patient was discharged. We conclude that caseous calcification of the mitral annulus should be considered a cause not only in the background MR but also in the differential diagnosis of cardiac masses and conduction system disease.

Video 1, 2. Apical four -and five- chamber TTE shows huge calcific mass in the mitral valve

TTE - transthoracic echocardiography

Video 3. TEE demonstrates caseous calcification of the mitral annulus mimicking mass and severe mitral regurgitation

TTE - transthoracic echocardiography

Video 4. View of mild mitral regurgitation after a dual-chamber pacemaker placement

Isa Öner Yüksel, Şakir Arslan, Göksel Çağırcı, Erkan Köklü Clinic of Cardiology, Antalya Education and Research Hospital, Antalya-*Turkey*

Address for Correspondence/Yazışma Adresi: Dr. İsa Öner Yüksel

Antalya Eğitim ve Araştırma Hastanesi, Kardiyoloji Kliniği,

07090 Kepez, Antalya-Türkiye

Phone: +90 242 249 44 00/2000 Fax: +90 242 249 44 62

E-mail: drisayuksel2@hotmail.com

Available Online Date/Çevrimiçi Yayın Tarihi: 05.11.2012

© Telif Hakkı 2013 AVES Yayıncılık Ltd. Şti. - Makale metnine www.anakarder.com web sayfasından ulaşılabilir.

© Copyright 2013 by AVES Yayıncılık Ltd. - Available on-line at www.anakarder.com doi:10.5152/akd.2013.019 Three-dimensional echocardiographic evaluation of an anterior mitral leaflet perforation and aortic vegetation due to infective endocarditis

Enfektif endokardite bağlı gelişen aort kapak vejetasyonunun ve anteriyor mitral kapak perforasyonunun üç boyutlu transözefajiyal ekokardiyografi ile değerlendirilmesi

Complicated left-sided native valve infective endocarditis remains a serious disease with significant morbidity and mortality. Mitral perforations are rare complications of destructive endocarditis. A 50-yearold woman has applied for fever and shortness of breath for 3 months. Electrocardiography showed a sinus tachycardia. Two-dimensional transthoracic echocardiography demonstrated severe mitral and aortic requrgitation. Two-dimensional transesophageal echocardiography (2D-TEE) revealed mitral valve perforation and aortic valve vegetation (Fig.1A and Video 1A. See corresponding video/movie images at www. anakarder.com), also severe aortic and mitral regurgitation because of destructive endocarditis (Fig. 1B and Video 1B. See corresponding video/movie images at www.anakarder.com). To better define this pathology, we performed three dimensional transesophageal echocardiography (3D-TEE). 3D zoom modality TEE displayed mitral valve perforation at A2 scallop (Fig.1C and Video 1C. See corresponding video/ movie images at www.anakarder.com) and vegetation at the aortic valve (Fig. 1D). Infective endocarditis is a life-threatening disease still associated with a high mortality rate despite recent advances in diagnostic imaging, antimicrobial, and surgical therapies. Aortic valve is primarily affected in the left-sided endocarditis, and then mitral anterior

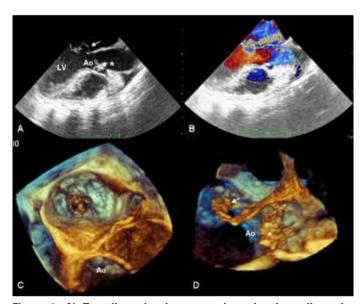

Figure 1. A) Two-dimensional transesophageal echocardiography showing mitral valve perforation and aortic valve vegetation, B) Two-dimensional transesophageal echocardiography displaying severe aortic and mitral regurgitation because of destructive endocarditis, C) 3D zoom modality TEE displaying mitral valve perforation at A2 scallop, D) 3D zoom modality TEE showing vegetation at the aortic valve

Ao - aorta, arrow-perforation of anterior mitral valve, asterisk-aortic vegetation, LV - left ventricle, TEE - transesophageal echocardiography

leaflet is involved due to aortic regurgitation. Mitral anterior leaflet endocarditis may cause aneurysmal formation and then it can lead to mitral perforation. The sensitivity of TTE ranges from 40 to 63% while that of TEE ranges from 90 to 100% for endocarditis. Furthermore, newer imaging modalities such as 3D TEE can provide a more detailed evaluation especially for complications of destructive endocarditis.

Video 1. A) Two-dimensional transesophageal echocardiography showing mitral valve perforation and aortic valve vegetation, B) Twodimensional transesophageal echocardiography displaying severe aortic and mitral regurgitation because of destructive endocarditis, C) 3D zoom modality TEE displaying mitral valve perforation at A2 scallop

Ao - aorta, arrow-perforation of anterior mitral valve, asterisk-aortic vegetation, LV left ventricle, TEE - transesophageal echocardiography

Sait Demirkol, Murat Ünlü¹, Sevket Balta, Uygar Çağdaş Yüksel Department of Cardiology, Faculty of Medicine, GATA, Ankara-Turkey

¹Department of Cardiology, Beytepe Military Hospital, Ankara-*Turkev*

Address for Correspondence/Yazışma Adresi: Dr. Sait Demirkol GATA, Kardiyoloji Bölümü, Tevfik Sağlam Cad. 06018 Etlik, Ankara-Türkiye Phone: +90 312 304 42 81 Fax: +90 312 304 42 50

E-mail: saitdemirkol@yahoo.com

Available Online Date/Çevrimiçi Yayın Tarihi: 05.11.2012

© Telif Hakkı 2013 AVES Yayıncılık Ltd. Sti. - Makale metnine www.anakarder.com web savfasından ulasılabilir.

© Copyright 2013 by AVES Yayıncılık Ltd. - Available on-line at www.anakarder.com doi:10.5152/akd.2013.020

Prosthetic mitral valve obstruction: diagnosis with real-time threedimensional transesophageal echocardiography

Mitral protez kapak disfonksiyonu: Gerçek zamanlı 3 boyutlu transözefageal ekokardiyografik görüntüleme

Prosthetic valve obstruction is a fatal complication of mechanical valve replacement surgery which develops due to thrombosis or pannus formation. A 62-year-old-man who underwent prosthetic mitral valve (PMV) replacement four months ago, was admitted to our hospital with acute heart failure. The INR was 10 on presentation. However, two months before his admission, the INR value was 1.5. On transthoracic echocardiography (TTE) mean diastolic transmitral gradient was 13 mmHg and effective regurgitant orifice area 1 cm². Based on TTE image, we suspected restricted motion of the posterior leaflet of prosthetic mitral valve (Fig. 1). Two-dimensional (2-D) transesophageal echocar-

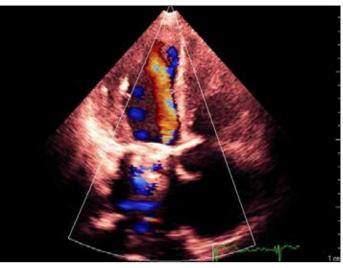

Figure 1. Transthoracic echocardiographic image of the stuck prosthetic mitral valve

diography (TEE) revealed dysfunction of posterior leaflet (Video 1, See corresponding video/movie images at www.anakarder.com). Cine fluoroscopy confirmed malfunction of the mitral posterior leaflet (Video 2. See corresponding video/movie images at www.anakarder.com). Real time three dimensional (3D) TEE (iE 33 ultrasound, Philips Medical Sytems) demonstrated restricted motion of posterior leaflet (Video 3. See corresponding video/movie images at www.anakarder.com). There was no evidence of thrombus on the PMV, in 3D TEE examination. 3D images demonstrated a pannus like mass extending to both the atrial and ventricular sides of the prosthetic valve. Because of his critical condition, urgent operation was offered, however immediately after TEE examination his clinical status deteriorated and he died. In this case, real time 3-D TEE has been presented as a sufficient approach, providing accurate assessment of early prosthetic valve dysfunction.

Video 1. Transesophageal echocardiographic image of prosthetic mitral valve

Video 2. Cine fluoroscopy showing dysfunction of the posterior leaflet

Video 3. Real-time 3D transesophageal echocardiographic demonstration of stuck posterior leaflet

Saide Aytekin, Selen Yurdakul, Yelda Tayyareci Clinic of Cardiology, Florence Nightingale Hospital, İstanbul-*Turkey*

Address for Correspondence/Yazışma Adresi: Dr. Saide Aytekin Florence Nightingale Hastanesi, Kardiyoloji Kliniği, İstanbul-Türkiye Phone: +90 212 224 49 50 Fax: +90 212 224 49 82 E-mail: saideavtekin@gmail.com

Available Online Date/Çevrimiçi Yayın Tarihi: 05.11.2012

© Telif Hakkı 2013 AVES Yayıncılık Ltd. Şti. - Makale metnine www.anakarder.com web sayfasından ulaşılabilir.

© Copyright 2013 by AVES Yayıncılık Ltd. - Available on-line at www.anakarder.com doi:10.5152/akd.2013.021