## A rare case: blood cyst of the mitral valve

Nadir bir vaka: Mitral kapakta kan kisti

Nuri Kurtoğlu , Tekin Yıldırım \*, Bülent Uzunlar, Cihan Çevik, Olcayto İncedere, İsmet Dindar Clinics of Cardiology and \*Cardiovascular Surgery, Göztepe Şafak Hospital, İstanbul, Turkey

A 35 year-old male patient who was asymptomatic before, has been admitted to our clinic with palpitations. His physical examination was normal except the mild systolic murmur (1-2/6) in apical area. Transthoracic echocardiography demonstrated a 1.5 X 2.1 cm in size, non-echogenic, rounded, thin-walled cystic mass - blood cyst – on the ventricular aspect of the anterior mitral leaflet through the subvalvular tissue (Fig. 1a and 1b). Antiplatelet therapy was started and the patient refused from further transesophageal echocardiographic assessment and operation.

Blood cysts; firstly defined by Elaser in 1844- are usually seen on atrioventricular heart valves in infancy during first 6 months, however they are rarely detected in adults (1). Blood cysts are benign cardiovascular tumor mass lesions and there are 35 cases reported in the literature. They are usually detected on pulmonary, tricuspid and mitral valves and rarely in right ventricle, left ventricle and right atrium. There are 3 hypothesis for its etiology; 1) Blood infiltration to the scratches over the surface of mitral valve and closing of the orifices of these scratches enveloping the blood inside, 2) Heteroplastic changes of the tissue coming primitive pericardial mesothelial (attaches to the fibrous skeleton of the heart during embryological period), 3) Hypoxia, inflammation, and presence of bleeding diathesis. Differential diagnosis should be done with myxoma, other cardiac malignancies, vegetation, hydatic cyst and thrombus. There are controversies regarding its therapy since long-term follow-up results are lacking. Operation is the therapy of choice for blood cysts, potential source of embolism and left ventricular outflow tract obstruction, even in asymptomatic patients to discriminate from cardiac malignancies (2,3).

## References

- 1. Tanaka H, Ebato M, Narisawa T et al. Atrial blood cyst with ischemic heart disease. Circ J 2003; 67: 91-2.
- 2. Minneci C, Casolo G, Popoff G, et al. A rare case of left ventricular outflow obstruction. Eur J Echocardiogr 2004; 5: 72-5.
- Pasaoglu I, Dogan R, Oram A, Ozyilmaz F, Bozer AY. Giant blood cyst of the left ventricle. Jpn Heart J 1991; 32: 147-51.

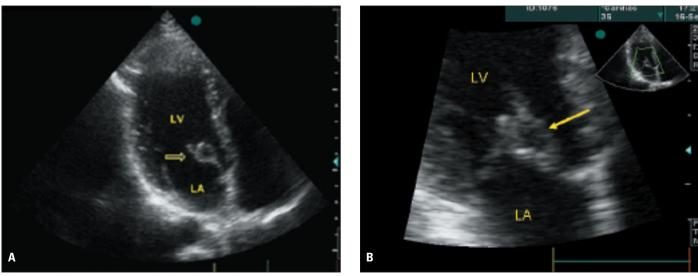

Figure 1.a) Blood cyst on the anterior leaflet of mitral valve b) Magnified view of a blood cyst.

Address for Correspondence: Doç.Dr. Nuri Kurtoğlu, Göztepe Şafak Hastanesi, Kardiyoloji Kliniği, Fahrettin Kerim Gökay Cad. No:192, Çemenzar, 34730, Göztepe/-İstanbul, Türkiye Phone: 00 90 0 216 565 44 44 / 11 59, Fax: 00 90 0 216 565 85 85, GSM: 0 532 265 63 15, E-Mail: drnuri@ttnet.net.tr