Quantitative assessment of the left atrial myocardial deformation in patients with chronic mitral regurgitation by strain and strain rate imaging: an observational study

Kronik mitral yetersizlikli hastalarda sol atriyal miyokardiyal deformasyonun gerilim (strain) ve gerilim hızı (strain rate) görüntüleme ile kantitatif olarak değerlendirilmesi: Gözlemsel bir çalışma

> Enbiya Aksakal, Ziya Şimşek, Serdar Sevimli, Şule Karakelleoğlu, Mustafa Kemal Erol, İbrahim Halil Tanboğa¹, Mustafa Kurt¹

> > Department of Cardiology, Faculty of Medicine, Atatürk University, Erzurum-*Turkey* ¹Clinic of Cardiology, Erzurum Education and Research Hospital, Erzurum-*Turkey*

Abstract

Objective: We evaluated regional left atrial (LA) myocardial deformations by strain (S) and strain rate (SR) imaging during LA pump, reservoir, and conduit phases in patients with chronic rheumatic mitral regurgitation (MR).

Methods: This cross-sectional observational study included 42 patients with moderate-to-severe MR who had normal left ventricular (LV) function, and 36 healthy control subjects. Conventional echocardiographic data were used to calculate LV and LA dimensions, volumes and functional indices (LA ejection fraction, LA active and passive emptying fraction). Longitudinal S/SR indices of the mid and superior segments of LA walls were measured during the three LA phases. Student t-test, Mann-Whitney U test, Chi-square test and Bland-Altman analysis were used for statistical analysis.

Results: LV systolic functions were similar in the patient and control groups. LV diameters, LA diameters and LA volumes were greater in the patient group compared with the control group (p<0.05, p<0.001, and p<0.001). LA ejection fraction and LA active emptying fraction values were lower in the patient group than in the control group (56 ± 7 vs. $63\pm5\%$, 33 ± 9 vs. $40\pm4\%$, p<0.05 for both). During the three LA phases, longitudinal S/SR values were significantly lower in all the segments in the patient group compared with the control group (p<0.001 for S, p<0.001 and p<0.05 for SR).

Conclusion: Regional LA longitudinal myocardial deformations are observed to be impaired during all the mechanical phases in patients with moderate-to-severe MR. Volume overload, remodeling and rheumatic effects may be responsible for the LA myocardial dysfunction in these patients. (*Anadolu Kardiyol Derg 2012; 12: 377-83*)

Key words: Deformation, strain, strain rate, mitral regurgitation, left atrium

ÖZET

Amaç: Bu çalışmada romatizmal kronik mitral yetersizlikli (MY) hastalarda bölgesel sol atriyum (SA) miyokart deformasyonu gerilim (strain-S) ve gerilim hızı (strain rate-SR) görüntüleme ile SA'un pompa, depo ve kanal dönemlerinde değerlendirildi.

Yöntemler: Kesitsel ve gözlemsel bu çalışmaya orta-şiddetli MY olan normal sol ventrikül (SV) sistolik fonksiyonlarına sahip 42 hasta ve 36 sağlıklı kontrol birey alındı. Konvansiyonel ekokardiyografi ile SV ve SA boyutları, hacimleri ve fonksiyon belirteçleri (SA ejeksiyon fraksiyonu, SA aktif ve pasif boşalma fraksiyonu) ölçüldü. SA duvarlarının orta ve üst segmentlerinden longitüdinal S/SR değerleri, her üç mekanik dönemde ölçüldü. İstatistiksel değerlendirme için Student t-testi, Mann-Whitney U testi, Ki-kare testi ve Bland-Altman analizi kullanıldı.

Bulgular: Sol ventrikül sistolik fonksiyonları hasta ve kontrol grubunda benzer bulundu. Hasta grubunda SV çapları ile SA çapları ve hacimleri kontrol grubundan anlamlı derecede yüksek bulundu (p<0.05, p<0.001 and p<0.001). Hasta grubunda SA ejeksiyon fraksiyonu ve SA aktif boşalma fraksiyonu değerleri kontrol grubundan anlamlı derecede düşük bulundu (%56±7 ve 63±5, %33±9 ve 40±4; p<0.05 her ikisi için). Her üç SA mekanik dönemi için tüm segmentlerde hasta grubunda S/SR değerleri kontrol grubundan anlamlı derecede düşük bulundu (%50±7).

Address for Correspondence/Yazışma Adresi: Dr. Enbiya Aksakal, Atatürk Üniversitesi Tıp Fakültesi, Kardiyoloji Anabilim Dalı, Erzurum-*Türkiye* Phone: +90 442 316 63 33 Fax: +90 442 316 63 40 E-mail: drenbiya@yahoo.com

The summary of this study was presented at the "6th Congress of Update in Cardiology and Cardiovascular Surgery" in conjunction with "59th International Congress of European Society for Cardiovascular Surgery (ESCVS)" in April 15-18, 2010, İzmir-Turkey

Accepted Date/Kabul Tarihi: 11.01.2012 Available Online Date/Çevrimiçi Yayın Tarihi: 07.05.2012

© Telif Hakkı 2012 AVES Yayıncılık Ltd. Şti. - Makale metnine www.anakarder.com web sayfasından ulaşılabilir. © Copyright 2012 by AVES Yayıncılık Ltd. - Available on-line at www.anakarder.com doi:10.5152/akd.2012.120 **Sonuç**: Orta-şiddetli MY'li hastalarda bölgesel SA longitüdinal miyokart deformasyonu her üç mekanik dönemde de bozulmuştur. Bu hastalarda SA miyokart fonksiyon bozukluğundan hacim yüklenmesi, yeniden şekillenme ve romatizmal etkiler sorumlu olabilir.

(Anadolu Kardiyol Derg 2012; 12: 377-83)

Anahtar kelimeler: Deformasyon, gerilim, gerilim hızı, mitral yetersizlik, sol atriyum

Introduction

Chronic mitral regurgitation (MR) causes increased left ventricular (LV) and left atrial (LA) preload. Due to preservation of LV ejection fraction (EF), most of the patients remain asymptomatic for many years. Compensation of regurgitant volume by LA enlargement plays an important role in the generation of MR symptoms. However, this vicious cycle leads to LV volume overload which eventually results in LV and LA dysfunction (1, 2). LA remodeling caused by MR is target organ damage (3). LA remodeling causes chronic inflammatory changes, myocyte hypertrophy, interstitial fibrosis, impaired elastic properties with elevated pressure, and dimensional enlargements (4, 5). LA enlargement is an important risk factor for atrial fibrillation, undesired cardiovascular events, stroke, and sudden cardiac death (1, 2, 6, 7).

Unlike LV, the atrial walls have a unique contraction/relaxation cycle due to having longitudinal and circumferential muscle bundles arranged in a complex manner (8). Atrial mechanical cycle is consisted of three phases: reservoir phase (RP) during LV systole, conduit phase (CP) during early and mid-period of the ventricular diastole, and pump phase (PP) which enhance LV filling during late diastole (9-11). Although LA volumes assessed by conventional echocardiography provide information about the global function, it remains inadequate for the quantitative assessment of myocardial function separately during each of these phases. LA dysfunction in patients with atrial fibrillation and myocardial infarction has been shown with tissue Doppler imaging (TDI) (12, 13). However, angle dependence and loading conditions limit the use of TDI in MR. Strain (S) and strain rate (SR) imaging modalities, derived from color TDI, are less affected from loading conditions, adjacent segments and translational heart motion. S/SR imaging methods have been used in the assessment of LV function in many cardiovascular diseases (14-17). S/SR imaging derived from TDI has been validated by quantitative assessment of regional LA deformation in healthy subjects (10, 14). In a few studies, LA deformation has been shown to be affected in various etiologies. While Moustafa et al. (18) showed decreased LA global S/SR measurements in primary chronic MR patients, Borg et al. (19) reported increases in LA deformation indices in patients with degenerative MR.

However, LA deformation indices in rheumatic MR have not been evaluated according to LA three mechanical phases.

Therefore, in this study, we aimed to evaluate LA deformation by S/SR imaging during each of the three LA phases (pump, reservoir and conduit phases) in patients with chronic rheumatic MR.

Methods

Study design

This study was designed as a cross-sectional observational study.

Study population

The study population consisted of 42 rheumatic moderateto-severe MR patients (26 women and 16 men; mean age, 43±6.2 years) with normal LV systolic function (EF > 50%), and age- and gender-matched 36 normal subjects (22 women and 14 men; mean age, 41±7.3 years), who were admitted to cardiology outpatient clinic in Atatürk University Faculty of Medicine between September 2009 and December 2009. The candidates had normal echocardiographic evaluation. Patients with hypertension, diabetes mellitus, atrial fibrillation, atrioventricular conduction anomalies, valvular heart disease other than MR, history of ischemic heart disease or revascularization, history of valvular surgery, acute coronary syndromes, LV systolic dysfunction, segmental wall motion abnormalities, pericardial disease, other causes of MR (ischemic, degenerative or myxomatous), as well as patients whose LA had an inadequate imaging guality, were excluded from the study.

Written informed consent was obtained from each of the patients and the study was approved by the institutional review board.

Two-dimensional and Doppler echocardiography

All patients underwent an echocardiographic examination in left lateral position by a GE Vivid 7 system (GE Vingmed Ultrasound AS, Horten, Norway) device using a 3.5 MHz transducer. End-expiratory echocardiographic records were obtained from standard apical 4-chamber, 2- chamber, apical long -axis, and parasternal long -axis views during three cardiac cycles. The entire data were transferred to a workstation for further offline analysis (EchoPAC PC; GE Vingmed Ultrasound AS, Horten, Norway). Echocardiographic assessment and measurements were performed according to the recommendations of the American Society of Echocardiography (20). LV end-diastolic and end-systolic diameters, LA diameters and volumes were calculated from two-dimensional echocardiographic views. LVEF was also calculated by averaging the Simpson and Teicholz methods (10, 20). Transmitral flow velocity during early filling (E) velocity was obtained by pulsed wave Doppler in the apical 4-chamber view. TDI was used to measure mitral annular velocities. The early diastolic velocity (E') was obtained in both the mitral septal and lateral annulus. The mean of the lateral and

septal E' was used for average E'. The ratio of E/E' was calculated by using average E'. LA antero-posterior diameter was measured based on the parasternal long-axis, whereas superior-inferior and septo-lateral diameters were measured from apical 4-chamber views. All of the LA volumes were calculated using the biplane area length (apical 4- and 2- chamber) method and they were indexed to body surface area (20). The following volume indices were also calculated: maximal (LAVmax), minimal (LAVmin), and pre-atrial contraction (LAVpre) volumes. Based on these volumes, the following LA function markers were measured: LA expansion index (LAEI) by (LAVmax- LAVmin) / LAVmin x100 formula, LA active emptying fraction (LAAEF) by (LAVpre - LAVmin) / LAVpre ×100 formula, LA passive emptying fraction (LAPEF) by (LAVmax - LAVpre) / LAVmax ×100 formula, LA stroke volume (LASV) by LAVmax- LAVmin formula, and LA ejection fraction (LAEF) by (LASV / LAVmax) × 100 formula (10, 20-22).

Assessment of mitral regurgitation

Patients with moderate (mitral regurgitant fraction 30-49%) and severe MR (mitral regurgitant fraction \geq 50%), consistent with the recommendations of American Society of Echocardiography, were included in the study (23). The mitral regurgitant fraction was calculated from mitral annulus and LV outflow tract by pulsed-wave Doppler.

Strain and strain rate imaging

Evaluation of LA deformation parameters (S and SR) were carried out by tissue velocity imaging using a frame rate of 160-200 s⁻¹ and three consecutive beats were recorded from apical 4- and 2- chamber views (24). During this process, frame rate was increased by narrowing the sector angle to 15-30° and the wall to be recorded was positioned in the center of the sector to minimize the artifacts and then it was re-aligned so as to achieve a parallel direction of the evaluated motion as near to the direction of the insonating beam as possible (25). From these records, by using Echopac PC software program, S and SR parameters were calculated from LA mid and superior segments of lateral wall, interatrial septum, anterior and lateral walls during each mechanical period (10, 26, 27) (Fig. 1 and 2). Because of the thin atrial wall, a narrow sample volume (2×6 mm) was selected (27).

Ten data sets were randomly selected and analyzed. For the assessment of intra-observer variability, the analyses were repeated twice by the same observer within one week. For the inter-observer variability assessment, a second independent observer repeated the analyses.

Statistical analysis

Statistical analyses were performed by SPSS, version 12.0 for Windows (SPSS Inc., Chicago, IL, USA). Continuous variables are expressed as mean±standard deviation or median (interquartile range) values. p<0.05 was recognized as statistically significant. Independent Student t-test or Mann-Whitney U test were used to compare the continuous variables. Categorical variables were evaluated by the Chi-square test. Interobserver and intraobserver agreements were assessed by Bland-Altman analysis and intraclass correlation coefficient (ICC).

Results

Baseline measurements

The baseline characteristics of the study population are summarized in Table 1. There was no significant difference between the groups with regard to age, sex, body mass index, blood pressure and heart rate. Patient group had significantly increased LV end-

 Table 1. Clinical and conventional echocardiographic parameters of the study population

Variables	Controls (n=36)	Patients (n=42)	*р	
Age, years	41.0±7.3	43.0±6.2	0.8	
Gender, M/F	14/22	16/26	0.77	
Body mass index, kg/m ²	27.4±3.7	28.2±4.3	0.72	
Systolic blood pressure, mmHg	118±10	120±12	0.82	
Diastolic blood pressure, mmHg	76±6	74±7	0.53	
Heart rate, beat/min	78±11	81±13	0.52	
NYHA class (1/2/3/4)	34/2/0/0	35/5/2/0	>0.05	
Left ventricle				
End-diastolic diameter, mm	46 (41-51)	52 (45-60)	0.01	
End-systolic diameter, mm	27±3	33±5	0.001	
Ejection fraction, %	62±5	60±4	0.67	
Mitral E/E' ratio	7.8±2.9	10.7 ±3.5	0.001	
Left atrium				
Septal- lateral diameter, mm	35±3	50±8	<0.001	
Superior- inferior diameter, mm	39±4	58±12	<0.001	
Anterior-posterior diameter, mm	33±3	48±9	<0.001	
Minimal volume, mL	20 (13-26)	46 (26-65)	<0.001	
Maximal volume, mL	52 (41-62)	101 (44-142)	<0.001	
Pre-atrial contraction volume, mL	33±4	69±34	<0.001	
Stroke volume, mL	36±3	72±26	<0.001	
Minimal volume index, mL/m ²	12.3±2.3	29.8±13.2	<0.001	
Maximal volume index, mL/m ²	31.4±4.4	63.2±24.7	<0.001	
Pre-atrial contraction volume index, mL/m ²	21.1±2.9	45.4±22.3	<0.001	
Active emptying fraction, %	40±4	33±9	0.01	
Passive emptying fraction, %	34±6	36±10	0.34	
Expansion index, %	163±12	114±27	<0.001	
Ejection fraction, %	63±5	56±7	0.01	

Results are shown as mean \pm standard deviation, median (minimum-maximum values) and numbers/percentages

*Student t-test, Mann-Whitney U test and Chi-square test

 ${\sf E}$ - peak transmitral flow velocity during early filling, ${\sf E}^{`}$ - mitral annular flow velocity during early filling, ${\sf F}$ - female, ${\sf M}$ - male, NYHA - New York Heart Association

diastolic and end-systolic diameters (for both p<0.05, respectively), whereas LVEF was comparable between the groups (p>0.05). Patient group had significantly increased LA diameters and volumes (p<0.001). While the conventional LA function parameters, namely LAAEF, LAEI and LAEF, were significantly lower in the patient group (p<0.05, p<0.001, and p<0.05, respectively), there was no significant difference between the two groups in terms of LAPEF (p>0.05). There was significant difference between the control group and MR patients in regarding E/E' ratio (p=0.001) (Table 1). It was observed that the New York Heart Association (NYHA) score did not show any notable correlation with that of the strain parameters in the reservoir, conduit and pump period (r<0.25, p>0.05).

Left atrial deformation measurements

S and SR measurements for each of the three LA phases were obtained from a total of 624 segments in 78 subjects. The

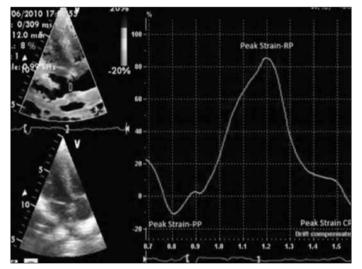

Figure 1. Apical 4-chamber strain measurements CP - conduit phase, PP - pump phase, RP - reservoir phase

analysis of LA longitudinal S revealed that the patient group had significantly lower S values in both mid and superior segments of the walls during each mechanical phase, compared with the control group (p<0.001) (Table 2). When patient and control groups were compared for LA longitudinal SR measurements, we found that patients had significantly lower SR in both mid and superior segments of the walls during each mechanical phase, compared with the control group (superior segments of anterior and lateral walls in PP, p<0.05; superior segments of the inferior wall both in PP and early RP, p<0.05; and all other segments during all three phases, p<0.001) (Table 3).

Inter-observer and intra-observer agreement results for S measurements of PP, RP and CP were as follows: $11.6\pm4.2\%$ / $10.2\pm3.8\%$ (ICC: 0.89, 95% CI 0.81-0.96), $8.8\pm3.6\%$ / $7.3\pm2.8\%$ (ICC: 0.87, 95% CI 0.80-0.95), and $7.4\pm3.1\%$ / $6.6\pm2.9\%$ (ICC: 0.90, 95% CI 0.83-0.96), respectively; whereas same results for the SR mea-

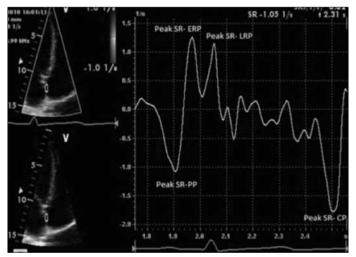

Figure 2. Apical 4-chamber strain rate measurements CP - conduit phase, ERP - early reservoir phase, LRP - late reservoir phase, PP - pump phase, SR - strain rate

Left atrial		Left atrial strain, %							
mechanical phases	Group	Lateral		Inter-atrial septum		Anterior		Inferior	
		Mid	Superior	Mid	Superior	Mid	Superior	Mid	Superior
Pump phase	Control	-26±4.8	-25.4±4.7	-26.2±4.8	-26.1±4.4	-27.3±4.6	-26.3±4.8	-24.2±4.5	-24.0±4.6
	Patient	-19.3±4.1	-19.4±4.3	-19.1±4.4	-19.8±4.1	-19.8±4.5	-21.1±4.3	-19.4±4.7	-20.6±4.3
	*р	<0.001	<0.001	<0.001	<0.001	<0.001	<0.001	<0.001	<0.001
Reservoir phase	Control	62.6±6.9	60.8±7.1	67.5±8.2	63.6±8.0	64.3±7.6	62.8±8.4	60.5±8.2	59.6±7.9
	Patient	41.1±8.4	42.7±10.8	43.7±9.1	44.4±10.2	47.6±10.4	48.2±10.7	48.4±11.2	48.8±10.7
	*р	<0.001	<0.001	<0.001	<0.001	<0.001	<0.001	<0.001	<0.001
Conduit phase	Control	-47.8±6.4	-46.4±6.6	-47.1±6.5	-45.7±6.2	-48.4±6.7	-46.5±6.5	-44.7±6.4	-41.2±5.8
	Patient	-25.7±5.4	-28.1±6.6	-26.4±5.6	-27.4±5.4	-28.5±6.8	-29.7±6.4	-27.4±5.9	-29.5±5.8
	*р	<0.001	<0.001	<0.001	<0.001	<0.001	<0.001	<0.001	<0.001

Table 2. Left atrial myocardial longitudinal peak systolic strain parameters

Left atrial		Left atrial myocardial strain rate, s ⁻¹							
mechanical phases		Lateral		Inter-atrial septum		Anterior		Inferior	
	Group	Mid	Superior	Mid	Superior	Mid	Superior	Mid	Superior
Pump phase	Control	-4.4±0.8	-4.2±0.8	-4.8±0.6	-4.9±0.9	-4.6±0.8	-4.4±0.7	-4.4±0.8	-4.2±0.8
	Patient	-3.4±0.9	-3.7±0.9	-3.5±0.9	-3.7±1.0	-3.7±0.9	-3.8±0.9	-3.6±0.8	-3.7±0.7
	*р	<0.001	0.01	<0.001	<0.001	<0.001	0.01	<0.001	0.01
Early reservoir	Control	5.3±0.9	5.2±1.0	5.8±1.0	5.8±1.0	5.6±0.9	5.4±1.0	5.2±0.8	4.9±0.9
phase	Patient	4.0±1.0	4.2±1.0	4.2±1.0	4.3±1.1	4.3±1.0	4.4±0.9	4.2±0.8	4.3±1.0
	*р	<0.001	<0.001	<0.001	<0.001	<0.001	<0.001	<0.001	0.01
Late reservoir	Control	6.3±1.1	6.1±1.0	6.7±0.9	6.3±0.8	6.4±0.9	6.1±1.0	6.2±0.9	6.1±0.9
phase	Patient	4.1±1.1	4.4±1.2	4.3±1.1	4.4±1.2	4.4±1	4.6±1.2	4.5±1.1	4.5±1.2
	*р	<0.001	<0.001	<0.001	<0.001	<0.001	<0.001	<0.001	<0.001
Conduit phase	Control	-7.9±1.0	-7.6±0.9	-7.4±1.1	-7.7±0.7	-7.7±0.9	-7.4±1.0	-7.1±1.0	-6.9±0.9
	Patient	-5.2±1.0	-5.5±1.0	-5.5±1.0	-5.5±1.1	-5.5±1.1	-5.7±1.1	-5.3±1.0	-5.5±1.1
	*р	<0.001	<0.001	<0.001	<0.001	<0.001	<0.001	<0.001	<0.001

Table 3. Left atrial myocardial longitudinal strain rate parameters

*Student t-test and Mann-Whitney U test

"Student t-test and Mann-Whitney U test

surements of CP, early RP, late RP and PP were as follows: $4.6\pm1.2\%$ / $4.1\pm1.1\%$ (ICC: 0.84, 95% CI 0.72-0.95), $12.2\pm2.4\%$ / $14.1\pm3.7\%$ (ICC: 0.79, 95% CI 0.70-0.88), $16.8\pm2.1\%$ / $19.3\pm3.4\%$ (ICC: 0.78, 95% CI 0.67-0.88), and $19.7\pm4.1\%$ / $20.6\pm3.9\%$ (ICC: 0.79, 95% CI 0.68-0.91), respectively.

Discussion

Our study results based on the quantitative S/SR imaging demonstrated that patients with chronic rheumatic MR had impaired regional longitudinal LA myocardial deformation during each mechanical phase. Conventional echocardiographic findings in patients with MR showed that LA dimensions and volumes were increased, and global function parameters such as LAAEF, LAEI, and LAEF were decreased. In S/SR imaging, patients with MR had lower S/SR values for the mid and superior segments of all walls during all three phases, compared with the control group. Conventional and quantitative echocardiographic findings in patients with MR suggest that volume overload, dimensional enlargement, remodeling and rheumatic effects may play a role in the myocardial dysfunction of LA.

The principal hemodynamic function of the LA is to regulate filling of LV throughout the RP, CP and PP. Approximately 42% of the stroke volume is stored by the reservoir function of LA (28). The peristaltic-like movement of LA contraction, which begins at the superior aspect near the pulmonary veins, may minimize the backward atrial regurgitation flowing to the pulmonary veins, while moving blood towards the mitral annulus and the LV (29). Evaluation of LA myocardial function with conventional echocardiographic methods is very difficult and complex due to absence of appropriate objective methods. Parameters that significantly affect loading conditions such as LAEF, LAAEF, LAPEF and LAEI, while providing general information about the function of LA, cannot provide quantitative data about segmental and regional myocardial function of LA (5, 9). TDI and TDIderived S/SR imaging have been shown to be more specific than conventional echocardiographic markers in the assessment of regional and global LA function. Moreover, they have been shown to play a role in determining the early period of subclinical disease (30). Our results demonstrated a significant deterioration in the LA reservoir function which shows LA filling during LV systole, LA conduit function that mediates filling of LV during diastole, LA pump function which provides support to LV filling and LAEF in patients with MR. Increased LA volume and mechanical load as a result of chronic MR, contributes to the development of atrial fibrillation (5, 7, 31). Atrial fibrillation develops in 48% of MR patients receiving medical therapy within a follow-up of ten years. Increased LA volume and atrial fibrillation have been found to be associated with increased mortality and morbidity, including sudden cardiac death (2, 3, 6, 7, 32-34). Surgical treatment is recommended as a class II indication in cases of new onset atrial fibrillation with MR (35).

In their study, Moustafa et al. (18) showed that LA volume indices (except LAPEF) were impaired in relation to the degree of MR, patients with mild MR had comparable S/SR measurements relative to the control group, and the moderate-severe MR group had significantly lower S/SR values compared with the healthy subjects and mild MR patients. Moreover, in our study, there was no significant difference between the patient and control groups with regard to LAPEF, and our S/SR measure-

ments were consistent with moderate-severe MR patients in this study. Similarly, Shin et al. (28) showed that patients with MR had significantly lower LA S measurements when compared to healthy subjects. On the contrary, Borg et al. (19) reported increases in LA deformation indices in relation to the increases in LA volumes in patients with degenerative moderate-severe MR. In this study, it is concluded that increased LA volume causes higher atrial compliance, raised preload causes higher contractile function according to Starling's law, and myocyte hypertrophy leads to increases in deformity indicators. However, in the summary section, it was interestingly put forward that despite the increases in indicators of LA deformation and contractile functions, LA contribution to LV filling was reduced. The results of our study with regard to LA volumes and functional indicators conform to those in this study, with the exception that our S/SR value was different. Borg et al.'s (19) study population is relatively older than ours. While Borg et al. (19) found the end systolic diameter not to be different from the control group; EF values were significantly higher than the control group. In our study, on the other hand, end systolic diameter values in patients were substantially higher than the control group whereas there were no differences in EF between these groups in our study. Therefore, all these causes are effective factors on the different outcomes of the results. The lower value of our S/SR can probably be related to the rheumatic character of MR in our study. In rheumatic heart disease, a previous rheumatic illness has been shown to play a contributing role in LA and LV dysfunctions (36-38).

Cameli et al. (39) used a new technique of two-dimensional speckle tracking echocardiography which revealed that indicators of longitudinal LA deformation were increased in mild MR patients; however, they were decreased in moderate and severe MR patients. While the increase in mild MR patients was associated with the increase in LA compliance, the decrease in moderate and severe patients was correlated to chronic MR-related structural abnormalities such as myocyte hypertrophy, interstitial fibrosis, and reduced metalloproteinase secretion. At the end, they concluded that indicators of LA deformation could be used to identify LA functions during the early stage of asymptomatic MR.

Study limitations

The most important limitation of our study was the artifactual effects and the implemented S/SR techniques such as seen in TDI and S/SR studies. However, minimizing the screen window in order to raise the resolution and positioning the heart wall parallel to the ultrasound waves, reduced these errors to a minimum. Second limitation of our study was the lack of confirmation of LA functions via invasive methods in asymptomatic MR patients, which could have been an unethical step. However, in LV studies, S/SR indicators have been shown to match with the results of invasive methods. Third, patients with AF were not included in the study because LA demonstrates an extra contribution to the myocardial dysfunction. Four, mild MR patients were excluded from the study. Final limitation was the small number of our study sample, which required dividing the patients into moderate and severe MR groups.

Conclusion

Patients with chronic rheumatic MR exhibit abnormal LA longitudinal myocardial functions during all three mechanical stages, which can be evaluated quantitatively by S/SR imaging. Moreover, S/SR imaging can also be used for the serial follow-up of quantitative LA deformation (S/SR) data in chronic rheumatic MR patients. Therefore, it can be helpful in evaluating the MR progress and establishing the right timing for surgery before occurrence of irreversible myocardial damage. However, further studies involving large case series and long-term patient follow-ups are required.

Conflict of interest: None declared.

Authorship contributions. Concept-E.A., Ş.K.; Design-E.A.; Supervision -E.A., S.S.; Resource-E.A., S.S., Z.Ş., M.K.E.; Data collection&/or Processing- E.A., Z.Ş.; Analysis &/or interpretation- İ.H.T., M.K.; Literature search- İ.H.T., M.K.; Writing - E.A., M.K.; Critical review-M.K., Ş.K.; Other-S.S.

References

- Delahaye JP, Gare JP, Viguier E, Delahaye F, De Gevigney G, Milon H. Natural history of severe mitral regurgitation. Eur Heart J 1991; 12 Suppl B:5-9.
- Starling MR, Kirsh MM, Montgomery DG, Gross MD. Impaired left ventricular contractile function in patients with long-term mitral regurgitation and normal ejection fraction. J Am Coll Cardiol 1993; 22: 239-50. [CrossRef]
- 3. Enriquez-Sarano M, Akins CW, Vahanian A. Mitral regurgitation. Lancet 2009; 373: 1382-94. [CrossRef]
- Verheule S, Wilson E, Everett T 4th, Shanbhag S, Golden C, Olgin J. Alterations in atrial electrophysiology and tissue structure in a canine model of chronic atrial dilatation due to mitral regurgitation. Circulation 2003; 107: 2615-22.
- Le Tourneau T, Messika-Zeitoun D, Russo A, Detaint D, Topilsky Y, Mahoney DW, et al. Impact of left atrial volume on clinical outcome in organic mitral regurgitation. J Am Coll Cardiol 2010; 56: 570-8. [CrossRef]
- Vaziri SM, Larson MG, Benjamin EJ, Levy D. Echocardiographic predictors of nonrheumatic atrial fibrillation. The Framingham Heart Study. Circulation 1994; 89: 724-30.
- 7. Avierinos JF, Gersh BJ, Melton LJ 3rd, Bailey KR, Shub C, Nishimura RA, et al. Natural history of asymptomatic mitral valve prolapse in the community. Circulation 2002; 106: 1355-61. [CrossRef]
- Wang K, Ho SY, Gibson DG, Anderson RH. Architecture of atrial musculature in humans. Br Heart J 1995; 73: 559-65. [CrossRef]
- Pagel PS, Kehl F, Gare M, Hettrick DA, Kersten JR, Warltier DC. Mechanical function of the left atrium: new insights based on analysis of pressure-volume relations and Doppler echocardiography. Anesthesiology 2003; 98: 975-94. [CrossRef]
- Sirbu C, Herbots L, D'hooge J, Claus P, Marciniak A, Langeland T, et al. Feasibility of strain and strain rate imaging for the assessment

of regional left atrial deformation: a study in normal subjects. Eur J Echocardiogr 2006; 7: 199-208. [CrossRef]

- 11. Yılmaz M, Açıkel M, Gürlertop Y, Erol MK, Bozkurt E, Alp N. Romatizmal kronik mitral yetersizliğinde sol atriyal mekanik fonksiyonlar. Türk Kardiyol Dern Arş 2003; 31: 371-7.
- Inaba Y, Yuda S, Kobayashi N, Hashimoto A, Uno K, Nakata T, et al. Strain rate imaging for noninvasive functional quantification of the left atrium: comparative studies in controls and patients with atrial fibrillation. J Am Soc Echocardiogr 2005; 18: 729-36. [CrossRef]
- Donal E, Raud-Raynier P, Racaud A, Coisne D, Herpin D. Quantitative regional analysis of left atrial function by Doppler tissue imagingderived parameters discriminates patients with posterior and anterior myocardial infarction. J Am Soc Echocardiogr 2005; 18: 32-8. [CrossRef]
- Zhang Q, Yip GW, Yu CM. Approaching regional left atrial function by tissue Doppler velocity and strain imaging. Europace 2008; 10 Suppl 3: iii62-9. [CrossRef]
- D'hooge J, Heimdal A, Jamal F, Kukulski T, Bijnens B, Rademakers F, et al. Regional strain and strain rate measurements by cardiac ultrasound: principles, implementation and limitations. Eur J Echocardiogr 2000; 1: 154-70. [CrossRef]
- Greenberg NL, Firstenberg MS, Castro PL, Main M, Travaglini A, Odabashian JA, et al. Doppler-derived myocardial systolic strain rate is a strong index of left ventricular contractility. Circulation 2002; 105: 99-105. [CrossRef]
- Sutherland GR, Salvo GD, Claus P, D'hooge J, Bijnens B. Strain and strain rate imaging: a new clinical approach to quantifying regional myocardial function. J Am Soc Echocardiogr 2004; 17: 788-803. [CrossRef]
- Moustafa SE, Alharthi M, Kansal M, Deng Y, Chandrasekaran K, Mookadam F. Global left atrial dysfunction and regional heterogeneity in primary chronic mitral insufficiency. Eur J Echocardiogr 2011; 12: 384-93. [CrossRef]
- Borg AN, Pearce KA, Williams SG, Ray SG. Left atrial function and deformation in chronic primary mitral regurgitation. Eur J Echocardiogr 2009; 10: 833-40. [CrossRef]
- 20. Lang RM, Bierig M, Devereux RB, Flachskampf FA, Foster E, Pellikka PA, et al: Recommendations for chamber quantification: a report from the American Society of Echocardiography's Guidelines and Standards Committee and the Chamber Quantification Writing Group, developed in conjunction with the European Association of Echocardiography, a branch of the European Society of Cardiology. J Am Soc Echocardiogr 2005; 18: 1440-63. [CrossRef]
- Barbier P, Alioto G, Guazzi MD. Left atrial function and ventricular filling in hypertensive patients with paroxysmal atrial fibrillation. J Am Coll Cardiol 1994; 24: 165-70. [CrossRef]
- Kircher B, Abbott JA, Pau S, Gould RG, Himelman RB, Higgins CB, et al. Left atrial volume determination by biplane two-dimensional echocardiography: validation by cine computed tomography. Am Heart J 1991; 121: 864-71. [CrossRef]
- Zoghbi WA, Enriquez-Sarano M, Foster E, Grayburn PA, Kraft CD, Levine RA, et al. Recommendations for evaluation of the severity of native valvular regurgitation with two-dimensional and Doppler echocardiography. J Am Soc Echocardiogr 2003; 16: 777-802. [CrossRef]
- Gilman G, Khandheria BK, Hagen ME, Abraham TP, Seward JB, Belohlavek M. Strain rate and strain: a step-by-step approach to image and data acquisition. J Am Soc Echocardiogr 2004; 17: 1011-20. [CrossRef]
- Weidemann F, Eyskens B, Jamal F, Merrens L, Kowalski M, D'Hooge J, et al. Quantification of regional left and right ventricular radial and longitudinal function in a healthy children using ultrasoundbased strain rate and strain imaging. J Am Soc Echocardiogr 2002; 15: 20-8. [CrossRef]

- Wang T, Wang M, Fung JW, Yip GW, Zhang Y, Ho PP, et al. Atrial strain rate echocardiography can predict success or failure of cardioversion for atrial fibrillation: a combined transthoracic tissue Doppler and transesophageal imaging study. Int J Cardiol 2007; 114: 202-9. [CrossRef]
- Thomas L, McKay T, Byth K, Marwick TH. Abnormalities of left atrial function after cardioversion: an atrial strain rate study. Heart 2007; 93: 89-95. [CrossRef]
- Shin MS, Kim BR, Oh KJ, Bong JM, Chung WJ, Kang WC, et al. Echocardiographic assessments of left atrial strain and volume in healthy patients and patients with mitral valvular heart disease by tissue Doppler imaging and 3-dimensional echocardiography. Korean Circ J 2009; 39: 280-7. [CrossRef]
- Vianna-Pinton R, Moreno CA, Baxter CM, Lee KS, Tsang TS, Appleton CP. Two-dimensional speckle-tracking echocardiography of the left atrium: feasibility and regional contraction and relaxation differences in normal subjects. J Am Soc Echocardiogr 2009; 22: 299-305. [CrossRef]
- Leung DY, Boyd A, Ng AA, Chi C, Thomas L. Echocardiographic evaluation of left atrial size and function: current understanding, pathophysiologic correlates, and prognostic implications. Am Heart J 2008; 156: 1056-64. [CrossRef]
- 31. Boudoulas H, Boudoulas D, Sparks EA, Pearson AC, Nagaraja HN, Wooley CF. Left atrial performance indices in chronic mitral valve disease. J Heart Valve Dis 1995; 4: S242-7, discussion S248.
- Tsang TS, Abhayaratna WP, Barnes ME, Miyasaka Y, Gersh BJ, Bailey KR, et al. Prediction of cardiovascular outcomes with left atrial size: is volume superior to area or diameter? J Am Coll Cardiol 2006; 47: 1018-23. [CrossRef]
- Tsang TS, Barnes ME, Bailey KR, Leibson CL, Montgomery SC, Takemoto Y, et al. Left atrial volume: important risk marker of incident atrial fibrillation in 1655 older men and women. Mayo Clin Proc 2001; 76: 467-75. [CrossRef]
- 34. Benjamin EJ, D'Agostino RB, Belanger AJ, Wolf PA, Levy D. Left atrial size and the risk of stroke and death. The Framingham Heart Study. Circulation 1995; 92: 835-41.
- 35. Bonow RO, Carabello BA, Chatterjee K, de Leon AC Jr, Faxon DP, Freed MD, et al. ACC/AHA 2006 guidelines for the management of patients with valvular heart disease: a report of the American College of Cardiology/American Heart Association Task Force on Practice Guidelines (writing Committee to Revise the 1998 guidelines for the management of patients with valvular heart disease) developed in collaboration with the Society of Cardiovascular Anesthesiologists endorsed by the Society for Cardiovascular Angiography and Interventions and the Society of Thoracic Surgeons. J Am Coll Cardiol 2006; 48: e1-148. [CrossRef]
- Sengupta PP, Mohan JC, Mehta V, Kaul UA, Trehan VK, Arora R, et al. Effects of percutaneous mitral commissurotomy on longitudinal left ventricular dynamics in mitral stenosis: quantitative assessment by tissue velocity imaging. J Am Soc Echocardiogr 2004; 17: 824- 8. [CrossRef]
- Aksakal E, Sevimli S, Gürlertop Y, Elbey MA, Taş MH, Arslan Ş, et al. Romatizmal mitral darlıklı hastalarda sol ventrikül miyokardiyal radyal ve sirkümferansiyel fonksiyonlar bozulmuştur. Anatol J Clin Investig 2010: 4: 181-5.
- Lee YS, Lee CP. Ultrastructural pathological study of left ventricular myocardium in patients with isolated rheumatic mitral stenosis with normal or abnormal left ventricular function. Jpn Heart J 1990; 31: 435-48. [CrossRef]
- Cameli M, Lisi M, Giacomin E, Caputo M, Navarri R, Malandrino A, et al. Chronic mitral regurgitation: left atrial deformation analysis by two-dimensional speckle tracking echocardiography. Echocardiography 2011; 28: 327-34. [CrossRef]