# Doppler-derived strain and strain rate imaging assessment of right ventricular systolic function in adults late after tetralogy of Fallot repair: an observational study

Yetişkinlerde tetraloji Fallot onarımından epey sonra sağ ventrikül sistolik fonksiyonunun Doppler kaynaklı strain ve strain rate görüntülemesi ile değerlendirilmesi: Gözlemsel bir çalışma

Anita Sadeghpour, Majid Kyavar\*\*, Shabnam Madadi\*\*, Leili Ebrahimi, Zahra Khajali\*, Zahra Alizadeh Sani\*\*

Echocardiography Laboratory, Cardiac Imaging and Echocardiography Research Center, \*Department of Cardiovascular Medicine, \*\*CMR Department, Rajaie Cardiovascular, Medical and Research Center, Iran University of Medical Sciences, Echocardiography Research Center, Tehran-*Iran* 

# Abstract

**Objective:** Tetralogy of Fallot (TOF) is the most common form of cyanotic congenital heart disease. Today, we are faced with an increasing number of patients with residual pulmonary regurgitation (PR) late after TOF repair. The right ventricular (RV) volumes and function are among the most important factors influencing clinical decision-making. Cardiac magnetic resonance (CMR) is the gold standard method for the quantitative assessment of the RV function; it is, however, expensive for routine clinical follow-up and sometimes is contraindicated. We sought to evaluate the RV systolic function via CMR and compare it with Doppler-derived strain(S) and strain rate (SR) imaging in patients with repaired TOF.

Methods: In an observational cross-sectional study, 70 patients (22 women, mean age=22±4.9 years) late after TOF repair with severe PR were evaluated. Peak systolic strain and SR in the basal, mid, and apical segments of RV free wall (RVFW) were measured and compared with the RV function measured in the short-axis cine MR. Associations between RVEF and S/SR, investigated by ordinal logistic regression models.

**Results:** Significant association was observed between RV function and mean S of all the three segments of the RVFW segments [OR (CI95%): 1.17 (1.05-1.31)]. Association between RV function and mean SR of all the three segments of the RVFW segments was borderline significant [OR (CI95%): 1.7 (0.97-2.93)].

**Conclusion:** There was a significant correlation between the Doppler-derived mean strain of RVFW and the RV function measured by CMR in adults late after TOF repair. These quantitative methods improved the assessment of the RV function and served as an additional method to follow up patients with contraindications to CMR. (*Anadolu Kardiyol Derg 2013; 13: 536-42*)

Key words: Tetralogy of Fallot, right ventricle, cardiac magnetic resonance, strain, regression analysis, diagnostic value, sensitivity, specificity

# ÖZET

Amaç: Fallot tetralojisi (TOF) siyanotik konjenital kalp hastalığının en sık görülen şeklidir. Günümüzde, TOF onarımı sonrası rezidüel pulmoner yetersizliği (PR) olan hastaların sayılarında artış ile karşı karşıyayız. Sağ ventrikül (RV) hacim ve fonksiyonu klinik karar vermeyi etkileyen en önemli faktörler arasındadır. Kardiyak manyetik rezonans (CMR) RV fonksiyonunun nicel değerlendirilmesi için altın standart yöntemdir; ancak, rutin klinik takip için pahalıdır ve bazen kontrendikedir. Biz TOF onarımı yapılan hastalarda CMR ile RV sistolik fonksiyonu değerlendirmesini Doppler kaynaklı strain (S) ve strain rate (SR) görüntülemesi ile karşılaştırmaya çalıştık.

Yöntemler: Kesitsel bir çalışmada, TOF onarımından epey sonra şiddetli PR'li 70 hasta (22 kadın, ortalama yaş=22±4,9) değerlendirildi. RV serbest duvarının bazal, mid ve apikal segmentlerinde peak sistolik strain ve SR ölçülerek kısa-aks sine MR da ölçülen RV fonksiyonu ile karşılaştırıldı. RVEF ve S/SR arasındaki ilişkiler sıra lojistik regresyon modelleri ile incelendi.

**Bulgular:** RV fonksiyonu ve RVFW segmentlerinin üç segmentinin hepsinin S ortalaması arasında önemli bir ilişki gözlemlendi (OR [Cl%95]: 1.17 [1,05-1,31]). RV fonksiyonu ve RVFW segmentlerinin her üç segmentinin SR ortalaması arasındaki bağlantı sınırda önemliydi (OR [Cl%95]: 1,7 [0,97-2,93]). **Sonuç:** TOF onarımı görmüş yetişkinlerde Doppler kaynaklı RVFW ortalama strain ile CMR ile ölçülmüş RV fonksiyonu arasında önemli bir ilişki vardı. Bu nicel yöntemler RV fonksiyonunun değerlendirilmesini geliştirmiş ve CMR kontrendikasyonu olan hastaları takip etmek için ek bir yöntem olarak yer almıştır. (*Anadolu Kardiyol Derg 2013; 13: 536-42*)

Anahtar kelimeler: Tetraloji Fallot, sağ ventrikül, kardiyak manyetik rezonans, strain, regresyon analiz, tanısal değer, duyarlılık, özgüllük

Address for Correspondence/Yazışma Adresi: Dr. Anita Sadeghpour, MD, FASE, FACC, Associate Professor of Cardiology, Department of Cardiovascular Medicine, Cardiac Imaging and Echocardiography Research Center, Rajaie Cardiovascular Medical and Research Center, Tehran University of Medical Sciences adjacent to Mellat Park, Tehran-*Iran* Phone: +98-21-23922145 Fax: +98-21-22042026 E-mail: ani\_echocard@yahoo.com



Accepted Date/Kabul Tarihi: 04.04.2013 Available Online Date/Çevrimiçi Yayın Tarihi: 04.07.2013

©Telif Hakkı 2013 AVES Yayıncılık Ltd. Şti. - Makale metnine vvvvv.anakarder.com web sayfasından ulaşılabilir. ©Copyright 2013 by AVES Yayıncılık Ltd. - Available on-line at vvvvv.anakarder.com doi:10.5152/akd.2013.174

# Introduction

Tetralogy of Fallot (TOF) is the most common form of cyanotic congenital heart disease with a favorable outcome in most patients (1). During recent years, a rise in the number of patients with significant residual pulmonary regurgitation (PR) late after TOF repair has been witnessed (2-4). The deleterious effects of long-standing PR on the right ventricle (RV) size and function increase the risk of severe arrhythmias and sudden death (5-8). The timing of pulmonary valve replacement (PVR) in patients with repaired TOF and residual severe PR remains a major challenge. The RV volumes and function, as well as their changes over time, are among the most important factors influencing clinical decision-making. Published guidelines for adults with congenital heart disease recommend the qualitative assessment of the RV size and systolic function via two-dimensional echocardiographic (2D E) imaging in patients with repaired TOF (9). Nevertheless, the complex geometry of the RV renders the assessment of the RV size and function via standard 2D E difficult.

Cardiac magnetic resonance (CMR) imaging has become the reference method for the quantitative assessment of the RV volumes and systolic function (10-12). However, not only is it expensive for routine clinical follow-up but it is also unsuitable for patients with pacemakers, implantable defibrillators, and renal failure. An accurate, reliable, quantitative method in echocardiography would be of enormous clinical interest, therefore. Doppler-derived strain and strain rate (SR) imaging has been well established as a quantitative method for the regional myocardial function. Regional strain is a dimensionless measurement of deformation (percentage of the change from the original dimension), and SR denotes the speed at which deformation occurs.

We sought to evaluate the RV systolic function by CMR and compare it with Doppler-derived strain and SR imaging in patients with repaired TOF (13, 14).

## Methods

#### Study design

This is an observational cross-sectional study.

#### **Study population**

From January 2010 to April 2011, a total of 156 consecutive adult patients late after TOF repair were identified from our Adult Congenital Heart Disease Clinic. Adults patients (aged > 16 years old) with a history of TOF surgical repair (at least 10 years previously) with severe PR were included. Pulmonary regurgitation was considered severe if there was diastolic flow reversal in pulmonary artery branches and Pulmonary regurgitation pressure half time (PHT) was less than 100 msec. Patients with more than mild RV outflow tract obstruction, valvular or pulmonary artery (PA) branch stenosis, patients with pulmonary valve bioprostheses or RV-to-PA valve conduit, and patients with contraindications to CMR such as a history of pacemaker or ICD implantation were excluded.

This study was approved by the institutional Ethics Committee, and informed consent was obtained from all patients.

#### Study protocol and variables

Seventy patients (22 women, mean age=22±4.9 years) with severe PR underwent both CMR and Doppler-derived strain and SR imaging less than one month apart. Peak systolic pulse wave tissue Doppler imaging (TDI) S velocity of the tricuspid annulus, tricuspid annular plane systolic excursion (TAPSE), strain, and SR in the basal, mid, and apical segments of the RV free wall (RVFW) were measured and compared with the RV ejection fraction (EF) measured in the end-systolic and end-diastolic phases in the short-axis cine MRI from the base to the apex sections.

# Echocardiographic evaluation of Doppler-derived strain and SR imaging

All the patients underwent a complete 2-D study and tissue Doppler study using Vivid 7 Digital Ultrasound System (GE Vingmed, Horten, Norway) with a 2.5-MHZ transducer. The studies were performed with the patients in the left lateral decubitus position in the apical four-chamber view. The digital data were transferred for offline analysis with the software incorporated in the Vivid Seven System to assess the regional systolic contraction in the three segments (base, mid, and apical segments) of the RVFW (Fig. 1 and 2). The images were acquired with a sweep speed of 100 cm/s, with gains and filters optimized. The pulsed wave TDI of the tricuspid annulus (Sm), TDI-derived strain, and SR measurements were sampled from the three cardiac cycles at each location with aligned Doppler beam to the RVFW. The results were thereafter averaged. All the data were obtained by a cardiologist expert in echocardiography.

### CMR

The CMR protocols and technical acquisition parameters used at our institution were identical in all the patients. The clinical studies were analyzed and interpreted by two experienced CMR readers using a 1.5 T machine (Siemens, Germany). The measurements of the RV systolic function were obtained on axial views from base to apex (12 slices, slice thickness= 7 mm; inter-slice space=0-2 mm) covering the entire length of the RV) with manual tracing of the endocardial contours at end -systole and end- diastole by including the papillary muscles and trabeculae in the blood pool. The RV volumes and function and LV function were measured by ECG-triggered, breath-hold cine steady-state free (SSFP) precession imaging sequences. Practically, the measurements of CMR-RVEF were categorized to four sub-groups: normal RV function (CMR-RVEF>50%), mild RV dysfunction (CMR-RVEF from 40% to 50%), moderate RV dysfunction (CMR-RVEF from 30% to 40%), and severe RV dysfunction (CMR-RVEF <30%), (15-17).

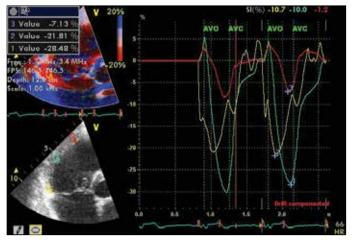

Figure 1. Demonstration of how to measure the peak systolic strain of the basal, mid, and apical segments of the right ventricular free wall

#### **Statistical analysis**

SPSS 15 for Windows (SPSS Inc. Chicago, Illinois) was used for the statistical analyses. STATA 8 SE for Windows (STATA Corporation, Texas, USA) was also employed for statistical modeling.

The data are described as mean±standard deviation (SD) for the interval and count (%) for the categorical variables. Associations between these variables were investigated through simple linear regression models. Linear correlations between the interval variables were determined using the Pearson correlation coefficient (r). Associations between the RV function as ordinal variable (as dependent variable) and echocardiographic parameters (as predictors) were investigated ordinal logistic regression models. P values < 0.05 were considered statistically significant.

Considering CMR as gold standard for the determination of the RV function, the diagnostic accuracies of strain and SR were investigated by computing the area under the of Receiver Operative Characteristics (ROC) curve (AUC).

Interobserver variability for the RV systolic function was tested by re contouring the RV on 20 CMR studies. There was a high correlation between the two measurements (Pearson's r = 0.90; p < 0.001).

#### Results

#### **Baseline characteristics**

Seventy patients (22 women, mean age= $22\pm4.9$  years, range=15 to 42 years) late after TOF repair with severe PR were evaluated. The descriptive results of the CMR imaging and echocardiography are presented in Tables 1 and 2. LVEF by CMR was 48±5% and LVEF by echocardiography was about 47±5.1%.

The RV ejection fraction (RVEF), as an index of the RV function, was measured by CMR and its correlation with the strain and SR of the RVFW was determined (Table 3). The mean RV end-diastolic volume (RVEDV) corrected for the body surface area (RVEDVi) was  $158\pm47.8 \text{ mL/m}^2$  and the mean of the RVEF by CMR was  $37\pm8\%$ . The mean of Sm at the TV annulus was  $9\pm4.8m/sec$ . The mean of strain at the base of the RVFW was-

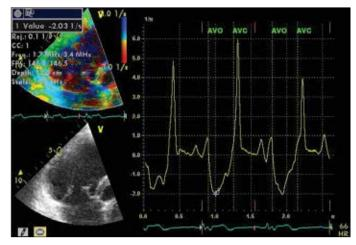

Figure 2. Demonstration of how to measure the peak systolic strain rate of the mid right ventricular free wall

Table 1. Descriptive results for cardiac magnetic resonance imaging (CMR) indices in the study participants (n=70)

CMR Index	Mean±SD
Right ventricular ejection fraction, %	37±8
Right ventricle end-diastolic volume, mL	267±81.2
Right ventricle end-diastolic volume index, mL/m <sup>2</sup>	158±47.8
Right ventricular systolic pressure, mmHg	41±14.1
Pulmonary artery pressure, mmHg	26±9
Left ventricular ejection fraction, %	48±5

Table 2. Descriptive results for echocardiography indices in the study participants (n=70)  $% \left( n=70\right) \left$ 

Echocardiography Index	Mean±SD
Left ventricular ejection fraction, %	47±5.1
Strain , %	
Base	-21±7.3
Mid	-24±6.6
Apex	-13±5.2
SR, s <sup>-1</sup>	
Base	-1.9±0.7
Mid	-1.7±0.6
Apex	-1.4±2.6
Tricuspid annular plane systolic excursion, mm	17±2.8
S velocity, cm/s	9±4.8

21±7.3% and the mean of SR was-1.9±0.7%. Additionally, the means of the strain and SR of the RVFW basal segment were reduced compared with their normal values.

# Assessment of right ventricle function by CMR compared to echocardiography

The strain and SR of the base, mid, and apical segments of the RVFW, with the exception of the SR of the apex, had linear correlation with the measurements of CMR- RVEF (p values

Table 3. Correlations between right ventricular ejection fraction (RVEF) assessed by cardiac magnetic resonance imaging (CMR) and echocardiographic indices (n=70)

Echocardiographic Indexes	r *	р
S velocity, cm/s	0.093	0.297
Strain, %		
Base	-0.388	0.002
Mid	-0.321	0.013
Арех	-0.397	0.002
Average of segments	-0.479	<0.001
SR, s <sup>-1</sup>		
Base	-0.337	0.009
Mid	-0.357	0.006
Apex	-0.117	0.376
Average of segments	-0.268	0.040
Left ventricular ejection fraction, %	0.218	0.029
*linear correlation with RVEF assessed by CMR	·	

r - Pearson's correlation coefficient

<0.05). Quantitatively, the correlation between CMR-RVEF and average strain of the three cardiac segments was more than that of the other indices (Pearson's r=-0.479, p<0.001).

The associations between the categorized RVEF and echocardiographic parameters were investigated using several ordinal logistic regression models: there were significant associations between the RV function and average strain of the cardiac segments (Table 4). Adjustment having been made through multivariable models, direct significant associations were observed between the RV function and the average strain of the segments [OR (CI95%): 1.17 (1.05-1.31)]. Also, it was possible to predict the probability of the RV function state according to the statistical model. Association between average SR of cardiac segments and RVEF was on borderline significance [OR (CI95%): 1.7 (0.97-2.93)] and can be considered clinically important.

#### Diagnostic accuracy of strain and SR imaging

Considering CMR as the gold standard, RVEF <30% was defined as severe RV dysfunction. The accuracy of mean strain and SR imaging to diagnose severe RV dysfunction was investigated by ROC analysis. Area under the ROC curve (AUC) for mean strain was not desirable [AUC (CI95%): 0.50 (0.34-0.65, p value=0.9739)]. On the other hand, the accuracy of mean SR imaging was fair [AUC (CI95%): 0.72 (0.55-0.89, p value=0.017)] (Fig 3). Several cut-points and the relevant sensitivity and specificity were obtained. The optimal cut-off for the subjects with severe RV dysfunction was basal RVFW SR <-1.4 with sensitivity of 83% and specificity of 56%.

## Discussion

The results of the present study demonstrated a significant association between the RV function measured by CMR and the

Table 4. Ordinal logistic regression models for the association between the right ventricular ejection fraction (RVEF) assessed by cardiac magnetic resonance imaging (CMR) and strain/ strain rate assessed by echocardiography

	Predictor*	Coefficient ±SE	р	Odds Ratio [Cl 95%]
MODEL 1				
	Average strain of segments, %	0.16±0.06	0.006	1.17 [1.05-1.31]
MODEL 2				
	Average strain rate of segments, s <sup>-1</sup>	0.52±0.28	0.065	1.7 [0.97-2.93]

\* Dependent variable was RVEF (expressed as normal RV function (CMR-RVEF>50%), mild RV dysfunction (CMR-RVEF from 40% to 50%), moderate RV dysfunction (CMR-RVEF from 30% to 40%), and severe RV dysfunction (CMR-RVEF <30%) RV - right ventricular

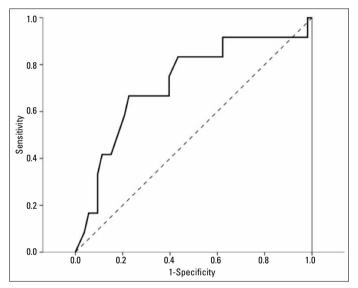

Figure 3. Receiver Operating Characteristic (ROC) curve to show the accuracy of strain rate imaging to diagnose severe RV dysfunction in adults after repairing tetralogy of Fallot [AUC (Cl95%): 0.72 (0.55-0.89), p=0.017]

#### RV - right ventricular

Doppler-derived strain imaging of the RV in patients with repaired TOF and severe PR.

The assessment of the RV function remains a cornerstone of follow-up care in patients with repaired TOF; and in this regard, echocardiography and CMR provide complementary clinical information (18). CMR is the investigation of choice for the assessment of the RV function (19), but the echocardiographic markers of the RV function are helpful in the routine follow-up of such patients. Recently, Koestenberger et al. (20) found a positive correlation between TAPSE and RVEF measured by CMR. The RV stroke volume grossly depends on the longitudinal shortening (21). The deeper RV muscle fibers are predominantly arranged in a longitudinal fashion from the tricuspid valve annulus to the apex; consequently, other quantitative measurements of the RV longitudinal contractility such as M-mode tricuspid annular plane systolic excursion (TAPSE) and PW TDI Sm have been proposed for the evaluation of the RV systolic function. Koestenberger et al. (20) concluded that TAPSE alone, albeit not suitable for the prediction of the RV systolic dysfunction in patients with TOF, was a useful tool in routine echocardiography for a speedy RV function assessment to indicate patients with clinically relevant RV systolic dysfunction.

Data on the use of strain and SR imaging for the evaluation of the RV function are relatively scarce. Our study is the first study of its kind to compare CMR and echocardiographic Doppler-derived strain and SR values in patients with repaired TOF. Compared to CMR, echocardiography is relatively inexpensive and could be a good method for the serial assessment of the RV function, not least in patients with contraindications to CMR, namely the growing number of patients with cardiac pacemakers or implantable defibrillators. It is deserving of note that echocardiography is deemed an inaccurate tool for the quantitative assessment of the RV function because of a lack of an ideal geometric model for the evaluation of ventricular volumes (22, 23). The major potential advantages of strain and SR imaging for the assessment of the RV function are the independence of geometric assumptions and endocardial border tracing. In addition, both strain and SR images are feasible in the majority of patients (even in the presence of low-quality 2-D imaging), reproducible, and relatively load and rate independent (24-26). Both techniques also permit the quantification of the longitudinal systolic function for each RV segment separately. Our results revealed a significant linear correlation between the RV function measured by CMR and mean systolic strain of all the three segments of the RVFW segments (base, mid, and apex). The SR of the basal RVFW < -1.4 was 83% sensitive and 56% specific for severe RV dysfunction. It can, therefore, be concluded that echocardiography is a useful diagnostic method (especially for screening purposes) to detect severe RV dysfunction.

Our results also showed a significant reduction in the echocardiographic markers of the RV systolic function, by comparison with normal values, in our patients. Cut-off points of systolic strain and peak SR at the basal RVFW of 25% and -4 sec-1 have been previously suggested for a preserved global RV systolic function (RVEF $\geq$ 50%) with sensitivities of 81% and 85% and specificities of 82% and 88%, respectively (25, 26). In our study, the mean of the RVED index (158±47.8 cc/m<sup>2</sup>) in CMR was also increased and the RVEF by CMR (38±8%) was reduced in most of our patients.

The mean of the PW-TDI of the tricuspid annular systolic velocity Sm was  $9\pm4.8$  m/s. There was no significant correlation between the RVEF in CMR and Sm in our study (p=0.297). The TDI of the tricuspid annulus (Sm) has also been suggested as a good quantitative parameter of the RV systolic function. The major limitation of Sm recording is that the measured velocity of an individual myocardial segment may be influenced by the motion of the adjacent muscle (tethering) or translational motion of the heart; as a result, velocities measured by TDI may overestimate or underestimate the active component or function of the tissue.

Harada et al. (27) reported that in patients with TOF after repair, the mean velocity during systolic ejection was lower than that of age-matched control subjects. Meluzin et al. (28) demonstrated that Sm < 11.5 cm/s could predict the RV impairment. Others have suggested a direct and significant correlation between the RVEF derived from MRI and Sm r = 0.64; p < 0.001 using a cut-off value of Sm<9 cm/sec to identify patients with a severely reduced RVEF (<30%) with a 100% sensitivity and 92% specificity (17, 29, 30). No such correlation was observed in the present study. We assumed that Sm is load dependent and our patients suffered from pulmonary and tricuspid regurgitation. Furthermore, Sm may be influenced by the motion of the adjacent muscle (tethering) as was mentioned before. We utilized strain and SR imaging so as to overcome this limitation by measuring the actual extent of stretching or contraction. Mueller et al. (31) suggested that 2-D speckle tracking could provide information on the RV function but it required further investigation. More recently, in children, three-dimensional (3D) echocardiography has been found to have an excellent correlation with CMR in the assessment of the RV volumes and function. However, questions remain about the accuracy in adults because of inadequate windows and larger RV volumes (32-34). Evaluation of LV systolic function is critical for proper management of all patients with congenital heart disease. Severe pulmonary regurgitation and RV dysfunction are common after tetralogy of Fallot (TOF) repair and may also affect the shape and function of the left ventricle (LV). In our study we found that in adult patients late after TOF repair, despite abnormal LV geometry, visual assessment of LV systolic function by expert echocardiologist has a good correlation with quantitative measurement of LV systolic function by CMR. After repair of TOF, left and right ventricular ejection fraction are important markers of clinical status and outcome, but may not improve after pulmonary valve replacement. Strain is a sensitive marker of ventricular dysfunction and may yield incremental prognostic value beyond global RVEF assessment, however further study and new research is needed (35).

#### **Study limitations**

Doppler-derived strain and SR imaging are angle-dependent; interpretations should, therefore, be made with caution if the tissue movement direction deviates from the direction of the beam. We did our utmost for the alignment not to exceed 20 degrees, which made the error negligible.

### Conclusion

In adult patients with repaired TOF, the assessment of the RV function via Doppler-derived strain imaging of the RVFW had a significant correlation with CMR. These quantitative methods improve the assessment of the RV function and serve as an additional method to assess and follow the RV systolic function in patients with contraindications to CMR. Doppler-derived strain and SR imaging of the RVFW cannot be viewed as a surrogate for the RVEF measured by CMR, but they deserve further clinical investigation.

Conflict of interest: None declared.

Peer-review: Externally peer-reviewed.

Authorship contributions: Concept - A.S.; Design - A.S., M.K.; Supervision - M.K.; Resource - S.M., A.S.; Material - Z.A.S., Z.K.; Data collection&/or Processing - S.M., L.E., Z.K., Z.A.; Analysis &/or interpretation - A.S., L.E.; Literature search - A.S.; Writing -A.S.; Critical review - M.K.

### References

- Nollert G, Fischlein T, Bouterwek S, Böhmer C, Dewald O, Kreuzer E, et al. Long-term results of total repair of tetralogy of Fallot in adulthood: 35 years follow-up in 104 patients corrected at the age of 18 or older. Thorac Cardiovasc Surg 1997; 45: 178-81. [CrossRef]
- Norgaard MA, Lauridsen P, Helvind M, Pettersson G. Twenty-tothirty-seven-year follow-up after repair for tetralogy of Fallot. Eur J Cardiothorac Surg 1999; 16: 125-30. [CrossRef]
- Erdoğan HB, Bozbuğa N, Kaylar N, Erentuğ V, Ömeroğlu SN, Kırali K, et al. Long-term outcome after total correction of tetralogy of Fallot in adolescent and adult age. J Card Surg 2005; 20: 119-23. [CrossRef]
- Hennein HA, Mosca RS, Urcelay G, Crowley DC, Bove EL. Intermediate results after complete repair of tetralogy of Fallot in neonates. J Thorac Cardiovasc Surg 1995; 109: 332-42. [CrossRef]
- Therrien J, Siu SC, McLaughlin PR, Liu PP, Williams WG, Webb GD. Pulmonary valve replacement in adults late after repair of tetralogy of Fallot: are we operating too late? J Am Coll Cardiol 2000; 36: 1670-5. [CrossRef]
- Zahka KG, Horneffer PJ, Rowe SA, Neill CA, Manolio TA, Kidd L, et al. Long-term valvular function after total repair of tetralogy of Fallot: relation to ventricular arrhythmias. Circulation 1988; 78: III14-9.
- Ebert PA. Second operations for pulmonary stenosis or insufficiency after repair of tetralogy of Fallot. Am J Cardiol 1982; 50: 637-40. [CrossRef]
- Marie PY, Marcon F, Brunotte F, Briançon S, Danchin N, Worms AM, et al. Right ventricular overload and induced sustained ventricular tachycardia in operatively "repaired" tetralogy of Fallot. Am J Cardiol 1992; 69: 785-9. [CrossRef]
- Warnes CA, Williams RG, Bashore TM, Child JS, Connolly HM, Dearani JA, et al. ACC/AHA 2008 guidelines for the management of adults with Congenital Heart Disease: a report of the American College of Cardiology/American Heart Association Task Force on Practice Guidelines (writing committee to develop guidelines on the management of adults with congenital heart disease). Circulation 2008; 118: 714-833. [CrossRef]
- 10. Apitz C, Webb GD, Redington AN. Tetralogy of Fallot. Lancet 2009;374:1462-71. [CrossRef]
- 11. Prakash A, Powell AJ, Geva T. Multimodality noninvasive imaging for assessment of congenital heart disease. Circ Cardiovasc Imaging 2010; 3: 112-25. [CrossRef]
- 12. Kilner PJ, Geva T, Kaemmerer H, Trindade PT, Schwitter J, Webb GD. Recommendations for cardiovascular magnetic resonance in adults with congenital heart disease from the respective working

groups of the European Society of Cardiology. Eur Heart J 2010; 31: 794-805. [CrossRef]

- Sutherland GR, Di Salvo G, Claus P. Strain and strain rate imaging: a new clinical approach to quantifying regional myocardial function. J Am Soc Echocardiogr 2004; 17: 788-802. [CrossRef]
- Yip G, Abraham T, Belohlavek M, Khandheria BK. Clinical applications of strain rate imaging. J Am Soc Echocardiogr 2003; 16: 1334-42. [CrossRef]
- Meluzin J, Spinarova L, Bakala J, Toman J, Krejcí J, Hude P, et al. Pulsed Doppler tissue imaging of the velocity of tricuspid annular motion; a new, rapid, and non-invasive method of evaluating right ventricular systolic function. Eur Heart J 2001; 22: 340–8. [CrossRef]
- Praz F, Wahl A, Kabok M. Assessment of right ventricular systolic function: comparison between MRI and pulsed wave Tissue Doppler imaging of the tricuspid annulus [abstract]. Eur Heart J 2006; 27 Suppl: 298.
- Sade LE, Gülmez O, Özyeri U. Regional pulsed wave tissue Doppler of the right ventricle for the evaluation of systolic function: validation against cardiac magnetic resonance imaging. Eur Heart J 2006; 27 Suppl: 628.
- Prakash A, Powell AJ, Geva T. Multimodality noninvasive imaging for assessment of congenital heart disease. Circ Cardiovasc Imaging 2010; 3: 112-25. [CrossRef]
- Geva T. Repaired tetralogy of Fallot: the roles of cardiovascular magnetic resonance in evaluating pathophysiology and for pulmonary valve replacement decision support. J-Cardiovasc Magn Reson 2011; 13:9. [CrossRef]
- Koestenberger M, Nagel B, Ravekes W, Everett AD, Stueger HP, Heinzl B, et al. Systolic right ventricular function in pediatric and adolescent patients with tetralogy of Fallot: echocardiography versus magnetic resonance imaging. J Am Soc Echocardiogr 2011; 24: 45-52. [CrossRef]
- 21. Therrien J, Henein MY, Li W, Somerville J, Rigby M. Right ventricular long axis function in adults children with Ebstein's malformation. Int J Cardiol 2000; 73: 243-9. [CrossRef]
- 22. Papavassiliou DP, Parks WJ, Hopkins KL, Fyfe DA. Three-dimensional echocardiographic measurement of right ventricular volume in children with congenital heart disease validated by magnetic resonance imaging. J Am Soc Echocardiogr 1998; 11: 770-7. [CrossRef]
- Price DJ, Wallbridge DR, Stewart MJ. Tissue Doppler imaging: current and potential clinical applications. Heart 2000; 84Suppl 2: 11-8.
- Chjtman D, Barattamtsac S, Fernandez H, Marani A, Ferroni F, Bilbao J. Clinical value of tissue Doppler analysis of systolic phase contraction in the discrimination of physiological and pathological ventricular hypertrophy. Rev Argent Cardiol 2006; 74: 129-35.
- Eyskens B, Ganame J, Claus P, Boshoff D, Gewillig M, Mertens L. Ultrasonic strain rate and strain imaging of the right ventricle in children before and after percutaneous closure of an atrial septal defect. J Am Soc Echocardiogr 2006; 19: 994-1000. [CrossRef]
- Vitarelli A, Conde Y, Cimino E, Stellato S, D'Orazio S, D'Angeli I, et al. Assessment of right ventricular function by strain rate imaging in chronic obstructive pulmonary disease. Eur Respir J 2006; 27: 268-75. [CrossRef]
- Harada K, Toyono M, Yamamoto F. Assessment of right ventricular function during exercise with quantitative Doppler tissue imaging in children late after repair of tetralogy of Fallot. J Am Soc Echocardiogr 2004; 17: 863-9. [CrossRef]
- Meluzin J, Spinarova L, Bakala J, Toman J, Krejcí J, Hude P, et al. Pulsed Doppler tissue imaging of the velocity of tricuspid annular motion; a new, rapid and non-invasive method of evaluating right ventricular systolic function. Eur Heart J 2001; 22: 340-8. [CrossRef]

- Praz F, Wahl A, Kabok M. Assessment of right ventricular systolic function: comparison between MRI and pulsed wave tissue Doppler imaging of the tricuspid annulus [abstract]. Eur Heart J 2006; 27 Suppl: 298.
- Renella P, Aboulhosn J, Lohan DG, Jonnala P, Finn JP, Satou GM, et al. Two-dimensional and Doppler echocardiography reliably predict severe pulmonary regurgitation as quantified by cardiac magnetic resonance. J Am Soc Echocardiogr 2010; 23: 880-6. [CrossRef]
- Mueller M, Rentzsch A, Hoetzer K, Raedle-Hurst T, Boettler P, Stiller B, et al. Assessment of interventricular and right-intraventricular dyssynchrony in patients with surgically repaired tetralogy of Fallot by two-dimensional speckle tracking. Eur J Echocardiogr 2010; 11: 786-92. [CrossRef]
- Van der Zwaan HB, Helbing WA, McGhie JS, Geleijnse ML, Luijnenburg SE, Roos-Hesselink JW, et al. Clinical value of real-time threedimensional echocardiography for right ventricular quantification in

congenital heart disease: validation with cardiac magnetic resonance imaging. J Am Soc Echocardiogr 2010; 23: 134-40. [CrossRef]

- Khoo NS, Young A, Occleshaw C, Cowan B, Zeng IS, Gentles TL. Assessments of right ventricular volume and function using threedimensional echocardiography in older children and adults with congenital heart disease: comparison with cardiac magnetic resonance imaging. J Am Soc Echocardiogr 2009; 22: 1279-88.
  [CrossRef]
- Grewal J, Majdalany D, Syed I, Pellikka P, Warnes CA. Threedimensional echocardiographic assessment of right ventricular volume and function in adult patients with congenital heart disease: comparison with magnetic resonance imaging. J Am Soc Echocardiogr 2010; 23: 127-33. [CrossRef]
- Taylor M, Hor K, Mazur W, Benson W, Gottliebson W. Right ventricular strain in patients with tetralogy of Fallot. J Cardiovasc Magn Reson 2011; 13 (Suppl 1): P204. [CrossRef]