References

- Bashian GG, Wazni O. Bradyarrhythmias, atrioventricular block, asystole, and pulseless electrical activity. In: Griffin BP, Topol EJ, editors. Manual of Cardiovascular Medicine. 3rd ed. Philadelphia: Lippincot Williams and Wilkins; 2009. p. 322-36.
- Welch H. Physiological and clinical findings during latent hypoxia in the hypobaric chamber. In: Alonso D, Bardel M, et al editors. NATO RTO Symposium 2001. Operational Medical RTO Meeting Proceedings 62 on "Operational Medical Issues in Hypo-Hyperbaric Conditions" 2000 Oct 16-19; Toronto, Canada. Ottawa: Canada; 2001. p. 368-71.
- Westendorp RG, Blauw GJ, Frölich M, Simons R. Hypoxic syncope. Aviat Space Environ Med 1997; 68: 410-4.
- Crockatt LH, Lund DD, Schmid PG, Roskoski R Jr. Hypoxia-induced changes in parasympathetic neurochemical markers in guinea pig heart. J Appl Physiol 1981; 50: 1017-21.
- West JB, Schoene RB, Milledge JS, editors. High Altitude Medicine and Physiology, 4th edition London: Hodder Arnold; 2007. p. 89.
- Gradwell DP. Hypoxia and hyperventilation. In: Rainford J, Gradwell DP, editors. Ernsting's Aviation Medicine, 4th Edition New York: Edward Arnold Ltd; 2006. p. 48.
- Cummings P, Lysgaard M. Cardiac arrhythmia at high altitude. West J Med 1981; 135: 66-8.
- Anghel M, Capanu I, Muresan M. Cardiac arrest during hypobaric chamber exposure in a young pilot. In: Vermeiren R, Horváth ZC, editors. ECAM 2008. European Conference on Aerospace Medicine; 2008 November 12–15; Budapest, Romania; 2008. p. 39.

Address for Correspondence/Yazışma Adresi: Dr. Cengiz Öztürk Eskişehir Askeri Hastanesi, Kardiyoloji Kliniği 26035, Eskişehir-*Türkiye* Phone: +90 222 220 45 30 Fax: +90 222 220 34 33 E-mail: drcengizozturk@yahoo.com.tr

Available Online Date/Çevrimiçi Yayın Tarihi: 22.06.2012

© Telif Hakkı 2012 AVES Yayıncılık Ltd. Şti. - Makale metnine www.anakarder.com web sayfasından ulasılabilir.

© Copyright 2012 by AVES Yayıncılık Ltd. - Available on-line at www.anakarder.com doi:10.5152/akd.2012.163

Conventional and computed tomography angiography views of a rare type of single coronary artery anomaly: right coronary artery arising from distal left circumflex artery

Tek koroner arter anomalisinin nadir bir tipinin konvansiyonel ve çok kesitli bilgisayarlı tomografi anjiyografi görüntüleri: Distal circumfleks arterden çıkan sağ koroner arter

Introduction

Single coronary artery anomaly (SCA) is defined as the coronary artery arising from a single coronary ostium, supplying the entire heart. Although the incidence of coronary artery anomalies ranges from 0.6% to 1.3% in angiography series, the prevalence of SCA was only found to be 0.02% in the population (1). SCA anomalies are usually benign and asymptomatic; however, serious complications such as sudden cardiac

death and myocardial infarction resulting from these anomalies were also reported in the literature.

Right coronary artery (RCA) originating from left coronary sinus or proximal portions of left coronary arteries or left coronary system originating from right coronary sinus constitute the major proportion of SCA anomalies.

Herein, we report a case in which the RCA originates from the distal portions of left circumflex artery as a continuum of it. In addition to conventional angiography images; multi-detector computed tomography (MDCT) was used to confirm the diagnosis and determine the course of the anomalous coronary arteries in this case report.

Case Report

A 52-year old woman with hypertension and dyslipidemia was admitted to our clinics with class II exertional chest pain according to Canadian Cardiovascular Society classification. After 2 mm horizontal ST depression in the lateral leads with a Duke score of -10 was revealed on stress electrocardiography, coronary angiography was performed. Single coronary artery ostium was detected in which RCA was arising as a continuum of the left circumflex coronary artery (Fig. 1). To confirm this diagnosis and search for a possible cardiac anomaly, which may explain the patient's symptoms, 64-slice MDCT (Aquilion; Toshiba Medical Systems, Tokyo; Japan) was performed thereafter (Fig. 2). With the help of this method, we confirmed the SCA originating from solitary coronary ostium without an additional cardiac anomaly. The RCA was found to be

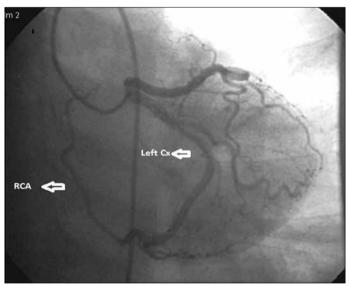

Figure 1. Conventional angiography image of the single coronary artery Cx - circumflex artery, RCA - right coronary artery

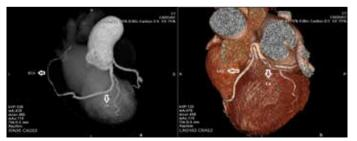

Figure 2. Multidetector computed tomography (64-slice) views of single coronary artery

Cx - circumflex artery, LAD - left anterior descending artery RCA - right coronary artery

continuous with the distal portion of the left circumflex artery. We decided to continue her medical therapy and added a beta -blocker because we thought that this anomaly might directly induce myocardial ischemia. She had been asymptomatic at her last visit.

Discussion

Isolated SCA anomaly is one of the rarest coronary anomalies and constitutes 2-4% of all the coronary artery anomalies. SCA has been reported to be seen in 0.024% to 0.066% of the patients who undergo diagnostic coronary angiography (1-3). Our case is a very rare type of SCA anomaly and according to the Shirani et al. (4) classification, it can be categorized into the IA group which means that a solitary ostium in the left aortic sinus (I) is unassociated with an aberrant-coursing coronary artery (anatomic SCA) (A). This type has been reported in a few numbers in the literature (5, 6).

SCA anomalies are usually found incidentally during coronary angiography. Sudden death and myocardial infarction after exercise have been reported in patients whose left main or right coronary artery goes between main pulmonary artery and aorta (7). Shirani et al. (4) demonstrated that 15% of patients with SCA might have coronary ischemia due to the relation of coronary arteries with aorta or pulmonary artery. Thus, a coronary anomaly may itself cause myocardial ischemia without contribution of significant coronary stenosis.

Myocardial ischemia has been reported in 2 cases whose RCA originates from the left anterior descending or circumflex artery (8). In these cases, thinning of coronary arteries especially RCA was supposed to be responsible for cardiac ischemia. Herein, we presented the most benign type of SCA anomaly (2, 6) which was confirmed by MDCT. In our case, atherosclerosis, presence of which is an important prognostic factor in this type of SCA anomaly (2), was not present in the coronary arteries. We thought that ischemia caused by the SCA anomaly due to the thinning of RCA, was relieved by adding a beta- blocker.

Conclusion

This is the first case report on both conventional angiography and the MDCT images of a RCA arising from distal left circumflex artery.

Uğur Arslan, Murat Karamanlıoğlu, Ahmet Korkmaz Clinic of Cardiology, Türkiye Yüksek İhtisas Training and Research Hospital, Ankara-*Turkey*

References

- Desmet W, Vanhaecke J, Vrolix M, Van de Werf F, Piessens J, Willems J, et al. Isolated single coronary artery: a review of 50.000 consecutive coronary angiographies. Eur Heart J 1992; 13: 1637-40.
- Yamanaka O, Hobbs RE. Coronary artery anomalies in 126.595 patients undergoing coronary arteriography. Cathet Cardiovasc Diagn 1990; 21: 28-40. [CrossRef]
- Lipton MJ, Barry WH, Obrez I, Silverman JF, Wexler L. Isolated single coronary artery: diagnosis, angiographic classification, and clinical significance. Radiology 1979; 130: 39-47.
- Shirani J, Roberts WC. Solitary coronary ostium in the aorta in the absence of other congenital cardiovascular anomalies. J Am Coll Cardiol 1993; 21:137-43 [CrossRef]
- Chou LP, Kao C, Lee MC, Lin SL. Right coronary artery originating from distal left circumflex artery in a patient with an unusual type of isolated single coronary artery. Jpn Heart J 2004; 45: 337-42. [CrossRef]
- Çelik T, İyisoy A, Yüksel C, Işık E. Anomalous right coronary artery arising from the distal left circumflex coronary artery. Anadolu Kardiyol Derg 2008; 8: 459-60.
- Roberts WC, Siegel RJ, Zipes DP. Origin of the right coronary artery from the sinus of Valsalva and its functional consequences: analysis of 10 necropsy patients. Am J Cardiol 1982; 49: 863-8. [CrossRef]

8. Yuan PJ, Wu JY, Hou CJ, Chou YS, Tsai CH. Acute coronary syndrome and single coronary artery: report of two cases and review of the literature. Acta Cardiol Sinica 2002; 18: 93-8.

Address for Correspondence/Yazışma Adresi: Dr. Uğur Arslan Türkiye Yüksek İhtisas Eğitim ve Araştırma Hastanesi, Kardiyoloji Kliniği, Ankara-*Türkiye*

Phone: +90 312 468 66 71 Fax: +90 312 419 33 13 E-mail: ugurarslan5@yahoo.com

Available Online Date/Çevrimiçi Yayın Tarihi: 22.06.2012

© Telif Hakkı 2012 AVES Yayıncılık Ltd. Şti. - Makale metnine www.anakarder.com web sayfasından ulaşılabilir.

© Copyright 2012 by AVES Yayıncılık Ltd. - Available on-line at www.anakarder.com doi:10.5152/akd.2012.164

Char syndrome, a familial form of patent ductus arteriosus, with a new finding: hyperplasia of the 3rd finger

Ailesel patent duktus arteriyozus: Char sendromu ve yeni bir bulgusu; 3. parmak hipoplazisi

Introduction

Char syndrome is an autosomal dominant disorder characterized by patent ductus arteriosus (PDA), facial dysmorphism and abnormalities of the fifth finger of the hand (1). The prevalence of Char syndrome has not been determined but is believed to be quite low.

This report describes a Turkish family including five individuals affected by this disorder with an R236C mutation in the gene encoding the neural-crest-related transcription factor AP-2b. Affected family members had the typical facial, hand and foot anomalies and additionally presented case has rarely reported polythelia and non reported hypoplasia of the 3rd finger.

Case Report

A 15-day-old girl was referred because of a cardiac murmur. Consanguinity between the parents was denied. The respiratory and heart rates were 80/min and 160/min respectively, The patient had a flat midface, widely set eyes, mild ptosis, short philtrum and a triangular mouth; polythelia, foot and hand anomalies with clinodactyly were also noted (Fig. 1). Echocardiography revealed a large duct (6.5 mm) with unrestrictive ductal flow and predominantly left-to-right shunting, leading to left heart volume overload. The patient had an uneventful followup after surgical ligation and was discharged on the postnatal 45th day. The family history was suggestive for the presence of Char syndrome. His father, paternal uncle and a cousin were operated on for PDA. Similar phenotypic features and variable hand-foot anomalies were seen in them (Fig. 2). Additionally his paternal grandmother has typical facial dysmorphism, a small PDA, and polythelia. The pedigree is shown in Figure 1. Hypoplasia of the 3rd finger as a new finding in this syndrome was found in the proband and his father. Developmental, visual and hearing disorders were not detected in any members.

Genetic analysis of the *TFAP2B* coding exons and their flanking exons was performed as previously described (2). Analysis of the proband's genomic DNA revealed a coding region alteration in exon 4, a C-to-T transition at nucleotide 706 of the *TFAP2B* cDNA, which was present in heterozygosity. This sequence change predicted a substitu-