Anatol J Cardiol 2015; 15: E24-6 E-page Original Images *E-25*

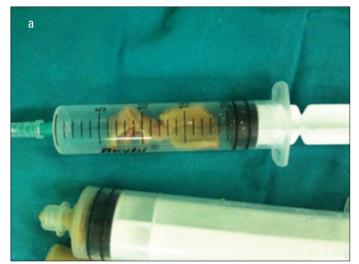

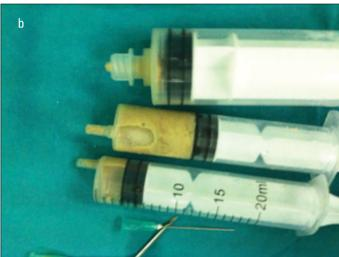

Figure 5. a, b. Resection materials in syringes were sent for pathological examination

there was a cystic mass which was located in the interventricular septum and $5 \times 4 \times 3$ cm in size. It was showing peripheral contrast enhancement and a few pieces of cystic spaces that had the largest 1.5 cm in size which was compatible with hydatid cysts (Fig. 3, 4).

The patient was given to the operation to get surgical excision. Postoperatively, patients had no problem and as pathological examination of the material removed with surgery (Fig. 5-7), cardiac hydatid cyst diagnosis was confirmed.

Video 1. Parasternal long-axis view of transthoracic echocardiography revealed a cystic mass in the interventricular septum.

Farrukh Bayramov, Samim Emet, Mubariz Dadashov, Berrin Umman, Zehra Buğra

Department of Cardiology, İstanbul Faculty of Medicine, İstanbul University; İstanbul-*Türkiye*

Address for Correspondence: Dr. Samim Emet İstanbul Üniversitesi İstanbul Tıp Fakültesi, Kardiyoloji Bölümü, İstanbul-*Türkiye*

Phone: +90 532 665 26 72 Fax: +90 212 414 20 00

E-mail: samim03@hotmail.com

©Copyright 2015 by Turkish Society of Cardiology - Available online at www.anatoljcardiol.com DOI:10.5152/AnatolJCardiol.2015.6548

An unpredictable complication of a transcatheter closure device and surgical treatment

The incidence of paravalvular leak (PVL) in patients who underwent mitral valve replacement is 7–17%. Hemolysis and congestive heart failure, which require an operation or intervention, are two main consequences with an incidence of 1–3%. In consequence of this reoperation is associated with high mortality and morbidity.

A 48-year-old man who underwent coronary artery bypass and mitral valve replacement surgery was evaluated. Paravalvular regurgitant jet flow adjacent to the appendix was localized with TEE imaging. Transapical transcatheter PVL closure was planned because of con-

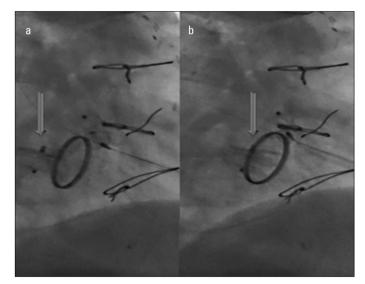

Figure 1. a, b. The forward motion of the closure device in the left atrium

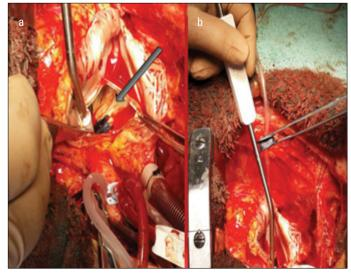

Figure 2. a, b. The position of the closure device in the left atrium during surgery

E-26 E-page Original Images Anatol J Cardiol 2015; 15: E24-6

tinuing congestive heart failure symptoms, which were resistant to medical treatment. A closure device (Amplatzer Vascular Plug III) was forwarded to PVL, which is the destination point. At the moment of deploying the closure device to the defect, the device fell down to the left atrium (Fig. 1, Video 1-2). The cardiac team tried to extract the device via a transcatheter route; however, the interventions failed, and the patient underwent emergency operation. An emergency reoperation was performed with median sternotomy, and the closure device was explored in the left atrium (Fig. 2). The closure device was retrieved, and the mitral prosthetic paravalvular defect was closed with pledged sutures. The perioperative TEE imaging study showed neither a paravalvular defect nor regurgitant flow. The patient was transferred to the ward on postoperative first day and was discharged from hospital on the seventh day.

During PVL, embolization of closure devices and malposition of occluder devices could cause serious complications. Consequently, the cooperation of cardiac surgeon, invasive cardiology, and imaging specialist is obligatory for the successful performance of such an intervention.

Video 1. The free movement of the closure device in the left atrial chamber

Video 2. The forward motion of the closure device in the left atrium

Ünal Aydın, Ersin Kadiroğulları, Onur Şen, Emre Akkaya*, Korhan Erkanlı, İhsan Bakır

Departments of Cardiovascular Surgery and *Cardiology, İstanbul Mehmet Akif Ersoy Thoracic and Cardiovascular Surgery Training and Research Hospital; İstanbul-*Turkey*

Address for Correspondence: Dr. Ersin Kadiroğulları,

İstanbul Mehmet Akif Ersoy, Göğüs ve Kalp Damar Cerrahisi Eğitim ve Araştırma Hastanesi, İstasyon Mah. İstanbul Cad. Bezirganbahçe Mevkii, Küçükçekmece 34303 İstanbul-*Türkiye*

Phone: +90 212 692 20 00 (1398 ext.) E-mail: ersinkadirogullari@gmail.com Available Online Date: 22.05.2015

©Copyright 2015 by Turkish Society of Cardiology - Available online at www.anatoljcardiol.com DOI:10.5152/AnatolJCardiol.2015.6472