

Figure 3. a) Ventriculography (RAO 35 CRA 0) and (b) aortography views of extensive calcification of the left atrial zone

Ahmet Çelik, Bahadır Şarlı, Özgür Günebakmaz, Abdurrahman Oğuzhan Department of Cardiology, Faculty of Medicine, Erciyes University, Kayseri, Turkey

Address for Correspondence/Yazışma Adresi: Dr. Ahmet Çelik,

Department of Cardiology, Faculty of Medicine, Erciyes University, Kayseri, Turkey

Phone: +90 352 437 49 37 Fax: +90 352 437 61 98

E-mail: ahmetcelik39@hotmail.com

Cevrimici Yayın Tarihi/Available Online Date: 10.11.2010

© Telif Hakkı 2010 AVES Yayıncılık Ltd. Şti. - Makale metnine www.anakarder.com web sayfasından ulasılabilir.

©Copyright 2010 by AVES Yayıncılık Ltd. - Available on-line at www.anakarder.com doi:10.5152/akd.2010.180

Hiatus hernia mimicking pericardial calcification

Perikardiyal kalsifikasyonu taklit eden hiatus hernisi

A 85-year-old man was admitted to our department with severe dyspnea on effort. He had no cardiac or pulmonary disease and neither anemia nor cyanosis. Electrocardiography showed normal sinus rhythm. Chest roentgenography revealed a radio-opaque image mimicking pericardial calcification and a dome-shaped air level within the heart silhouette (Fig. 1). There was no evidence of ventricular dysfunction, pericardial tamponade and pericardial calcification on two-dimensional echocardiography examination (Fig. 2, 3).

The diagnosis was a large hiatus hernia with intrathoracic stomach as confirmed by lateral chest X-ray (Fig. 4). Hiatal hernias are common,

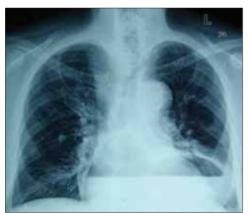

Figure 1. Posterior-anterior chest X-ray view of a large focal airspace process within the heart silhouette

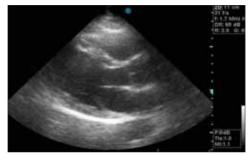

Figure 2. Apparently normal transthoracic echocardiogram - parasternal long-axis view

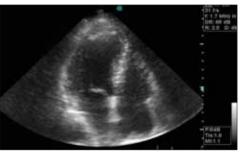

Figure 3. Apparently normal transthoracic echocardiogram - apical 4-chamber view

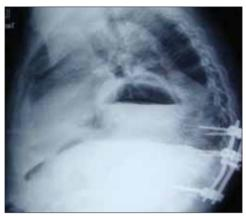

Figure 4. Lateral chest X-ray view of a large focal airspace process in hemithorax

and are usually asymptomatic. Symptoms of hiatal hernia can be vague, including postprandial distress, fullness, dysphagia, nausea, vomiting, reflux and chronic anemia due to mucosal blood loss. Additionally, severe cases may present with respiratory failure in elderly patients. The therapeutic strategy of surgical repair is recommended in elderly patients with hiatus hernia complicated with respiratory impairment.

Ömer Uz, Ejder Kardeşoğlu, Mustafa Aparcı, Ömer Yiğiner, Namık Özmen Department of Cardiology, Gülhane Military Medical School, Haydarpaşa, İstanbul, Turkey

Address for Correspondence/Yazışma Adresi: Dr. Ömer Uz,

Department Cardiology, Gülhane Military Medical School, Haydarpaşa,

İstanbul, Turkey

Phone: +90 216 542 34 65 Fax: +90 216 348 78 80

E-mail: homeruz@yahoo.com

Çevrimiçi Yayın Tarihi/Available Online Date: 10.11.2010

© Telif Hakkı 2010 AVES Yayıncılık Ltd. Şti. - Makale metnine www.anakarder.com web sayfasından ulaşılabilir.

©Copyright 2010 by AVES Yayıncılık Ltd. - Available on-line at www.anakarder.com doi:10.5152/akd.2010.181