Anadolu Kardiyol Derg Editöre Mektuplar 2009; 9: 147-52 Letters to the Editor 151

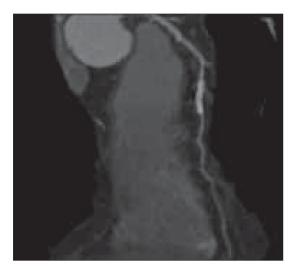

Figure 3. A computed tomography angiography image shows the patent stent in left anterior descending artery

Mehmet Kayrak, Yusuf Alihanoğlu, Hatem Arı, Osman Sönmez, Ahmet Keser¹, Hasan Gök

Department of Cardiology, Faculty of Medicine, University of Selcuk, Konya

¹Department of Cardiology, Konya Vakıf Hospital, Konya, Turkey

References

- Miller TD, Gibbons RJ. Paradoxical heart rate deceleration during exercise: relationship to a mid-right coronary artery stenosis. Chest 1988: 94: 407-08.
- Takeuchi M, Hanada H, Numata T. Is dobutamine induced sinus node deceleration a marker of significant stenosis of the right coronary artery? Chest 1998; 113: 306-11.
- Gündüz R, Payzın S, Kayıkçıoğlu M, Hasdemir C. Sinus node deceleration during exercise stress testing: Bezold-Jarisch reflex versus sinus node ischemia. Anadolu Kardiyol Derg 2004; 4:181-3.
- Attenhofer CH, Pellika PA, McCully RB, Roger VL, Seward JB. Paradoxical sinus deceleration during dobutamine stress echocardiography: description and angiographic correlation. J Am Coll Cardiol 1997; 29: 994-9.
- Hopfenspirger MR, Miller TD, Christian TF, Gibbons RJ. Sinus node deceleration during dobutamine perfusion scintigraphy as a marker of inferior ischemia. Am J Cardiol 1994; 74: 817-19.

Address for Correspondence/Yazışma Adresi: Mehmet Kayrak MD, Selçuk University, Meram Medical Faculty, Department of Cardiology, PK: 42090 Meram, Konya, Turkey

Phone: +90 332 223 63 32 Fax: +90 332 223 61 81 E-mail: mehmetkayrak@yahoo.com

Intraoperative measurement of Qp/Qs ratio may be helpful in determining the strategy for sinus venosus type ASD

İntraoperatif Qp/Qs oranının hesaplanması sinüs venesus tipi ASD'nin kapatılması stratejisinde yardımcı olabilir

Nearly all sinus venosus type atrial septal defect (ASD) cases are associated with partial anomalous pulmonary venous connection (PAPVC). Location of orifice and size of PAPVC are important factors in determining

surgical treatment method. The most commonly used method in surgical repair is ASD closure by using a single patch and leaving the PAPVC orifice in the left atrium. After this treatment an occlusion in vena cava superior may be observed which may require cavoplasty with a second patch (2-4). In this technique particularly if PAPVC drains into vena cava superior at a very high level, two corridors should be formed by placing a patch on yena cava superior through a long posterolateral caval incision. This may lead to systemic pulmonary venous obstructions and supraventricular arrhythmias in early or late postoperative days (2). Furthermore, it was reported that the frequency of supraventricular arrhythmias were increased in patients with low diameter SVC which was expanded before two corridor formation. If PAPVC is too large to be left in the right circulatory system, it can be treated by Warden technique, in which supraventricular arrhythmias are observed less frequently. In two different series, sinus rhythms are reported to be maintained and no pulmonary vein obstruction is observed in patients operated by Warden technique (5).

Our case, is an 18 years old women. Sinus venosus type ASD was determined by transthoracic and transesophageal echocardiographies (TEE) and the shunt ratio $\Omega p/\Omega s$ was 3:1. Sinus venosus type ASD was also confirmed by cardiac catheterization and the calculated $\Omega p/\Omega s$ ratio was 3:2. Pulmonary artery pressure was 50 mmHg. The interdisciplinary consultation decision was surgical closure of the ASD.

Operative technique

Median sternotomy was performed. Surrounding tissues around superior vena cava were dissected up to azvgos vein in order to examine presence of partial anormal pulmonary venosus connection and high PAPVC small-medium size was observed. Qp (02 content of pulmonary vein-02 content of pulmonary artery/oxygen consumption)/Qs (02 content aorta-mixed venous 02 content/ 02 consumption) rate was found as 2.9. Fick principle was used to detect Qp/Qs rate, intraoperatively (1). Qp/Qs ratio was 2.9 before cardiopulmonary bypass (CPB). This values were obtained by echocardiography (3.1), and cardiac catheterization (3.2). Then superior vena cava cannulla was placed into the innominate vein and after bicaval cannulation CPB was initiated. Sinus venosus type ASD was observed. One small-medium sized pulmonary vein draining to vena cava superior closer to innominate vein was observed. This small-medium sized PAPVC was considered to be left in the right circulation system and ASD was closed with pericardial patch. Cardiopulmonary bypass was terminated. Qp/Qs ratio was calculated with switching back to the respiratory measures and FiO2 values prior to surgery by obtaining blood gas samples from appropriate sites, Postoperative Qp/Qs ratio was calculated as 1.1. The patient was discharged on the 4 th postoperative day without any complications.

In conclusion, PAPVC with small-medium size can be left in right circulation system (6). In our case, the encountered small medium size PAPVC was left in the right circulation system. Preoperative Ω p/ Ω s ratios (TEE;3.1, cardiac catheterization:3.2) and intraoperative Ω p/ Ω s ratio (2.9) before the closure of ASD were similar. Intraoperative Ω p/ Ω s ratio after ASD closure (1.1) and postoperative Ω p/ Ω s ratio on TEE (1.2) were low. So the PAPVC was considered to be left in the right circulation.

Mustafa Emmiler, Mehmet Melek*, Cevdet Uğur Koçoğulları, Ahmet Çekirdekçi From Departments of Cardiovascular Surgery and *Cardiology, School of Medicine, University of Afyon Kocatepe, Afyonkarahisar, Turkey

References

- Schuster SR, Gross RE, Colodny AH. Surgical management of anomalous right pulmonary venous drainage to the superior vena cava , associated with superior marginal defect of the atrial septum. Surgery 1962; 51: 805-8.
- Bingöl H, Cingöz F, Demirkılıc U, Yılmaz AT, Tatar H. Eriskin sinüs venozus tip atriyal septal defektlerde kardiyak insizyon ile ritm bozukluğunun ilişkisi. Anadolu Kardiyol Derg 2003; 3: 309-12.
- Warden HE, Gustafson RA, Tarnay TJ, Neal WA. An alternative method for repair of partial anomalous pulmonary venous connection to the superior vena cava. Ann Thorac Surg 1984; 38: 601-5.
- Kyger ER 3 rd, Frazier OH, Cooley DA, Gilette PC, Reul GJ Jr, Sandiford FM, et al. Sinus venosus ASD: early and late results Following closure in 109 patients. Ann Thorac Surg 1978; 25: 44.
- Ömeroğlu SN, Mansuroğlu D, Kırali K, Kayalar N, Mutlu B, Ardal H, et al. Parsiyel pulmoner venöz dönüş anomalisinin cerrahi tedavisi ve geç dönem sonuçları. Türk Göğüs Kalp Damar Cer Derg 2005; 13: 103-6.

Address for Correspondence/Yazışma Adresi: Dr. Mustafa Emmiler University of Afyon Kocatepe School of Medicine Department of Cardiovascular Surgery, Afyonkarahisar, Turkey

Phone: +90 272 229 44 64 Fax: +90 272 213 30 66

E-mail: dremmiler@yahoo.com