Anatol J Cardiol 2020; 24: 62-5 Letters to the Editor 63

dicated that increased CIMT is a strong predictor of future cardiovascular events (2). CIMT is a noninvasive method performed using ultrasound imaging to measure the artery wall thickness (3). CIMT is a marker of subclinical atherosclerosis (asymptomatic organ damage) and should be evaluated in all asymptomatic adults or patients with a moderate risk of cardiovascular disease. Intima-media thickness values >0.9 mm should be considered abnormal (4, 5).

Linear mixed model (LMM) is generally recommended because of its potential to provide more suitable data in terms of temporal changes (6, 7). We agree with you about using LMM instead of the Friedman test because LMM can provide more information for our study.

Ali Elitok, Samim Emet Department of Cardiology, İstanbul Faculty of Medicine, İstanbul University; İstanbul-Turkey

References

- Elitok A, Emet S, Bayramov F, Karaayvaz E, Türker F, Barbaros U, et al. Effect of bariatric surgery on flow-mediated dilation and carotid intima-media thickness in patients with morbid obesity: 1-year follow-up study. Anatol J Cardiol 2020; 23: 218-22.
- Lorenz MW, Markus HS, Bots ML, Rosvall M, Sitzer M. Prediction of clinical cardiovascular events with carotid intima-media thickness: a systematic review and meta-analysis. Circulation 2007; 115: 459-67.
- Polak JF, O'Leary DH. Carotid Intima-Media Thickness as Surrogate for and Predictor of CVD. Glob Heart 2016; 11: 295-312.e3.
- 4. Perk J, De Backer G, Gohlke H, Graham I, Reiner Z, Verschuren M, et al.; European Association for Cardiovascular Prevention & Rehabilitation (EACPR); ESC Committee for Practice Guidelines (CPG). European Guidelines on cardiovascular disease prevention in clinical practice (version 2012). The Fifth Joint Task Force of the European Society of Cardiology and Other Societies on Cardiovascular Disease Prevention in Clinical Practice (constituted by representatives of nine societies and by invited experts). Eur Heart J 2012; 33: 1635-701.
- Simova I. Intima-media thickness: appropriate evaluation and proper measurement. An article from the E-Journal of Cardiology Practice 2015: 13: 21.
- Harrell FE. Regression Modeling Strategies: With Applications to Linear Models, Logistic and Ordinal Regression, and Survival Analysis. 2nd ed. New York: Springer; 2015.
- Hendriksen JM, Geersing GJ, Moons KG, de Groot JA. Diagnostic and prognostic prediction models. J Thromb Haemost 2013; 11 Suppl 1: 129-41.

Address for Correspondence: Dr. Samim Emet,

İstanbul Üniversitesi, İstanbul Tıp Fakültesi, Kardiyoloji Anabilim Dalı, İstanbul-*Türkiye* Phone: +90 212 414 20 00

E-mail: samim03@hotmail.com ©Copyright 2020 by Turkish Society of Cardiology - Available online

at www.anatoljcardiol.com

Response to: Percutaneous closure of a secundum atrial septal defect through femoral approach in an adult patient with interrupted inferior vena cava and azygos continuation

To the Editor,

We appreciated the paper of Alizade et al. (1) entitled "Percutaneous closure of a secundum atrial septal defect through femoral approach in an adult patient with interrupted inferior vena cava (IVC) and azygos continuation".

The authors clearly highlighted that interventional endovascular maneuvers normally coded for vascular access, materials, and technique, must be carefully re-evaluated in the preoperative planning, in case of congenital anomalies involving the systemic venous return to the right atrium.

Congenital anomalies of the deep thoracoabdominal venous system are caused by variations in the development during embryogenesis. Azygos continuation of the IVC, like the case described by the authors, is a very rare venous variant. It is characterized by the absence of the IVC segment between the renal and hepatic veins. Therefore, blood from the IVC segment is drained into the thorax by the azygos vein, while hepatic veins are directly connected to the right atrium (Fig. 1-3) (2). Generally, azygos continuation is clinically silent and is often incidentally recognized during imaging studies done for other clinical purposes.

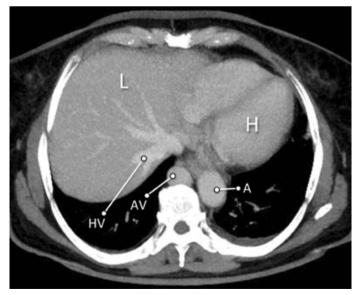

Figure 1. Contrast-enhanced multidetector computed tomography axial (1), coronal (2), and Sagittal (3) multiplanar reconstruction that shows the congenital anomalies azygos continuation of the inferior vena cava, with a dilated azygos vein (AV), normal superior vena cava (SVC), and hepatic vein (HV) of the liver (L) connected directly with the right atrium of the heart (H)

64 Letters to the Editor Anatol J Cardiol 2020; 24: 62-5

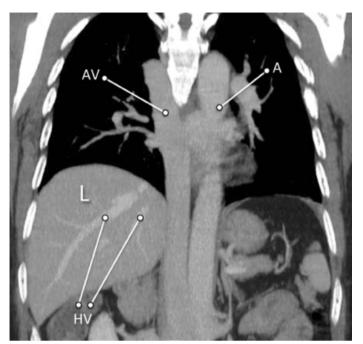

Figure 2. Contrast-enhanced multidetector computed tomography axial (1), coronal (2), and Sagittal (3) multiplanar reconstruction that shows the congenital anomalies azygos continuation of the inferior vena cava, with a dilated azygos vein (AV), normal superior vena cava (SVC), and hepatic vein (HV) of the liver (L) connected directly with the right atrium of the heart (H)

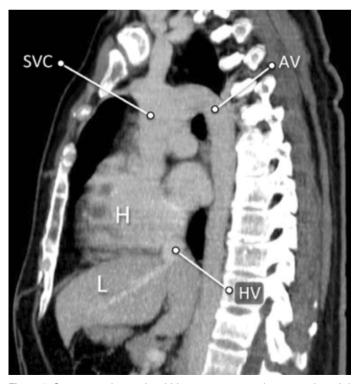

Figure 3. Contrast-enhanced multidetector computed tomography axial (1), coronal (2), and Sagittal (3) multiplanar reconstruction that shows the congenital anomalies azygos continuation of the inferior vena cava, with a dilated azygos vein (AV), normal superior vena cava (SVC), and hepatic vein (HV) of the liver (L) connected directly with the right atrium of the heart (H)

Multidetector computed tomography is the first-line noninvasive diagnostic method for characterizing the vascular anatomy and its anomalies (3). So, any possible venous variant, including azygos continuation, has to be detected in the preoperative setting of conventional thoracoabdominal surgery and percutaneous endovascular venous and cardiac procedures to plan the most suitable therapeutic approach (1-4).

- 🗅 Umberto Geremia Rossi, ᅝ Anna Maria Ierardi¹,
- Maurizio Cariati²

Department of Diagnostic Imaging - Interventional Radiology Unit, Ente Ospedaliero Galliera Hospital Mura Delle Cappuccine; Genova-*Italy*

¹Department of Diagnostic Imaging - Radiology Unit, I.R.C.C.S. Cà Granda Fondation, Maggiore Policlinico Hospital; Milano-*Italy* ²Department of Diagnostic and Therapeutic Advanced Technology -Diagnostic and Interventional Radiology Unit, Azienda Socio Sanitaria Territoriale Santi Paolo and Carlo Hospital; Milano-*Italy*

References

- 1. Alizade E, Karaduman A, Balaban I, Keskin B, Kalkan S. Percutaneous closure of a secundum atrial septal defect through femoral approach in an adult patient with interrupted inferior vena cava and azygos continuation. Anatol J Cardiol 2020; 23: 188-91. [CrossRef]
- Oliveira JD, Martins I. Congenital systemic venous return anomalies to the right atrium review. Insights Imaging 2019; 10: 115. [CrossRef]
- Rossi UG, Rigamonti P, Torcia P, Mauri G, Brunini F, Rossi M, et al. Congenital anomalies of superior vena cava and their implications in central venous catheterization. J Vasc Access 2015; 16: 265-8.
- Vurgun VK, Candemir B, Altın AT, Akyürek Ö. Management of scarrelated atrial flutter in a patient with dextrocardia, inferior vena cava interruption, and azygos continuation. Anatol J Cardiol 2018; 19: 148-9. [CrossRef]

Address for Correspondence: Umberto Geremia Rossi, MD, Department of Diagnostic Imaging-Interventional Radiology Unit, Ente Ospedaliero Galliera Hospital Mura Delle Cappuccine; Genova-Italy

Phone: 00390105634154

E-mail: umberto.rossi@galliera.it

©Copyright 2020 by Turkish Society of Cardiology - Available online

at www.anatoljcardiol.com

DOI:10.14744/AnatolJCardiol.2020.61168

Author's Reply

To the Editor,

We would like to thank the authors for their valuable comments on our case report study (1). Secundum atrial septal defect in patients with interrupted inferior vena cava (IVC) and azygos continuation is a very rare condition. The patient with azygos continuation of the IVC is usually asymptomatic and it is detected incidentally (2, 3). These anomalies are usually detected during computed tomography (CT) angiography taken for other reasons. Also, contrast should be given from the lower and

