"Lovely Heart" on echocardiography: An unusual left ventricular pseudoaneurysm diagnosed incidentally

Ekokardiyografide "Aşk Kalbi": Nadir rastlanan tesadüfen tanı konulan bir sol ventrikül psödoanevrizma olgusu

A-52-year old male patient, with a history of coronary bypass surgery (CABG) operation 2 years ago, was referred to our clinic for routine control. An echocardiography showed anterior segment hypokinesia and an aneurysmal sac communicating to posterolateral basal segment of the left ventricle (LV). LV ejection fraction was found reduced (42% by modified Simpson's method). Interestingly in apical long -axis view the LV had the shape of "lovely heart" (Fig. 1A and Video 1). Short- axis view showed two apex-like appearance (true and false apex) that clearly displayed dyskinesia of the pseudoaneurysm (Fig. 1B, C and Video 2-3). Computed tomography (CT) angiography was performed and showed thrombus formation inside the pseudoaneurysm (Fig. 1D). A 3D reconstruction of cardiac CT angiography allowed better understanding the nature of the pseudoaneurysm (Fig. 1E, F).

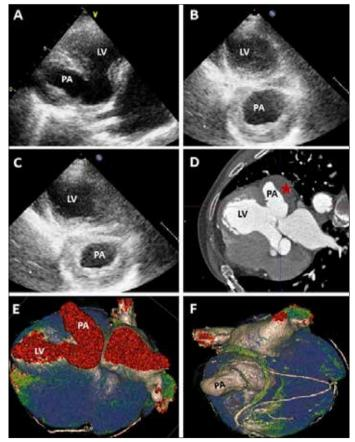

Figure 1. A) Apical long -axis view showing the shape of "lovely heart". B-C) Parasternal short -axis view showing dyskinesia. D) CT Angiography showing thrombus formation in the pseudoaneurysm. E-F) 3D reconstruction of cardiac CT Angiography

CT - computed tomography, LV - left ventricle, PA - pseudoaneurysm Red Star: Thrombus LV pseudoaneurysm should be treated surgically because of high rupture risk. Surgery was recommended to the patient but he declined to undergo surgery and medical follow up was initiated.

Özcan Başaran, Can Yücel Karabay¹, Ahmet Güler¹, Cevat Kırma¹ Clinic of Cardiology, Muğla University Training and Research Hospital, Muğla-*Turkey* 1Clinic of Cardiology, Kartol Koşuyolu Vüksek İbticas Training and

¹Clinic of Cardiology, Kartal Koşuyolu Yüksek İhtisas Training and Research Hospital İstanbul-*Turkey*

Video 1. Parasternal short axis view showing dyskinesia Video 2. Apical long- axis view showing the shape of "lovely heart" Video 3. Modified apical long- axis view showing the shape of "lovely heart"

Address for Correspondence/Yazışma Adresi: Dr. Özcan Başaran Muğla Üniversitesi Eğitim ve Araştırma Hastanesi, Kardiyoloji Kliniği, Muğla-*Türkiye* Phone: +90 252 214 13 26 E-mail: basaran_ozcan@yahoo.com Available Online Date/Çevrimiçi Yayın Tarihi: 23.10.2013

© Telif Hakkı 2013 AVES Yayıncılık Ltd. Şti. - Makale metnine www.anakarder.com web sayfasından ulaşılabilir.

©Copyright 2013 by AVES Yayıncılık Ltd. - Available online at www.anakarder.com doi:10.5152/akd.2013.255

Multimodality imaging of type 4 persistent truncus arteriosus in an adult patient

Yetişkin bir hastada tip 4 kalıcı trunkus arteriyozusun çoklu görüntülenmesi

A 23-year-old woman was referred to our outpatient clinic with dyspnea and palpitation. Physical examination revealed cyanosis, clubbed fingers and jugular venous congestion.

Transthoracic echocardiography showed ventricular septal defect (VSD) and overriding aorta. Two-dimensional transesophageal echocardiography showed VSD, right ventricular hypertrophy (Fig. 1A), aortic regurgitation, dilated coronary sinus (Fig. 1B and Video 1A See corresponding video/movie images at www.anakarder.com) and absence of pulmonary valve (Fig. 1C and Video 1B See corresponding video/movie images at www.anakarder.com). Oblique sagittal multiplanar reconstruction (MPR) computed tomography (CT) confirmed VSD, overriding aorta, right ventricular hypertrophy, persistent left superior vena cava (PLSVC, arrow) and pulmonary atresia (PA) (Fig. 1D). Colored three-dimensional volume rendered CT image demonstrated a large truncus arteriosus (TA) arising from the base of the heart (Fig. 1E) and a very large major aortopulmonary collateral artery (MAPCA) originating from the junction of the ascending aorta and aortic arch then dividing right and left pulmonary artery to supply the vasculature of the lung (Fig. 1F).

The coexistence of PA and VSD varies from simple to complex. In its more complex form the main pulmonary artery is atresia, and some or all of the lung parenchyma is instead supplied by collateral arteries arising from the descending thoracic aorta or its major branches. However, MAPCA was arising from the junction of the ascending aorta and aortic arch in our case. Blood leaving the right ventricle mixes with left ventricular output through the overriding aortic valve, and creates both the pulmonic and systemic circulations. This is similar to type 4 persistent truncus arteriosus. We herein presented a case of tip 4 TA associated with PA, VSD, overriding aorta and PLSVC in an adult patient.