48 Case Reports Anatol J Cardiol 2019; 22: 46-50

- Cush JJ. Unusual toxicities with TNF inhibition: heart failure and drug-induced lupus. Clin Exp Rheumatol 2004; 22 (5 Suppl 35): S141-7.
- Moe KT, Khairunnisa K, Yin NO, Chin-Dusting J, Wong P, Wong MC. Tumor necrosis factor-α-induced nuclear factor-kappaB activation in human cardiomyocytes is mediated by NADPH oxidase. J Physiol Biochem 2014; 70: 769-79.

Address for Correspondence: Mario Sénéchal, MD,

Department of Cardiology, Quebec Heart and Lung Institute, Laval University, 2725, Chemin Sainte-foy G1V4G5 Quebec City,

Québec-*Canada* Phone: 418-656-8711

E-mail: mario.senechal@criucpg.ulaval.ca

©Copyright 2019 by Turkish Society of Cardiology - Available online

at www.anatoljcardiol.com

DOI:10.14744/AnatolJCardiol.2019.67124

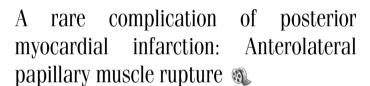

O Ahmet Karaduman, Simail Balaban, Serhan Keskin, Setin Geçmen, Sökhan Kahveci Department of Cardiology, Kartal Koşuyolu Heart Training and Research Hospital; İstanbul-Turkey

Introduction

Papillary muscle rupture is one of the fatal complications of acute myocardial infarction. The incidence of anterolateral papillary muscle (APM) rupture is 6-12 times lower than that of

posteromedial papillary muscle (PPM) rupture. This is because APM has a dual blood supply from left anterior descending aretry (LAD) and left circumflex artery (LCX), whereas the blood supply of PPM is maintained only by the posterior descending artery (1). In case of the presence of a lesion in both LCX and LAD, APM rupture can be seen. We present a case with an example of this pathophysiologic mechanism, which will provide insights into the features of patients with the Acute coronary syndrome (ACS) and APM rupture.

Case Report

A 68-year-old male with no medical history of known coronary artery disease presented to the emergency department with acute chest pain. His blood pressure was 130/70 mm Hq and heart rate 92 bpm. Auscultation of the patient revealed loud S1 and S2, S4 gallop rhythm and no murmur. A 12-lead electrocardiogram showed ST depression on the anterior leads and ST elevation on the posterior leads (Fig. 1). The patient was admitted to the catheter laboratory with the diagnosis of posterior myocardial infarction (MI). Coronary angiogram showed a non-dominant LCX with first obtuse marginal branch (OM1) with complete occlusion of proximal end, a diffuse plaque in LCX after OM1, and LAD with 90% stenosis in the mid portion. Primary percutaneous coronary intervention (PCI) to OM1 and elective PCI to LAD was selected as the best treatment option (Fig. 2a-2c). The 3.0×15-mm drug-eluting stent was implanted into OM1 (Fig. 2d). The patient was admitted to the coronary intensive care unit and was hemodynamically stable. After 12 h, hypotension and tachycardia suddenly developed. Transthoracic echocardiogram (TTE) showed severe mitral regurgitation (MR). Furthermore, transesophageal echocardiogram (TEE) showed a normal thickness of the mitral valve and a flail

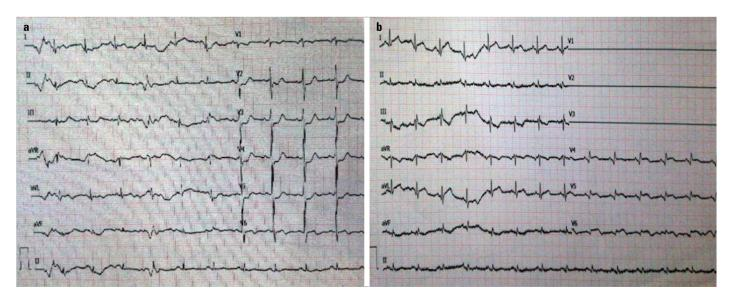

Figure 1. (a) 12-lead electrocardiogram shows ST-segment depression in anterior leads. (b) Posterior electrocardiogram shows ST-segment elevation in posterior leads

Anatol J Cardiol 2019; 22: 46-50 Case Reports 49

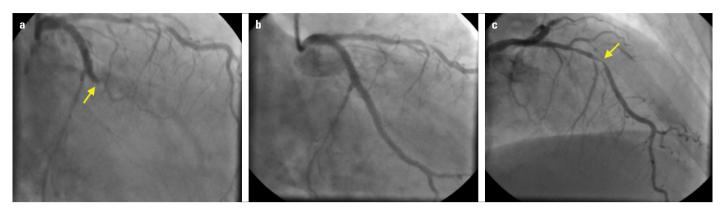

Figure 2. (a) Coronary angiography shows totally occluded obtus marginalis 1 branch of left circumflex artery (arrow). (b) Image after successful percutaneous coronary intervention to occluded obtus marginalis 1 artery. (c) Arrow shows lesion in the mid portion of left anterior descending artery

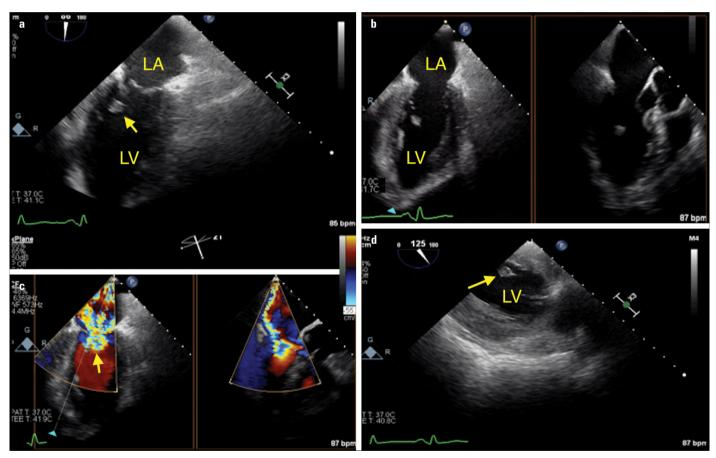

Figure 3. (a) Midesophageal bicommissural view shows flail anterior mitral leaflet. (b) Midesophageal bicommissural X-plane image shows ruptured anterolateral papillary muscle. (c) Color Doppler imaging with transesophageal echocardiography shows severe mitral regurgitation. (d) Transgastric 125 degrees view shows ruptured anterolateral papillary muscle

anterior leaflet not coapting with the posterior leaflet. (Fig. 3a-3c, Video 1-3). TEE showed an echodensity in the left ventricle, suggesting a partially ruptured APM (Fig. 3b-3d, Video 4, 5). TEE images were obtained using a Philips X7-2 ultrasound transducer probe (Philips Healthcare, Inc., Andover, MA, USA). Mitral valve replacement (MVR) with a St. Jude mechanical valve and concomitant coronary artery bypass grafting of LAD was performed (Fig. 4). The hemodynamic parameters of the patient improved postoperatively.

Discussion

ACS may cause several serious complications, including papillary muscle rupture. Papillary muscle rupture is responsible for approximately 5% of death after MI (2). Papillary muscle rupture occurs most frequently within 2-7 days after MI (3). Interestingly, in our patient, this clinical scenario occurred within the first 24 h. Usually, while APM has a single head, PPM has two or more heads. APM rupture, which is usually a complete rupture, leads to

50 Case Reports Anatol J Cardiol 2019; 22: 46-50

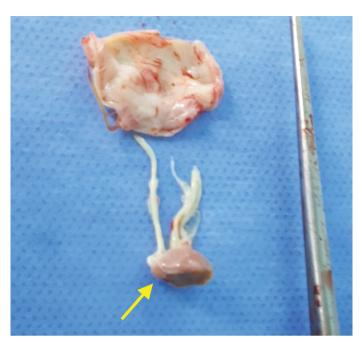

Figure 4. Surgical material shows excised mitral valve with ruptured anterolateral papillary muscle

more serious and fatal complications compared with PPM rupture (4). APM rupture is usually associated with anterolateral MI, rarely seen with posterior MI (5). The exact diagnosis of papillary muscle rupture may be difficult to establish using TTE because the ruptured head may not prolapse into the left atrium; TEE is a more sensitive and useful tool for the diagnosis (6). Without surgical repair, approximately 90% of patients with papillary muscle rupture die within 1 week (7). In some cases, reparation of the valve has been reported; however, weakness and friability of tissues makes repair difficult (8). Most cases are best served with MVR (9). In our patient, hemodynamic deterioration after ACS led to a suspicion of mechanical complications and successful use of imaging modalities led to an early diagnosis and treatment. It is important to increase awareness regarding clinical benefits of using imaging modalities in the management of such cases; our patient is a good example of a successful clinical approach for the mangement of papillary muscle rupture.

Conclusion

ACS may cause several serious complications such as papillary muscle rupture; thus may further lead to significant hemodynamic deterioration. PPM rupture is a common finding; however, APM rupture is rarely seen. With the development of primary PCI, these complications have significantly diminished. However, clinicians should exercise caution in the management of patients who are hemodynamically unstable after acute MI. Imaging is the main tool for detecting any mechanical complication after acute MI. We presented characteristic imaging findings with echocardiography to provide a good coverage of this rare complication (APM rupture) and reported the clinical benefits of the imaging modalities.

Informed consent: Written informed consent was obtained from the patient for publication of the case report and the accompanying videos and images.

Video 1. Midesophageal bicommissural view shows flail anterior mitral leaflet and ruptured anterolateral papillary muscle

Video 2. Color Doppler imaging shows posterior egsantric severe mitral regurgitation

Video 3. 3D imaging shows prolapsus of the anterior mitral leaflet and coaptation defect

Video 4. Midesophageal bicommissural X-plane image shows ruptured anterolateral papillary muscle

Video 5. Transgastric 125 degrees view shows ruptured anterolateral papillary muscle

References

- Voci P, Bilotta F, Caretta Q, Mercanti C, Marino B. Papillary muscle perfusion pattern. A hypothesis for ischemic papillary muscle dysfunction. Circulation 1995; 91: 1714-8. [CrossRef]
- Nishimura RA, Schaff HV, Shub C, Gersh BJ, Edwards WD, Tajik AJ. Papillary muscle rupture complicating acute myocardial infarction: analysis of 17 patients. Am J Cardiol 1983; 51: 373-7. [CrossRef]
- Lavie CJ, Gersh BJ. Mechanical and electrical complications of acute myocardial infarction. Mayo Clin Proc1990; 65: 709-30.
- Kishon Y, Oh JK, Schaff HV, Mullany CJ, Tajik AJ, Gersh BJ. Mitral valve operation in postinfarction rupture of a papillary muscle: immediate results and long-term follow-up of 22 patients. Mayo Clin Proc 1992; 67: 1023-30. [CrossRef]
- Tavakoli R, Weber A, Vogt P, Brunner HP, Pretre R, Turina M. Surgical management of acute mitral valve regurgitation due to postinfarction papillary muscle rupture. J Heart Valve Dis 2002; 11: 20-5
- Moursi MH, Bhatnagar SK, Vilacosta I, San Roman JA, Espinal MA, Nanda NC. Transesophageal echocardiographic assessment of papillary muscle rupture. Circulation 1996; 94: 1003-9. [CrossRef]
- Nishimura RA, Gersh BJ, Schaff HV. The case for an aggressive surgical approach to papillary muscle rupture following myocardial infarction: "From paradise lost to paradise regained". Heart 2000; 83: 611-3. [CrossRef]
- Bilge M, Alemdar R, Ali S, Saatcı Yaşar A. Percutaneous mitral valve repair with the MitraClip system in a patient with subacute severe mitral regurgitation caused by papillary muscle rupture. Anadolu Kardiyol Derg 2014; 14: 475-6. [CrossRef]
- Adicoff A, Alexander CS, Ferguson JN, Kelly WD. Surgical repair of ruptured papillary muscle complicating posterior myocardial infarction. Am J Cardiol 1963; 11: 246-52. [CrossRef]

Address for Correspondence: Dr. Ahmet Karaduman,

Kartal Koşuyolu Yüksek İhtisas Eğitim ve Araştırma Hastanesi, Kardiyoloji Kliniği, Denizer Cad.

Cevizli Kavşağı No: 2 Kartal,

İstanbul-Türkiye

Phone: +90 216 500 15 00

E-mail: ahmetkaraduman91@gmail.com

©Copyright 2019 by Turkish Society of Cardiology - Available online

at www.anatolicardiol.com

DOI:10.14744/AnatolJCardiol.2019.26512

