Anadolu Kardiyol Derg E-sayfa Özgün Görüntüler **E-47** 2013; 13: X E-page Original Images **E-47**

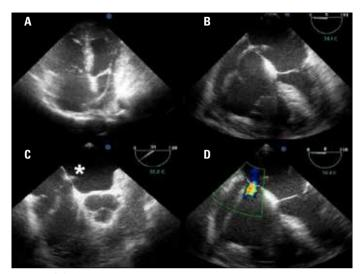

Figure 2. (A) The route of ventricular electrode from the right atrium to the left ventricle on TTE; (B) Ventricular lead passes ASD and reaches to the left atrium on TEE, four chamber view; (C) Ventricular electrode passes ASD (asterisk) on TEE, short-axis view of the aortic valve; (D) Transition from ASD by color Doppler and the position of the electrode

ASD - atrial septal defect, TEE - transesophageal echocardiography

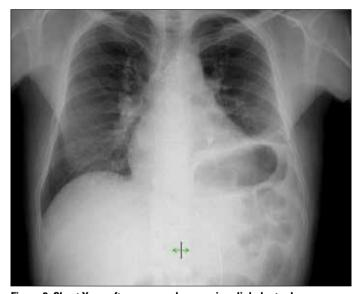

Figure 3. Chest X ray after surgery shows epicardial electrode

ventricular electrode reached to the left atrium via ASD (Fig. 2B-D, Video 2. See corresponding video/movie images at www.anakarder.com). Subsequently, the electrode passed the mitral valve posterior leaflet and reached the left ventricular lateral wall (Video 3. See corresponding video/movie images at www.anakarder.com). Neither vegetation nor thrombus was detected around the electrode. The patient was referred to the cardiac surgery and surgical removal of the malpositioned electrode, closure of the ASD, repair of the damaged mitral valve and implantation of abdominal pacemaker with epicardial electrode were performed (Fig. 3). His further clinical course was uneventful.

Uğur Nadir Karakulak, Sercan Okutucu¹, Kudret Aytemir Department of Cardiology, Faculty of Medicine, Hacettepe University, Ankara-*Turkey*

¹Clinic of Cardiology, Karabük State Hospital, Karabük-*Turkey*

Video 1. The route of malpositioned electrode on TTE

TTE - transthoracic echocardiography

Video 2, 3. Ventricular electrode passes ASD and mitral valve on TEE ASD - atrial septal defect, TEE - transesophageal echocardiography

Address for Correspondence/Yazısma Adresi: Dr. Uğur Nadir Karakulak,

Hacettepe Üniversitesi Tıp Fakültesi, Kardiyoloji Anabilim Dalı, Ankara-*Türkiye* Phone: +90 312 305 30 77

E-mail: ukarakulak@gmail.com

Available Online Date/Çevrimiçi Yayın Tarihi: 25.11.2013

© Telif Hakkı 2013 AVES Yayıncılık Ltd. Şti. - Makale metnine www.anakarder.com web sayfasından ulasılabilir.

© Copyright 2013 by AVES Yayıncılık Ltd. - Available online at www.anakarder.com doi:10.5152/akd.2013.4812

Bivalvular calcification in a 9-year-old child presenting with syncope



Senkop ile başvuran 9 yaşındaki hastada bivalvüler kalsifikasyon

A 9-year-old girl was admitted to our outpatient with complaints of syncope following exertion. The patient had a history of six glaucoma surgeries. Echocardiography identified a thick anterior mitral valve leaflet with hyperechogenicity. A diastolic gradient with a maximum of 10 mm Hg and an average of 4.6 mm Hg was measured between the left atrium-left ventricle, which demonstrated restricted movement (Video 1. See corresponding video/movie images at www.anakarder.com). In the parasternal short-axis cross-section, aortic valve cusps were observed as being thick and hyperechogenic with restricted movement (Video 2. See corresponding video/movie images at www.anakarder. com). A thick, calcific, hyperechogenic abnormal chord structure was observed on the outflow tract of the left ventricle, extending to the outflow tract of the mitral posterolateral leaflet chord. Color Doppler examination revealed turbulent aortic flow. With CW Doppler, a systolic gradient of a maximum of 123 mm Hg, with average of 67 mm Hg, was identified between the left ventricle and aorta. It was observed that the mitral valve anterior leaflet, the aortic annulus, and the endo-

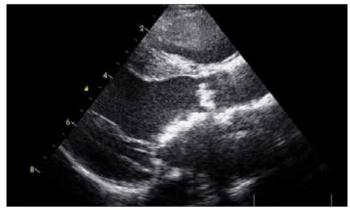

Figure 1. In the parasternal long axis cross-section, anterior mitral valve leaflet, the aortic annulus, and the endocardium layer were thick and hyperechogenic

cardium layer were thick and hyperechogenic (Fig. 1). Widespread calcification was suspected in all of these symptoms. During thoracic CT, calcification was identified in the aorta, the mitral valve, and the ascending aorta. The hemogram, and tests performed to assess the etiology, liver enzymes, the calcium, phosphorus, parathyroid, hormone and D vitamin levels, the urine Ca++/creatinine ratio, and the total lipid profile for atherosclerosis were determined to be normal. Upon the identification of high positivity for only anti-nuclear antibodies among different rheumatologic parameters, the double-stranded DNA test for systemic lupus erythematosus was studied, along with the full rheumatologic panel. However, the results were found to be negative. In the bone marrow evaluation performed to exclude Type 3c Gaucher disease, glucosylceramidase enzyme levels were identified to be normal. For this patient, with a history of syncope and severe aortic stenosis, the decision was made to perform surgery with a pre-diagnosis of idiopathic infantile arterial calcification. Aortic valve replacement (Konno-17 mm), anteroseptal aortic root and posterior annulus enlargement (Manougian technique), and ascending aorta replacement (with pericardial patch) were performed. Pathology was compatible with idiopathic infantile arterial calcification. No interventions were performed on the patient's mitral valve. The patient's out-patient control visits are currently ongoing.

Bülent Koca, Funda Öztunç¹, Sertaç Çiçek², Ayşe Güler Eroğlu¹, Resmiye Beşikçi³

Department of Pediatric Cardiology, Faculty of Medicine, Harran University, Şanlıurfa-*Turkey*

¹Department of Pediatric Cardiology, Cerrahpaşa Faculty of Medicine, İstanbul University, İstanbul-*Turkey*

²Clinic of Cardiovascular Surgery and ³Pediatric Cardiology, Anadolu Health Center, Kocaeli-*Turkey*

Video 1. Apical 4-chamber cross-section identified a thick anterior mitral valve leaflet with hyperechogenicity

Video 2. In the parasternal short axis cross-section, aortic valve cusps were observed as being thick and hyperechogenic

Address for Correspondence/Yazışma Adresi: Dr. Bülent Koca

Harran Üniversitesi Tıp Fakültesi, Çocuk Kardiyoloji Bilim Dalı, Yenişehir, 63000,

Şanlıurfa-*Türkiye*

Phone: +90 414 318 30 27 E-mail: bkoca78@yahoo.com

Available Online Date/Cevrimici Yavın Tarihi: 25.11.2013

© Telif Hakkı 2013 AVES Yayıncılık Ltd. Şti. - Makale metnine www.anakarder.com web sayfasından ulaşılabilir.

© Copyright 2013 by AVES Yayıncılık Ltd. - Available online at www.anakarder.com doi:10.5152/akd.2013.4848