Relation between fragmented QRS and collateral circulation in patients with chronic total occlusion without prior myocardial infarction

Miyokart enfarktüsü gecirmemis kronik total oklüzyonlu hastalarda fragmente ORS ve koroner kollateral akım arasındaki iliski

Hasan Kadı, Köksal Ceyhan, Fatih Koç, Ataç Çelik, Orhan Önalan

Department of Cardiology, Faculty of Medicine, Gaziosmanpasa University, Tokat-Turkey

Abstract

Objective: It has been shown that the fragmented QRS (fQRS) on electrocardiogram (ECG) signifies regional myocardial scar in patients with non-Q-wave myocardial infarction (MI). We hypothesized that presence of fQRS on ECG may be related with poorly-grown collateral coronary circulation (CCC) in patients with chronic total coronary occlusion (CTO) without prior MI.

Methods: This retrospective observational study is included 56 patients (mean age 61.73±7.96 years; 67.9% men) with CTO in one of the major coronary arteries. Collateral circulation was graded according to Rentrop's classification. The fQRS was defined as the presence of an additional R wave or notching of R or S wave or the presence of fragmentation in two contiguous ECG leads corresponding to a major coronary artery territory. Patients with pathological Q-wave or history of MI, typical bundle brunch blocks (BBB) and incomplete right BBB were excluded from study. Statistical analysis was performed using Chi-square test, Student's t-test and logistic regression analysis.

Results: Fifteen patients had Rentrop grade 1, 15 patients had grade 2 and 26 patients had grade 3 CCC. Five (19%) of the patients who have grade 3 CCC, seven (47%) of the patients who had grade 2 CCC, ten (67%) of the patients who had grade 1 CCC had fQRS (p=0.002). Logistic regression analysis showed high predictive value of the presence of fQRS for Rentrop 1 CCC (OR=8.4, 95% Cl 1.97-35.7; p=0.004).

Conclusion: Results of our study may implicate the presence of fQRS on electrocardiogram as a predictor of a poorly grown CCC in patients with chronic total occlusion without prior MI. (Anadolu Kardiyol Derg 2011; 11: 300-4)

Key words: Fragmented QRS, coronary collateral circulation, chronic total occlusion, logistic regression analysis

ÖZET

Amaç: Yapılan çalışmalarda, elektrokardiyogramdaki (EKG) fragmente QRS'in (fQRS) Q dalgasız miyokart enfarktüslü (Mİ) hastalarda bölgesel miyokardiyal skarı gösterdiği bildirilmiştir. Koroner arter hastalığı olan hastalarda, koroner kollateral dolaşımın enfarktüs veya iskemiyi önleyebileceği birçok çalışmada gösterilmiştir. Biz bu çalışmada; EKG'deki fQRS varlığının, daha önce Mİ geçirmemiş kronik total oklüzyonlu hastalarda kollateral gelişim ile ilişkisini göstermeyi amaçladık.

Yöntemler: Geriye dönük gözlemsel çalışmamızda, çalışma grubumuz; bir majör koroner arteri tam tıkalı olan 56 hastadan oluşmaktadır (ortalama yaş 61.73±7.96 yıl; %67 erkek). Kollateral dolaşım derecelendirilmesi Rentrop sınıflamasına göre yapıldı. Fragmente QRS; majör koroner arter bölgesine uyan, birbirine bitişik en az iki derivasyonda ikinci bir R dalgasının (R') varlığı, R ya da S dalgasının çentikleşmesi ya da R dalgasının fragmentasyonu (birden fazla R') olarak tarif edildi. Miyokart enfarktüsü hikayesi, EKG'de patolojik Q dalgası veya tipik dal bloğu ya da inkomplet sağ dal bloğu olan hastalar çalışmadan dışlandı. İstatistiksel analiz Ki-kare testi, Student t-testi ve lojistik regresyon analiz ile yapıldı.

Bulgular: Çalışma grubundaki 56 hastanın 22'si (%39) EKG'de fQRS'e sahipti. Hastaların 15'i (%27) Rentrop 1, 15'i (%27) Rentrop 2 ve 26'sı (%46) Rentrop 3 kollateral dolasıma sahipti. Rentrop 3 kollateral dolasıma sahip hastaların 5'i (%19), Rentrop 2 kollateral dolasıma sahip olanların 7'si (%47), Rentrop 1 kollateral akıma sahip olanların 10'u (%67) EKG'de fQRS'e sahipti (p=0.002). Lojistik regresyon analizlerinde Rentrop 1 kollateral dolaşım için fQRS'in prediktif değeri yüksek bulundu (OR=8.4, %95 GA 1.97-35.7, p=0.004).

Address for Correspondence/Yazışma Adresi: Dr. Hasan Kadı, Department of Cardiology, Faculty of Medicine, Gaziosmanpaşa University, Tokat-Turkey Phone: +90 356 212 95 00 Fax: +90 356 212 95 27 E-mail: drhkadi@hotmail.com

Accepted Date/Kabul Tarihi: 22.10.2010 Available Online Date/Çevrimiçi Yayın Tarihi: 05.05.2011

© Telif Hakkı 2011 AVES Yayıncılık Ltd. Şti. - Makale metnine www.anakarder.com web sayfasından ulaşılabilir. © Copyright 2011 by AVES Yayıncılık Ltd. - Available on-line at www.anakarder.com

doi:10.5152/akd.2011.079

Sonuç: Çalışmamızın sonuçları Mİ'ne sahip olmayan kronik total oklüzyonlu hastalarda, EKG'de fQRS varlığının iyi gelişmemiş kollateral dolaşımın bir prediktörü olabileceğini düşündürmektedir. (*Anadolu Kardiyol Derg 2011; 11: 300-4*)

Anahtar kelimeler: Fragmente QRS, koroner kollateral dolaşım, kronik total oklüzyon, lojistik regresyon analizi

Introduction

The evidence of prior transmural myocardial infarction (MI) is the pathological Q-waves on standard 12-lead ECG (1). There is no established electrocardiographic (ECG) sign for a prior MI in the absence of pathological Q-wave on ECG. Recently, it has been shown that the fragmented QRS (fQRS) on ECG signifies regional myocardial scar in patients with non-Q-wave MI (2). Consistent with this, the presence of fQRS on 12- lead ECG was shown to be associated with all cause mortality and recurrent cardiac events (3). In addition, the fQRS was associated with arrhythmic events in patients with nonischemic cardiomyopathy (4), Brugada syndrome (5).

There are numerous interconnecting collateral vessels between major coronary arteries in normal human hearts (6). Coronary collateral channels are not visible in patients with normal or mild coronary artery disease. However, they may become visible when a major coronary artery is occluded (7). Coronary collateral circulation has been recognized for a long time as an alternative source of blood supply to distal aspect of occluded coronary artery. A well-grown coronary collateral circulation may prevent development of transmural MI (8), chest pain and ECG sign of ischemia during a brief period of coronary occlusion in patients undergoing percutaneous coronary angioplasty, in patients with coronary artery disease (9) and even in entirely normal hearts (10).

We hypothesized that fQRS on ECG may be related with poorly developed collateral circulation in patients without prior MI.

Methods

Study design

Retrospective observational study.

Patients

Study group patients were retrospectively selected from a total of 2200 patients who underwent coronary angiography at our center between January 2008 and February 2010. Patients with a totally occluded major coronary artery were included. Following exclusion criteria were applied:

- 1. >1 occluded major coronary arteries
- 2. Distal vessel occlusions
- 3. History of previous MI
- Pathological Q wave on ECG (≥ 0.04 seconds in duration and than 1/4 of the following R wave in voltage)
- 5. Hypertrophic or dilate cardiomyopathy
- 6. History of coronary artery surgery or percutaneous coronary intervention
- Typical left bundle block or right bundle block on ECG (QRS duration>120 ms) and incomplete right bundle block (QRS

duration <120 ms and RSR' patterns in V1- two precordial leads).

Coronary angiography and coronary collateral scoring

Coronary angiography was performed using Judkins technique. Evaluation of angiographies and collateral scoring was performed by two experienced cardiologists who were blinded to the study. Collateral circulation was graded according to Rentrop's classification (11): grade 0-no visible collaterals, grade 1-filling of side branch via collateral vessels without visible epicardial coronary artery, grade 2-incomplete filling of epicardial coronary artery, and grade 3-complete filling of epicardial coronary artery.

ECG criteria for fQRS

The fQRS was defined as the presence of an additional R wave (R') or notching of R or S wave or the presence of fragmentation (more than one R') in 2 contiguous leads corresponding to a major coronary artery territory. All ECGs were analyzed by two independent cardiologists blinded to study. There was 99.9% concordance for ECG sign of fQRS.

Study protocol was approved by ethics committee.

Statistical analyses

SPSS for Windows software was used for statistical analysis (SPSS Inc. Chicago, Illinois, USA). Categorical data are described as frequency and percentage. Continuous data are presented as mean±SD. We used Chi-square test, to test for differences in categorical factors between fQRS and non fQRS patients. Continuous variables were compared using unpaired Student's t-test. A p value <0.05 was considered statistically significant. Logistic regression analysis was performed to test whether presence of fQRS (dependent variable) predicts to Rentrop grades (independent variables).

Results

Of the 2200 consecutive patients who underwent coronary angiography at our institution, 154 had total occlusion of a single coronary vessel. Ninety-eight patients were excluded for the following reasons: 1) history of myocardial infarction or pathological Q wave on ECG (90 patients), 2) presence of typical bundle branch block (4 patients) and 3) presence of incomplete right bundle branch block (4 patients). The remaining 56 patients formed the study group (mean age 61.7 ± 7.9 ; 68% man). All patients had a positive exercise stress test for myocardial ischemia. Twenty-two patients had fQRS on ECG.

The prevalence of various demographic, clinical and angiographic characteristics of the patients is summarized in Table 1. There was no significant difference in baseline characteristics of the patients with and without fQRS.

All patients had coronary collateral circulation with different degrees and none of them had Rentrop grade 0. Fifteen (27%) patients had Rentrop grade 1, 15 (27%) patients had grade 2 and 26 (46%) patients had grade 3 collateral circulation. Of 26 patients with grade 3 collateral circulation, 5 patients (19%) had fQRS on ECG. Of 15 patients with grade 2 collateral circulation, 7 patients (47%) had fQRS on ECG. Of 15 patients with grade 1 collateral circulation, 10 patients (67%) had fQRS on ECG (p=0.002) (Table 2). Example of ECG - a patient who had grade 3 collateral circulation and LAD occlusion, is shown in Figure 1, while example of ECG of a patient who had grade 1 collateral circulation and RCA occlusion, is shown in Figure 2. Logistic regression analysis demonstrated that fragmented QRS is a significant predictor of CCC (odds ratio= 8.4; 95% CI 1.97-35.7; p=0.004) (Table 3).

Discussion

The principal finding of our study is that fQRS on standard 12-lead ECG was related with coronary collateral circulation in patients with chronic total occluded coronary artery and no history of previous MI.

The sensitivity, specificity and negative predictive value of fQRS for myocardial scar were reported to be 86%, 89% and 96% respectively (2). Fragmentation of the QRS complex has been explained by inhomogeneous activation of the myocardium due to myocardial scar or ischemia (12). Infarct size is inversely related with collateral circulation and directly related with the occlusion time (13). However, if patients had well-grown collateral circulation (collateral index >25%), occlusion time may not predict infarct size (14). There may be no infracted myocardium within the occluded artery territory in about half of patients with chronic total occlusion. These patients may remain completely asymptomatic (15). It has been reported that in patients with chronic total occlusion and no history of prior MI, presence of Rentrop grade 3 collateral flow prevents resting segmental wall motion abnormalities and perfusion defects as compared to Rentrop grade 1 and 2 (16). Also in another study, it has been shown that presence of collateral circulation may reduce the severity of ischemia during brief occlusion period in patients with isolated proximal LAD stenosis (17). Wustmann et al. (10) showed that coronary collateral circulation may prevent occurrence of sign of myocardial ischemia during brief coronary occlusion approximately in a fourth of normal human hearts. These data indicate that a well-grown and functioning coronary collateral circulation may prevent myocardial ischemia and MI in patients with total coronary occlusion. Because, only source of blood supply to the distal aspect of total occluded coronary artery is collateral circulation.

In our study, 5 (19%) patients who had Rentrop grade 3 collateral circulation had fQRS on ECG. However, 7 (47%) patients who had Rentrop grade 2, and 10 (67%) who had Rentrop grade

Table 1. Baseline	characteristics	of patients	according	to with	and
without fragmente	d QRS	-	_		

Variables	fQRS (-)	fQRS (+)	р*			
Age, years	60.3±7.8	63.9±7.9	0.103			
Gender, male, n (%)	25 (73)	13 (55)	0.263			
Hypertension, n (%)	22 (65)	12 (54)	0.451			
Hyperlipidemia, n (%)	19 (56)	14 (64)	0.568			
Diabetes mellitus, n (%)	7 (21)	7 (32)	0.348			
Smoking, n (%)	16 (47)	8 (36)	0.434			
BMI, kg/m ²	28±4.3	27±4	0.496			
Data are presented as mean±standard deviation and numbers/percentages						

*unpaired Student-t test and Chi-square test BMI - body mass index, fQRS - fragmented QRS

Table 2. Incidence of fORS in patients with Grade 1, Grade 2, and Grade 3 collateral circulation

Variables	fQRS(-)	fQRS(+)			
Grade 1 CCC, n (%)	5 (33)	10 (67)			
Grade 2 CCC, n (%)	8 (53)	7 (47)			
Grade 3 CCC, n (%)	21 (81)	5 (19)			
Total, n (%)	34 (61)	22 (39)			
Data are presented as numbers/percentages					

Chi-square test: Pearson Chi-square test= 9.442, p=0.002

CCC - coronary collateral circulation, fQRS - fragmented QRS

Table 3. Univariate logistic	regression	analysis	for t	the	presence	of
fQRS according to Rentrop g	rades	-			-	

	В	Wald	odds ratio	95% CI	р		
Grade 3 CCC		8.556	1	-	-		
Grade 2 CCC	1.302	3.286	3.7	0.9-15.01	0.07		
Grade 1 CCC	2.128	8.271	8.4	1.97-35.7	0.004		
$\label{eq:CCC-coronary-collateral} \text{CCC-coronary-collateral-circulation, CI-confidence-interval, fQRS-fragmented-QRS}$							

1 collateral circulation had fQRS on ECG. Logistic regression analysis showed that, patients with occluded major coronary artery and fQRS on ECG 8.4 times more likely to have grade1 collateral circulation.

This data may implicate that, a poorly grown collateral circulation may not protect against ischemia and probably occurrence of microinfarcts in the area at risk in patients with chronic total occlusion. Thus, poorly-grown collateral circulation may be responsible for depolarization abnormalities in these patients. Finally, in patients with poorly grown collateral circulation fQRS may present on ECG . Also it may be implicated that a well-grown collateral circulation prevents ischemia and micro infarctions in the area at risk. Myocardial scar in total occluded coronary artery territory can be shown by single photon emission computed tomography (SPECT) and cardiac magnetic resonance imaging. However, these imaging techniques are costly and also time consuming. Presence of fQRS on ECG may be used for prediction of myocardial scar and on another hand collateral circulation.

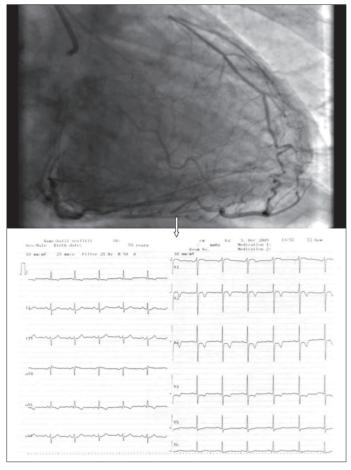

Figure 1. Example of grade 3 collateral circulation is shown in top panel (coronary angiography view during right coronary artery injection). Example of ECG of the same patient in top panel is shown in bottom panel; note, there are no pathological Q-waves or fQRS in anterior leads (V1-V6)

ECG - electrocardiogram

Study limitations

Several limitations should be considered. This study is subject to the limitations inherent to a retrospective study. A second limitation of the study is the small sample size. Because of, our study is consisting of selected cases. Finally, absence of qualitative measure of myocardial scar such as myocardial SPECT and cardiac magnetic resonance imaging is the another limitation. Further studies with larger numbers and qualitative measure of myocardial scar are needed to better clarify this issue. We used to univariate logistic regression analysis and does not include in the model for potential confounding variables. This is another potential limitation. Further studies, with larger number of patients and use of multivariable logistic regression analyses to confirm the independent of other confounding variables predictive value of fQRS are needed.

Conclusion

Results of our study indicate that the presence of fQRS on ECG is predictor of a poorly grown coronary collateral circulation in

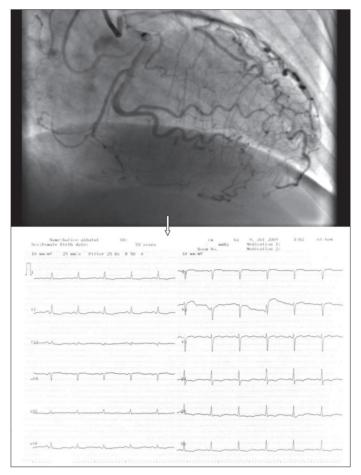

Figure 2. Example of grade 1 collateral circulation is shown in top panel (coronary angiography view during left coronary artery injection). Example of ECG of patient in top panel is shown in bottom panel; there are fQRS in inferior leads (D2-D3-aVF) ECG - electrocardiogram

patients with chronic total coronary occlusion and no history of prior MI. Fragmented QRS in these patients may be related with ischemia and/or micro infarcts within occluded vessel territory.

Conflict of interest: None declared.

References

- Roberts R, Pratt CM, Alexander RW. Pathophysiology, recognition and treatment of acute myocardial infarction and its complications. In; Schlant RC, Alexander RW, editors. Hurst's the Heart, Arteries and Veins. New York: McGraw-Hill; 1994. p. 1107-84.
- Das MK, Khan B, Jacob S, Kumar A, Mahenthiran J. Significance of a fragmented QRS complex versus a Q wave in patients with coronary artery disease. Circulation 2006; 113: 2495-501.
- Das MK, Saha C, El Masry H, Peng J, Dandamudi G, Mahenthiran J, et al. Fragmented QRS on a 12-lead ECG: a predictor of mortality and cardiac events in patients with coronary artery disease. Heart Rhythm 2007; 4: 1385-92.
- Michael M, Das M. Fragmented QRS (fQRS) on 12-lead ECG is a predictor of arrhythmic events and mortality in patients with dilated cardiomyopathy. Heart Rhythm 2006;3 :S103.

- Morita H, Kusano KF, Miura D, Nagase S, Nakamura K, Morita ST, et al. Fragmented QRS as a marker of conduction abnormality and a predictor of prognosis of Brugada syndrome. Circulation 2008; 118: 1697-704.
- 6. Levin DC. Pathways and functional significance of the coronary collateral circulation. Circulation 1974; 50: 831-7.
- Elayda MA, Mather VS, Hall RJ, Massumi GA, Garcia E, de Castro CM. Collateral circulation in coronary artery disease. Am J Cardiol 1985; 55: 58-60.
- Pohl T, Seiler C, Billinger M, Herren E, Wustmann K, Mehta H, et al. Frequency distribution of collateral flow and factors influencing collateral channel development. Functional collateral channel measurement in 450 patients with coronary artery disease. J Am Coll Cardiol 2001; 38: 1872-8.
- Reimer KA, Ideker RE, Jennings RB. Effect of coronary occlusion site on ischemic bed size and collateral blood flow in dogs. Cardiovasc Res 1981; 15: 668-74.
- Wustmann K, Zbinden S, Windecker S, Meier B, Seiler C. Is there functional collateral flow during vascular occlusion in angiographically normal coronary arteries? Circulation 2003; 107: 2213-20.
- Rentrop KP, Cohen M, Blanke H, Phillips RA. Changes in collateral channel filling immediately after controlled coronary artery occlusion by an angioplasty balloon in human subjects. J Am Coll Cardiol 1985; 5: 587-92.

- Anderson WD, Wagner NB, Lee KL, White RD, Yuschak J, Behar VS, et al. Evaluation of a QRS scoring system for estimating myocardial infarct size. VI: Identification of screening criteria for non-acute myocardial infarcts. Am J Cardiol 1988; 61: 729-33.
- Flameng W, Schwarz F, Hehrlein FW. Intraoperative evaluation of the functional significance of coronary collateral vessels in patients with coronary artery disease. Am J Cardiol 1978; 42: 187-92.
- Lee CW, Park SW, Cho GY, Hong MK, Kim JJ, Kang DH, et al. Pressure-derived fractional collateral blood flow: a primary determinant of left ventricular recovery after reperfused acute myocardial infarction. J Am Coll Cardiol 2000; 35: 949-55.
- 15. Seiler C. The human coronary collateral circulation. Heart 2003; 89: 1352-7.
- Aboul-Enein F, Kar S, Hayes SW, Sciammarella M, Abidov A, Makkar R, et al. Influence of angiographic collateral circulation on myocardial perfusion in patients with chronic total occlusion of a single coronary artery and no prior myocardial infarction. J Nucl Med 2004; 45: 950-5.
- 17. Sand NP, Rehling M, Bagger JP, Thuesen L, Flo C, Nielsen TT. Functional significance of recruitable collaterals during temporary coronary occlusion evaluated by 99mTc-Sestamibi single-photon emission computerized tomography. J Am Coll Cardiol 2000; 35: 624-32.