Pancardiac hydatid cyst



Yaygın kardiyak tutulum gösteren kist hidatik

A 46-year old man who had a known previous history of hepatic cyst hydatid was admitted to our clinic because of progressive dyspnea, atypical chest pain and fatigue for two weeks. On physical examination, his respiratory rate was 18/min; heart rate was 112 beats/min and blood pressure was 110/70 mmHg. Electrocardiography showed sinus tachycardia. Transthoracic echocardiography revealed multiple intracardiac and pericardial unilocular cystic spheric hyperechogenic masses with well-defined margins (Fig.1, 2, Video 1, 2). A contrastenhanced computed tomography showed two cysts in the left and right atrium, multiple cysts in pericardium and a cyst in left ventricular posterior wall (Fig. 3, 4). On the basis of these findings, the patient was referred to cardiac surgery but he refused and has been followed up medically under albendazole treatment.

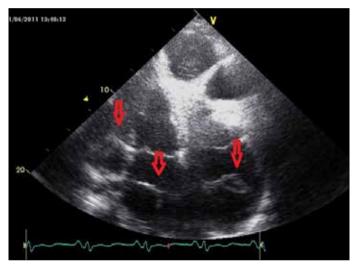

Figure 1. Transthoracic echocardiography revealed multiple intracardiac and pericardial unilocular cystic spheric hyperechogenic masses with well-defined margins

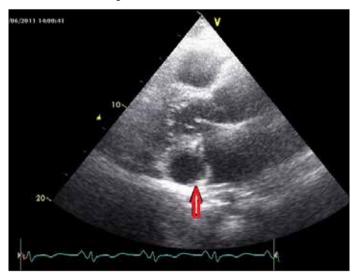

Figure 2. Transthoracic echocardiography showed unilocular cystic mass located posterior of left ventricule

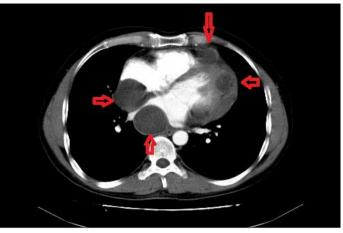

Figure 3. A contrast-enhanced computed tomography showed two cysts in the left - right atrium and small cysts

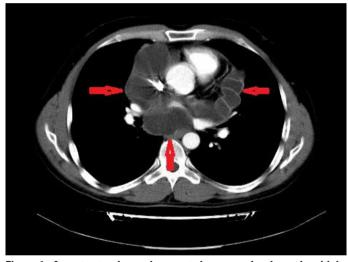

Figure 4. A contrast-enhanced computed tomography showed multiple cyst in pericardium and a cyst in left ventricle posterior wall

Eftal Murat Bakırcı, Kamuran Kalkan, Hakan Duman, İbrahim Halil Tanboğa, Hüsnü Değirmenci Department of Cardiology, Faculty of Medicine, Atatürk University, Erzurum-*Turkey*

Video 1. Transthoracic echocardiography revealed multiple intracardiac unilocular cystic spheric hyperechogenic masses with well-defined margins
Video 2. Transthoracic echocardiography revealed multiple pericardial unilocular cystic spheric hyperechogenic masses with well-defined margins

Address for Correspondence/Yazısma Adresi: Dr. Kamuran Kalkan

Atatürk Üniversitesi Yakutiye Araştırma Hastanesi, Kardiyoloji Anabilim Dalı,

Erzurum-Türkiye

Phone:+90 442 231 11 11 Fax:+90 442 236 10 14

E-mail: kalkankamuran@yahoo.com

Available Online Date/Çevrimiçi Yayın Tarihi: 23.10.2013

© Telif Hakkı 2013 AVES Yayıncılık Ltd. Şti. - Makale metnine www.anakarder.com web sayfasından ulaşılabilir.

© Copyright 2013 by AVES Yayıncılık Ltd. - Available online at www.anakarder.com doi:10.5152/akd.2013.254