

# Extramedullary Myeloid Tumor Involving the Pancreas: A Case Report and Review of the Literature

Pankreasın Ekstra-Medüller Miyeloid Tümörü: Olgu Sunumu ve Literatürün Gözden Geçirilmesi

Semra Paydaş<sup>1</sup>, Hakan Özdoğu<sup>2</sup>, Meral Günaldı<sup>1</sup>, Veysel Haksöyler<sup>3</sup>, Arbil Açıkalın<sup>4</sup>, Melek Ergin<sup>4</sup>

## **Abstract:**

Extramedullary myeloid tumors (EMMTs) are the tumors of myeloid cells. These tumors may occur in all of the organs of the body, but some localizations are rare. Pancreatic involvement of EMMTs is a rare entity. Here we report a case of EMMT of the pancreas 4 years after allogeneic stem cell transplantation and we review the existing data about EMMTs involving the pancreas.

Key Words: Extramedullary myeloid tumor, Pancreas, Allogeneic stem cell transplantation

# Özet:

Extramedüller miyeloid tümörler (EMMT) miyeloid hücrelerin neoplazileridir. Bu tümörler bütün organlarda oluşabilir fakat bazı lokalizasyonlarda EMMT saptanması nadirdir ve pankreasın EMMT ile tutulumu da nadirdir. Burada allogeneik kök hücre naklinden 4 yıl sonra gelişen pankreas EMMT'ü sunulmuş ve mevcut bilgi gözden geçirilmiştir.

Anahtar Sözcükler: Extramedüller miyeloid tümör, Pankreas, Allogeneik kök hücre nakli

## Introduction

Granulocytic sarcoma is the tumor of immature myeloid cells. It was first defined by Burns about 100 years ago [1]. There are many synonyms for this entity but the most recent is "extramedullary myeloid tumor" (EMMT) [2]. It may be isolated or may accompany myeloid neoplasias, including acute myeloblastic leukemia (AML), chronic myeloid

leukemia (CML), and myeloproliferative/myelodysplastic neoplasias [3]. An important and interesting point for EMMT has been its development after allogeneic stem cell transplantation [4]. The incidence of EMMT in such cases is highly variable, but an unchanged reality is the poor prognosis of malignancies accompanying EMMTs. The management is systemic chemotherapy according to the underlying malignancy in addition to local treatments

Address for Correspondence: Semra PAYDAŞ, M.D., Çukurova University Faculty of Medicine, Department of Medical Oncology, Adana, Turkey E-mail: sepay@cu.edu.tr

Received/Geliş tarihi : November 04, 2012 Accepted/Kabul tarihi : March 13, 2013

 $<sup>^{1}</sup>$ Cukurova University Faculty of Medicine, Department of Medical Oncology, Adana, Turkey

<sup>&</sup>lt;sup>2</sup>Cukurova University Faculty of Medicine, Department of Medical Hematology, Adana, Turkey

<sup>&</sup>lt;sup>3</sup>Çukurova University Faculty of Medicine, Department of Internal Medicine, Adana, Turkey

<sup>&</sup>lt;sup>4</sup>Çukurova University Faculty of Medicine, Department of Medical Pathology, Adana, Turkey

including surgery and/or radiation therapy. Nearly all tissues and organs may be involved in an EMMT. The most commonly involved organs are the skin, lymph nodes, soft tissues, bone, and periosteum; less frequently, other tissues or organs have also been reported to be involved in EMMT. However, some organ involvements are rare. Pancreatic EMMT is rare; so far, 11 cases, 2 after allogeneic stem cell transplantation, have been reported. Here we report a case of EMMT of the pancreas presenting as jaundice and mimicking pancreatic cancer, and the literature is reviewed.

#### **Case Presentation**

A 37-year-old man was admitted to the hospital at December 2010 with fatigue, abdominal pain, and a 10-kg weight loss over 6 months. The pain was localized to the epigastrium and increased following food intake. Upper endoscopic examination 4 months prior to admission showed no abnormality. One month later he noted dark urine and jaundice. Abdominal ultrasonography showed a hilar mass of the pancreas. Additionally, there was intra/ extrahepatic bile duct dilatation, hydropic gallbladder, and splenomegaly. Upper abdominal MRI and MR angiography showed a mass lesion localized at the head of pancreas, invading the superior mesenteric vein and bilateral renal veins with intra/extrahepatic bile duct dilatation. In October, a cholecystectomy was performed. Frozen section biopsy taken from the pancreas revealed chronic pancreatitis. After surgery, he was referred to our department and was hospitalized.

He had a past medical history of intermediate-risk AML 5 years prior to admission. He had received 1 course of induction treatment (cytosine arabinoside, 7 days, plus idarubicin, 3 days) and 3 courses of postinduction treatment (high-dose cytosine arabinoside), and then an allogeneic stem cell transplant from his sister 4 years prior to admission. The conditioning regimen was Bu 6.4/Flu 120/ATG 20. Cyclosporine had been given for 11 months after transplantation with no subsequent immunosuppressive treatment. His family and social histories were unremarkable. Informed consent was obtained.

Vital signs were within normal limits upon physical examination. There was jaundice, ascites, and abdominal scars associated with surgery. The liver and spleen were palpable 2 and 3 cm below the right and left costal margins, respectively, and there was (+++) pretibial edema.

Laboratory findings were Hb of 11.1 g/dL, WBC 4x10<sup>9</sup>/L, platelet count 194x10<sup>9</sup>/L, blood urea nitrogen/creatinine 3.9/0.4 mg/dL, total/direct bilirubin 6.4/1.9 mg/dL, lactate dehydrogenase 546 IU, aspartate aminotransferase/alanine aminotransferase 48/87 IU, alkaline phosphatase 2348 IU, total protein/albumin 5.4/1.9 mg/dL, ferritin 1397 ng/mL, PT-INR 1.3, and thyroid function tests within normal limits. Hepatitis antibodies for HBV and HCV were found to

be negative. Ascites cytology was negative for tumor cells. Other tumor markers were CEA, 1.1; CA19-9, 9.26; AFP, 10; and CA-125, 352 IU.

PET/CT showed a huge mass involving the pancreas and invading surrounding structures (Figure 1).

Upon follow-up, the most important problem of the patient was dyspeptic complaints. Upper gastrointestinal endoscopic examination was repeated and enterogastric reflux, F1 varices, portal hypertensive gastropathy, and a duodenal mass obstructing the lumen and diverticula were detected. Histopathological exam of the biopsy taken from the duodenal mass revealed myeloid sarcoma (Figure 2) with strongly positive myeloperoxidase (Figure 3). Molecular study of the origin of this tumor showed that 98% was patient-origin and 2% was donor-origin. There was no evidence of leukemic infiltration in the bone marrow and biopsy was normocellular. Pancreatic resection and radiation therapy were deemed impossible due to the very large tumor invading vital structures. Salvage FLAG-IDA (fludarabine-cytosine arabinoside-idarubicin-G-CSF) chemotherapy was given, but the patient died of neutropenic sepsis 8 months after his first gastrointestinal symptoms. Clinical presentations, bone marrow status at the beginning, treatment approaches and responses, and the last status are presented in Table 1.

### Discussion and Review of the Literature

Nearly all of the organs have been reported to be involved with EMMTs. The most commonly involved organs are the skin, lymph nodes, soft tissues, bone, and periosteum. The testes, kidneys, orbit, ovaries, uterus, bladder, gingiva, and stomach are the other sites involved in EMMTs [3]. Pancreatic involvement has been reported, but it is a relatively uncommon localization for EMMTs. Eleven cases (2 after transplant) of pancreatic EMMT were

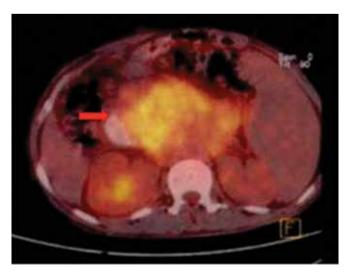

**Figure 1.** PET/CT showing pancreas and surrounding tissue invasion by extramedullary myeloid tumor.

Table 1. Clinical presentation, treatment approaches, and outcome in cases of pancreatic EMMT (CR: complete response, NA: not assessed).

Last status	Alive at 2 years	No AML at 2-year follow-up	Died 45 days later; EMMT was confirmed by autopsy	Well in maintenance treatment	Relapse, died 10 months later	Died after 4 months due to stroke while in remission	Allograft from compatible donor, CR 49 months later
Response	CR.	e e	NA	೮	CR	CR	ర
Treatment	Ara-C, daunorubicin, thioguanine	AML-type treatment	No treatment	Ara-C, idarubicin, ATRA, G-CSF	Ara-C, idarubicin	Daunorubicin, mylotarg, Ara-C	Ara-C, idarubicin
Pancreatic mass localization	Mass in the head of pancreas and retroperitoneal lymph nodes	Mass in the head of pancreas, 4X4 cm	Hepatosplenomegaly, mass in the head of pancreas, 4X4X2 cm	Mass in the head of pancreas, 7x7 cm	Mass in the head of pancreas, 4x5 cm; peripancreatic nodes	Mass in the head of pancreas, 4x4 cm; retrocrural lymph nodes, seminal vesicles	Mass in the head and tail of pancreas enlarging toward stomach, thrombosis of splenic vein
Bone marrow (BM) status	No evidence of BM infiltration	No evidence of BM infiltration	Relapsed AML, 60% blastic cells	BM: 6% blasts	78% blast infiltration	No evidence of BM infiltration	15% blast infiltration, AML-M2
Age Clinical presentation	Epigastric pain, jaundice	Epigastric pain, jaundice, respiratory infection	Abdominal pain, jaundice, respiratory infection, history of AML	Epigastric pain, jaundice	Epigastric pain	Abdominal pain, jaundice, AML history (8 months ago)	Abdominal pain, fatigue
Age	36	37	37	31	61	49	45
Sex	ഥ	<u> </u>	Ħ.	×	Ħ	Σ	<u>I</u> .
Publication year	1987	1996	1997	1999	1999	2003	2003
Authors	King et al. [5]	Moreau et al. [6]	Marcos et al. [7]	Ravandi- Kashani et al. [8]	Ravandi- Kashani et al. [8]	Servin-Abad et al. [9]	Breccia et al. [10]

aths	nths	e after and she	s surviv-	elapse nths	n 1		n 2
Relapse, died 7 months later	Died 3 months later	Recurrence after 2 months and she died	Postrelapse survival of 84+ months	Systemic relapse after 4 months	Died within 1 month	12 months	Died within 2 months
ä	೮	Recommenda- tion of AML treatment, but she refused it	CR	NA	Cisplatin, Ara-C, dexamethasone	Ara-C based treatment, second-line amsacrine, third-line clofarrabine	Ara-C, idarubicin
Ara-C, mitoxantrone, etoposide	Whipple surgery, Ara-C	Distal pancreatectomy, splenectomy	Chemotherapy	Pancreatic resection	Curative Whipple procedure	Acute pancreatitis treatment	Cholecystectomy, frozen from pancreatic mass: chronic inflammation
Mass in the head of pancreas	Mass in the head of pancreas	Mass in the tail of pancreas, 4X4.5 cm; splenomega-ly-splenic infarction	NA	Lymphoid tissue involve- ment of pancreas	Distension of common bile duct and Wirsung duct, pancreatic mass	Wirsung duct dilatation, pancreatic mass, peritoneal infiltration	Mass in the head of pancreas invading superior mesenter- ic vein
AML M4Eo	No evidence of BM infiltration	No evidence of BM infiltration	Time to relapse: 24 months	No evidence of BM involvement	NA	N A	No evidence of BM infiltration
Abdominal pain, epistaxis, weight loss, jaundice	Abdominal pain, jaundice, weight loss, pancreatic mass suggesting pancreas cancer	Persistent epigastric pain, acute abdomen signs, high fever	AML M4Eo transplantation, pancreatic involvement followed by BM relapse	CML – EMMT 15 months after al- lotransplantation	Epigastric pain, jaundice	Epigastric pain, hyperamylasemia	Epigastric and abdominal pain, weight loss, AML history 5 years ago, allotransplantation
75	0	84	NA A	NA	45	19	37
<u>I</u>	×	ΙT	NA	NA	ĬΤ	压	×
2008	2010	2011	2000	2003	2012	2012	2013
Schafer et al. [11]	Rong et al. [12]	Li et al. [13]	Chong et al. [4]	Rossetti et al. [14]	Messeger		Paydaş et al. [present case]

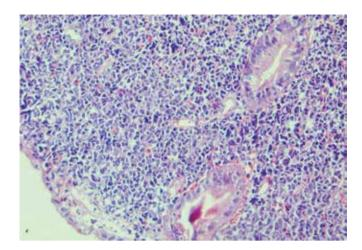

**Figure 2.** Biopsy taken from duodenal mass showing extramedullary myeloid tumor.

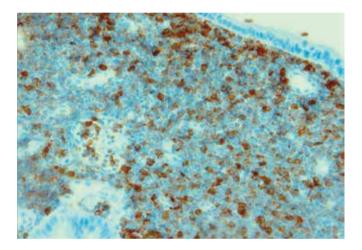

Figure 3. Strong myeloperoxidase staining in tumor.

reported between 1987 and 2011 [5,6,7,8,9,10,11,12,13]. In nontransplant patients, the age was between 31 and 75 years, and 7 of them were female. The most common presenting symptoms of these patients were abdominal/epigastric pain and jaundice. Weight loss, fever, and acute abdomen are less likely reported symptoms. Four of these 9 cases had no known history of AML or other myeloid malignant disorder and these cases were clinically mimicking pancreatic cancer. At the beginning, fine needle aspiration or open biopsies reported chronic inflammation or high-grade lymphoma. Myeloid origins of these tumors were detected after systemic evaluation or careful histopathological examination by myeloperoxidase and chloroacetate esterase. Four patients had newly diagnosed AML or bone marrow biopsy was done due to peripheral cytopenias, and blastic infiltration was detected at rates between 6% and 78%. In 1 case, there was AML history 8 months prior, but there was no evidence of bone marrow infiltration when the patient presented with jaundice. Among these 9 cases, 7 were treated by AMLtype chemotherapy (regimens involving anthracycline plus Ara-C), while 2 did not receive chemotherapy in spite of recommendations. Eight of these 9 patients achieved complete response after chemotherapy and/or surgical approach. Survival times were variable; 1 patient died 45 days after diagnosis, while 1 was living 49 months after allotransplantation.

EMMTs are not rare after allogeneic transplantation and their most common localizations are the breast, gastrointestinal tract, skin, spine, central nervous system, and testes [4]. Looking at the literature, pancreatic involvement after transplantation is very rare. We found only 2 cases of EMMT with pancreatic involvement after allogeneic transplantation. One of these 2 patients had AML, and relapse in the pancreas developed 2 years after allogeneic transplantation. Only chemotherapy was given and the patient was reported to be in remission 89 months after EMMT development [4]. The second case involved CML and a pancreatic mass developed 15 months after transplantation while the bone marrow was in remission. Pancreatic resection was done and immunosuppressive drugs were stopped, but bone marrow relapse developed and the patient died 4 months later [14]. In general, the biology of pancreatic EMMT is not different from other sites of EMMTs, but delayed diagnosis may be the cause of the bad outcome of this entity. In principle, treatment includes local treatment as well as systemic antineoplastic AML-type treatment.

Pancreatic involvement of EMMT developed in our case after allogeneic transplantation. At the beginning, pancreatic cancer had been suspected in the department of surgery. However, the history of AML and allotransplantation suggested EMMT. Histologic confirmation of this entity was made by duodenoscopic mass biopsy. Although the first endoscopic exam was negative when the patient was admitted for pancreatic mass, the endoscopic exam was repeated and biopsy of the then-detected mass showed myeloid sarcoma; this was confirmed by myeloperoxidase stain. There was no evidence of bone marrow relapse in our case.

In conclusion, although rare, EMMT may be seen in the pancreas and may mimic pancreatic cancer. Pancreatic EMMT may be seen either in isolation or accompanying myeloid malignancies, and also following allogeneic stem cell transplantation.

## **Conflict of Interest Statement**

The authors of this paper have no conflicts of interest, including specific financial interests, relationships, and/ or affiliations relevant to the subject matter or materials included.

## References

1. Burns A. Observations on the Surgical Anatomy of the Head and Neck. Edinburgh, Thomas Royce and Co., 1811.

- Vardiman JW, Thiele J, Arber DA, Brunning RD, Borowitz MJ, Porwit A, Harris NL, Beau MML, Hellstrom-Lindberg E, Tefferi A, Bloomfield CD. The 2008 revision of the World Health Organization (WHO) classification of myeloid neoplasms and acute leukemia: rationale and important changes. Blood 2009;114:937-951.
- 3. Paydas S, Zorludemir S, Ergin M. Granulocytic sarcoma: 32 cases and review of the literature. Leuk Lymphoma 2006;47:2527-2541.
- 4. Chong G, Byrnes G, Szer J, Grigg A. Extramedullary relapse after allogeneic bone marrow transplantation for haematological malignancy. Bone Marrow Transplant 2000;26:1011-1015.
- King DJ, Ewen SW, Sewell HF, Dawson AA. Obstructive jaundice: an unusual presentation of granulocytic sarcoma. Cancer 1987:60:114-117
- Moreau P, Milpied N, Thomas O, Fiche M, Parys V, Paineau J, Dutin JP, Harousseau JL. Primary granulocytic sarcoma of the pancreas: efficacy of early treatment with intensive chemotherapy. Rev Med Intern 1996;17:677-679.
- Marcos HB, Semelka RC, Woosley JT. Abdominal granulocytic sarcomas: demonstration by MRI. Magn Reson Imaging 1997;15:873-876.
- 8. Ravandi-Kashani F, Estey E, Cortes J, Medeiros LJ, Giles FJ. Granulocytic sarcoma of the pancreas: a report of two cases and literature review. Clin Lab Haem 1999;21:219-224.

- 9. Servin-Abad L, Caldera H, Cardenas R, Casillas J. Granulocytic sarcoma of the pancreas. Acta Haematol 2003:110:188-192.
- 10. Breccia M, D'Andrea M, Mangarelli A, Morano AG, D'Elia GM, Alimena G. Granulocytic sarcoma of the pancreas successfully treated with intensive chemotherapy and stem cell transplantation. Eur J Haematol 2003;70:190-192.
- 11. Schafer HS, Becker H, Schmitt-Graff A, Lübbert M. Granulocytic sarcoma of core-binding factor (CBF) acute myeloid leukemia mimicking pancreatic cancer. Leuk Res 2008;32:1472-1475.
- 12. Rong Y, Wang D, Lou W, Kuang T, Jin D. Granulocytic sarcoma of the pancreas: a case report and review of the literatures. BMC Gastroenterol 2010;10:80.
- 13. Li XP, Liu WF, Ji SR, Wu SH, Sun JJ, Fan YZ. Isolated pancreatic granulocytic sarcoma: a case report and review of the literature. W J Gastroenterol 2011;17:540-542.
- 14. Rossetti JM, Lister J, Shadduck RK, Bloom E, Geyer SJ, Caushaj PF, Homann J, Papasavas P, Cedar M. Localized lymphoid relapse in the pancreas following allogeneic hematopoietic stem cell transplant for chronic myelogenous leukemia. Leuk Lymphoma 2003;44:1071-1074.