III IMAGES IN HEMATOLOGY

DOI: 10.4274/tjh.2015.0275 Turk J Hematol 2016:33:167

Auer Rod in a Neutrophil in a Nonmalignant Condition

Malign Olmayan Bir Durumda Nötrofilde Görülen Auer Cisimciği

Harish Chandra, Smita Chandra, Vibha Gupta, Divyaa Mahajan

Himalayan Institute of Medical Sciences, Department of Pathology, Dehradun, India

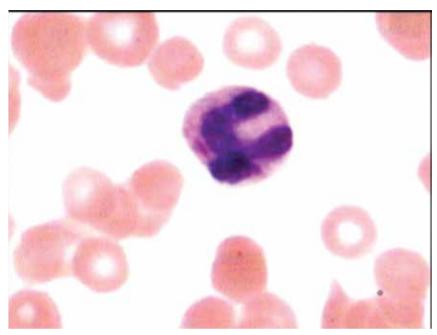

Figure 1. Neutrophil shows an Auer rod at 100x (Jenner-Giemsa stain), 270x203 mm (72x72 dpi).

Auer rods are normally observed in immature myeloid precursors including myeloblasts and promyelocytes in cases of acute myeloid leukemia, while cases have rarely reported Auer rods in polymorphs in acute myeloid leukemia [1,2].

A 19-year-old female presented with high-grade fever and abdominal pain for 1 week. Her laboratory investigations revealed hemoglobin of 65 g/L, red blood cell count of 3.3x10¹²/L, mean cell volume of 96.2 fL, white blood cell count of 8.5x109/L, and platelet count of 23x109/L. She was found to be positive for Salmonella Typhi antigen 0 in 1:160 dilutions (slide agglutination by Beacon Diagnostics, India). An interesting finding was observed during her peripheral blood examination, which showed an Auer rod-like structure within

the cytoplasm of a neutrophil, along with features of dysmyelopoiesis (Figure 1). Bone marrow aspiration was done, which was unremarkable and showed normoblastic maturation.

To the best of our knowledge, no case has been reported in the literature with Auer rods in a nonmalignant condition. Therefore, the present case is being reported, which shows an Auer rod in a polymorph in a case of typhoid fever.

Keywords: Auer rods, Neutrophil, Typhoid fever

Anahtar Sözcükler: Auer cisimciği, Nötrofil, Tifo

Ethics

Informed Consent: It was taken.

Authorship Contributions

Concept: Harish Chandra, Smita Chandra; Design: Harish Chandra, Smita Chandra: Data Collection or Processing: Vibha Gupta, Divyaa Mahajan; Analysis or Interpretation: Harish Chandra, Smita Chandra,

Vibha Gupta; Literature Search: Harish Chandra, Smita Chandra, Vibha Gupta, Divyaa Mahajan; Writing: Harish Chandra, Smita Chandra.

Conflict of Interest: The authors of this paper have no conflicts of interest, including specific financial interests, relationships, and/or affiliations relevant to the subject matter or materials included.

References

- 1. Dawson MA, Whitehead S. Mature neutrophils with multiple Auer rods: a rarity in normal karyotype acute myeloid leukaemia. Br J Haematol 2007;137:86.
- 2. Dmitrienko S, Vercauteren S. Auer rods in mature granulocytes of a patient with mixed lineage leukemia. Blood 2012;119:4348.

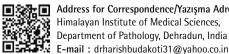

Address for Correspondence/Yazışma Adresi: Harish CHANDRA, M.D., Himalayan Institute of Medical Sciences, Department of Pathology, Dehradun, India

Received/Geliş tarihi: July 24, 2015 Accepted/Kabul tarihi: October 13, 2015