E-22 E-page Original Images Anatol J Cardiol 2016; 16: E-21-24

hyperhomocysteinemia, and other rheumatological diseases. Antithrombin III was interestingly detected as 55% of the reference level. Antithrombin concentrates were also initiated after the A3-D diagnosis. After 2 weeks, TEE was repeated, but the giant thrombi persisted; therefore, the option of surgery was offered to the patient. However, the patient refused the operation because of high risk under informed consent, and he was discharged from our hospital under warfarin, ticargrelor, and acetyl–salicyclic acid therapy.

Video 1. TTE video indicating left ventricular apical thrombus and giant left atrial thrombus.

Video 2. TEE video showing giant left atrial thrombus.

Video 3. TEE video showing thrombus in the left atrial appendage and its x-plane reflections.

Video 4. TEE images showing left atrial thrombus and right atrial thrombus originating from the superior vena cava.

Mert İlker Hayıroğlu, Muhammed Keskin, Cevdet Dönmez, Muhammed Burak Günay, Şennur Ünal Dayı Department of Cardiology, Dr. Siyami Ersek Thoracic and Cardiovascular Surgery Center Training and Research Hospital; İstanbul-*Turkey*

Address for Correspondence: Dr. Mert İlker Hayıroğlu Cüneyt Koşal sok. Uyum Apt. Acıbadem, Üsküdar, İstanbul-*Türkiye* E-mail: mertilkerh@yahoo.com @Copyright 2016 by Turkish Society of Cardiology - Available online at www.anatoljcardiol.com DOI:10.14744/AnatolJCardiol.2016.7456

Pectoral muscle hematoma: A rare complication of transradial cardiac catheterization

Transradial access has much fewer complications when compared to transfemoral access, but detection and management of these complications are not well defined. We presented two unusual cases of pectoral muscle hematoma after transradial coronary angioplasty.

The first case was a male patient who had undergone angiography through the left radial artery. Advancing to the aortic arch through the axillary artery was challenging and was performed by changing to 0.035 inch stiffer hydrophilic wire. The patient complained of a dull left-sided chest pain after angiography; his ECG revealed no sign of ischemia. Left pectoral muscle was swollen and tense on palpation (Fig. 1a). Thorax CT revealed a large hematoma in the left pectoral muscle (Fig. 1b). No extravasation was detected in control subclavian and axillary angiography (Fig. 2). The second case was a male patient who had undergone angiography through the right radial artery. Passing

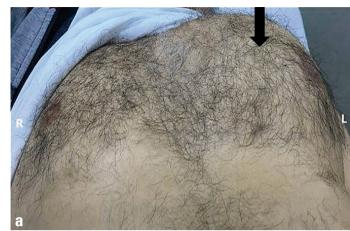

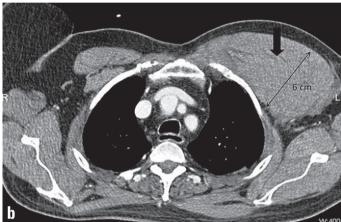

Figure 1. (a) Left pectoral side swelling due to hematoma (black arrow). **(b)** Thorax CT showing large left pectoral muscle hematoma of 6 cm size (black arrow)

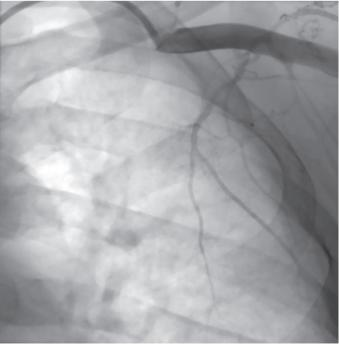

Figure 2. Angiographic view of the left subclavian artery showed no area of contrast blush of a possible perforation

Anatol J Cardiol 2016; 16: E-21-24 E-page Original Images $extbf{\textit{E-23}}$

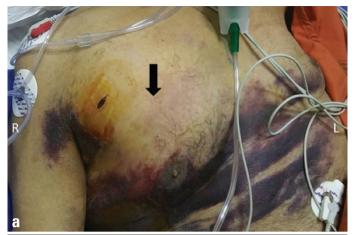

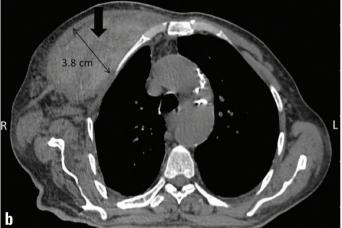

Figure 3. (a) Right pectoral side swelling (black arrow) and ecchymosis extending through the epigastric region (photo taken 1 day after the intervention). (b) Hematoma of 3.8 cm in the right pectoral muscle seen on thorax CT (black arrow)

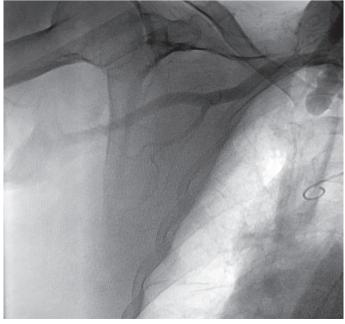

Figure 4. Right subclavian angiography revealing no sign of contrast blush of a possible perforation

through the axillary artery to the aortic arch was achieved by changing to 0.035 inch stiffer hydrophilic wire. The patient complained of a dull right-sided chest pain 2 h after the procedure. There was no coronary ischemia visible on ECG, but ecchymotic tender swelling was noted on the right pectoral region (Fig. 3a). Thorax CT revealed a right pectoral muscle hematoma (Fig. 3b). His axillary and subclavian angiography revealed no extravasation (Fig. 4). Both patients were followed up with cold press and firm bandage over the hematoma.

Tortuosity at the arterial route and difficulty in accessing aortic arch are factors that pursue us for further wire and catheter manipulations during transradial angiography. Manipulations should be done gently, slowly, and always under fluoroscopy for decreasing the risk of branch perforation.

Nil Özyüncü, Türkan Seda Tan Kürklü, Özgür Ulaş Özcan, Nazlı Turan, Süreyya Hüseynova¹

Department of Cardiology, Faculty of Medicine, Ankara University; Ankara-*Turkey*

¹Department of Cardiology, Ankara Numune Training and Research Hospital; Ankara-*Turkey*

Address for Correspondence: Dr. Nil Özyüncü

Ankara Tıp İbni Sina Hastanesi, Kardiyoloji Anabilim Dalı

Sıhhiye, Ankara-Türkiye

Phone: +90 312 508 25 23 Fax: +90 312 312 52 51

E-mail: nilozyuncu@yahoo.com

©Copyright 2016 by Turkish Society of Cardiology - Available online

at www.anatoljcardiol.com

DOI:10.14744/AnatolJCardiol.2016.7468

Simple and inexpensive way for the treatment of guidewire-induced distal coronary perforation: subcutaneous fat tissue embolization

A 57-year-old man with a diagnosis of acute anterior myocardial infarction was admitted to the catheterization laboratory for primary percutaneous coronary intervention. Left anterior descending artery (LADa) was seen subtotally occluded immediately after the first diagonal artery (D1a) branching with TIMI 1 distal flow on coronary angiogram (Fig. 1a–c, Video 1–3). LADa and D1a were passed by a soft guidewire. After predilatation of the culprit lesion, guidewire-induced coronary perforation was noticed at the distal segment of D1a (Fig. 1d, Video 4). After 20 min inflation of balloon (Fig. 1e, f) at the perforation segment and culprit lesion treated by stent implantation, extravasation was found to be diminished (Fig. 1g, h, Video 5, 6). Echocardiography revealed minimal pericardial effusion without tamponade sign. On the development of clinical and echocardiographic tamponade signs at the first hour, fluoros-